

Case Report

Vascular Injury in Obese Patients after Ultra-Low-Velocity Trauma

Ismael Fuchs¹, Thomas Allmayer¹, Franz Schweighofer², Josef Tauss³, Manfred Wonisch⁴, Gerald Seinost⁵, Manuela Jaindl⁶ and Florian M Kovar⁶

¹Department of Vascular Surgery, LKH Bruck/Mur, Austria

²Department of Trauma Surgery, LKH Bruck/Mur, Austria ³Institute of Diagnostic and Interventional Radiology, LKH Bruck/Mur, Austria ⁴Department of Internal Medicine, Hansa Sanatorium, Graz, Austria ⁵Department of Angiology, Medical University Graz, Graz, Austria

⁶Department of Trauma Surgery, Medical University Vienna, AKH, Vienna, Austria

Abstract

Background: Traumatic Knee Dislocation (KD) is a serious and potentially limb threatening injury, albeit a relatively rare condition. Knee dislocation, defined as a complete disruption of the integrity of the tibia-femoral articulation, is uncommon, representing 0.001% to 0.013% of orthopedic injuries. Male:Female ratio is 4:1, and nearly 10% are caused by ultra-low-velocity dislocations. These injuries have historically been attributed to High Velocity Impacts (HVKD) however more recently they are being noted in Low Velocity Incidents (LVKD), particularly involving morbidly obese people. An increase in LVKD in the morbidly obese from 17%, between 1995-2000 to 53% in 2007-2012 was reported in the literature.

Methods: In our case series of two female patients vascular injury occurred after an ultra low velocity trauma in the domestic environment. Case 1 was a 72-year old female, BMI 28 kg/m², with diabetes mellitus Type II, arterial hypertension, and obesity. Case 2 was a 57-year old female, BMI 44 kg/m², with diabetes mellitus Type II, psychosis, and obesity. Vascular surgery was performed to maintain blood supply for the injured limb.

Results: In one case full weight-bearing was achieved and the other case resulted in an above the knee amputation, due to severe soft tissue damage.

Conclusion: Knee dislocation is a rare albeit a serious and potentially limb threatening condition. Expediancy in reducing the acutely dislocated knee is vital to prevent neurovascular damage and potential for compartement syndrome and limb amputation. Based on our observation, the knowledge of potentially serious adverse outcomes in obese patients with ultra-low-velocity trauma and vascular injury should increase our awareness in these patients with knee pain even after marginal trauma. X-rays, and if suspicion is raised, a CT-scan usually leads to a detailed and profound diagnosis, enabling immediate surgical intervention to save the affected limb.

Keywords: Knee dislocation; Vascular injury; Ultra-low-velocity trauma

Case Report

Introduction

Traumatic knee dislocation (KD) is a serious and potentially limb threatening injury, albeit a relatively rare condition [1-6]. Knee dislocation, defined as a complete disruption of the integrity of the tibia-femoral articulation [7], is uncommon, representing 0.001% to 0.013% of orthopedic injuries [8]. Male:Female ratio is 4:1, and nearly 10% are caused by ultra-low-velocity dislocations [9,10].

These injuries have historically been attributed to High Velocity Impacts (HVKD) however more recently they are being noted in low velocity incidents (LVKD), particularly involving morbidly obese people [6,11-15]. Incidence of associated vascular lesions is reported in the actual literature with 7.5 up to 14% [16-18]. Natsuhara et al. reported an increased risk for males of vascular injury compared to females (OR 2.59, p<0.001) [19]. Knee dislocation often reduces spontaneously, potentially leading to a high rate of delayed presentation or missed diagnosis [6,20,21]. Knee dislocations are traditionally divided epidemiologically into those caused by high velocity trauma such as an MVA (motor vehicle accident) or low velocity trauma such as those sustained in sporting injuries [6,7]. More recently there has been an increasing number of reports of knee dislocations involving morbidly obese patients [6,22-25]. An increase in LVKD in the morbidly obese from 17% between 1995-2000 to 53% in 2007-2012 was reported by Georgiadis [24]. Obese patients with LVKD were more likely to have neurovascular injuries requiring surgical intervention compared to HVKD [24]. With increase of the obese population, those kinds of injuries will be seen more frequently.

In our case report we want to present two patients treated at the LKH Bruck/Mur with closed knee dislocation after ultra-low-velocity trauma.

Case 1

A 72-year old female, BMI 28 kg/m², with diabetes mellitus Type II, arterial hypertension, and obesity was admitted on an outpatient basis due to acute ischemia of the lower limb following ultra-low-velocity trauma after knee dislocation. At the time of admission the patient was suffering from acute ischemia of the lower right limb, without palpable peripheral pulses. Due to the symptoms, the patient underwent immediate X-ray of the knee and CTA-scan (Computerized tomography angiography), to verify the exact dimension of injury. The CTA-scan showed a missing contrast at the segment II of the popliteal

*Corresponding author: Ismael Fuchs, Department of Vascular Surgery, LKH Bruck/Mur, Tragösserstraße 1, 8600 Bruck/Mur, Austria, Tel: +43-3862 / 895-2301; Fax: +43-3862 / 895-2350; E-mail: ismael.fuchs@lkh-bruck.at

Received October 27, 2014; Accepted December 23, 2014; Published December 29, 2014

Citation: Fuchs I, Allmayer T, Schweighofer F, Tauss J, Wonisch M, et al. (2014) Vascular Injury in Obese Patients after Ultra-Low-Velocity Trauma. J Anesth Clin Res 5: 488. doi:10.4172/2155-6148.1000488

Copyright: © 2014 Fuchs I, et al. This is an open-access article distributed under the terms of the Creative Commons Attribution License, which permits unrestricted use, distribution, and reproduction in any medium, provided the original author and source are credited.

artery over distance of 3 cm, a reconstitution of segment III, and a wall hematoma in segment II and III (Figure 1). The X-ray images revealed a dislocated knee joint associated with a fracture of the proximal tibia.

Emergency surgery to preserve the limb was performed within three hours after CTA-scan diagnosis. Intraoperative finding was a stenosis between Superficial Femoral Artery (SFA) and popliteal artery due to an arteriosclerotic plaque. The SFA was dissected under conservation of two main collateral vessels. The major saphenus vein was harvested contra lateral and implemented in end-to-end technique, and fixed with a running polypropylene 6/0 suture (Prolene, Ethicon Inc.). Immediate after flushing the graft, palpable pulses of the dorsalis pedis artery were observed. Intraoperative performed angiography revealed an unobtrusive graft and a good revascularization of the fibular and tibial artery. Subsequent to vascular grafting a knee joint bridging external fixator was implemented to stabilize the fracture and knee joint. After four hours of surgery, peripheral vascularization was normal, with tissue perfusion comparable to the uninjured contra lateral limb. Because there was no evidence of a compartment syndrome, no fasciotomy was performed.

Case 2

A 57-year old female, BMI 44 kg/m², with diabetes mellitus Type II, psychosis, and obesity was admitted on an outpatient basis due to acute ischemia of the lower limb following ultra-low-velocity trauma after knee dislocation. At the time of admittance the patient was suffering from acute ischemia of the lower left limb, without palpable peripheral pulses and compartment syndrome and paresis of the lower limb. CTA-scan revealed a vascular stenosis between segments I and II of the popliteal artery, occlusion of all distal vessels, accompanied with a huge intramuscular hematoma at the calf (Figure 2). No associated fracture was observed.

Emergency surgery to preserve the limb was performed immediately after CTA-scan diagnosis. During a total time of seven hours of surgery the following procedures were performed. Primary dissecting the femoral fascia reflected blood coagulums. Dissecting the tibial fascia lead to a muscular spill, interspersed with hematoma. During debridement of the lateral part of the gastrocnemius muscle, necrotic tissue was removed. The superficial branch of the peroneal nerve was intact, but the main branch of the tibial nerve was torn apart due to the trauma. The major saphenus vein was harvested contra lateral in a distance of 40 cm and implemented in end-to-end technique, and fixed with a running polypropylene 6/0 suture (Prolene, Ethicon Inc.). Proximal docking site of the graft was the SFA, the distal anastomosis was connected at the III segment of the popliteal artery at the outlet of the anterior tibial artery, showing dry anastomosis and a palpable dorsalis pedis artery after flushing. Subsequent to vascular grafting a knee joint bridging external fixator was implemented to stabilize the knee joint. Primary wound closure was not possible and therefore an under-pressure wound system was implemented.

Post-operative Results

Case 1

After a total inpatient stay of 17 days the patient was able to leave the hospital with full weight bearing and two crutches. During follow up visits no complications occurred and the external fixator was removed, leaving a knee joint with ROM 0-0-90, capable of full weight bearing without pain.

Case 2

Second look surgery was performed 24 h after initial surgery, showing vital soft tissue and muscles and an intact bypass. Due to the swelling, primary wound closure was not performed. During the following 11 days, the patient developed deep broad muscle necrosis, an expanded dermal necrosis and septic wound healing problems at the lower limb with a CRP rise from initially 1.19 up to 24.30 mg/dL. After consent of the patient, an AKA (above the knee amputation) was performed. Eight days after amputation, definite wound closure was performed, and the patient was able to leave the hospital 37 days after initial trauma with a healed femoral stump, ready for remobilization and prosthesis provision.

Discussion

Knee dislocation is a complex trauma often characterized by association of vascular injuries [1-6]. In the last decades knee dislocation was considered a seldom diagnosis, a fact now changing attributed to a growing number of obese patients, even in young adults.

Gender distribution was contrary to findings in the literature [9,10], but due to the fact that our case series involved only two patients, no reasonable statement can be given.

The most common artery injured in knee trauma, according to the literature, is the popliteal artery (33.3%) followed by femoral artery (24.4%), consisting with the findings in our case series 26-29]. In our two cases, injury to the popliteal artery was predominant. The incidence of popliteal artery injury in KD patients can be as high as 32% [29-32].

Diagnostic accuracy of CTA-scan, as used in our patients, is well established in the literature [29]. CTA-scan or angiogram can be seen as a standard procedure to detect vascular injuries and should be performed prior to surgical intervention [29].

The ischemic time, from injury to first presentation at clinics, in our two cases was case 1 <2h and for case 2 <4h. If including the duration of diagnostic procedures and surgery, both cases were beyond the "golden period" of 6 hours warm ischemic time, proposed by many authors to maximize limb salvage [29].

The severe vascular and soft tissue damage at presentation in case#2 was obviously crucial influencing the outcome, ending in an AKA.

Figure 1: CT-scan images case 1: Showing the stenosis of the right poplitela artery on the CTA scan

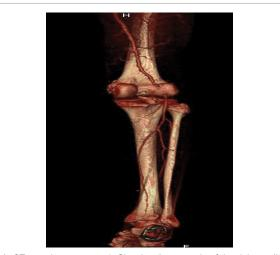

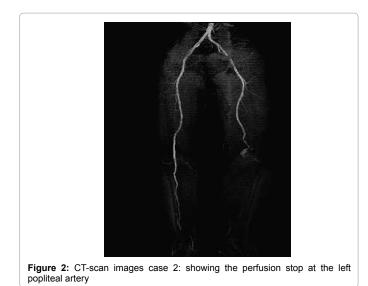

Similar characteristics have been reported in the literature, concluding the imminent danger of underestimating soft tissue damage leading to compartment syndrome [33-35].

Despite the fact of the "golden period", Huynh et al. concluded that even though prolonged ischemia has been a well recognized predictor for cell death, the tolerance period varies from person to person, depending on severity of ischemia and collateral flow [36]. This can be confirmed comparing the vascular and soft tissue situation in our two cases. We also have to comment on the possible influence of the surgery time of seven hours. Due to the short time between diagnosis and initial surgery in both patients but different durations of surgery, four hours case 1 versus seven hours case 2, duration of surgery may had an influencing role in overall outcome. The intraoperative procedures were performed by two experienced vascular surgeons. Time interval of 4 hours from injury to first presentation, was leading to a disastrous clinical finding related to the soft tissue situation and can be identified as the main reason for the unpleasant outcome of an AKA.

In our two cases the trauma occurred in the domestic environment. Both patients had similar pre-operative medical conditions, obesity and diabetes mellitus Type II. Gender distribution is contrary to what has been reported in the literature, because in an observation period of seven years, both patients admitted for vascular injury after ultra-lowvelocity trauma was female.

Conclusion

Knee dislocation is a rare albeit a serious and potentially limb threatening condition. Expediancy in reducing the acutely dislocated knee is vital to prevent neurovascular damage and potential for compartement syndrome and limb amputation.

Based on our observation, knowledge of potentially serious adverse outcomes in obese patients with ultra-low-velocity trauma and vascular injury should increase our awareness in these patients with knee pain even after marginal trauma. X-rays, and if suspicion is raised, a CT-scan usually leads to a detailed and profound diagnosis, enabling immediate surgical intervention to save the affected limb.

Acknowledgment

I want to give eminent credit for my parents, family and friends for their unlimited support for my research and when the sun was not shining. I also want to

say thank you to the staff of the involving departments. A big thank you to EHK for supporting the drafting of the manuscript on a long haul flight.

References

- Green NE, Allen BL (1977) Vascular injuries associated with dislocation of the knee. J Bone Joint Surg Am 59: 236-239.
- Kennedy JC (1963) Complete Dislocation of the knee joint. J Bone Joint Surg Am 45: 889-904.
- Chhabra A, Cha PS, Rihn JA, Cole B, Bennett CH, et al. (2005) Surgical management of knee dislocations. Surgical technique. J Bone Joint Surg Am 87 Suppl 1: 1-21.
- Sillanpää PJ, Kannus P, Niemi ST, Rolf C, Felländer-Tsai L, et al. (2014) Incidence of knee dislocation and concomitant vascular injury requiring surgery: a nationwide study. J Trauma Acute Care Surg 76: 715-719.
- Medina O, Arom GA, Yeranosian MG, Petrigliano FA, McAllister DR (2014) Vascular and nerve injury after knee dislocation: a systematic review. Clin Orthop Relat Res 472: 2621-2629.
- McKee L, Ibrahim MS Lawrence T Pengas IP Khan WS2 (2014) Current concepts in acute knee dislocation: the missed diagnosis? Open Orthop J 8: 162-167.
- Howells NR, Brunton LR, Robinson J, Porteus AJ, Eldridge JD, et al. (2011) Acute knee dislocation: an evidence based approach to the management of the multiligament injured knee. Injury 42: 1198-1204.
- Azar FM, Brandt JC, Miller RH 3rd, Phillips BB (2011) Ultra-low-velocity knee dislocations. Am J Sports Med 39: 2170-2174.
- Shelbourne KD, Porter DA, Clingman JA, McCarroll JR, Rettig AC (1991) Lowvelocity knee dislocation. Orthop Rev 20: 995-1004.
- Werner BC, Gwathmey FW Jr, Higgins ST, Hart JM, Miller MD (2014) Ultralow velocity knee dislocations: patient characteristics, complications, and outcomes. Am J Sports Med 42: 358-363.
- Seroyer ST, Musahl V, Harner CD (2008) Management of the acute knee dislocation: the Pittsburgh experience. Injury 39: 710-718.
- Merrill KD (1994) Knee dislocations with vascular injuries. Orthop Clin North Am 25: 707-713.
- Pace A, Fergusson C (2004) Spontaneous non-traumatic dislocation of the knee. Acta Orthop Belg 70: 498-501.
- Sharma H, Singh GK, Gupta M, Moss M (2005) Type IIIB tibial intercondylar eminence fracture associated with a complex knee dislocation in a grossly obese adult. Knee Surg Sports Traumatol Arthrosc 13: 313-316.
- Shetty RR, Mostofi SB, Housden PL (2005) Knee dislocation of a morbidly obese patient: a case report. J Orthop Surg (Hong Kong) 13: 76-78.
- Boisrenoult P, Lustig S, Bonneviale P, Leray E, Versier G, et al. (2009) Vascular lesions associated with bicruciate and knee dislocation ligamentous injury. Orthop Traumatol Surg Res 95: 621-626.
- Harner CD, Waltrip RL, Bennett CH, Francis KA, Cole B, et al. (2004) Surgical management of knee dislocations. J Bone Joint Surg Am 86-86A: 262-73.
- Ríos A, Villa A, Fahandezh H, de José C, Vaquero J (2003) Results after treatment of traumatic knee dislocations: a report of 26 cases. J Trauma 55: 489-494.
- Natsuhara KM, Yeranosian MG, Cohen JR, Wang JC, McAllister DR, et al. (2014) What is the frequency of vascular injury after knee dislocation? Clin Orthop Relat Res 472: 2615-2620.
- Swenson TM (2000) Physical diagnosis of the multiple-ligament-injured knee. Clin Sports Med 19: 415-423.
- Hegyes MS, Richardson MW, Miller MD (2000) Knee dislocation. Complications of nonoperative and operative management. Clin Sports Med 19: 519-543.
- Hagino RT, DeCaprio JD, Valentine RJ, Clagett GP (1998) Spontaneous popliteal vascular injury in the morbidly obese. J Vasc Surg 28: 458-462.
- Marin EL, Bifulco SS, Fast A (1990) Obesity. A risk factor for knee dislocation. Am J Phys Med Rehabil 69: 132-134.
- Georgiadis AG, Mohammad FH, Mizerik KT, Nypaver TJ, Shepard AD (2013) Changing presentation of knee dislocation and vascular injury from high-energy trauma to low-energy falls in the morbidly obese. J Vasc Surg 57: 1196-1203.

Citation: Fuchs I, Allmayer T, Schweighofer F, Tauss J, Wonisch M, et al. (2014) Vascular Injury in Obese Patients after Ultra-Low-Velocity Trauma. J Anesth Clin Res 5: 488. doi:10.4172/2155-6148.1000488

Page 4 of 4

- 25. Folt J, Vohra T (2012) Low-velocity knee dislocation in the morbidly obese. Am J Emerg Med 30: 2090.
- 26. Lakhwani MN, Gooi BH, Barras CD (2002) Vascular trauma in Penang and Kuala Lumpur Hospitals. Med J Malaysia 57: 426-432.
- McCoy GF, Hannon DG, Barr RJ, Templeton J (1987) Vascular injury associated with low-velocity dislocations of the knee. J Bone Joint Surg Br 69: 285-287.
- Inaba K, Branco BC, Reddy S, Park JJ, Green D, et al. (2011) Prospective evaluation of multidetector computed tomography for extremity vascular trauma. J Trauma 70: 808-815.
- 29. Jagdish K, Paiman M, Nawfar A Yusof M, Zulmi W, et al. (2014) The outcomes of salvage surgery for vascular i,njury in the extremities: a special consideration for delayed revascularization. Malays Orthop J 8: 14-20.
- Iriz E, Kolbakir F, Sarac A, Akar H, Keçeligil HT, et al. (2004) Retrospective assessment of vascular injuries: 23 years of experience. Ann Thorac Cardiovasc Surg 10: 373-378.

- Cakir O, Subasi M, Erdem K, Eren N (2005) Treatment of vascular injuries associated with limb fractures. Ann R Coll Surg Engl 87: 348-352.
- 32. Glass GE, Pearse MF, Nanchahal J (2009) Improving lower limb salvage following fractures with vascular injury: a systematic review and new management algorithm. J Plast Reconstr Aesthet Surg 62: 571-579.
- Green RN, Pullagura MK, Holland JP2 (2014) Irreducible fracture-dislocation of the knee. Acta Orthop Traumatol Turc 48: 363-366.
- 34. Steele HL, Singh A (2012) Vascular injury after occult knee dislocation presenting as compartment syndrome. J Emerg Med 42: 271-274.
- Back DA, Rauhut F, Rieger H (2011) Knee dislocation-a simple diagnosis? Compartment syndrome with occlusion of the popliteal artery and lesion of the peroneal nerve after inadequate trauma. Unfallchirurg 114: 66-69.
- Huynh TT, Pham M, Griffin LW (1977) Vascular injuries associated with dislocation of the knee. J Bone Joint Surg Am. 59: 236-239.