

Transcatheter Intervention for Late Complications after Aortic Coarctation Surgical Repair

Wail Alkashkari^{1,2,3*}, Saad Albugami^{1,2,3}, Mohammed Althobaiti^{2,3,4}, Mawaddah Alfouti^{1,2,3}, Jamilah Alrahimi^{1,2,3}, Abdulhalim Kinsara^{1,2,3}, Atif Alzahrani^{1,2,3}, Jose Andres Fernandez^{1,2,3}, Adel Tash⁵, Hayam Aburemish⁶

¹Departments of Cardiology, King Faisal Cardiac Center, King Abdulaziz Medical City, Ministry of National Guard Health Affairs, Jeddah, Saudi Arabia;²Department of Medical Research, King Abdullah International Medical Research Center, Jeddah, Saudi Arabia;³Department of Medical Research, King Saud Bin Abdulaziz University for Health Science, Jeddah, Saudi Arabia; Department of Radiology, King Abdulaziz Medical City, Ministry of National Guard Health Affairs, Jeddah, Saudi Arabia; ⁵Department Cardiology, King Abdulallah Medical Complex, Jeddah, Saudi Arabia; ⁶Department of pediatric cardiology, King Fahad Armed Forced Hospital, Jeddah, Saudi Arabia

ABSTRACT

Aortic coarctation (CoA) is not uncommon congenital cardiac disease. Surgical repair of native CoA is nowadays a common and safe procedure at early childhood. However, late complications, including re-CoA and aneurysm formation, are not uncommon. The incidence of these complications is dependent on the type of the initial operation. Both transcatheter and surgical repair play important roles in the treatment of late surgical complications. This article will review the incidence of late complications after CoA repair and will discuss the transcatheter treatment options for such complications in the view of recent advancement in transcatheter therapy.

Keywords: Stents; Aortic Coarctation; Balloon angioplasty; Cardiac Catheterization; Descending aortic repair; Thoracic endovascular repair

INTRODUCTION

CoA is the sixth most common congenital heart disease (CHD) accounting for 4-8% of all CHD and occurs in 4 out of 1,000 live births with a male predominance. CoA can occur as an isolated lesion, but is often associated with other cardiovascular lesions, such as bicuspid aortic valve (BAV) in 50-75% of the cases, aortic arch hypoplasia, subaortic stenosis, mitral valve abnormalities, ventricular and atrial septal defects and patent ductus arteriosus (PDA) [1,2]. The most important non-cardiac associated lesion is cerebral aneurysm present in up to 10% of patients, which is approximately 5 times higher than that in the general population [3,4]. It may cause isolated hypertension, aortic aneurysm or dissection, intracranial bleeding, coronary artery disease, congestive heart failure and endocarditis. Without treatment, the outcome for patients with CoA is poor. Historical data on the natural history of patients with CoA who survived beyond infancy showed a mean age of death of 34 years and

75% mortality by age 43 years. Therefore, most patients that require intervention undergo repair early in life or when initial diagnosis is made [5].

Surgical correction of CoA has been the standard treatment in infants and adolescents to prevent either the early or late complications related to the obstruction. The first successful surgical repair of CoA was performed by Crafoord [6]. The surgical repair technique quickly spread worldwide and was advanced by the introduction of diverse techniques. Survival after childhood repair is reported as 89% at 15 years and 83% at 25 years. Adults repaired between age 20 and 40 years have a 75% 25-year survival, whereas older patients have only a 50% 15-year survival [7]. Webb reported 72% to 82% 30-year survival overall [8]. Whatever the surgical technique, late post-repair complications are not uncommon, often decades later. The most important long-term complications include persistent systemic hypertension which has been reported to be 35%–68%, aortic

Correspondence to: Alkashkari W, King Faisal Cardiac Center, King Abdulaziz Medical City, Ministry of National Guard Health Affairs, Jeddah, Saudi Arabia, E-mail: wakash73@hotmail.com

Received date: March 04, 2020; Accepted date: March 12, 2020; Published date: March 19, 2020

Citation: Alkashkari W, Albugami S, Althobaiti M, Alfouti M, Alrahimi J, Kinsara A, et al. (2020) Transcatheter Intervention for Late Complications after Aortic Coarctation Surgical Repair. J Clin Trials 10:402. doi: 10.35248/2167-0870.20.10.402

Copyright: © 2020 Alkashkari W, et al. This is an open-access article distributed under the terms of the Creative Commons Attribution License, which permits unrestricted use, distribution, and reproduction in any medium, provided the original author and source are credited.

Alkashkari W, et al.

OPEN OACCESS Freely available online

re-CoA which has been reported to be 10% to 41%, aneurysm at the treated segment which has been reported to be 5% and 51% and pseudoaneurysm formation at the anastomotic site (around 10% of cases overall) [9-11].

In addition to conventional open repair, transcatheter therapy with balloon angioplasty (BA) and/or stenting emerged as treatment alternatives for older children and adults with discrete area of native CoA. Late complications such as re-CoA, aneurysm and pseudoaneurysm formation can occur after transcatheter therapy, which may need further interventions [12].

MATERIALS AND METHODS

Types of initial repair

Since the first CoA repair done with end to end anastomosis; several modifications have been developed depending on the patient age and CoA anatomy (Figure 1A-1F).

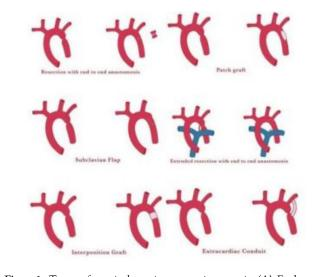

Figure 1: Types of surgical aortic coarctation repair. (A) End-to-end anastomosis, (B) Prosthetic patch aortoplasty, (C) Subclavian flap aortoplasty, (D) Extended end-to-end anastomosis, (E) Interposition graft, (F) Extra-anatomical aortic Bypass.

End-to-end anastomosis: This is the first surgical therapy documented for CoA, it was performed through a lateral thoracotomy [6,13]. The aorta is adequately mobilized and cross clamped proximal and distal to the CoA segment. Then the next step is to resect the CoA segment followed by a direct suture anastomosis of the remaining aortic arch and the descending aorta (end-to-end). The incidence of re-CoA is relatively high following this initial repair, with reported incidence rates of 41% to 51%. The occurrence of re-CoA is age-dependent and is highest if the surgery is performed in neonates. Given the high incidence of re-CoA, direct end-to-end anastomosis is not commonly used nowadays [14].

Prosthetic patch aortoplasty: Due to the high re-CoA rate following the end-to end anastomosis technique, physicians sought alternative surgical options to treat aortic CoA [15]. Patch augmentation, initially with Dacron, was used where the

aorta was incised longitudinally through the CoA segment on the lateral wall of the aorta and a prosthetic patch is sutured across the incision which enlarges the vessel diameter. Although the usage of Dacron grafts resulted in a lower rate of re-CoA, a high incidence of aortic aneurysm formation was observed with this technique (20% to 40%) [16]. The usage of polytetrafluoroethylene reduced the rate of aneurysm formation to 7%, but led to a higher re-CoA rate (25%) instead [17]. For these reasons, patch aortoplasty has mostly been abandoned for the treatment of simple CoA. However, it is still being used for complex cases that require aortic arch reconstruction.

Subclavian flap aortoplasty: In this technique the subclavian artery (SCA) is ligated close to the origin of the left vertebral artery. The flap is generated by an incision of the SCA that is extended down onto the aortic isthmus and across the CoA segment. The flap is then folded downwards and sutured into the incised aorta, enlarging the previously stenosed aorta [18]. The re-CoA rate of this technique seems to be relatively low when performed in older children (0-3%) [19-20]. However, when applied to neonates, re-CoA may occur in up to 23% [21]. Although sacrificing the SCA does not result in left arm ischemia, it may cause claudication in the long term.

Extended end-to-end anastomosis: In contrast to a direct end-toend anastomosis, the proximal clamp is placed across the aortic arch including the SCA or even the left carotid artery including the aortic arch. Distally, the aorta is clamped below the CoA segment. After ligation and division of the ductus arteriosus, the CoA segment is resected and the aortic arch is opened on its inferior aspect, followed by end-to-end anastomosis of the opened arch and the descending aorta [22]. The procedure can be performed with low peri-operative mortality and reports show relatively low re-CoA rates of 4% to 13% [23-27].

Interposition graft: This technique has been reserved for patients in whom outgrowth of the graft is not a concern, or in patients with long-segment CoA. After the aorta is cross-clamped and the CoA segment resected, a tube graft of either aortic homograft or Dacron is sewn into the aorta, creating an unobstructed path for blood. The main disadvantage of this technique is that it requires a longer cross-clamp time for two surgical anastomoses to be sewn, and the tube graft will not grow with the patient [28]. The short- and long-term results in adults are respectable: Yousif and colleagues reported a perioperative mortality of 0% and no re-CoA events during mean follow-up of 10 ± 7.6 years [29]. Comparable outcome has been reported by other groups [30].

Extra-anatomical aortic Bypass: This technique aims to provide additional blood flow to the distal aorta, however leaves the CoA segment in situ. This is generally performed via a median sternotomy, with cardiopulmonary bypass support [31,32]. Proximally, a prosthetic conduit is anastomosed to the ascending aorta or the SCA and is anastomosed to the descending aorta distally, thereby bypassing the CoA [33]. This technique is especially useful when concomitant cardiac procedures (such as aortic valve replacement or coronary artery bypass grafting) need to be performed as well [34].

INDICATIONS FOR REINTERVENTION AFTER CoA REPAIR

In the most recent 2018 AHA/ACC Guideline for the management of adults with congenital heart disease; the significant re-CoA was class I for re-intervention (Surgical repair or catheter-based stenting). Significant re-CoA has been defined as follows: upper extremity/lower extremity resting peak-to-peak gradient >20 mm Hg or mean Doppler systolic gradient >20 mm Hg; upper extremity/lower extremity gradient >10 mm Hg or mean Doppler gradient >10 mm Hg plus either decreased left ventricular systolic function or aortic regurgitation; upper extremity/lower extremity gradient >10 mm Hg or mean Doppler gradient >10 mm Hg with collateral flow. This should be coupled with anatomic evidence for CoA, typically defined by advanced imaging (Cardiac MRI or Cardiac CT). In the same guideline, BA for adults with re-CoA was class IIb and may be considered if stent placement is not feasible and surgical intervention is not an option [35]. Besides re-CoA, aneurysm formation is another complication after CoA repair that may require reintervention. The aneurysm usually develops at the site of the previous repair, but occasionally involves the ascending aorta, especially in the setting of BAV. The societal guidelines for CoA do not clearly define indications for the treatment of aneurysm formation after CoA repair; however, one may refer to the guidelines for the management and treatment of thoracic aortic aneurysms [36, 37]. For aortic arch aneurysms, surgical intervention is recommended at an aortic diameter of 55 mm or more. For descending aortic aneurysms, intervention is recommended for aortic diameter of 55 mm or more if treatment with transcatheter modalities is feasible. If transcatheter treatment is not possible, open surgical repair is indicated in patients with an aortic diameter of 60 mm or more. Whenever the aneurysm progress to aortic dissection and/or pseudo-aneurysm formation the mortality increases exponentially and immediate intervention with transatheter therapy or surgery is mandatory [38].

TRANSCATHETER THERAPY

Given high late complication rates necessitating reintervention in 5% to 50% of cases after repair, and the high mortality rate in redo repair compared to native CoA repair that ranges from 1% to 3%, but can be as high as 5% to 10% for patients with significant comorbidities such as significant coronary lesions, left ventricular dysfunction and peripheral vascular disease; the transcatheter therapy emerged as an attractive and less invasive alternative to surgery with good success rate and low mortality <1% [39].

Balloon angioplasty

BA has a high rate of re-CoA when used as the primary modality to repair a native CoA; However, the trend toward re-CoA is less when it is used to treat aortic re- CoA [39]. Multiple studies have demonstrated the sound outcome of BA for re-CoA [40,41]. The reported procedural success rate ranges from 80% to nearly 100% (42). Freedom from re-CoA after BA is quite variable, with reported rates of 6% to 53% [43]. The scar tissue at the site of the previous repair has a lower tendency for vascular remodeling, thus leading to a lower rate of aneurysmal dilation after BA. Aortic wall injury occurs in approximately 1% to 2% of cases [42]. In young children, with a significant amount of aortic growth yet to take place, BA is the preferred treatment modality for re-CoA. BA may be also considered if stent placement is not feasible and surgical intervention is not an option.

Stenting for re-CoA

Stenting is considered advantageous when compared to BA alone; it improves luminal diameter, results in minimal residual PPG, and sustained hemodynamic benefit. It also can tack intimal flaps to the aortic wall potentially allowing healing to occur this way reducing the risk of dissection and aneurysm formation. Furthermore, stent implantation does prevent vascular recoil resulting in re-CoA [39]. Nowadays, BA with simultaneous stenting is considered to be the preferred treatment option for adolescent and adult patients with native or re-CoA. Since the first cases of CoA stenting were reported in the 1990s, the encouraging outcome of this procedure has been described in considerable numbers of individual series reporting both short-term and intermediate-term results [44,45]. In 2007, a large multi-center retrospective series was reported by the Congenital Cardiovascular Interventional Study Consortium (CCISC) on 565 procedures of stent implantation performed in 555 patients with CoA and re-CoA between 1989 and 2005 [46,47]. The success rate of reducing PPG to less than 20 mmHg was 98%. There was a mean ± standard deviation (SD) reduction of the PPG from 31.6 ± 16 to 2.7 ± 4.2 mmHg and an increase in diameter from 7.4 \pm 3.0 to 14.3 \pm 3.2 mm. Similar procedural success rate was reported recently for both native and re-CoA by Hartman et al. (1,612 patients) and Yang et al. (561 patients) [48,49]. Recently, the results of the Coarctation of the Aorta Stent Trial (COAST) trial, a study that aimed to assess the safety and efficacy of CP stents in children and adults with native or re-CoA were published [50]. During the two-year follow-up no deaths, serious adverse events or surgical interventions were reported. All patients experienced satisfactory post procedural results with low rates of complications including aneurysms (5.7%) and stent fracture (11% at 2 year) without loss of stent integrity, stent embolization, aortic wall injury, or re-CoA. Re-interventions (8.7%) that occurred during the two-year follow-up period were for stent re-dilatation in order to account for the patients' somatic growth and address of aneurysms. In the review by Hartman et al. the rate of aneurysms was 1.5%, stent fracture 1.6%, and reintervention 11%. Relatively similar findings were obtained by Yang et al. in his meta-analysis. It has been proposed that the use of covered stents reduces the risk of aneurysms, dissection, and rupture. The recently published, COAST II trial which is a multi-center, single arm trial using the covered CP stent for the treatment and/or prevention of Acute Wall Injury (AWI) in native or re-CoA associated with one or more of the following: acute or chronic aortic wall injury, nearly atretic descending aorta to 3 mm or less in diameter, genetic syndromes associated with aortic wall weakening (e.g., Marfan syndrome, Turner syndrome, familial BAV with ascending aortic aneurysm), or advanced age (60 years or older). A total of 158 patients were involved. The PPG decreased from 27 mmHg to 4 mmHg. The overall success rate was 92%. There was no AWI, repeat intervention or death [51]. However, in a randomized trial of 120 patients with severe native CoA, there was no difference in the rate of re-CoA and pseudoaneurysm formation after 31 months of follow-up between patients who underwent implantation using a bare metal stent and those with a covered stent and this result was similar to what previously has been published in case reports and small series [52]. Nevertheless, covered stents offer the advantage of excluding any stretch-induced wall trauma from the endoluminal aspect of the aorta, particularly in the catastrophic event of aortic rupture as revealed by COAST II trial.

RESULTS AND DISCUSSION

Technical aspects

The type of re-CoA is primarily dependent on the initial surgical approach. Other contributing factor is the presence of isthmus hypoplasia. In patients with direct end-to-end anastomosis surgery; the re-CoA tends to be focal (Figure 2) comparing to extended end-to-end anastomosis and subclavian flap aortoplasty (Figure 3). This is probably related to resection and repair/anastomosis of larger segment and it is related wide sutures line that heal with fibrosis.

Stenting for aneurysm/pseudoaneurysm

Aneurysms in the region of the previous repair and aneurysms remote from the repair carry a life-time risk of rupture. The

frequency of late aneurysms depends on the surgical era, the patient's age at operation, the postoperative interval, and the surgical technique employed [53]. It has been also suggested that an aneurysm may occur if all the pathological tissue is not resected during open surgical repair. Recent studies show the overall incidence of postoperative aneurysms to be 5% to 9%, with the lowest incidence reported after end-to-end anastomosis or after extraanatomic tube grafts and higher incidence with patch aortoplasty [54]. The average time to aneurysm formation has been reported to be up to 12 years after initial repair with a progressive increase in prevalence over time [55]. Emergency presentation is not uncommon with rupture associated with 7% mortality (Figure 4) [56]. Surgical repair carries higher mortality rate that ranges from 1% to 3%, but can be as high as 5% to 10% for patients with significant comorbidities [45]. Thoracic endovascular aortic repair (TEVAR) emerged as safe and effective alternative to surgery. Reports and studies have shown a procedural success rate of up to 100% (Figure 5) [57-59]. Potential complications are similar to those caused by BA or stent placement for re-CoA as described earlier. Endoleaks can occur due to suboptimal endograft apposition to the aortic wall, especially in cases of challenging anatomy. Another devastating complication that can occur in up to 10% of cases after stent graft implantation is spinal cord ischemia, leading to paraparesis or paraplegia [60].

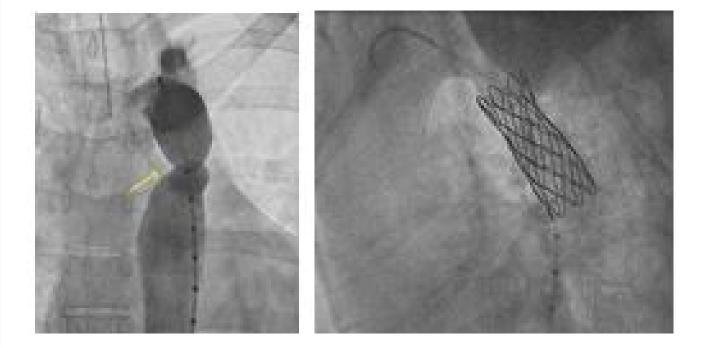

Figure 2: Patient with previous end-to-end anastomosis. (A) Aortogram shows focal re-CoA (arrow), (B) After CoA stenting.

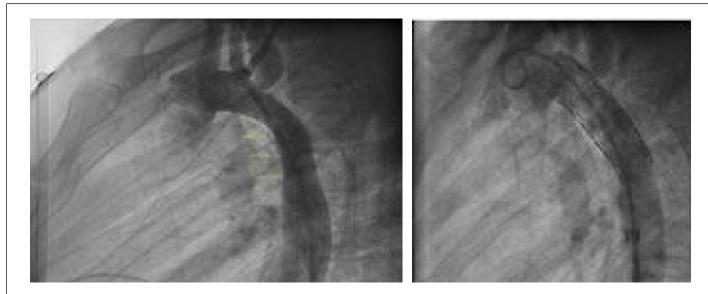

Figure 3: Patient with previous extended end-to-end anastomosis. (A) Aortogram shows long segment of re-CoA (arrows), (B) After CoA stenting.

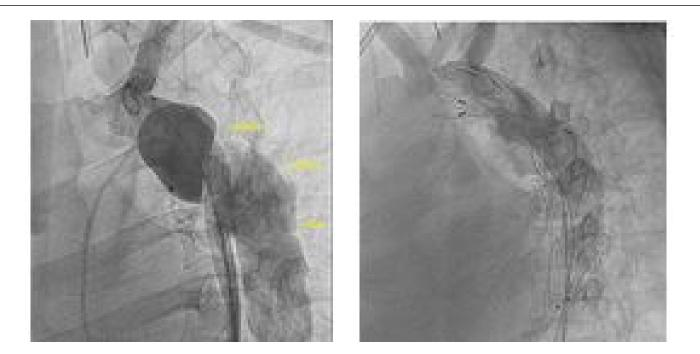

Figure 4: Patient with previous prosthetic patch aortoplasty. (A) Aortogram shows large pseudoaneurysm (arrows), (B) Post stent graft placement.

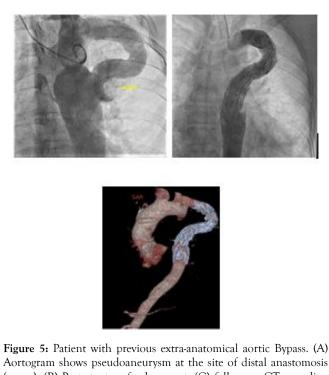

(arrow), (B) Post stent graft placement, (C) follow up CT, revealing pseudoaneurysm exclusion.

SURGICAL REPAIR

When transcatheter therapy is not successful or applicable, surgical repair remains the only treatment option left. This may include re-CoA involving the transverse arch or other anatomic variants not amenable to stent grafting or complications of stent grafting including uncontrollable endoleak or graft infection. The surgical repair depend upon the re-CoA type. Focal re-CoA may be undertaken via left thoracotomy, whereas more complex re-CoA involving large segment that may have concomitant aneurysmal disease or hypoplastic aortic arch may require open surgical repair. Redo surgery for aortic aneurysm not amenable for transcatheter therapy is challenging with a significant mortality (up to 15%) and morbidity rate (up to 45%) and should be done in highly specialized centre with high volume [61].

CONCLUSION

CoA is not uncommon and it is lifelong serious disease. Early intervention is associated with better outcomes. Surgical intervention at early childhoods is associated with various medical and surgical complications at long term follow up. Timely fashioned clinical follow up to detect such complications early and to be treated promptly before devastating complications such as aortic dissection and rupture occur. New advances in transcatheter therapy proved to be safe and effective and decrease the need for redo surgery and it is associated morbidity and mortality.

ACKNOWLEDGEMENT

Special acknowledge to Melissa G Beiruty, king Abdulaziz University Hospital

REFERENCES

- Reller MD, Strickland MJ, Riehle-Colarusso T, Mahle WT, Correa 1. A. Prevalence of congenital heart defects in metropolitan Atlanta, 1998-2005. J Pediatr. 2008;153:807-813.
- Hoffman JI, Kaplan S. The incidence of congenital heart disease. J 2. Am Coll Cardiol. 2002;39:1890-900.
- Donti A, Spinardi L, Brighenti M, Faccioli L, Leoni C, Fabi M, et 3. al. Frequency of intracranial aneurysms determined by magnetic resonance angiography in children (mean age 16) having operative or endovascular treatment of coarctation of the aorta (mean age 3). Am J Cardiol. 2015;116:630-633.
- Connolly HM, Huston J, Brown RD, Warnes CA, Ammash NM, 4. Tajik AJ. Intracranial aneurysms in patients with coarctation of the aorta: A prospective magnetic resonance angiographic study of 100 patients. Mayo Clin Proc. 2003;78:1491-1499.
- Campbell M. Natural history of coarctation of the aorta. Br Heart 5. J. 1970;32:633-640.
- Crafoord C, Nylin G. Congenital coarctation of the aorta and its 6. surgical treatment. J Thorac Cardiovasc Surg. 1945;14:347-361.
- Brickner ME, Hillis LD, Lange RA. Congenital heart disease in 7. adults. NEJM. 2000;342:256-263.
- 8 8- Webb G. Treatment of coarctation and late complications in the adult. Semin Thorac Cardiovasc Surg. 2005;17:139-142.
- 9. Bocelli A, Favilli S, Pollini I, Bini RM, Ballo P, Chiappa E, et al. Prevalence and long-term predictors of left ventricular hypertrophy, late hypertension, and hypertensive response to exercise after successful aortic coarctation repair. Pediatr Cardiol. 2013;34:620-629.
- 10. Canniffe C, Ou P, Walsh K, Bonnet D, Celermajer D. Hypertension after repair of aortic coarctation-a systematic review. Int J Cardiol. 2013;167:2456-2461.
- 11. Choudhary P, Canniffe C, Jackson DJ, Tanous D, Walsh K, Celermajer DS. Late outcomes in adults with coarctation of the aorta. Heart. 2015;101:1190-1195.
- 12. Alkashkari W, Albugami S, Hijazi ZM. Management of Coarctation of The Aorta in Adult Patients: State of The Art. Korean Circ J. 2019;49:298-313.
- 13. Gross R, Hufnagel C. Coarctation of the aorta. Experimental studies regarding its surgical correction. N Engl J Med 1945;233:287-293.
- 14. Simon, AB and Zloto, AE. Coarctation of the aorta. Longitudinal assessment of operated patients. Circulation. 1974;50:456-464.
- 15. Vossschulte K. Isthmusplastik zur Behandlung der Aortenisthmusstenose. Thoraxchirurgie. 1957;4:443-450.
- 16. Venturini A, Perna A, Bianchi G. Repair of coarctation of the thoracic aorta without resection. Patch graft aortoplasty. Follow-up study of 46 cases. J Cardiovasc Surg. 1978;19:49-54.
- Walhout RJ, Lekkerkerker J, Oron G, Hitchcock FJ, Meijboom 17 EJ, Bennink GB. Comparison of polytetrafluoroethylene patch aorto- plasty and end-to-end anastomosis for coarctation of the aorta. J Thorac Cardiovasc Surg. 2003;126:521-528.
- 18. Waldhausen JA, Nahrwold D. Repair of coarctation of the aorta with a subclavian flap. J Thorac Cardiovasc Surg 1966;51:532-533.
- 19. Pandey R, Jackson M, Ajab S, Gladman G, Pozzi M. Subclavian flap repair: review of 399 patients at median follow-up of fourteen years. Ann Thorac Surg. 2006;81:1420-1428.

- Barreiro CJ, Ellison TA, Williams JA, Durr ML, Cameron DE, Vricella LA. Subclavian flap aortoplasty: still a safe, reproducible, and effective treatment for infant coarctation. Eur J Cardiothorac Surg. 2007;31:649-653.
- Beekman RH, Rocchini A, Behrendt D, Bove EL, Dick M 2nd, Crowley DC, et al. Long-term outcome after repair of coarctation in infancy: Subclavian angioplasty does not reduce the need for reoperation. J Am Coll Cardiol. 1986;8:1406-1411.
- 22. Amato JJ, Rheinlander H, Cleveland R. A method of enlarging the distal transverse arch in infants with hypoplasia and coarctation of the aorta. Ann Thorac Surg. 1977;23:261-263.
- 23. Thomson JDR, Mulpur A, Guerrero R, Nagy Z, Gibbs JL,WattersonKG. Outcome after extended arch repair for aortic coarctation. Heart. 2006;92:90-94.
- 24. Hager A, Schreiber C, Nutzl S, Hess J. Mortality and restenosis rate of surgical coarctation repair in infancy: A study of 191 patients. Cardiology. 2009;112:36-41.
- 25. Burch PT, Cowley CG, Holubkov R, Null D, Lambert LM, Kouretas PC, et al. Coarctation repair in neonates and young infants: Is small size or low weight still a risk factor? J Thorac Cardiovasc Surg. 2009;138:547-552.
- Tabbutt S, Nicolson SC, Dominguez TE, Wells W, Backer CL, Tweddell JS, et al. Perioperative course in 118 infants and children undergoing coarctation repair via a thoracotomy: A prospective, multicenter experience. J Thorac Cardiovasc Surg. 2008;136:1229-1236.
- 27. Wright GE, Nowak CA, Goldberg CS, Ohye RG, Bove EL, Rocchini AP. Extended resection and end-to-end anastomosis for aortic coarctation in infants: Results of a tailored surgical approach. Ann Thorac Surg. 2005;80:1453-1459.
- 28. Gross RE. Treatment of certain aortic coarctations by homologous grafts; a report of nineteen cases. Ann Surg. 1951;134:753-768.
- Yousif A, Kloppenburg G, Morshuis WJ. Repair of adult aortic coarctation by resection and interposition grafting. Interact Cardiovasc Thorac Surg. 2016;23:526-630.
- Charlton-Ouw KM, Codreanu ME, Leake SS, Heijmen R. Open repair of adult aortic coarctation mostly by a resection and graft replacement technique. J Vasc Surg. 2015;61:66-72.
- Heinemann MK, Ziemer G, Wahlers T, Köhler A, Borst HG. Extraanatomic thoracic aortic bypass grafts: indications, techniques, and results. Eur J Cardiothorac Surg. 1997;11:169-175.
- 32. Almeida de Oliveira S, Lisboa LA, Dallan LA, Dallan LA, Abreu F CA, Rochitte CE, et al. Extraanatomic aortic bypass for repair of aortic arch coarcta- tion via sternotomy: midterm clinical and magnetic resonance imaging results. Ann Thorac Surg. 2003;76:1962-1966.
- 33. Grinda JM, Mace L, Dervanian P, Folliguet TA, Neveux JY. Bypass graft for complex forms of isthmic aortic coarctation in adults. Ann Thorac Surg. 1995;60:1299-1302.
- 34. Bartoccioni S, Giombolini C, Fiaschini P, Martinelli G, Fedeli C, Di Lazzaro D, et al. Aortic coarctation, aortic valvular stenosis, and coronary artery disease: Combined one-stage surgical therapy operation. J Card Surg. 1995;10:594-596.
- 35. Stout KK, Daniels CJ, Aboulhosn JA, Bozkurt B, Broberg CS, Colman JM, et al. 2018 AHA/ACC guideline for the management of adults with congenital heart disease. J Am Coll Cardiol. 2019;73:1494-1563.
- 36. Erbel R, Aboyans V, Boileau C, Bossone E, Di Bartolomeo R, Eggebrecht H, et al. 2014 ESC Guidelines on the diagnosis and treatment of aortic diseases: Document covering acute and chronic aortic diseases of the thoracic and abdominal aorta of the adult. The Task Force for the Diagnosis and Treatment of Aortic

Diseases of the European Society of Cardiology (ESC). European Heart Journal. 2014;35:2873-2926.

- 37. Hiratzka LF, Bakris GL, Beckman JA, Bersin RM, Carr VF, Casey DE Jr, et al. 2010 ACCF/AHA/AATS/ACR/ASA/SCA/SCAI/SIR/STS/ SVM guidelines for the diagnosis and management of patients with Thoracic Aortic Disease: a report of the American College of Cardiology Foundation/American Heart Association Task Force on Practice Guidelines, American Association for Thoracic Surgery, American College of Radiology, American Stroke Association, Society of Cardiovascular Anesthesiologists, Society for Cardiovascular Angiography and Interventions, Society of Interventional Radiology, Society of Thoracic Surgeons, and Society for Vascular Medicine. Circulation. 2010;121:266-369.
- Khavandi A, Bentham J, Marlais M, Martin RP, Morgan GJ, Parry AJ, et al. Transcatheter and endovascular stent graft management of coarctation-related pseudoaneurysms. Heart. 2013;99(17): 1275-1281.
- 39. Suradi H, Hijazi ZM. Current management of coarctation of the aorta. Glob Cardiol Sci Pract. 2015;2015:44-54.
- 40. Feltes TF, Bacha E, Beekman RH, Cheatham JP, Feinstein JA, Gomes AS, et al. Indications for cardiac catheterization and intervention in pediatric cardiac disease: A scientific statement from the American Heart Association. Circulation. 2011;123:2607-2652.
- Saxena A. Recurrent coarctation: Interventional techniques and results. World J Pediatr Congenit Heart Surg. 2015;6:257–265.
- 42. Reich O, Tax P, Bartakova H, Tomek V, Gilík J, Lisy J, et al. Longterm (up to 20 years) results of percutaneous balloon angioplasty of recurrent aortic coarctation without use of stents. Eur Heart J. 2008;29:2042-2048.
- 43. Yetman AT, Nykanen D, McCrindle BW, Sunnegardh J, Adatia I, Freedom RM, et al. Balloon angioplasty of recurrent coarctation: A 12- year review. J Am Coll Cardiol. 1997;30:811-816.
- O'Laughlin MP, Perry SB, Lock JE, Mullins CE. Use of endovascular stents in congenital heart disease. Circulation. 1991;83:1923-1939.
- 45. Beckmann E, Jassar AS. Coarctation repair-redo challenges in the adults: what to do. J Vis Surg. 2018 Apr 23;4:76-85.
- 46. Forbes TJ, Moore P, Pedra C, Zahn EM, Nykanen D, Amin Z, et al. Intermediate follow-up follow- ing intravascular stenting for treatment of coarctation of the aorta. Catheter Cardiovasc Interv 2007;70:569-577.
- 47. Forbes TJ, Garekar S, Amin Z, Zahn EM, Nykanen D, Moore P, et al. Procedural results and acute complications in stenting native and recurrent coarctation of the aorta in patients over 4 years of age: A multi-institutional study. Catheter Cardiovasc Interv. 2007;70:276-285.
- Hartman EM, Groenendijk IM, Heuvelman HM, Roos-Hesselink JW, Takkenberg JJ, Witsenburg M. The effectiveness of stenting of coarctation of the aorta: A systematic review. EuroIntervention. 2015;11:660-668.
- 49. Yang L, Chua X, Rajgor DD, Tai BC, Quek SC. A systematic review and meta-analysis of outcomes of transcatheter stent implantation for the primary treatment of native coarctation. Int J Cardiol. 2016;223:1025-1034.
- Meadows J, Minahan M, McElhinney DB, McEnaney K, Ringel R. COAST Investigators. Intermediate outcomes in the prospective, multicenter coarctation of the aorta stent trial (COAST). Circulation. 2015;131:1656-1664.
- 51. Taggart NW, Minahan M, Cabalka AK, Cetta F, Usmani K, Ringel RE. COAST II Investigators. Immediate outcomes of covered stent placement for treatment or prevention of aortic wall injury

associated with coarctation of the aorta (COAST II).JACC Cardiovasc Interv. 2016;9:484.493.

- 52. Sohrabi B, Jamshidi P, Yaghoubi A, Habibzadeh A, Hashemi-Aghdam Y, Moin A, et al. Comparison between covered and bare Cheatham-Platinum stents for endovascular treatment of patients with native post-ductal aortic coarctation: Immediate and intermediate-term results. JACC Cardiovasc Interv. 2014;7:416-423.
- 53. Piciucchi S, Goodman LR, Earing M, Nicolosi A, Almassi H, Tisol W, et al. Aortic aneurysms: Delayed complications of coarctation of the aorta repair using Dacron patch aortoplasty. J Thorac Imaging 2008;23:278-283.
- 54. Knyshov GV, Sitar LL, Glagola MD, Atamanyuk MY. Aortic aneurysms at the site of the repair of coarctation of the aorta: a review of 48 patients. Ann Thorac Surg. 1996;61:935–939.
- 55. Celermajer DS, Greaves K. Survivors of coarctation repair: fixed but not cured. Heart. 2002;88:113-114.
- Cohen M, Fuster V, Steele PM, Driscoll D, McGoon DC. Coarctation of the aorta. Long-term follow-up and prediction of outcome after surgical correction. Circulation 1989;80:840–845.

- 57. Bell RE, Taylor PR, Aukett M, Young CP, Anderson DR, Reidy JF. Endoluminal Repair of Aneurysms Associated With Coarctation. Ann Thorac Surg. 2003;75:530-533.
- 58. Parsa P, Eidt J, Rios A, Gable D, Vasquez J Jr. Case Report: An Innovative Endovascular Technique for Repair of Descending Thoracic Aortic Aneurysm following an Open Coarctation Repair. Ann Vasc Surg. 2018;46:205.
- 59. Gawenda M, Aleksic M, Heckenkamp J, Krüger K, Brunkwall J. Endovascular repair of aneurysm after previous surgical coarctation repair. J Thorac Cardiovasc Surg. 2005;130:1039-1043.
- 60. Scott DA, Denton MJ. Spinal cord protection in aortic endovascular surgery. Br J Anaesth. 2016;117 Suppl 2:26-31.
- 61. Hörmann M, Pavlidis D, Brunkwall J. Long-term results of endovascular aortic repair for thoracic pseudoaneurysms after previous surgical coarctation repair. Interact Cardiovasc Thorac Surg. 2011;13:401–404.