Case Report Open Access

# Primitive Gallbladder Tuberculosis

Ahmed Guirat<sup>1\*</sup>, Haitham Berjab<sup>1</sup>, Sameh Ellouz<sup>2</sup>, Ayman Trigui<sup>1</sup>, Tahia Boudaouara<sup>2</sup> and Mohamed Issam Beyrouti<sup>1</sup>

<sup>1</sup>Department of general surgery, Habib Bourguiba Hospital 3029, Sfax, Tunisia

<sup>2</sup>Department of pathology, Habib Bourguiba Hospital 3029, Sfax, Tunisia

### **Abstract**

Gallbladder tuberculosis is an exceedingly rare disease. We present a new case of apatient who underwent surgery with the preoperative diagnosis of cholelithiasis. Diagnosis of gallbladder tuberculosis was obtained with the histologic examination of the frozen section. A correct preoperative diagnosis of Gallbladder tuberculosis is difficult, and it may be confused with different gallbladder diseases.

# Keywords: Tuberculosis; Gallbladder; Cholelithiasis

## **Case Report**

A 74-year-old woman presented with a 15-day history of right upper abdominal pain. No fever, jaundice, or weight loss were reported. Physical examination was entirely normal apart from slight tenderness in the right upper quadrant. There was no evidence of peripheral lymphadenopathy or hepatosplenomegaly. Liver enzymes, hematological parameters, and chest X-ray were normal. Abdominal ultrasound revealed a gallbladder with many gallstones and dilated bile ducts to 10 mm without an identified obstacle (Figure 1).

The patient was operated by laparoscopy for cholecystectomy. Exploration per operatively showed a pseudotumoral aspect of the gallbladder with diffuse thickened wall. So that, it was decided to convert into right subcostal laparotomy. Cholecystectomy was performed and peroperative cholangiography was normal. As the possibility of malignancy was suspected, the frozen section was sent, which demonstrated features of acute cholecystitis; no malignant cells were seen. The postoperative course was uncomplicated. Histopathological examination found a caséofolliculaire tuberculosis of the gallbladder in calculous cholecystitis (Figure 2 and Figure 3).

A complete course of anti-tubercular treatment was administered for 6 months (4 drugs during 2 months: Isoniazid: 4 mg/kg per day, rifampicin: 10 mg/kg per day, pyrazinamide: 25 mg/kg per day and

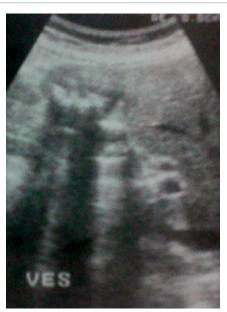

Figure 1: Ultrasound: cholelithiasis.

ethambutol: 20 mg/kg per day; and 2 drugs: INH, rifampicin for the next 4 months). The patient remained asymptomatic after 3 years of follow-up.

# Discussion

Described since 1870 by Gaucher, the gallbladder tuberculosis (GT)

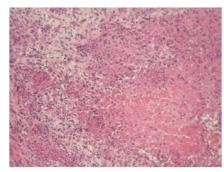

Figure 2: Tuberculoid granuloma with caseous necrosis in the center and two multinucleated giant cells (X200).

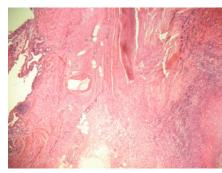

Figure 3: To the right: inflammatory reaction granulomatous and necrotizing at the level of the gallbladder wall; to the left the biliary epithelium (X50).

\*Corresponding author: Dr. Ahmed Guirat, BP 12 Bureau de poste Sfax Jadida 3029, Sfax Tunisie, Tel: 00216 21 019 400; E-mail: ahmedguirat@yahoo.fr

Received November 14, 2011; Accepted December 08, 2011; Published December 13, 2011

Citation: Guirat A, Berjab H, Ellouz S, Trigui A, Boudaouara T, et al. (2011) Primitive Gallbladder Tuberculosis. Virology & Mycology 1:101. doi:10.4172/2161-0517.1000101

Copyright: © 2011 Guirat A, et al. This is an open-access article distributed under the terms of the Creative Commons Attribution License, which permits unrestricted use, distribution, and reproduction in any medium, provided the original author and source are credited.

is extremely rare. It represents 1% of abdominal tuberculosis [3,4]. Less than 120 cases have been reported in the literature [1-4]. Generally speaking, the gallbladder mucosa is highly resistant to tubercular infection, possibly due to the inhibitory effect of concentrated bile acids in the gallbladder lumen and to high alkalinity of bile [1,5,6]. Cholelithiasis and cystic duct obstruction are considered the most important factors in the development of gallbladdertuberculosis [1,7,8]. As almost, all reported cases have co-existent gallstones. Literature review revealed only three case reports of tuberculous cholecystitis without associated gall stones or common bile duct obstruction [9]. The infection usually spreads via the hematogenous route or from adjacent caseating lymph nodes or peritoneal tubercles [1,5,10]. There is no exact statistics in the literature about the association between GT and hepatic tuberculosis.

GT occurs most commonly in women over 30 years of age [1,7], quite similarly, our patient was a 74-year-old lady with cholelithiasis. Pre-operative diagnosis of GT is difficult, more so in calculous cholecystitis, as most of the symptoms are attributed to gallstones and the diagnosis is usually made on histological examination of the gall bladder specimen after cholecystectomy [10,11]. Effectively, there is no pathognomonic presentation of GT witch may present with features of cholecystitis, a gallbladder mass, with obstructive jaundice due to associated enlarged pericholedochal lymph nodes [12-14] and with non-specific systemic symptoms such as abdominal pain, weight loss, low-grade fever, anorexia, vomiting and abdominal mass [5,6].

Ultrasound examination of GT is non-specific [15]. Xiu-Fang Xu and al. [4] had described the computed tomography (CT) findings of gallbladder tuberculosis and correlated them with pathologic findings. So that GT has various CT manifestations, and the enhanced CT findings are well matched with pathological features. Three different CT findings were reported: micronodular lesion of the gallbladder wall, a thickened wall and a gallbladder mass. The micronodular type of GT may mimic gallbladder polyp or early carcinoma on CT. But early gallbladder carcinoma with a polypoid mass is typically larger than 1cm in the short diameter [16], and gallbladder polyp is usually a narrow-based lesion, which is different from the CT findings of GT. While, for the two remaining types, the diagnosis of GT should be suggested on an irregularly thickened gallbladder wall or a gallbladder wall mass with multiple-focus necrosis or calcifications accompanied by the typical CT findings of abdominal tuberculosis [4].

The treatment of gallbladder tuberculosis is based on antitubercular chemotherapy based on an attack treatment involving 2 months associating isoniazid (5mg/kg), rifampicin (10mg/kg) and pyrazinamide (25-30mg/kg), followed by maintenance therapy for 4 months of isoniazid and rifampicin [17], and cholecystectomy when there are symptomatic gallstones. However, the problem of the diagnosis of GT is obvious as all the signs, symptoms and investigations are nonspecific. Ironically, postoperative histopathological confirmation becomes the greatest tragedy of diagnosis because a condition that is curable medically has to follow surgery unavoidably specially in the case without associated gallstones [9,18].

In conclusion we emphasize that GT has no pathognomonic diagnostic imaging features and the diagnosis is usually made on histological examination of the gallbladder specimen after cholecystectomy. The question is how to confirm the diagnosis in the case of acalculous gallbladder tuberculosis without histological proof?

### References

 Abu-Zidan FM, Zayat I (1999) Gallbladder tuberculosis (case report and review of the literature). Hepatogastroenterology 46: 2804-2806.

- Saluja SS, Ray S, Pal S, Kukeraja M, Srivastava DN, et al. (2007) Hepatobiliary and pancreatic tuberculosis: a two decade experience. BMC Surg 7: 10.
- Kumar K, Ayub M, Kumar M, Keswani NK, Shukla HS (2000) Tuberculosis of the gallbladder. HPB Surg 11: 401–404.
- Xu XF, Yu RS, Qiu LL, Shen J, Dong F, et al. (2011) Gallbladder Tuberculosis: CT findings with histopathologic correlation. Korean J Radiol 12: 196–202
- Yu R, Liu Y (2002) Gallbladder tuberculosis: case report. Chin Med J 115: 1259–1261.
- Kapoor S, Sewkani A, Naik S, Sharma S, Jain A, et al. (2006) Myriad presentations of gall bladder tuberculosis. Indian J Gastroenterol 25: 103-104.
- Duan JG, Liu CL, Chen Y (1992) One case of gall bladder tuberculosis. Clin J Radiol 26: 379-380.
- Jain R, Sawhney S, Bhargava D, Berry M (1995) Gallbladder tuberculosis: sonographic appearance. J Clin Ultrasound 23: 327-379.
- Tanwani R, Sharma D, Chandrakar SK (2005) Tuberculosis of gall bladder without associated gallstones or cystic duct obstruction. Indian J Surg 67: 45–46
- Essop AR, Posen JA, Hodkinson JH, Segal I (1984) Tuberculosis hepatitis: A clinical review of 96 cases. Q J Med 53: 465-477.
- Eroukhmanoff P, Bazelly B, Cohen-Solal JL, Milleron B, Favre M, et al. (1982)
  Tuberculosis of the gallbladder: About one case with histological identification.
  Nouvelle Presse Medicale 11: 3795-3796.
- De Melo VA, De Melo GB, Silva RL, Piva N, Almeida ML (2004) Tuberculosis of the cystic duct lymph node. Braz J Infect Dis 8: 112-114.
- Ben RJ, Young T, Lee HS (1995) Hepatobiliary tuberculosis presenting as a gallbladder tumour. Scand J Infect Dis 27: 415-417.
- El-Sarsour E (2007) TB of the Gall Bladder Causing Biliary Obstruction- An Unusual Case: Case Report with Review of the Literature. Jordan Med J 41: 179-183.
- Soufi M, Benamer S, Chad B (2011) Pseudotumoral gallbladder tuberculosis. Rev Med Interne 32: e32–33.
- Kim SJ, Lee JM, Lee JY, Choi JY, Kim SH, et al. (2008) Accuracy of preoperative T-staging of gallbladder carcinoma using MDCT. AJR 190: 74-80.
- El Malki HO, Benkabbou A, Mohsine R, Ifrine L, Belkouchi A, et al. (2006)
  Gallbladder tuberculosis. Can J Surg 49: 135-136.
- Mukherjee S, Ghosh AK, Bhattacharya U (2001) Tuberculosis of gallbladder problem of diagnosis. Indian J Tub 48: 151-152.