

Clinical Image Open Access

Focal Fibrous Hyperplasia

Hector R Martinez Menchaca¹ and Gerardo Rivera Silva^{2*}

¹Department of Orthodontics, Pediatric Dentistry and Special Care, University of Louisville, USA

²Department of Health Sciences, University of Monterrey, Mexico

*Corresponding author: Gerardo Rivera Silva, Department of Health Sciences, University of Monterrey, Av. I. Morones Prieto # 4500 Pte, San Pedro Garza Garcia, 66238, NL, Mexico, Tel: 52 81 8215-1446; E-mail: gerardo.rivera@udem.edu

Rec date: Feb 11, 2016, Acc date: Feb 29, 2016, Pub date: Mar 02, 2016

Copyright: © 2016 Martinez Menchaca HR, et al. This is an open-access article distributed under the terms of the Creative Commons Attribution License, which permits unrestricted use, distribution, and reproduction in any medium, provided the original author and source are credited.

Clinical Image

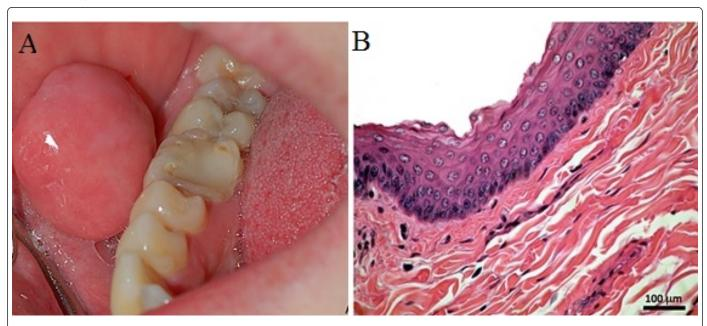

Figure 1: A. Asymptomatic nodular tumor in the oral cavity; B. Histological analysis.

A 16-year-old male presented with an asymptomatic nodular tumor in the oral cavity. Patient history revealed the spontaneous appearance of a mass, with exponential growth, 1 year prior to examination. Oral examination revealed a nodular tumor, soft and painless to palpation, similar in colour to the normal buccal mucosa. Mass location was alongside patient bite line (Figure 1A). Preoperative oral cancer

examination using a three distinct colour wavelength fluorescence and reflectance technology system resulted negative. Histological analysis showed a nodular mass of fibrous tissue covered by stratified squamous epithelium (Figure 1B). The clinical diagnosis resulted in a focal fibrous hyperplasia. Surgical removal of oral fibroma was performed using a Er; Cr: YSGG, 2780 nm laser.