

#### **Research Article**

**Open Access** 

# Effect of Vitamin C and Vitamin E on Mercuric Chloride -Induced Reproductive Toxicity in Male Rats

#### Muthu K<sup>1</sup> and Krishnamoorthy P<sup>2\*</sup>

<sup>1</sup>Department of Zoology, Raja Serfoji College, Thanjavur-622 404, Tamil Nadu, India <sup>2</sup>Department of Biotechnology, J. J.College of Arts and Science, Pudukottai-622 404, Tamil Nadu, India

#### Abstract

To evaluate the protective effects of Vitamin C and Vitamin E against Mercuric chloride -induced reproductive toxicity and to study the mechanisms underlying these effects. Male Wistar rats were orally administered mercuric chloride (10 mg/100 gm b.wt) (10 mg/100 gm b.wt) of mercuric chloride + (40 mg/100 gm b.wt) of Vitamin C and (10 mg/100 gm b.wt) of mercuric chloride + (20 mg/100 gm b.wt) of Vitamin E were administered orally to male albino rats for 30 days. Treatments with either Vitamin C or Vitamin E resulted in a significant protection of reproductive function. Both vitamins reduced the extent of mercuric chloride-induced reproductive toxicity, as evidenced by decrease in sperm abnormality and increase in sperm motility. Mercuric chloride-induced alterations in testis lipid peroxidation (MDA) were also markedly improved by test vitamins. In groups, where mercuric chloride was combined with either Vitamin C or Vitamin E (SOD), reduced glutathione (GSH), and catalase (CAT) were significantly elevated compared to the mercuric chloride-treated group. The results provide further insight into the mechanisms of mercuric chloride-induced reproductive toxicity and to the mercuric chloride-induced reproductive toxicity and the further insight into the mechanisms of mercuric chloride-induced streated group. The results provide further insight into the mechanisms of mercuric chloride-induced reproductive toxicity and confirm the antioxidant potential of both Vitamin C and Vitamin E.

**Keywords:** Mercuric chloride; Testicular toxicity; Protection; Male rats; Testis; Oxidative stress; Antioxidants; Vitamin C; Vitamin E

#### Introduction

Mercury is a naturally occurring metal, which can exist in several forms. Metallic mercury is a shiny, silver-white, odorless liquid, which forms a colorless, odorless gas if heated. Mercury combines with other elements such as chlorine, sulfur, or oxygen to form inorganic mercury compounds or salts, which are usually white solids. Mercury also combines with carbon to make organic mercury compounds, the most common of which is methyl mercury [1].

Historically, mercuric chloride (HgCl<sub>2</sub>) pollution has posed a serious health hazard to humans. Mercuric chloride (HgCl<sub>2</sub>) from industries surrounding the area was discharged directly into the bay, producing elevated levels in fish [1]. The extreme morbidity and mortality in humans who consumed these fish clearly demonstrated the relationship between HgCl, ingestion and human health. Adverse effects of HgCl, on fish-eating mammals have also been reported [2], suggesting a link between environmental HgCl, and wildlife health. Although strict regulations now limit the discharge of HgCl<sub>2</sub> directly into bodies of water, indirect contamination continues. Augmented output of airborne HgCl, from anthropogenic sources, such as coalfired utilities and the burning of municipal wastes are likely to be responsible for observed increases in atmospheric levels [3]. Although controversial, reports have indicated that exposure to HgCl, might impair male reproductive health. For example, several reports have indicated that HgCl<sub>2</sub> ingestion can cause reduced spermatogenesis and steroidogenesis in rodents [4].

Inorganic mercury-induced testicular damage is a known fact in experimental animals [5]. In humans, mercury induces loss of libido [6], hypospermia, astheno-spermia and teratospermia [7]. Owing to the relative spermiotoxicity of  $HgCl_2$ , almost all patients under chemotherapy will show temporary or permanent azoospermia. The damage to both spermatogenesis and testicular endocrine function can be temporary or permanent base on the applied dose of  $HgCl_2$  [8]. Testicular damage is also developed in various animal species [9,10].

Within days of HgCl<sub>2</sub> injection, animals develop severe testicular damage, which is characterized by spermatogenic damages, germ cell apoptosis, Leyding cell dysfunction and testicular steroidogenic disorder [10].

Many environmental contaminants have been reported to disturb the pro-oxidant or antioxidant balance of the cells thereby inducing oxidative stress [11]. Oxidative stress in biological systems originates as the result of an imbalance between the generation of oxidizing species and cellular antioxidant defences [11,12]. The radical chain reaction of lipid peroxidation appears to be a continuous physiological process. The process, if out of control, can alter essential cell functions to cell death [13]. Oxidative stress has been shown to mediate the HgCl<sub>2</sub> -induced reproductive toxicity [14].

A major contributor to non-enzymatic protection against lipid peroxidation (LP) is vitamin E and vitamin C, a known free radical scavenger [12]. Vitamin E as a lipid soluble, chain breaking antioxidant [13] plays a major role against oxidative stress, and prevents the production of lipid peroxides by scavenging free radicals in biological membranes [15]. Vitamin C, an endogenous water-soluble natural antioxidant, chain breaking antioxidant and is found in both intra cellulary and extra cellularly [16]. It prevent lipid peroxidation due to peroxy radicals, protects against DNA damage by hydrogen peroxide radical. Vitamin E and Vitamin C have been widely investigated due to

\*Corresponding author: Krishnamoorthy P, Department of Biotechnology, J. J.College of Arts and Science, Pudukottai-622 404, Tamil Nadu, India, E-mail: sindhues.muthu15@gmail.com

Received June 18, 2012; Accepted August 29, 2012; Published August 31, 2012

Citation: Muthu K, Krishnamoorthy P (2012) Effect of Vitamin C and Vitamin E on Mercuric Chloride -Induced Reproductive Toxicity in Male Rats. Biochem Pharmacol 1:102. doi:10.4172/2167-0501.1000102

**Copyright:** © 2012Muthu K, et al. This is an open-access article distributed under the terms of the Creative Commons Attribution License, which permits unrestricted use, distribution, and reproduction in any medium, provided the original author and source are credited.

its action against oxidative stress [17], its protective role on biological membranes [18].

The administration of antioxidants such as vitamin E [19], or vitamin C [14] has been reported to prevent different  $HgCl_2$ -associated side effects. On the other hand, the mechanism of  $HgCl_2$ -induced testicular toxicity is not quite understood yet and protective remedies against  $HgCl_2$ -induced testicular damage are scarce. This investigation was set to evaluate the protective effects of Vitamin C and Vitamin E against  $HgCl_2$ -induced testicular toxicity in male rats and to study the mechanisms underlying these effects.

#### Materials and Methods

#### Chemicals

Mercuric chloride, Vitamin C, Vitamin E, Thiobarbituric acid, reduced glutathione, 5,5-dithiobis (2- nitrobenzoic acid), Folin's reagent, epinephrine, SOD enzyme,  $H_2O_2$  and bovine serum albumin were obtained from Sigma Chemical Co., Mumbai, India. All other chemicals were obtained from local commercial suppliers.

#### **Experimental animals**

Twelve - week-old adult Wister albino male rats weighing between 175 - 225g, along with supplies of their standard diet, were obtained from animal house centre of "Jawaharlal Nehru Institute of Post Graduate Medical Educations and Research" (JIPMER), Pondicherry. The study design was approved "Animal ethic committee" J. J. College of Arts and Science, Pudukottai, Tamil nadu, India.

#### **Treatment regime**

Animals were divided into six groups of six rats each for 30 days. Group I was received distilled water and served as the control. Group II was administered mercuric chloride (10 mg/100 gm. b.wt). Group III received mercuric chloride (10 mg/100 gm b.wt) and Vitamin C (40 mg/100 gm b.wt), Group IV was administered mercuric chloride (10 mg/100 gm. b.wt) and Vitamin E (30 mg/100 gm. b.wt), Group V was received (40 mg/100 gm b.wt) of Vitamin C and Group VI was administered (30 mg/100 gm. b.wt) of Vitamin E.

#### Sample preparation

Following diethyl ether anesthesia, blood was collected from the retro-orbital plexus [20]. Following sacrifice, testes and epididymis were removed and weighed. The organ weight/body weight ratio x 100 was calculated and expressed as a relative organ weight. For histopathological examination, one testis was immediately fixed in 10% buffered formalin. For biochemical determination, another testis was homogenized in ice-cold KCl<sub>4</sub> (150 mM). The ratio of tissue weight to homogenization buffer was 1:10. From the latter, suitable dilutions for determination of the levels of GSH, LP product MDA, total proteins, and activities of SOD and CAT were prepared in suitable different buffers. To obtain serum, blood was collected in centrifuge tubes and centrifuged in a refrigerated centrifuge (4°C) at 3000 r.p.m. for 20 minutes.

#### Sperm motility, sperm count and abnormality test

After removing each epididymis, it was immediately weighed, minced in 5ml of physiological saline and then incubated at 37°C for 30 minutes to allow sperms to swim from the epididymal tubules. After mixing, one drop was placed onto a warm microscope slide and cover slip was placed over the droplet. The percentage of motile sperm was recorded with a phase contrast microscope at 400X magnification. The cover slip was removed and sperms were allowed to air dry and then stained with 1% eosin and examined for morphology abnormalities. Three hundred sperm from different fields were examined with a phase contrast microscope. Total sperm number was determined by using a Neubauer hemocytometer by a method of Yokoi et al. [21]. The total number of sperm per gram of epididymis was then calculated.

#### Biochemical assays and histopathology

The GSH content of testis homogenate was determined using the method described by Van Dooran et al. [22]. The GSH determination method is based on the reaction of Ellman's reagent 5, 5-dithiobis (2nitrobenzoic acid) (DTNB) with the thiol group of GSH at pH 8.0 to produce 5-thiol-2- nitrobenzoate, which is yellow. Malondialdehyde (MDA) is the most abundant individual aldehyde resulting from lipid peroxidation (LP) breakdown in biological systems and is used as an indirect index of LP [23]. Determination of MDA in biological materials, as described in Uchiyama and Mihara [24], is based on its reaction with thiobarbituric acid (TBA) to form a pink complex with absorption maximum at 535 nm. The activity of SOD enzyme in testis homogenate was determined according to the method described by Sun and Zigman [25]. This method is based on the ability of SOD to inhibit the auto-oxidation of epinephrine to adrenochrome and other derivatives at alkaline pH. These derivatives can easily be monitored in the near-UV region of the absorption spectrum. CAT activity was determined by measuring the exponential disappearance of H<sub>2</sub>O<sub>2</sub> at 240 nm and expressed in units/mg of protein as described by Aebi [26]. The total protein content of testis was determined according to the Lowry method as modified by Peterson [27]. Absorbance was recorded using Shimadzu recording spectrophotometer (UV-160) in all measurements. For the histological examinations, pieces of testis were fixed in 10% neutral phosphate-buffered formalin and hydrated tissue sections, 5µm in thickness, were stained with Hematoxylin and Eosin. The sections were examined under a Nikon light microscope.

#### **Testosterone levels**

Serum was collected by allowing trunk blood to clot overnight at 4°C. Interstitial fluid was collected into a centrifuge tube by perforating the tunica albuginea at the distal pole of the testis several times with a needle and centrifuging at  $54 \times g$  at 0°C for 15 min [28]. Samples were stored at  $-20^{\circ}$ C. For each rat, testosterone levels in trunk blood and in the interstitial fluid of the testes were measured using fully automated chemiluminescence analyser at Vivek laboratories, Nagarkovil, Tamil nadu, India.

#### Statistical analysis

The results were expressed as Mean  $\pm$  SD, and statistical analysis was performed using Student "t" test.

#### Results

#### Effects of HgCl, on the weights of reproductive organs

Administration of  $HgCl_2$  individually treated rats showed significantly (p<0.05) decreased relative weights of the testes (Figure 1a) and epididymis (Figure 1b). However, No significant changes were observed in the relative weights of testes and epididymis in animal groups treated with a combination of Vitamin C or Vitamin E and HgCl, treatment (Figure 1a and 1b).

### Protective effect of Vitamin C and Vitamin E on sperm parameters

The number of sperm per gm of epididymis was significantly reduced (P<0.01) in the HgCl<sub>2</sub> a lonely treated rats (Figure 2a). A combination of HgCl<sub>2</sub> with Vitamin C had no effect on this parameter; similar results were obtained in HgCl<sub>2</sub> treatment with vitamin E. The effect of HgCl<sub>2</sub> on sperm motility and abnormality is shown in (Figure 2b). The results indicate that sperm motility was reduced (P<0.001) and sperm abnormality was increased (P<0.05) in HgCl<sub>2</sub> treated rats (Figure

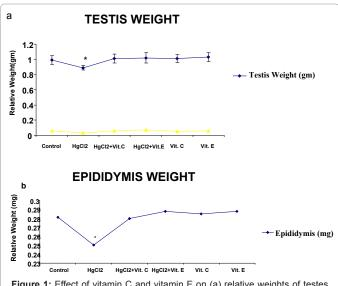

## Figure 1: Effect of vitamin C and vitamin E on (a) relative weights of testes and (b) epididymis in $\text{HgCl}_2$ treated rats Each column represents the mean $\pm$ SE \*P<0.05 vs control.

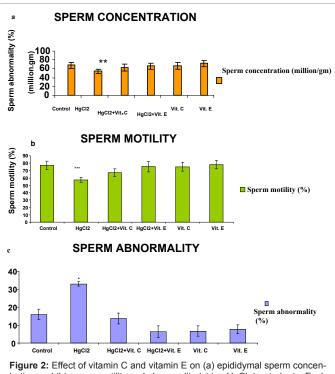

tration and (b) sperm motility and abnormality (c) in - HgCl<sub>2</sub> treated rats. Each column represents the mean  $\pm$  SE. \* P < 0.05; \*\*P<0.001;\*\* P<0.001.

2c). While the treatment with Vitamin C or Vitamin E was found to protect against the changes of HgCl, induced parameters.

Significantly declined (P<0.05) in testicular content of reduced GSH (Figure 3a), activities of CAT and SOD (Figure 4a and 4b) in  $HgCl_2$  – treated rat, while significantly increased (P<0.05) in the level of MDA was recorded after  $HgCl_2$  treatment (Figure 3b). These markers of oxidative stress did not differ significantly from control level, when Vitamin C or Vitamin E was administered with  $HgCl_2$ .

#### **Testosterone level**

Serum concentration of testosterone significantly (P < 0.01) decreased in the  $HgCl_2$  treated rats than control groups (Figure 5). Similarly, testicular testosterone also significantly decreased (P < 0.01) in  $HgCl_2$  treated animals as compared to control rats (Figure 5). However, did not evoke any significant changes in the concentration of serum testosterone and testicular testosterone in the combination of  $HgCl_2$  vitamin C or vitamin E treated animals and same results were

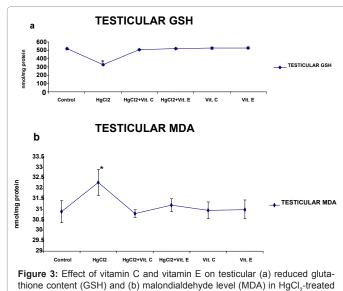

rats. Each column represents the mean  $\pm$  SE. \* P<0.05 vs control.

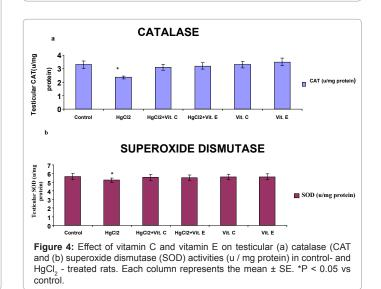

measured in vitamin C or vitamin E individually treated rats for serum testosterone and testicular testosterone (Figure 5).

#### Histopathological effect of Vitamin C and Vitamin E

Severe degeneration of seminiferous tubules, depletions in germ cells and reduction in Leydig cells were clearly seen in the  $\mathrm{HgCl}_2$ -treated group. Debris from the degeneration of cellular components was seen in the lumen. Congestion of blood vessels was also observed between tubules. Animals treated with Vitamin C or Vitamin E showed normal testicular morphology and spermatogenesis with slight degeneration of spermatids and spermatozoa (Figure 6).

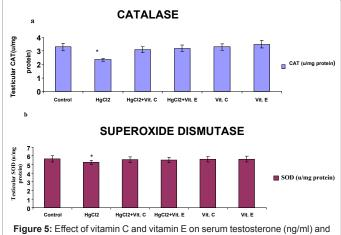

### testicular testosterone (ng/m) and vitamin E on serum testosterone (ng/m) and testicular testicular testosterone (ng/m) and testicular testicular testicular testicular testicular testicular

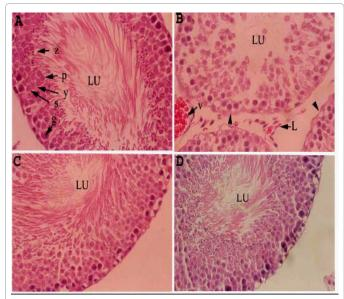

**Figure 6:** Photomicrograph of the seminiferous tubules of control (a) showing the normal arrangement of germ cells at different stages of spermatogenesis. The tubule contains spermatogonia (g), Sertoli cell (s), spermatozytes (y), spermatids (p) and spermatozoa (z) in the lumen (LU). Testis of HgCl<sub>2</sub>- treated rats (b) showing extensive degeneration in some tubules (arrowheads) and depletion of germ cells. There are few Leydig cells (L) and congestion of blood vessel (v) between the tubules. Group of rats treated with Vitamin C (c) or Vitamin E (d) with HgCl<sub>2</sub> treatment showing normal testicular morphology and spermatogenesis with slight degenerations in spermatids and spermatozoa (H&E, X 400).

#### Discussion

The protective effect of vitamin C and vitamin E on testicular toxicity of  $\text{HgCl}_2$ , were investigated in male albino rats. To our knowledge, the present study planned to evaluates the protective effect of vitamin C and vitamin E against testicular damage induced by  $\text{HgCl}_2$  toxicity in experimental animals. In this report, a single dose of  $\text{HgCl}_2$  (10 mg/100 gm b wt) induced severe reproductive toxicity in adult male rats. Treatment with  $\text{HgCl}_2$  has been shown to cause testicular damage in various animal species and in humans [9,10]. The  $\text{HgCl}_2$ -induced testicular damage, germ cell apoptosis, Leydig cell dysfunction and testicular steroidogenic disorder [29].

B. The present result showed a significant reduction in the relative weight of testes and epididymis as well as a decreased in the quality of epididymal sperm (sperm count, motility and morphology) after treatment with HgCl, [30]. The results of this study suggest that a diet containing low levels of HgCl, can lead to elevated concentrations of HgCl, in the testes, decreased levels of testosterone in serum and testicular interstitial fluid, a decreased in cauda epididymal sperm storage [1]. This HgCl<sub>2</sub>-induced testicular damage was also confirmed by histopathological lesions [31]. Many investigators have reported a correlation between MDA and HgCl<sub>2</sub>-induced complications [14,32]. In this study, HgCl<sub>2</sub>-treated animals showed an elevation in testicular MDA level versus the control group. A possible explanation for the increased MDA concentration might be the decreased formation of antioxidants in HgCl<sub>2</sub>-induced tissues, which in view of the augmented activity of reactive oxygen species (ROS) in HgCl, treated tissues, potentially explains the resulting increase in MDA production. GSH concentration and activities of CAT and SOD in the testes were also lower in the HgCl<sub>2</sub>-treated animals relative to control animals. It has been suggested that HgCl, generates free radicals by interacting with DNA [33], which interferes with antioxidant defense system and results in the tissue injury. Therefore, over production of free radicals and hence oxidative stress may account, at least in part, for testicular injury associated with HgCl, treatment. Recently, much attention has been focused on the protective effects of antioxidants and naturallyoccurring substances against HgCl<sub>2</sub>-induced nephrotoxicity [14,32].

However, little is known about vitamin C and vitamin E act as protective agents against HgCl<sub>2</sub>-induced testicular toxicity. Administration of vitamin C or vitamin E with HgCl, treatment clearly restored the testicular damage and quality of sperm, in addition to retaining the control values of oxidative stress markers. Accumulating evidence suggests that the protective effect of vitamins against oxidative damage could be attributed to its anti-oxidative properties [34]. This prevention of the HgCl<sub>2</sub>-induced oxidative stress damage in rat with vitamin C and vitamin E supports the hypothesis that part of the mechanism of testis damage is attributed to the overproduction of free radicals. (Figure 6): Photomicrograph of the seminiferous tubules of control (a) showing the normal arrangement of germ cells at different stages of spermatogenesis. The tubule contains spermatogonia (g), Sertoli cell (s), spermatocytes (y), spermatids (p) and spermatozoa (z) in the lumen (LU). Testis of HgCl<sub>2</sub>- treated rats (b) showing extensive degeneration in some tubules (arrowheads) and depletion of germ cells. There are few Leydig cells (L) and congestion of blood vessel (v) between the tubules. Group of rat treated with vitamin C (c) or vitamin E (d) and HgCl, showing normal testicular morphology and spermatogenesis with slight degenerations in spermatids and spermatozoa (H&E, X 400).

Citation: Muthu K, Krishnamoorthy P (2012) Effect of Vitamin C and Vitamin E on Mercuric Chloride -Induced Reproductive Toxicity in Male Rats. Biochem Pharmacol 1:102. doi:10.4172/2167-0501.1000102

Administration of vitamin C or vitamin E with  $\text{HgCl}_2$  treatment also attenuated testicular damage induced by  $\text{HgCl}_2$  treatment as shown by the normal sperm count, normal sperm morphology and low histopathological changes in comparison to the  $\text{HgCl}_2$ -treated animals. The protective effect of vitamin C or vitamin E is accompanied by normalization of antioxidant activity in testis and associated decrease of MDA. Vitamin C, which would neutralize H2O2 and would protect the plasma membrane from lipid peroxidation [14,35], Vitamin E has been shown to lower lipid peroxidation and increased glutathione content in blood of rats [36]. Indeed, the protective effect of Vitamin E against  $\text{HgCl}_2$  toxicity might be mediated not only by its potent antioxidant properties but through its androgenic activities as well. This activity was reflected by the increase of testis weight and serum testosterone levels [37].

In conclusion, we showed that oxidative stress contributes to the testicular toxicity induced by  $\text{HgCl}_2$  in male rats. Either vitamin C or vitamins E were shown to have a potent protective effect on  $\text{HgCl}_2$ -induced testicular damage and oxidative stress in rats. The protective effect of vitamin C or vitamin E may be due to their antioxidant properties.

#### Acknowledgements

Authors are wishing to thank the Management of J. J. College of Arts and Science, Pudukottai, Tamil nadu, India for providing the facilities.

#### References

- 1. Aebi H (1984) Catalase in vitro. Methods Enzymol 105: 121-126.
- Ahmed RS, Seth V, Banerjee BD (2000) Influence of dietary ginger (Zingiber officinales Rosc) on antioxidant defense system in rat: comparison with ascorbic acid. Ind J Exp Biol 38: 604-606.
- Appenroth D, Fröb S, Kersten L, Splinter FK, Winnefeld K (1997) Protective effects of vitamin E and C on cisplatin nephrotoxicity in developing rats. Arch Toxicol 71: 677-683.
- Aulerich RJ, Ringer RK, Iwamoto S (1974) Effects of dietary mercury on mink. Arch Environ Contam Toxicol 2: 43-51.
- Gangadharan B, Murugan MA, Mathur PP (2001) Effect of methoxychlor on antioxidant system of goat epididymal sperm in vitro. Asian J Androl 3: 285-288.
- Burton GV, Meikle AW (1980) Acute and chronic methyl mercury poisoning impairs rat adrenal and testicular function. J Toxicol Environ Health 6: 597-606.
- Chance B, Sies H, Boveris A (1979) Hydroperoxide metabolism in mammalian organs. Physiol Rev 59: 527-605.
- Chowdhury AR, Arora U (1982) Toxic effect of mercury on testes in different animal species. Indian J Physiol Pharmacol 26: 246-249.
- Colpi GM, Contalbi GF, Nerva F, Sagone P, Piediferro G (2004) Testicular function following chemo-radiotherapy. Eur J Obstet Gynecol Reprod Biol 113 Suppl 1: S2-6.
- 10. Devi Priya S, Shyamala Devi CS (1999) Protective effect of Quercetin in cisplatin-induced cell injury in the rat kidney. Ind J Pharmacol 31: 422-426.
- Draper HH, Hadley M (1990) Malondialdehyde determination as index of lipid peroxidation. Methods Enzymol 186: 421-431.
- Antunes LM, Darin JD, Bianchi Nde L (2001) Effects of the antioxidants curcumin or selenium on cisplatin-induced nephrotoxicity and lipid peroxidation in rats. Pharmacol Res 43: 145-150.
- Halliwell B, Gutteridge JM (1986) Oxygen free radicals and iron in relation to biology and medicine: some problems and concepts. Arch Biochem Biophys 246: 501-514.
- Heath JC, Banna KM, Reed MN, Pesek EF, Cole N, et al. (2010) Dietary selenium protects against selected signs of aging and methylmercury exposure. Neurotoxicology 31: 169-179.

- Jayanthi R, Subash P (2010) Antioxidant effect of caffeic Acid on oxytetracycline induced lipid peroxidation in albino rats. Indian J Clin Biochem 25: 371-375.
- De AK, Darad R (1988) Physiological antioxidants and antioxidative enzymes in vitamin E-deficient rats. Toxicol Lett 44: 47-54.
- Lee IP, Dixon RL (1975) Effects of mercury on spermatogenesis studied by velocity sedimentation cell separation and serial mating. J Pharmacol Exp Ther 194: 171-181.
- Malarvizhi D, Mathur PP (1996) Effects of cisplatin on testicular functions in rats. Indian J Exp Biol 34: 995-998.
- Masuda H, Tanaka T, Takahama U (1994) Cisplatin generates superoxide anion by interaction with DNA in a cell-free system. Biochem Biophys Res Commun 203: 1175-1180.
- McFarland RB, Reigel H (1978) Chronic mercury poisoning from a single brief exposure. J Occup Med 20: 532-534.
- Noguchi T, Cantor AH, Scott ML (1973) Mode of action of selenium and vitamin E in prevention of exudative diathesis in chicks. J Nutr 103: 1502-1511.
- Peterson GL (1977) A simplification of the protein assay method of Lowry et al. which is more generally applicable. Anal Biochem 83: 346-356.
- 23. Popescu HI (1978) Poisoning with alkylmercury compounds. Br Med J 1: 1347.
- 24. Chowdhury AR, Arora U (1982) Toxic effect of mercury on testes in different animal species. Indian J Physiol Pharmacol 26: 246-249.
- Chowdhury AR, Vachhrajani KD, Chatterjee BB (1985) Inhibition of 3 betahydroxy-delta 5-steroid dehydrogenase in rat testicular tissue by mercuric chloride. Toxicol Lett 27: 45-49.
- Saalu LC, Oluyemi KA, Omotuyi IO (2007) a-Tocopherol (vitamin E) attenuates the testicular toxicity associated with experimental cryptorchidism in rats. African Journal of Biotechnology 6: 1373-1377.
- Slemr F, Langer E (1992) Increase in global atmospheric concentrations of mercury inferred from measurements over the Atlantic Ocean. Nature 355: 434-437.
- Suga T, Watanabe T, Matsumoto Y, Horie S (1984) Effects of long-term vitamin E deficiency and restoration on rat hepatic peroxisomes. Biochim Biophys Acta 794: 218-224.
- Sun M, Zigman S (1978) An improved spectrophotometric assay for superoxide dismutase based on epinephrine autoxidation. Anal Biochem 90: 81-89.
- Turner TT, Jones CE, Howards SS, Ewing LL, Zegeye B, et al. (1984) On the androgen microenvironment of maturing spermatozoa. Endocrinology 115: 1925-1932.
- Mihara M, Uchiyama M (1978) Determination of malonaldehyde precursor in tissues by thiobarbituric acid test. Anal Biochem 86: 271-278.
- van Doorn R, Leijdekkers CM, Henderson PT (1978) Synergistic effects of phorone on the hepatotoxicity of bromobenzene and paracetamol in mice. Toxicology 11: 225-233.
- Wang CJ, Wang JM, Lin WL, Chu CY, Chou FP, et al. (2000) Protective effect of Hibiscus anthocyanins against tert-butyl hydroperoxide-induced hepatic toxicity in rats. Food Chem Toxicol 38: 411-416.
- 34. Wang X, Falcone T, Attaran M, Goldberg JM, Agarwal A, et al. (2002) Vitamin C and vitamin E supplementation reduce oxidative stress-induced embryo toxicity and improve the blastocyst development rate. Fertil Steril 78: 1272-1277.
- 35. Yousef MI, Awad TI, Elhag FA, Khaled FA (2007) Study of the protective effect of ascorbic acid against the toxicity of stannous chloride on oxidative damage, antioxidant enzymes and biochemical parameters in rabbits. Toxicology 235: 194-202.
- 36. World Health Organization (1990) WHO Environmental Health Criteria 101, Methylmercury.
- Yokoi K, Uthus EO, Nielsen FH (2003) Nickel deficiency diminishes sperm quantity and movement in rats. Biol Trace Elem Res 93: 141-154.