

Research Article

Diagnostic Approach to Cerebellar Disorders amongst Egyptian Children

Hisham Megahed¹, Ashraf Selim², Nadia Galal Elhefnawy³, Amina Hindawy², Khaled Hamed^{1*}

¹Department of Clinical Genetics, Institute of Human Genetics and Genome Research, National Research Centre, El-Tahrir Street, PO:12622, Giza, Egypt;²Department of Pediatrics, Cairo University, Giza, Egypt;³Department of Pathology, Ain Shams University, Cairo, Egypt

ABSTRACT

Our present study includes 72 Egyptian children diagnosed to suffer from cerebellar atrophy by brain MRI. All cases were subjected to detailed clinical examination, laboratory tests, neuro-physiological, neuro-radiological, and genetic studies using Whole-Exome Sequencing (WES). Accordingly, we stratified our cases into initial groups. Neuronal Ceroid Lipofuscinosis (NCL) is the most commonly identified disorder in the cohort. This is followed by metachromatic leukodystrophy, mitochondrial encephalopathy, adreno-leukodystrophy, Aicardi syndrome, and Joubert syndrome. Integration of proper clinical examination, laboratory investigations, neurophysiological, and neuro-radiological investigations are essential to prioritize the optimal further potential genetic assessment.

Keywords: Magnetic resonance imaging; Magnetic resonance spectroscopy; Neuronal ceroid lipofuscinosis; Next-generation sequencing; Whole-exome sequencing; Whole-genome sequencing

INTRODUCTION

Childhood-onset cerebellar disorders have a heterogeneous presentation. It may be present as an isolated manifestation or as a part of degenerative disorders [1]. Diagnosis of cerebellar affection is usually problematic as many other rare disorders with overlapping clinical manifestations are included in the differential diagnosis [2]. The number of recognizable phenotypes associated with cerebellar manifestations are increasing as the discovery of their genetic bases is rapidly evolving [3]. Yet, the selection of the appropriate laboratory, neuroradiological, neuropathological and genetic testing for patients with cerebellar disorders remain a diagnostic challenge [4]. Neuroimaging is a crucial initial investigation that helps the selection of further proper tests [5,6]. Whole-exome sequencing provides a more specific tool for suspected inherited disorders. Receiving a proper genetic diagnosis has a significant impact on the patients' care, optimizing patients' management, facilitating accurate recurrence risk, genetic counseling, prenatal diagnosis and potential options for family decisions [7].

MATERIALS AND METHODS

Aim of the work

The current study highlights the selection of the appropriate investigations to reach specific accurate diagnoses amongst Egyptian children suffering from cerebellar disorders leading to proper management and accurate family counseling.

Study design

The current study includes 72 Egyptian children suffering from cerebellar disorders. Diagnosis of all cases was based on an MRI of the brain showing cerebellar atrophy. According to our proper clinical criteria, we were able to recognize the informative clinical data pointing to specific disorders, consequently, we could stratify our cases into clinical groups. Undiagnosed cases amongst our cohort in which we did not reach an accurate diagnosis were subjected to whole-exome sequencing. The remaining undiagnosed cases should be further subjected to whole-genome sequencing.

The current study includes 72 Egyptian children suffering from cerebellar atrophy. All the cases were recruited from the outpatient clinic of the medical genetics at the National Research Centre and the outpatient clinic for pediatric neurology at the New Kasr El Aini teaching hospital. This study was performed in line with the principles of the Declaration of Helsinki. Written informed consent was obtained from all families and the study was approved by the ethics committee of the National Research Centre. All patients had detailed proper clinical data including gender, age of onset of symptoms, age at diagnosis, mode of presentation, consanguinity, family history, and ambulatory status. Selected cases were subjected to laboratory investigation including metabolic studies (lactate and pyruvate), enzyme activity, lipid profile, Alpha feto proteins, amino acids, organic acids, and immunological studies. Electrophysiological and neuropathological studies of the gingival biopsy using electron microscopy were also done to selected cases [8].

Correspondence to: Khaled Hamed, Department of Clinical Genetics, Institute of Human Genetics and Genome Research, National Research Centre, El-Tahrir Street, PO:12622, Giza, Egypt, E-mail: khaledmu@hotmail.com

Received: 25-Aug-2022, Manuscript No. AUO-22-19547; Editor assigned: 30-Aug-2022, PreQC No. AUO-22-19547 (PQ);Reviewed: 13-Sep-2022, QC No. AUO-22-19547; Revised: 20-Sep-2022, Manuscript No. AUO-22-19547 (R); Published: 27-Sep-2022, DOI: 10.35248/2165-7890.22.12.343

Citation: Megahed H, Selim A, Elhefnawy NG, Hindawy A, Hamed K (2022) Diagnostic Approach to Cerebellar Disorders amongst Egyptian Children. Autism Open Access. 12:343

Copyright: © 2022 Megahed H, et al. This is an open-access article distributed under the terms of the Creative Commons Attribution License, which permits unrestricted use, distribution, and reproduction in any medium, provided the original author and source are credited.

Megahed H, et al.

OPEN OACCESS Freely available online

Neuro-radiological studies specifically brain Magnetic Resonance Imaging (MRI) was done to all cases. While Magnetic Resonance Spectroscopy (MRS) was carried out for certain cases. A genetic study using WES was performed for 18 cases according to Li and Durbin [9,10].

RESULTS

We stratified our cases into the following clinical groups:

Neuronal ceroid lipofuscinosis

Sixteen cases (10 males and 6 females) with an average age of 4.4 years and a positive consanguinity rate of 87.5%. Four cases had infantile form while the remaining 12 cases showed late infantile form. They presented clinically with progressive global developmental delay, cerebellar ataxia and convulsions. Sequential MRI of the brain showed progressive cerebellar atrophy with supratentorial cortical brain atrophy (Figure 1). All cases were subjected to neuropathological examination in the form of electron microscopic study of gingival biopsy which showed the classic picture of membrane-bound vacuoles in the cytoplasm of the fibroblasts. These vacuoles contain curvilinear structures (Figure 2). Two of these cases were further subjected to WES, which showed two gene mutations namely *IPP1* and *MFSDS* which confirm the diagnosis of Neuronal Ceroid Lipofuscinosis (NCL).

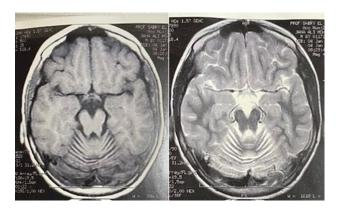

Figure 1: Brain MRI (Axial T1 and T2) showing prominent cerebellar folia and cortical cerebral atrophy.

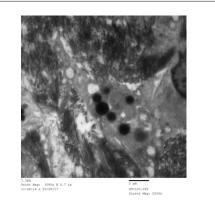

Figure 2: Electron microscopy of gingival biopsy showing vacuoles congaing curvilinear structures, characteristic of NCL.

Metachromatic leukodystrophy

Twelve cases, (7 males and 5 females) with an average age of 3.8 years and positive consanguinity of 75%. They presented with progressive global developmental delay, hypotonia, ataxia, and

slurred speech, followed by hypertonia ending in the decerebrate state associated with tonic-clonic convulsions. Brain MRI revealed bilateral supratentorial demyelination of the white matter with sparing of the U fibers (Figure 3). Laboratory investigations confirmed the diagnosis by the low level of their Aryl-sulfatase A enzyme.

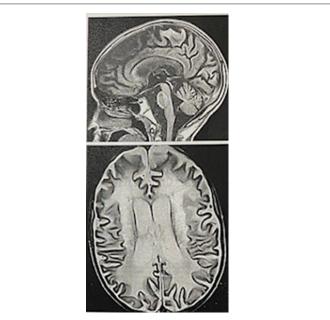

Figure 3: MRI brain Axial T1; T2 and FLAIR showing bilateral diffuse cerebral and cerebellar white matter disease involving the periventricular area as well as subcortical U-fibres.

Mitochondrial disorders

Nine cases (6 males and 3 females) with an average age of 2.4 years. Positive consanguinity was present in 90% of the cases. They presented with progressive delayed motor development, hypotonia followed by extra-pyramidal manifestations, and myoclonic epilepsy. All had high blood lactate levels. Brain MRI revealed bilateral cerebellar and cerebral atrophy with bilateral deep white matter demyelination and bilateral thalamic and putamen signal intensity alterations (Figure 4). Their diagnosis was confirmed by the high level of lactate in the CSF by using MRS. One case was subjected to WES which confirmed the diagnosis by identifying the disease-causing causing gene (*SURF1*).

Ataxia telangiectasia

Eight cases (3 males and 5 females) with an average age of 4.6 years and positive consanguinity in 60% of cases. They presented by conjunctival telangiectasia, ataxic gait, oculomotor deterioration with recurrent chest infection. Their diagnosis was confirmed by elevated level of Alpha feto protein and low immunoglobulin A level. Brain MRI showed isolated cerebellar atrophy.

Adrenoleukodystrophy

Only 4 males with an average age of 7.6 years and a 60% positive consanguinity rate. They presented scholastic problems followed by visual and hearing deterioration. Later, ataxic gait with progressive global motor and intellectual delay. Generalized tonic-clonic seizures are late manifestations. MRI of the brain showed a pathognomonic picture of peri-ventricular white matter degeneration (Figure 5). Laboratory investigations revealed the presence of adrenal insufficiency while very-long-chain fatty acids were characteristically elevated.

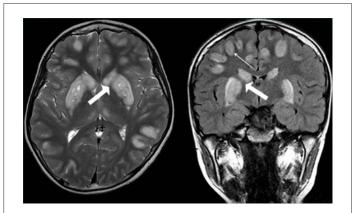

Figure 4: MRI brain showing bilateral symmetrical high signal changes in Caudate and Putamen nuclei, as well as deep cortical areas.

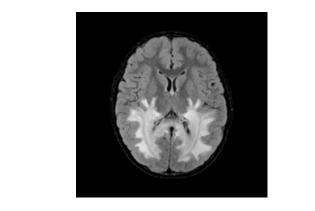

Figure 5: MRI brain showing periventricular white matter degeneration (mainly occipital).

Aicardi syndrome

Three male children with an average age of 3.6 years presented with early infantile spasms followed by global developmental delay. Computerized Tomography (CT) picture showed tiny-punctuate basal ganglia calcification, while brain MRI revealed high signal intensity of white matter, brain stem, and cerebellar atrophy (Figure 6).

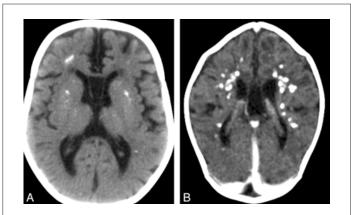

Figure 6: MRI brain showing tiny punctuate basal ganglia calcification.

Joubert syndrome

Four cases (2 males and 2 females) with an average age of 3.6 years. Presented with ataxia and delayed motor milestones. They were diagnosed through the classic MRI picture in the form of agenesis othe of cerebellar vermis (Molar Tooth).

The rest of our cohort, 18 cases, were subjected to WES. We were

OPEN OACCESS Freely available online

able to identify disease causing gene mutations in 9 cases (50%), 3 males and 6 females with an average age of 1.9 years and positive consanguinity rate of 100%. There were 7 gene mutations namely; *TPP1* one case, *EXOSC3* one case, *PLA2G6* three cases, *MFSD8* one case, *MOSC2* one case, *SURF1* one case and *KFIA* gene one case. *PLA2G6* gene mutation was the most frequently mutated gene amongst our Egyptian cohort (3 cases), which showed cerebellar atrophy and hypoplasia with mild cortical atrophy on brain MRI. This is followed by 2 cases of NCL, one case showed late infantile type while the second case had infantile form. The diagnosis of these 2 cases was confirmed by the characteristic picture of the electron microscopic study of the gingival biopsy. Another case showed disease causing gene *SURF1* pointing to mitochondrial disorder which was confirmed by MRS.

DISCUSSION

Childhood-onset cerebellar atrophy is caused by large heterogeneous genetic mutations. The diagnostic process is often tedious and patients undertake invasive costly investigations without always reaching a proper diagnosis. Approach to the diagnosis of cerebellar atrophy is the cornerstone for appropriate clinical management of the affected child and accurate genetic counselling for the family.

Our study presents 72 Egyptian children presented with cerebellar atrophy. On clinical examination, we were able to stratify our cases into clinical groups. NCL was detected in 22% of our cases forming the largest group which is in accordance with other reports [11].

All our NCL cases were diagnosed by finding the classical neuropathological picture of their gingival biopsy using electron microscopic study. Two of our NCL cases were confirmed by WES. In Al-Maawali, et al [1] series, 6 out of 25 cases showed the classic neuropathological picture in their conjunctiva pathology. Terracciano, et al [12] reviewed cases with cerebellar atrophy by establishing muscle biopsy to their diagnostic protocol. Therefore, gingival biopsy should be included in the protocol of the diagnosis of cerebellar atrophy in children. Our NCL cases showed specific MRI findings in the form of cerebellar atrophy and supra-tentorial cortical brain atrophywhich is in accordance with other reports [6,13]. Therefore, combined neuropathological and neuroradiological findings can facilitate the selection of the appropriate further expensive investigations. Mitochondrial disorders are a common cause in our cohort which is similar to other reports [4,11]. All mitochondrial cases have specific neuroradiological findings in the form of cerebellar atrophy with extrapyramidal signs. Poretti, et al [14] categorized cerebellar atrophy as being isolated or associated with other neuro-imaging abnormalities.

Eighteen cases of our cohort were subjected to WES, and 50% showed disease-causing gene mutations [15], which is similar to other reports [13,16,17]. All previous reports did not improve the maximum diagnostic confidence above 50%. Yet, WES is rapidly being used in diagnostic neurogenetics. Even in a population with the strongest likelihood of having a genetic cause identifiable by WES, half of the patients remain undiagnosed. Even escalating to using WGS did not improve the maximum observed diagnostic confidence [18]. Adding sporadic cases further weakens the maximum potential rate for diagnosis.

CONCLUSION

The discrepancy between the observed and expected diagnostic rates supports the current diagnostic ceiling for whole-exome

OPEN OACCESS Freely available online

Megahed H, et al.

sequencing, subjecting that the limitations of genetic diagnosis of these patients, rest on a higher likelihood of missing pathogenic mutations which lie outside the exome and must be identified by other methods and more comprehensive whole genome-wide strategies. This emphasizes the need for continued investigations into methods to complement, synergize and extend the diagnostic utilization and value of the current next-generation sequencing. The diagnostic approach to childhood-onset cerebellar atrophy requires the integration of proper clinical information, and neuropathological and neuroradiological investigations to prioritize further genetic costly techniques.

FUNDING

The authors declare that no funds, grants, or other support were received during the preparation of this manuscript.

CONFLICT OF INTEREST

The authors have no relevant financial or non-financial interests to disclose.

AUTHOR CONTRIBUTIONS

All authors contributed to the study conception and design. Material preparation, data collection and analysis were performed by Hisham Megahed, Ashraf Selim, Nadia Galal Elhefnaw, Amina Hindawy and Khaled Hamed. The first draft of the manuscript was written by Khaled Hamed and all authors commented on previous versions of the manuscript. All authors read and approved the final manuscript.

REFERENCES

- Jayadev S, Bird TD. Hereditary Ataxias: overview. Genet Med. 2013;15: 673-683.
- Anheim M, Fleury M, Monga B, Laugel V, Chaigne D, Rodier G, et al. Epidemiological, clinical, paraclinical and molecular study of a cohort of 102 patients affected with autosomal recessive progressive cerebellar ataxia from Alsace, Eastern France: implications for clinical management. Neurogenetics. 2010;11: 1-12.
- Ohba C, Osaka H, Iai M, Yamashita S, Suzuki Y, Aida N, et al. Diagnostic utility of whole exome sequencing in patients showing cerebellar and/or vermis atrophy in childhood. Neurogenetics. 2013;14: 225-232.
- Al-Maawali A, Blaser S, Yoon G. Diagnostic approach to childhoodonset cerebellar atrophy: A 10-Year retrospective study of 300 patients. J Child Neurol. 2012;27(9): 1121-1132.

- Boddaert N, Desguerre I, Bahi-Buisson N, Romano S, Valayannopoulos V, Saillour Y, et al. Posterior fossa imaging in 158 children with ataxia. J Neuroradiol. 2010;37(4): 220-230.
- Sawyer SL, Schwartzentruber J, Beaulieu CL, Dyment D, Smith A, Chardon WJ, et al. Exome sequencing as a diagnostic tool for pediatric-onset ataxia. Hum Mutat. 2014;35(1): 45-49.
- Pyle A, Smertenko T, Bargiela D, Griffin H, Duff J, Appleton M, et al. Exome sequencing in undiagnosed inherited and sporadic ataxias. Brain. 2015;138(2): 276-283.
- El-Badry A, Al-Juhani A, Ibrahim el-K, Al-Zubiany S. Distribution of sand flies in El-Nekheil province, in Al-Madinah Al-Munawwarah region, western of Saudi Arabia. Parasitol Res. 2008;103(1): 151-156.
- 9. Li H, Durbin R. Fast and accurate long-read alignment with Burrows-Wheeler transform. Bioinformatics. 2010;26(5): 589-595.
- Li H, Durbin R. Fast and accurate short read alignment with Burrows-Wheeler transform. Bioinformatics. 2009;25: 1754-1760.
- Fogel BL, Lee H, Deignan JL, Strom SP, Kantarci S, Wang X, et al. Exome sequencing in the clinical diagnosis of sporadic or familial cerebellar ataxia. JAMA Neurol. 2014;71(10): 1237-1246.
- 12. Terracciano A, Renaldo F, Zanni G, D'Amico A, Pastore A, Barresi S, et al. The use of muscle biopsy in the diagnosis of undefined ataxia with cerebellar atrophy in children. Bertini E.Eur J Paediatr Neurol. 2012;16(3): 248-256.
- Sun M, Johnson AK, Nelakuditi V, Guidugli L, Fischer D, Arndt K, et al. Targeted exome analysis identifies the genetic basis of disease in over 50% of patients with a wide range of ataxia-related phenotypes. Genet Med. 2019;21(1): 195-206.
- 14. Poretti A, Wolf NI, Boltshauser E. Differential diagnosis of cerebellar atrophy in childhood. Eur J Paediatr Neurol. 2008;12(3): 155-167.
- Megahed H, Nicouleau M, Barcia G, Medina-Cano D, Siquier-Pernet K, Bole-Feysot C, et al. Utility of whole exome sequencing for the early diagnosis of pediatric-onset cerebellar atrophy associated with developmental delay in an inbred population. Orphanet J Rare Dis. 2016;11: 57.
- Coutelier M, Hammer MB, Stevanin G, Manin ML, Davoine CS, Mochel F, et al. Efficacy of exome-targeted capture sequencing to detect mutations in known cerebellar ataxia genes. JAMA Neurol. 2018;75(5): 591-599.
- Ngo KJ, Rexach JE, Lee H, Petty L, Perlman S, Valera J, et al. A diagnostic ceiling for exome sequencing in cerebellar ataxia and related neurological disorders. Hum Mutat. 2020;41(2): 487-501.
- Nemeth AH, Kwasniewska AC, Lise S, Schnekenberg RP, Esther BE, Becker EB, et al. Next generation sequencing for molecular diagnosis of neurological disorders using ataxias as a model. Brain. 2013;136(10): 3106-3118.