

Case Report

Colonic Atresia: A Case Report

Venkatchalapathy TS* and Venkatesh KL

Department of Pediatric Surgery, Vanivilas Hospital, Bangalore Medical College and Research Institute, Bangalore, India

Abstract

Atresia of the colon is among the rare types of all gastrointestinal atresias. Transverse colon is the rarest site of all the colonic atresias. We report a case of a 3 day old female baby who presented with the features of distal intestinal obstruction. At laparotomy type III atresia of the middle part of transverse colon, with proximal dilatation of caecum and ascending colon and distal part of transverse colon, descending colon and sigmoid colon being microcolon is noticed. Newborn underwent exploration primary ileostomy and distal mucus stoma of transverse colon was done.

Keywords: Colonic atresia; Ileostomy; Abdominal distension

Introduction

Atresia of the colon is an uncommon entity distinct from congenital pouch colon, which is a more frequent occurrence in India and Asia, and is associated with anorectal malformations. Reported incidence of colonic atresia is 1 in 20,000 live births [1,2]. Although the underlying cause of colonic atresia may be vascular insufficiency, the association with Hirschsprung's disease [3,4], in particular, and the gross discrepancy between the proximal and distal bowel diameters is in the way of management in contrast to management strategies described for small bowel atresias.

Case Report

A 3 day old term Female baby was born through normal delivery, to an otherwise healthy primigravida, at a peripheral hospital. No prenatal problem was detected on routine antenatal visits. The baby did not pass meconium till 3rd day when she developed marked abdominal distension along with other features of intestinal obstruction. At the time of admission to our hospital newborn had distension, mild dehydration. There was no other apparent associated anomaly. Rectal stimulation was inconclusive. Plain X-ray of the abdomen in erect posture showed multiple air fluid levels suggestive of distal small bowel obstruction. A diagnosis of distal large bowel atresia was made. Baby was optimized by fluid and electrolytes replacement. Parenteral antibiotics along with vitamin K were administered.

Laparotomy was performed, on exploration there was Type III atresia (A 'V' shaped defect in mesentery with proximal and distal blind ends) of transverse colon with proximal gross dilation of caecum, ascending colon and distal part of ileum (Figure 1). A NG tube was introduced through the distal microcolon and wash given, fluid

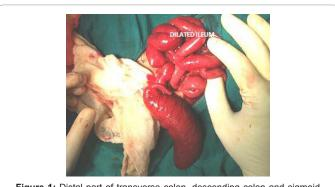

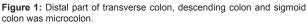

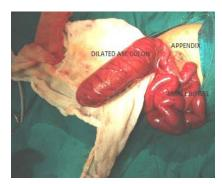

Figure 2: The proximal dilated caecum, ascending colon resected.

flown out of anus suggesting distal patency (Figure 2). In view of size disparity proximal ileostomy and distal mucus stoma of the transverse colon was made. Newborn recovered well and started on oral feeds on 3rd postoperative day. Ileostomy stoma functions well, and healthy. Newborn is planned for definitive procedure of ileocolic anastomosis during later date.

Discussion

Colonic atresia accounts for 1.8-15% of intestinal atresias [5]. Ascending colon is the rarest site of colonic atresia. Due to its rarity it is usually not thought of in the differential diagnosis of neonatal intestinal obstruction. Delayed recognition of symptoms increases the risk of complications like perforation and sepsis [6,7]. Etiology of this anomaly is still debated. Commonly accepted theory is that of in-utero vascular accidents in the early gestation. Colonic volvulus, intussusception, incarceration and strangulation of internal hernias in-utero, are also the probable etiological factors [8]. Failure of recanalization after the solid cord stage as in duodenal atresia is also considered to be the cause of colonic atresia. Due to the rarity of the disease available literature is scanty. Associated anomalies like abdominal wall defects

*Corresponding author: Venkatchalapathy TS, Department of Pediatric Surgery, Vanivilas Hospital, Bangalore Medical College and Research Institute, Bangalore, India, E-mail: drvenkey@hotmail.com

Received September 26, 2012; Accepted October 17, 2012; Published October 19, 2012

Citation: Venkatchalapathy TS, Venkatesh KL (2012) Colonic Atresia: A Case Report. Pediat Therapeut 2:137. doi:10.4172/2161-0665.1000137

Copyright: © 2012 Venkatchalapathy TS, et al. This is an open-access article distributed under the terms of the Creative Commons Attribution License, which permits unrestricted use, distribution, and reproduction in any medium, provided the original author and source are credited.

(gastroschisis), musculoskeletal disorders, and small gut atresia, ocular and facial anomalies are common.

Uncomplicated right colonic atresia can be treated with primary anastomosis with little morbidity whereas staged reconstruction with proximal diversion is advised in sigmoid and left colonic atresia, transverse colon to avoid the complications of anastomosis [7,9]. Preservation of ileocecal valve is desired for future growth of the child. Due to hugely dilated caecum and the enormous disparity between the caecum and atretic transverse colon in the reported case primary anastomosis was deferred hence ileostomy seems appropriate. However the operative strategy depends on the clinical state of the patient and the safety of the procedure should always be a priority [10]. In the case presented staged procedure was adopted and it resulted in early recovery and discharge of the patient. Stoma care is an issue in these cases especially with ileostomy where effluent is more fluid in nature. To address this issue an early reversal was planned in our patient.

Conclusion

Colonic atresia is rare entity has better prognosis when intervened earlier, can be managed with primary ileostomy and planned ileocolic anastomosis at later date.

References

- Benson CD, Lotfi MW, Brogh AJ (1968) Congenital atresia and stenosis of the colon. J Pediatr Surg 3: 253-257.
- Karnak I, Ciftci AO, Senocak ME, Tanyel FC, Buyukpamukcu N (2001) Colonic atresia: surgical management and outcome. Pediatr Surg Int 17: 631-635.
- Etensel B, Temir G, Karkiner A, Melek M, Edirne Y, et al. (2005) Atresia of the colon. J Pediatr Surg 40: 1258-1268.
- Ruggeri G, Libri M, Gargano T, Pavia S, Pasini L, et al. (2009) Congenital colonic stenosis: a case of late-onset. Pediatr Med Chir 31: 130-133.
- Boles ET Jr, Vassy LE, Ralston M (1976) Atresia of the colon. J Pediatr Surg 11: 69-75.
- Cox SG, Numanoglu A, Millar AJ, Rode H (2005) Colonic atresia: spectrum of presentation and pitfalls in management. A review of 14 cases. Pediatr Surg Int 21: 813-818.
- Davenport M, Bianchi A, Doig CM, Gough DC (1990) Colonic atresia: current results of treatment. J R Coll Surg Edinb 35: 25-28.
- Harris J, Källén B, Robert E (1995) Descriptive epidemiology of alimentary tract atresia. Teratology 52: 15-29.
- Kim PC, Superina RA, Ein S (1995) Colonic atresia combined with Hirschsprung's disease: a diagnostic and therapeutic challenge. J Pediatr Surg 30: 1216-1217.
- Pohlson EC, Hatch EI Jr, Glick PL, Tapper D (1988) Individualized management of colonic atresia. Am J Surg 155: 690-692.