

Choroidal Thickness Profile in Healthy Eyes of Adult Omani Population: A Cross-Sectional, Descriptive Clinical Study

Mohamed Al-Abri^{1*}, Amal Al-Aliyani², Washoo Mal¹, Abin Holla³, Athila Al-Rawahi⁴, Malyar Al-Marhoon⁴, Noor Al-Jabri⁴, Ahmed Al-Hinai1, Nawal Al-Fadhil¹, Hanan Al-Harthy¹

¹Department of Ophthalmology, Sultan Qaboos University Hospital, Muscat, Oman; ²Department of Ophthalmology, Oman Medical Specialty Board, Muscat, Oman; ³Department of Ophthalmology, Southampton University Hospital, Southampton, England; ⁴Department of Ophthalmology, General Foundation Program, Oman Medical Specialty Board, Muscat, Oman

ABSTRACT

Objective: To determine the Choroidal Thickness (CT) profile in healthy eyes of adult Omani population.

Methods: A cross-sectional study involving three hundred eyes of 150 volunteers (75 males, 75 females) \geq 18 years of age. Volunteer's age, gender, visual acuity, refractive error, and Axial Length (AL) were recorded. CT was measured at sub-foveal area and 500 microns and 1000 microns temporal, nasal, superior, and inferior from the fovea using Enhanced Depth Imaging-Optical Coherence Tomography (EDI-OCT) device.

Results: The mean age was 33.3 years (range: 21-55 years, SD \pm 9.2 years), and the mean AL was 23.76 mm (SD \pm 0.94 mm). CT was found thickest at the sub-foveal area (330.88 µm (SD \pm 69.52 µm; 95% CI)). The second highest CT was found superiorly 500 µm away from the fovea (324.48 µm (SD \pm 70.24 µm; 95% CI)). The lowest CT was 1000 µm away from the fovea nasally (301.16 µm (SD \pm 70 µm; 95% CI)). A strong negative correlation was found between CT and age (p-value<0.05). There was no significant statistical difference in sub-foveal CT between males (337.61 µm, SD \pm 75.64) and females (324.24 µm, SD \pm 62.7) (P=0.242). No significant relationship was found between CT and AL or refractive errors.

Conclusion: Our study provides normative database of CT in healthy eyes of adult Omani population. CT depends on its location, sub-foveal being the thickest and nasally the thinnest. Establishing normative data of CT serves as a reference in the clinical settings and future researches.

Keywords: Choroid; Choroidal thickness; Pachychoroid; Optical coherence tomography; Enhanced depth imaging

INTRODUCTION

The highly vascular choroid lies between retina and sclera and provides nutrition to the outer one-third of retina, photoreceptor layer and retinal pigment epithelium and plays an important role in thermoregulation [1,2]. Structurally, it consists of threecaliber vessels; the inner most is the choriocapillaris which is hyper-reflective, small-sized, and affixed to retina through Bruch's membrane. Sattler which is hypo-reflective medium-sized and located in the middle and the Haller which is hypo-reflective largesized outer vessels and continued as lamina fusca to sclera. The significance of quantitative measurement of Choroidal Thickness (CT) has been clearly elucidated in various chorioretinal disorders and reproducibility has efficiently been improved due to the use of advanced Optical Coherence Tomography (OCT) technology [3]. There are number of factors such as age, gender, refractive error, axial length [4,5], diurnal variation [6,7] and numerous ocular pathologies affecting the CT.

CT increases in pachychoroid [in Greek, Pachy means thick]. Chorioretinal disorders are often associated with thick choroid. Clinical spectrum of pachychoroid disorders includes pachychoroid pigment epitheliopathy, central serous

Correspondence to: Mohamed Al-Abri, Department of Ophthalmology, Sultan Qaboos University Hospital, Muscat, Oman, E-mail: msalabri@squ.edu.om Received: 04-Nov-2022, Manuscript No. JCEO-22-19894; Editor assigned: 07-Nov-2022, PreQC No. JCEO-22-19894 (PQ); Reviewed: 21-Nov-2022, QC No. JCEO-22-19894; Revised: 28-Nov-2022, Manuscript No. JCEO-22-19894 (R); Published: 05-Dec-2022, DOI: 10.35248/2155-9570.22.13.935.

Citation: Al-Abri M, Al-Aliyani A, Mal W, Holla A, Al-Rawahi A, Al-Marhoon M, et al. (2022) Choroidal Thickness Profile in Healthy Eyes of Adult Omani Population: A Cross-Sectional, Descriptive Clinical Study. J Clin Exp Ophthalmol. 13:935

Copyright: © 2022 Al-Abri M, et al. This is an open-access article distributed under the terms of the Creative Commons Attribution License, which permits unrestricted use, distribution, and reproduction in any medium, provided the original author and source are credited.

chorioretinopathy, pachychoroid neovasculopathy, polypoidal choroidal vasculopathy/aneurysmal type 1 choroidal neovascularization, focal choroidal excavation, peripapillary pachychoroid syndrome in addition to Vogt-Koyanagi Harada disease [8,9]. Active choroidal tumors e.g. choroidal melanoma [10] and high hyperopia [11] also present with thick choroid. Whereas, CT decreases in high myopia associated with long axial length [12], proliferative diabetic retinopathy [13] and increasing age [14]. An estimated age-related choroidal thickness reduction is approximately 10 μ -15.6 μ for each decade of life [14,15].

The invention of non-invasive, non-contact imaging modality-the Optical Coherence Tomography (OCT) is used to acquire crosssectional scans of the retina and measures real time CT in vivo; among all the enhanced depth imaging technique of Spectral Domain OCT (SD-OCT) and Swept Source OCT (SS OCT) have been proven to quantify the choroid accurately. These have a longer wave length and sufficient capability to visualize the choroid with good resolution [16,17].

There are several studies that have reported the normative database of CT worldwide [18-22]. However, there is no existing such database in Omani population. In addition, we have studied the CT profile at different points both vertically and horizontally from the fovea, that's distinct from the published studies.

The purpose of conducting cross-sectional, descriptive, clinical study was to establish normative database of the Choroidal Thickness (CT) in healthy eyes of adult Omani population and to determine the correlation between sub-foveal CT and the age, gender, Axial Length (AL) and refractive status of the eyes.

MATERIALS AND METHODS

Study was conducted in accordance with the tenets of the Declaration of Helsinki and an ethical approval was obtained from the institutional medical research ethical committee (MREC #1969), an informed consent was obtained from each volunteer. Those with no present or past history of ocular disorders were recruited. Exclusion criteria include high myopia (>-6D), or hyperopia (>+4D), any retinal or Retinal Pigment Epithelium (RPE) abnormalities detected on Optical Coherence Tomography (OCT) scan, poor image quality or any history of any intraocular surgery. All participants underwent AL measurement which was performed using ocular biometry (IOL Master; Carl Zeiss Meditec, Jena, Germany).

300 eyes of 150 healthy adult Omani volunteers (75 males, 75 females) \geq 18 years of age were recruited and studied in the ophthalmology department at Sultan Qaboos University Hospital (SQUH). The study patients' age, gender, visual acuity, refractive error, and AL were recorded. CT was scanned and measured at sub-foveal area and 500 microns and 1000 microns temporal, nasal, superior, and inferior from the foveal center using Enhanced Depth Imaging-Optical Coherence Tomography (EDI-OCT) device (Heidelberg Engineering, Heidelberg, Germany). In current device the automated segmentation of the choroidal

boundary's detector is not available on the in-built software. Therefore, three trained independent readers measured the CT manually for all subjects using the OCT linear measurement tool, perpendicularly from the outer portion of the hyper-reflective line corresponding to the RPE to the inner surface of the sclera at subfoveal area and 500 microns and 1000 microns temporal, nasal, superior, and inferior from the fovea (Figure 1). Inter-observer reproducibility and intra-observer repeatability was measured.

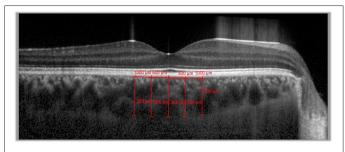

Figure 1: EDI-OCT for the right eye showing Choroidal Thickness (CT) at sub-foveal area [368 μ m], CT at 500 μ m nasal to the fovea [355 μ m], CT at 1000 μ m nasal to the fovea [336 μ m], CT at 500 μ m temporal to the fovea [366 μ m [CT at 1000 μ m temporal to the fovea [363 μ m].

All data was entered in Epi-data then shifted to Statistical Package for the Social Sciences (SPSS) and analysis carried out in the IBM SPSS statistics version 26.0. For descriptive purposes, categorized variables were presented as frequency and percentage. Continuous variables were presented as mean with standard deviation and 95% confidence interval. Independent samples t-test and r-Pearson's correlation coefficient test were used (P<0.05 considered statistically significant). Intraclass Correlation Coefficient (ICC) was obtained for the agreement among three readers.

RESULTS

CT was obtained for 300 eyes of 150 participants (75 males, 75 females) using EDI- OCT. The mean age of the participants was 33.3 years (range: 21-55 years, SD \pm 9.2 years), and the mean axial length was 23.76 mm (SD \pm 0.94 mm). CT was found to be the thickest at the sub-foveal area with a thickness of $330.88 \,\mu m$ (SD ± $69.52 \ \mu m; 95\%$ CI). The second highest thickness of the choroid was found superiorly 500 µm away from the fovea (324.48 µm, SD ± 70.24 μm; 95% CI). The lowest CT was located nasally 1000 μm away from the fovea with a mean of $301.160 (SD \pm 70 \,\mu\text{m}; 95\% \text{ CI})$ (Table 1 and Figure 2). A strong negative correlation was found between CT and age at most of the measured sites (p-value<0.05) (Table 2). There was no significant statistical difference in the sub-foveal CT between males (337.61, SD ± 75.64) and females $(324.24 \ \mu m, SD \pm 62.7)$ in this study (p-value=0.242) (Table 3). No significant relationship was found between CT and the axial length or refractive errors. However, CT tends to be thicker in emmetropic and hyperopic eyes compared to myopic eyes. Finally, ICC showed very strong agreement between the three readers (ICC>0.90 for all the measurements) (Table 4).

Page 3 of 6

Table 1: Mean and Standard Deviation (SD) of choroidal thickness (µm) at different sites for 300 eyes.

Measured points of choroidal thickness	Mean	Standard deviation	
Sub-foveal area	330.8	65.5	
500 µm superior to the fovea	324.4	70.2	
500 μm inferior to the fovea	323.1	70	
1000 μ m superior to the fovea	321 319.6	69.5 68.5	
1000 µm inferior to the fovea			
500 μm nasal to the fovea	313.9	70	
500 µm temporal to the fovea	316.5	68.2	
1000 µm nasal to the fovea	303	70.1	
1000 µm temporal to the fovea	307.6	65.8	

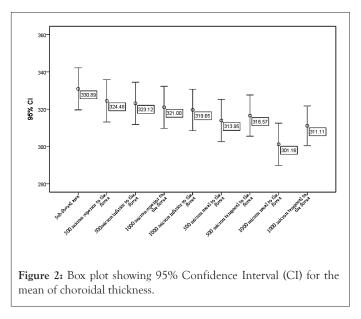

Table 2: R-Pearson's correlation coefficient showing strong negative correlation between CT and age (P<0.05).

Vari	able	Age	Sub-foveal area	500 micron superior to the fovea	500 micron inferior to the fovea	1000 micron superior to the fovea	1000 micron inferior to the fovea	500 micron nasal to the fovea	500 micron temporal to the fovea	1000 micron nasal to the fovea	1000 micron temporal to the fovea
	r	1	-0.233**	-0.197*	-0.213**	-0.181*	-0.207*	-0.211**	-0.244**	-0.211**	-0.190*
Age	P-value		0.006	0.016	0.009	0.028	0.011	0.010	0.003	0.010	0.020
	N	150	149	149	149	149	149	149	149	149	149

Note: r: Pearson's correlation coefficient; **: Correlation is significant at the 0.01 level (2-tailed); *Correlation is significant at the 0.05 level (2-tailed)

Characteristics	Gender	Mean	Std. Deviation
	Male	337.6194	75.64929
Sub-foveal area ——	Female	324.2422	62.70053
	Male	330.8311	77.51099
0 μm superior to the fovea	Female	318.2156	62.1347
20	Male	330.1441	62.1347
00 μm inferior to the fovea ——	Female	316.1933	62.1347
20	Male	328.0068	77.34039
00 μm superior to the fovea	Female	314.0911	60.64194
1000	Male	326.9279	74.8418
00 μm inferior to the fovea	Female	312.4622	61.28302
500	Male	321.9212	76.14561
500 μm nasal to the fovea ——	Female	306.0844	62.92586
0	Male	324.1126	72.05926
0 μm temporal to the fovea	Female	309.1356	63.86027
000 up pagel to the form	Male	308.9707	75.53245
000 μm nasal to the fovea	Female	293.4578	63.99372
O up topportal to the fores	Male	319.6757	70.45977
00 μm temporal to the fovea	Female	302.6578	60.21323

 Table 3: Relationship between mean choroidal thickness and gender showing no statistically significant difference in the mean CT between males and females at all measured points (Independent samples t-test) P>0.05.

Table 4: Intraclass Correlation Coefficient (ICC) showing a very strong agreement between the readers (ICC>0.90 for all the measurements).

Measured points of choroidal thickness	Intraclass Correlation Coefficient (ICC) [right eye]	Intraclass Correlation Coefficient (ICC) [lef eye]		
Sub-foveal area	0.968	0.970		
500 μm superior to the fovea	0.950	0.962		
500 μm inferior to the fovea	0.959	0.964		
1000 μ m superior to the fovea	0.952	0.947		
1000 μ m inferior to the fovea	0.961	0.960		
500 μ m nasal to the fovea	0.964	0.963		
500 μ m temporal to the fovea	0.966	0.966		
1000 μm nasal to the fovea	0.963	0.963		
1000 μ m temporal to the fovea	0.925	0.952		

DISCUSSION

There are different consensus regarding to normal Choroidal Thickness (CT) and no single absolute normal value of CT is documented. However, it is well explored that the choroid is thickest at sub-foveal area, sequentially thinner extrafoveal temporally and thinnest nasally [14]. The high oxygen demand at the fovea is proposed for choroid to be thickest at sub-foveal

zone [19].

Some clinical trials report sub-foveal CT varies between 220 to 350μ and $\geq 390 \mu$ considered as thick choroid [23]. Cheung et al. mention that many researchers consider sub-foveal CT >300 μ m as pathological [24]. Chhablani et al. described normal sub-foveal CT ranges from 191 ± 74.2 micron to 354 ± 111 micron [25].

In our study, we determined the choroid thickest at the sub-foveal area with a thickness of 330.88 μ m (SD ± 69.52 μ m; 95% CI). The second highest thickness of the choroid was found superiorly 500 μ m away from the fovea (324.48 μ m, SD ± 70.24 μ m) and lowest CT was located nasally 1000 μ m away from fovea with mean of 301.160 (SD ± 70 μ m) and this sequence of thickness order from greater to lesser, sub foveal, superior and nasal respectively correlates as with published literature.

In the Iranian population, Heirani et al. utilized the same EDI-OCT and detected the mean sub-foveal CT was 329.83 \pm 70.33 µm without significant difference in gender and interestingly, their results are closer to our study. In our study, there was no statistically significant difference in sub-foveal CT between males (337.61, SD \pm 75.64) and females (324.24 µm, SD \pm 62.7). Similarly, some other researchers did not reveal statistically significant difference in the choroidal thickness between genders, whereas studies from other regions showed significant difference in males and females. Zeng et al. detected higher mean SFCT in males (298.02 \pm 101.47) µm than in females (256.28 \pm 90.87) µm (P<0.05) [26]. Wang et al. mentioned the choroid is thicker in males with mean difference of 19.5 µm for foveal CT and 14.7 µm for average CT [27].

Rahman et al. reported the mean sub-foveal CT in healthy subjects was 332 μ m that is also very similar to our study [28]. Bhayana et al. showed the mean sub-foveal CT was 299.10 ± 131.2 μ in Indians' population that is lower CT than our study results [20].

Some Asian studies detected normal choroidal thickness much lower and not consistent with our results, such as in China; Wei et al. reported mean sub-foveal CT was 253.8 ± 107.4 µm [29], while Ding et al. observed an average sub-foveal CT was 261.93 ± 88.42 µm. In one Korean study, Kim et al. showed the mean sub-foveal CT was 279.5 ± 99.5 µm in normal eyes [30]. Whereas Ikuno et al. found mean sub-foveal CT was 354 ± 111 µm (range, 80 µm-641 µm) in Japanese population [31] that is comparatively higher CT than our findings. Abdellatif compared the CT among different age groups and he showed mean central CT (337.23 ± 37.51 µm) in young to middle aged Egyptian population. Their results are fairly near to results of our recruited participants of mean young to middle aged 33.3 SD ± 9.2 years.

Our study showed mean sub-foveal CT values higher than many of studies reported previously in the literature [25-28], while there are other studies showing an even higher CT than our obtained results. Lehmann et al. suggested considering sub-foveal CT of 395 μ m as upper normal limit.

Many studies exhibit inverse correlation of choroidal thickness with Axial Length (AL) and refractive errors [32], but we did not find significant relationship of CT with AL and refractive errors. This was most probably due to our strict inclusion criteria focused at healthy eyes and excluding high refractive error as well as long eyes from our study because our primary aim was to determine the normative data in healthy eyes of adult Omani population.

Nagasawa et al. found significantly thicker choroid in children

and younger compared to adults and old aged, Fujiwara et al. also explored that sub foveal choroidal thickness in younger than 10 years was significantly thicker than in other age groups [7,33]. Majority of our study volunteers were younger to middle aged of mean 33.3 SD \pm 9.2 years with good CT, supports the trend of strong correlation of CT and age; younger the age higher the CT.

The comprehensive review of literature evidences the wide variation of normal CT among different regions and population is attributed to distinct ethnicity, case selection of different age group and variable refractive status. Moreover, Rahman et al. commented the inter-observer variability also affects the CT. The utilization of this particular model of OCT and manual measurement technique may limit the measurement of choroidal thickness due to an unclear posterior boundary at choroid-scleral junction. Matsuo et al. reported that the choroid measured with SD-OCT instruments thus, the choroidal thickness should not be compared between the SD-OCT and SS-OCT instruments [34].

While, Yamashita et al. in Japanese population, measured the sub foveal choroidal thickness by using three different SD-OCTs: Heidelberg Spectralis-OCT, Cirrus HD-OCT and Topcon 3D OCT-1000 Mark II and reported that measurements with three different OCTs are highly correlated and could be used interchangeably [35].

CONCLUSION

However, available literature does not provide adequate evidence to compare the obtained results of choroidal thickness confidently between various OCT manufacturers. Our study provides normative database of CT in healthy adult Omani population. CT depends on its location, sub-foveal being the thickest and nasal being the thinnest. Establishing normative database of CT serves as a reference in the clinical settings and for future researches evaluating choroidal changes in different chorioretinal conditions. Finally, including a broader range of participants, particularly the pediatric age group, may add more meaningful results.

ACKNOWLEDGEMENT

We would like to thank the following colleagues: Mr. Harith Al-Hasani, Optometrist, department of ophthalmology, Sultan Qaboos University Hospital for assisting in the recruitment of the volunteers; Ms. Sadika Al-Ajmi, Ophthalmic technician, department of ophthalmology, Sultan Qaboos University Hospital for assisting in performing the diagnostic tests; Mr. Sachin Jose Statistics Specialist, Research Section, Oman Specialty Board for assisting in data analysis.

REFERENCES

- 1. Linsenmeier RA, Padnick-Silver L. Metabolic dependence of photoreceptors on the choroid in the normal and detached retina. Invest Ophthalmol Vis Sci. 2000;41(10):3117-3123.
- Parver LM, Auker C, Carpenter DO. Choroidal blood flow as a heat dissipating mechanism in the macula. Am J Ophthalmol. 1980;89(5):641-646.

- 3. Branchini L, Regatieri CV, Flores-Moreno I, Baumann B, Fujimoto JG, Duker JS. Reproducibility of choroidal thickness measurements across three spectral domain optical coherence tomography systems. Ophthalmol. 2012;119(1):119-123.
- Kim M, Kim SS, Koh HJ, Lee SC. Choroidal thickness, age, and refractive error in healthy Korean subjects. Optom Vis Sci. 2014;91(5):491-496.
- Alanazi M, Caroline P, Alshamrani A, Alanazi T, Liu M. Regional distribution of choroidal thickness and diurnal variation in choroidal thickness and axial length in young adults. Clin Ophthalmol. 2021;15:4573:4584.
- Tan CS, Ouyang Y, Ruiz H, Sadda SR. Diurnal variation of choroidal thickness in normal, healthy subjects measured by spectral domain optical coherence tomography. Invest Ophthalmol Vis Sci. 2012;53(1):261-266.
- Nagasawa T, Mitamura Y, Katome T, Shinomiya K, Naito T, Nagasato D, et al. Macular choroidal thickness and volume in healthy pediatric individuals measured by swept-source optical coherence tomography. Invest Ophthalmol Vis Sci. 2013;54(10):7068-7074.
- 8. Abdin AD, Suffo S, Fries FN, Kaymak H, Seitz B. Uniform classification of the pachychoroid spectrum disorders. Ophthalmologe. 2021;118(8):865-878.
- Fong AH, Li KK, Wong D. Choroidal evaluation using enhanced depth imaging spectral-domain optical coherence tomography in Vogt-Koyanagi Harada disease. Retina. 2011;31(3):502-509.
- 10.Lee JH, Lee SC, Cho A, Keum KC, Suh YG, Lee CS. Association between choroidal thickness and metabolic activity on positron emission tomography in eyes with choroidal melanoma. Am J Ophthalmol. 2015;160(6):1111-1115.
- Kaderli A, Acar MA, Unlu N, Uney GO, Ornek F. The correlation of hyperopia and choroidal thickness, vessel diameter and area. Int Ophthalmol. 2018;38(2):645-653.
- Flores-Moreno I, Lugo F, Duker JS, Ruiz-Moreno JM. The relationship between axial length and choroidal thickness in eyes with high myopia. Am J Ophthalmol. 2013;155(2):314-319.
- 13.Lains I, Talcott KE, Santos AR, Marques JH, Gil P, Gil J, et al. Choroidal thickness in diabetic retinopathy assessed with sweptsource optical coherence tomography. Retina. 2018;38(1):173-182.
- 14. Margolis R, Spaide RF. A pilot study of enhanced depth imaging optical coherence tomography of the choroid in normal eyes. Am J Ophthalmol. 2009;147(5):811-815.
- 15.Spaide RF. Age-related choroidal atrophy. Am J Ophthalmol. 2009;147(5):801-810.
- Spaide RF, Koizumi H, Pozonni MC. Enhanced depth imaging spectral-domain optical coherence tomography. Am J Ophthalmol. 2008;146(4):496-500.
- 17. Barteselli G, Chhablani J, El-Emam S, Wang H, Chuang J, Kozak I, et al. Choroidal volume variations with age, axial length, and sex in healthy subjects: A three-dimensional analysis. Ophthalmol. 2012;119(12):2572-2578.
- Heirani M, Shandiz JH, Shojaei A, Narooie-Noori F. Choroidal thickness profile in normal Iranian eyes with different refractive status by spectral-domain optical coherence tomography. J Curr Ophthalmol. 2020;32(1):58-68.

- Entezari M, Karimi S, Ramezani A, Nikkhah H, Fekri Y, Kheiri B. Choroidal thickness in healthy subjects. J Ophthalmic Vis Res 13: 39:43.
- 20.Bhayana AA, Kumar V, Tayade A, Chandra M, Chandra P, Kumar A. Choroidal thickness in normal Indian eyes using swept-source optical coherence tomography. Indian J Ophthalmol. 2019;67(2):252-255.
- 21. Ding X, Li J, Zeng J, Ma W, Liu R, Li T, et al. Choroidal thickness in healthy Chinese subjects. Invest Ophthalmol Vis Sci. 2011;52(13):9555-9560.
- 22.Abdellatif MK. Choroidal thickness in healthy Egyptians and its correlation with age. J Egypt Ophthalmol Soc. 2017;110(1):22-27.
- 23.Lehmann M, Bousquet E, Beydoun T, Behar-Cohen F. Pachychoroid: An inherited condition? Retina. 2015;35(1):10-16.
- 24. Cheung CM, Lee WK, Koizumi H, Dansingani K, Lai TY, Freund KB. Pachychoroid disease. Eye. 2019;33(1):14-33.
- 25.Chhablani J, Wong IY, Kozak I. Choroidal imaging: A review. Saudi J Ophthalmol. 2014;28(2):123-128.
- 26.Huang R, Huang Y, Tao P, Li H, Wang Q, Li JY. Evaluation of the quality of life in patients with breast cancer at different TNM stages after standardized treatment. Zhonghua Zhong Liu Za Zhi. 2013;35(1):71-77.
- Wang W, He M, Zhong X. Sex-dependent choroidal thickness differences in healthy adults: A study based on original and synthesized data. Curr Eye Res. 2018;43(6):796-803.
- 28.Rahman W, Chen FK, Yeoh J, Patel P, Tufail A, Da Cruz L. Repeatability of manual subfoveal choroidal thickness measurements in healthy subjects using the technique of enhanced depth imaging optical coherence tomography. Invest Ophthalmol Vis Sci. 2011;52(5):2267-2271.
- 29. Wei WB, Xu L, Jonas JB, Shao L, Du KF, Wang S, et al. Subfoveal choroidal thickness: The Beijing eye study. Ophthalmol. 2013;120(1):175-180.
- 30.Kim YH, Lee B, Kang E, Oh J. Clustering of eyes with age-related macular degeneration or pachychoroid spectrum diseases based on choroidal thickness profile. Sci Rep. 2021;11(1):1-2.
- Ikuno Y, Kawaguchi K, Nouchi T, Yasuno Y. Choroidal thickness in healthy Japanese subjects. Invest Ophthalmol Vis Sci. 2010;51(4):2173-2176.
- 32.Li XQ, Larsen M, Munch IC. Subfoveal choroidal thickness in relation to sex and axial length in 93 Danish university students. Invest Ophthalmol Vis Sci. 2011;52(11):8438-8441.
- 33.Fujiwara A, Shiragami C, Shirakata Y, Manabe S, Izumibata S, Shiraga F. Enhanced depth imaging spectral-domain optical coherence tomography of subfoveal choroidal thickness in normal Japanese eyes. Jpn J Ophthalmol. 2012;56(3):230-235.
- 34.Matsuo Y, Sakamoto T, Yamashita T, Tomita M, Shirasawa M, Terasaki H. Comparisons of choroidal thickness of normal eyes obtained by two different spectral-domain OCT instruments and one swept-source OCT instrument. Invest Ophthalmol Vis Sci. 2013;54(12):7630-7636.
- 35.Yamashita T, Shirasawa M, Arimura N, Terasaki H, Sakamoto T. Repeatability and reproducibility of subfoveal choroidal thickness in normal eyes of Japanese using different SD-OCT devices. Invest Ophthalmol Vis Sci. 2012;53(3):1102-1107.