

Journal of Clinical & Experimental Cardiology

Atrioventricular Nodal Reentrant Tachycardia in Transplanted Heart

Jozef Gonsorcik, Mikulas Hunavy^{*}, Branislav Stancak and Peter Gaspar

Department of Cardiology, Pavol Jozef Safarik University and East Slovak Institute of Cardiovascular Diseases, Kosice, Slovak Republic

*Corresponding author: Mikulas Hunavy M.D., Department of Cardiology, Pavol Jozef Safarik University and East Slovak Institute of Cardiovascular Diseases, Ondavska 8, 040 11 Kosice, Slovak Republic, Tel: 00421557891313; E-mail: mikulas.hunavy@gmail.com

Received date: May 10, 2016; Accepted date: July 13, 2016; Published date: July 23, 2016

Copyright: © 2016 Gonsorcik J, et al. This is an open-access article distributed under the terms of the Creative Commons Attribution License, which permits unrestricted use, distribution, and reproduction in any medium, provided the original author and source are credited.

Abstract

Patients after heart transplantation may develop variety of supraventricular or ventricular arrhythmias; however atrioventricular nodal reentrant tachycardia (AVNRT) is very rare. We report a case of a young patient, who underwent orthotopic heart transplantation (OHT) due to nonischemic dilated cardiomyopathy. 10 years after transplantation he began to perceive palpitations and on outpatient visit an AVNRT has been recorded on standard 12-lead ECG. Patient underwent electrophysiology study (EPS) where AVNRT was induced and successful radiofrequency catheter ablation (RFCA) has been performed. Currently, patient is symptoms free at 3 years follow up.

Keywords: Atrioventricular nodal reentrant tachycardia; Heart transplantation; Ablation

Introduction

Supraventricular arrhythmias in transplanted hearts are not rare. Most common is atrial flutter, followed by atrial tachycardia [1]. Until now, there are only few cases demonstrating atrioventricular nodal reentrant tachycardia (AVNRT) in patients who underwent heart transplantation and subsequently radiofrequency catheter ablation (RFCA) of arrhythmia [2-5]. We present a case of a patient, who underwent successful ablation of AVNRT after orthotopic heart transplantation (OHT).

Case Report

18-year-old male patient with history of non-ischemic dilated cardiomyopathy with severe systolic dysfunction, after acute decomposition of heart failure with need of cardiopulmonary resuscitation underwent standard OHT with bilateral anastomoses. He was treated with combination of immunosuppressant's which comprised of cyclosporine, mycophenolate mofetil and prednisone. Levels of cyclosporine were within therapeutic ranges, endomyocardial biopsies were without any signs of rejection. Invasive coronary angiography and multidetector computed tomography (MDCT) of coronary arteries did not reveal any obstructive lesions. Regular echocardiography measurements showed normal left ventricular ejection fraction, without left ventricular hypertrophy or dilation of cardiac chambers.

10 years after heart transplantation, patient began to perceive occasional palpitations without syncope. During regular outpatient visit at his cardiologist, patient presented with palpitations. The 12-lead ECG where supraventricular arrhythmia of narrow QRS complexes with frequency of 170 bpm with visible retrograde P waves was recorded (Figure 1). During right carotid sinus massage, arrhythmia was promptly terminated to sinus rhythm.

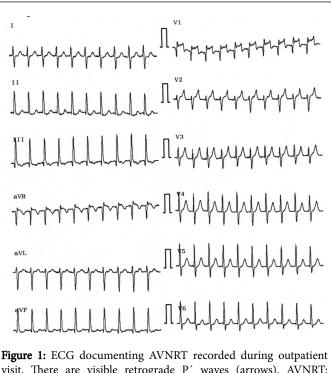

visit. There are visible retrograde P' waves (arrows). AVNRT: Atrioventricular nodal reentrant tachycardia.

Patient underwent invasive electrophysiological study (EPS) (Figure 2). The donor heart was in sinus rhythm with frequency of 80 bpm, His-ventricular interval was 65 ms. During programmed atrial stimulation with progressively increased prematurity, at 600/280 ms there was a borderline, Atrio-His jump" of 50 ms, with an atrial echo, confirming dual nodal physiology. During atrial stimulation train of 600/260 ms, an atrioventricular conduction block occurred at cycle length of 360 ms (167 bpm). After infusion of isoprenaline an AVNRT with cycle length of 315 ms (190 bpm) was induced and ablation of

Page 2 of 3

slow pathway was performed with accelerated junctional rhythm response. There was no inducible AVNRT after ablation.

200 ms Lo ms -200 ms -200 ms

Figure 2: Electroanatomical map from En-Site system with region of interest for RFCA ablation of AVNRT. RFCA: Radiofrequency catheter ablation; AVNRT: Atrioventricular nodal reentrant tachycardia.

After 3 years of follow up patient is a symptom free, without palpitations. Last MDCT coronary angiography in 2016 (Figure 3) documented calcium score of 11 without any significant coronary artery stenoses.

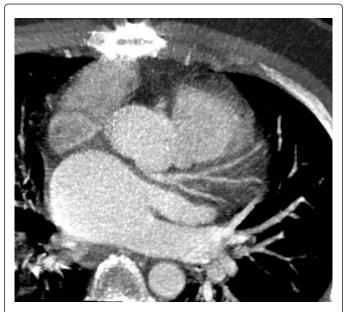

Figure 3: MDCT coronary angiogram showing no obstructive lesions. MDCT: Multidetector computed tomography.

Discussion

To our knowledge, there are only four published cases of patients with OHT who underwent successful RFCA of AVNRT, without recurrence in the follow up period [2-5]. There have been reports of increased incidence of arrhythmias in transplanted hearts related to rejection [1]. However in our patient there were no signs of rejection at all.

In transplanted hearts, factors such as altered anatomy, altered autonomic function, allograft rejection and transplant coronary artery disease contribute to development of arrhythmias [6]. Some other major pathophysiological aspects of supraventricular arrhythmias have been recently described. Xie et al. suggested the role of atrial type 2 ryanodine receptor in promotion of atrial fibrillation, mainly through its oxidation by mitochondrial derived reactive oxygen species, which results in subsequent intracellular Ca^{2+} leak [7]. Another work from D 'Ascia et al. showed significantly higher risk of development of atrial fibrillation in non-responders, reverse remodeling of left ventricle improves it's systolic function, decreases degree of mitral regurgitation and reduces structural atrial remodeling, which contributes to development of atrial arrhythmias [8].

After transplantation, the heart is completely denervated. Our patient during visit where AVNRT was recorded on ECG, converted back to sinus rhythm after carotid sinus massage, which might suggest partial cardiac reinnervation. There has been study which suggests parasympathetic reinnervation of efferent nerve fibers in transplanted hearts based on presence of vagal reflexes in such patients [9].

There was no knowledge of arrhythmia or history of palpitation occurrence in the donor and interesting is that AVNRT was documented after 10 years which is relatively long period with its subsequent interruption by non-pharmacological approach – carotid sinus massage. Our case report confirms what previous cases have proved [1-5,10], that RFCA in transplanted heart can be safely performed, without additional risk in comparison with general population.

References

- Vaseghi M, Boyle NG, Kedia R, Patel JK, Cesario DA, et al. (2008) Supraventricular tachycardia after orthotopic cardiac transplantation. J Am Coll Cardiol 51: 2241-2249.
- Zhu DWX, Sun H (1998) Case report: Radiofrequency catheter ablation of atrioventricular nodal reentrant tachycardia in patient with heart transplantation. J Interv Card Electrophysiol 2: 87-89.
- Padder FA, Wilbur SL, Kantharia BK, Lee A, Samuels F, et al. (1999) Radiofrequency catheter ablation of atrioventricular nodal reentrant tachycardia after orthotopic heart transplantation. J Interv Card Electrophysiol 3: 283-285.
- 4. De Armas LR, Dorantes M, Castro J, Tornés FJ, Rodríguez JC, et al. (2006) Radiofrequency catheter ablation of atrioventricular nodal reentrant tachycardia in a patient with orthotopic heart transplantation by bicaval anastomosis. J Interv Card Electrophysiol 15: 171-174.
- Magnano AR, Garan H (2003) Catheter ablation of supraventricular tachycardia in the transplanted heart: A case series and literature review. PACE 26: 1878-1886.
- Stecker EC, Sterlich KR, Chugh SS, Crispell K, McAnulty JH (2005) Arrhythmias after orthotopic heart transplantation. J Card Fail 11: 464-472.

Citation: Gonsorcik J, Hunavy M, Stancak B, Gaspar P (2016) Atrioventricular Nodal Reentrant Tachycardia in Transplanted Heart. J Clin Exp Cardiolog 7: 458. doi:10.4172/2155-9880.1000458

Page 3 of 3

- Xie W, Santulli G, Reiken SR, Yuan Q, Osborne BW, et al. (2015) Mitochondrial oxidative stress promotes atrial fibrillation. Nature Sci Rep 14: 11427.
- D'Ascia SL, D'Ascia C, Marino V, Lombardi A, Santulli R, et al. (2011) Cardiac resynchronization therapy response predicts occurrence of atrial fibrillation in non-ischaemic dilated cardiomyopathy. Int J Clin Pract 65: 1149-1155.
- 9. Fitzpatrick AP, Banner N, Cheng A, Yacoub M, Sutton R (1993) Vasovagal reactions may occur after orthotopic heart transplantation. J Am Coll Cardiol 21: 1132-1137.
- Nof E, Stevenson WG, Epstein LM, Tedrow UB, Koplan BA (2013) Catheter ablation of atrial arrhythmias after cardiac transplantation: Findings at EP study utility of 3-D mapping and outcomes. J Cardiovasc Electrophysiol 24: 498-502.