# An Uncommon Case of Unilateral Vitreous and Sub-Internal Limiting Membrane Retinal Hemorrhages following COVID-19 Vaccine

#### Giulia Mecarelli, Antonella Calandri, Filippo Avogaro<sup>\*</sup>, Enzo Maria Vingolo

Department of Sense Organs and Ophthalmology, Sapienza University of Rome, Rome, Italy

#### ABSTRACT

**Purpose:** To present a patient with unilateral sub-internal limiting membrane retinal hemorrhages and a vitreous hemorrhage following COVID-19 vaccine.

**Methods:** Observational case report and review of literature for pathogenesis of sub-internal limiting membrane (sub ILM) hemorrhages. Detailed fundus examination, spectral-domain optical coherence tomography (Heidelberg engineering) and fluorescein angiography.

**Result:** On the basis of the history taking, hematochemical and instrumental examinations, we could not identify any condition or risk factor that could determine this clinical presentation.

**Conclusion:** Temporal correlation to the COVID-19 vaccination administered 11 days before the onset of symptoms, may suggest a potential adverse drug reaction and must be taken into account.

Keywords: COVID-19; Retinal bleeding; Retinal hemorrhages; Vitreous hemorrhages; SARS-CoV-2 vaccination

## INTRODUCTION

The Severe Acute Respiratory Syndrome Coronavirus 2 (SARS-Cov-2) was detected in late December 2019 in Wuhan and it was declared as a global pandemic disease by the World Health Organization (WHO) on March 11, 2020 [1]. Currently for different types of COVID-19 vaccines the use has been authorized despite long-term data on side effects are still unavailable. Despite some studies have reported on signs of retinal impairment such as vein dilatation, flame shaped hemorrhages, retinal vein/artery occlusion and cotton wool spots in patients with COVID-19 [2-5], no cases of retinal involvement following SARS-CoV-2 vaccination are reported in the literature to date. We report the case of a 47-year-old woman who presented with multiple unilateral sub-internal limiting membranes (sub ILM) hemorrhages few days after the injection of the adenovirus vector vaccine Vaxzevria.

## CASE PRESENTATION

On June 2021, a 47-year-old woman referred to the ophthalmology emergency room due to blurry vision, flashes and floaters in the left eye. Patient reported good general health,

no history of eye disease or trauma and no episodes of coughing, vomiting, straining or weightlifting. The patient denied alcohol abuse, smoking or use of any medications except for estroprogestinic started on December 2020 and discontinued on April 2021. She received the first dose of Vaxzevria vaccine 11 days before the onset of symptoms. The best corrected visual acuity was 20/20 in the right eye and 20/50 in the left eye. Her pupillary response, ocular motility, external and anterior segment examinations and intraocular pressure were within normal limits. Dilated fundus examination revealed in the left eye complete Posterior Vitreous Detachment (PVD), four ovals intraretinal hemorrhages localized near retinal venous vessels, particularly at the level of the infer nasal branch and upper branches and a vitreous hemorrhage above the inferior temporal vascular arcade. A choroidal nevus was highlighted supersonically to the optic disc. Right eye did not show any fundus alterations and there was no evidence of neovascularization in either eye. Spectral domain optical coherence tomography (Heidelberg Engineering) showed complete PVD, four dome-shaped lesions with a hyper-reflective band and a hypo-reflective area beneath consistent with blood, confined below the Internal Limiting Membrane (ILM) and localized at the level of the previously described venous vessels.

Correspondence to: Filippo Avogaro, Department of Sense Organs and Ophthalmology, Sapienza University of Rome, Rome, Italy; E-mail: filippo.avogaro@uniroma1.it

**Received:** 22-Jun-2022, Manuscript No. JCEO-22-18016; **Editor assigned:** 24-Jun-2022, PreQC No. JCEO-22-18016 (PQ); **Reviewed:** 08-Jul-2022, QC No. JCEO-22-18016; **Revised:** 22-Aug-2022, Manuscript No. JCEO-22-18016 (R); **Published:** 29-Aug-2022, DOI: 10.35248/2155-9570.22.13.937

**Citation:** Mecarelli G, Calandri A, Avogaro F, Vingolo EM (2022) An Uncommon Case of Unilateral Vitreous and Sub-Internal Limiting Membrane Retinal Hemorrhages following COVID-19 Vaccine. J Cli Exp Ophthalmol. 13:937.

**Copyright:** © 2022 Mecarelli G, et al. This is an open-access article distributed under the terms of the Creative Commons Attribution License, which permits unrestricted use, distribution, and reproduction in any medium, provided the original author and source are credited.

#### Mecarelli G, et al.

In proximity of the inferior temporal vascular arcade scans showed a hyper-reflective granular band located on the posterior hyaloid with partial obscuration of the underlying retinal layers referable to vitreous hemorrhage. Findings from fundus fluorescein angiography showed the blocked fluorescence from the retinal and vitreous hemorrhages without vascular filling defects or hyper fluorescent lesions. No lesions were detected in retinal venous and arterial vessels. The arterial blood pressure, blood cell count, hepatic and renal function, blood sugar and inflammatory markers were within normal ranges. Assessment of blood coagulation was within normal limits except for the levels of fibrinogen which were slightly increased in a first measurement (428 mg/dl, reference interval (180-350 mg/dl) as well as D-dimer levels (4.34 mg/dl, reference value (<0.6 mg/ dl)). After one week these values were within normal limits. In addition, the patient underwent an electrocardiogram and a brain Computerized Tomography (CT) scan that showed no abnormalities Figures 1-5.

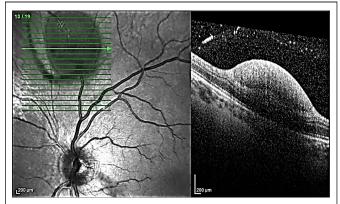

**Figure 1**: Fundus picture of the left eye shows vitreous and retinal hemorrhages.

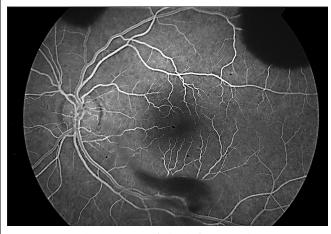

**Figure 2**: Fundus picture of the left eye with two inferonasal retinal hemorrhages.

#### OPEN OACCESS Freely available online

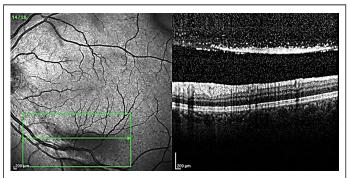

Figure 3: Fundus picture of the left eye with hemorrhage at the level of superior retinal vascular arcade.

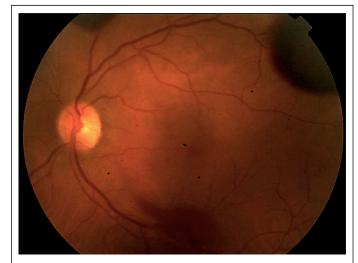

**Figure 4:** Fluorescein angiography of the left eye shows the blocked fluorescence from the retinal and vitreous hemorrhages.

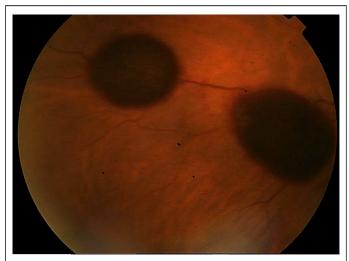

**Figure 5**: Spectral-domain optical coherence tomography scan shows a hyper-reflective granular band located on the posterior hyaloids with partial obscuration of the underlying retinal layers referable to vitreous hemorrhage.

#### DISCUSSION

Sub-ILM hemorrhages have been described in a variety of clinical settings, the most common being Valsalva retinopathy

and Terson's Syndrome (TS) [6,7]. Other causes of sub-ILM hemorrhages described in literature include blood dyspraxia, ruptured retinal macro-aneurysms, shaken baby syndrome and blunt or penetrating ocular trauma [8-10]. In some patients, no obvious cause can be identified and the sub-ILM hemorrhage is assumed to be idiopathic [11]. Moreover, diabetes, hypertension, anemia, leukemia, coagulopathy and head trauma can be all associated with retinal hemorrhages [12]. In some patients, no obvious cause can be identified and the sub-ILM hemorrhage is assumed to be idiopathic [13]. Valhalla retinopathy typically presents as unilateral or bilateral sudden visual loss in an otherwise healthy individual, caused by a premacular hemorrhage secondary to a Valsalva manoeuvre [14]. The Valsalva manoeuvre causes a sharp rise of the intraocular venous pressure and ruptures of superficial retinal capillaries during activities such as coughing, vomiting, straining, or labour [15-17]. This etiology was ruled out in our patient as she denied all the above mentioned triggers. Terson's syndrome is the presence of any intraocular hemorrhage, including vitreous, subhyaloid, intraretinal, or subretinal bleeding, in patients with subarachnoid or any intracranial hemorrhage [18]. The brain CT scan showed no sign of intracranial bleeding or any other abnormality making TS unluckily in our patient.

## CONCLUSION

On the basis of the history taking, haematochemical and instrumental examinations, we could not identify any condition or risk factor that could determine this clinical presentation. Despite an idiopathic form of sub-ILM hemorrhage remains a possible conclusion; the temporal correlation to the COVID-19 vaccination administered 11 days before the onset of symptoms, may suggest a potential adverse drug reaction and must be taken into account. In support of this hypothesis, the GOV UK has reported spontaneous cases of retinal hemorrhage post-Vaxzevria COVID-19 vaccine, to date.

## PATIENT CONSENT

Consent to publish the case report was not obtained. This report does not contain any personal information that could lead to the identification of the patient.

## FUNDING

No funding or grant support

## CONFLICT OF INTEREST

The following authors have no financial disclosures:

- G.M.
- A.C.
- F.A.
- E.M.V

## AUTHORSHIP

All authors attest that they meet the current ICMJE criteria for authorship

#### ACKNOWLEDGEMENTS

None

#### REFERENCES

- 1. Cucinotta D, Vanelli M. WHO declares COVID-19 a pandemic. Acta Biomed. 2020;91(1):157-160.
- Bertoli F, Veritti D, Danese C. Ocular findings in COVID-19 patients: A Review of direct Manifestations and Indirect Effects on the Eye. J Ophthalmol. 2020;2020: 4827304.
- Pereira LA, Mansano Soares LC, Nascimento PA. Retinal Findings in hospitalized patients with severe COVID-19. Br J Ophthalmol. 2020;106(1):102-105.
- Acharya S, Diamond M, Anwar S, Glaser A, Tyagi P. Unique case of central retinal artery occlusion secondary to COVID-19 disease. ID Cases. 2020;21: e00867.
- Invernizzi A, Torre A, Parrulli S. Retinal findings in patients with COVID-19: Results from the SERPICO-19 study. EClinicalMedicine. 2020;27:100550.
- Meyer CH, Mennel S, Rodrigues EB. Is the location of Valsalva hemorrhages submembranous or subhyaloidal? Am J Ophthalmol 2006;141(1):231-232.
- McCarron MO, Alberts MJ, McCarron P. A systematic review of Terson's syndrome: frequency and prognosis after subarachnoid haemorrhage. J Neurol Neurosurg Psychiatry 2004;75(3):491–493.
- Iijima H, Satoh S, Tsukahara S. Nd:YAG laser photodisruption for preretinal hemorrhage due to retinal macroaneurysm. Retina. 1998;18(5):430-434.
- 9. Mills M. Funduscopic lesions associated with mortality in shaken baby syndrome. J AAPOS. 1998;2(2):67-71.
- Russell S R, Hageman G S. Hemorrhagic detachment of the internal limiting membrane after penetrating ocular injury. Retina. 1992;12(4):346-350.
- 11. Messmer EP, Wessing A, Ruprecht K. Solitary intra retinal macular hemorrhage. Graefes arch clin exp Ophtalmol 1984;222(1):9-12.
- 12. Kanukollu VM. Retinal Hemorrhage. StatPearls. 2020.
- 13. Messmer E P, Wessing A, Ruprecht K. Solitary intraretinal macular hemorrhage. Graefes Arch Clin Exp Ophthalmol 1984; 222(1)9-12.
- 14. de Maeyer K, Ginderdeuren RV, Postelmans L, Stalmans P, Calster JV. Sub-inner limiting membrane haemorrhage: causes and treatment with vitrectomy. Br J Ophthalmol. 2007; 91(7):869-872.
- 15. Georgiou T, Pearce IA, Taylor R H. Valsalva retinopathy associated with blowing balloons. Eye 1999;13(5)686-687.
- 16. Herr S, Pierce M C, Berger R P. Does Valsalva retinopathy occur in infants? An initial investigation in infants with vomiting caused by pyloric stenosis. Pediatrics. 2004;113(6):1658-1661.
- 17. Ladjimi A, Zaouali S, Messaoud R. Valsalva retinopathy induced by labour. Eur J Ophthalmol 2002;12(4):336-338.
- Schultz PN, Sobol WM, Weingeist TA. Long-term visual out-come in Terson syndrome. Ophthalmology. 1991;98(12):1814-819.