Kawano-Dourado et al., Emergency Med 2015, 5:1 DOI: 10.4172/2165-7548.1000i101

Medical Image Open Access

## A Thoracic Tomography Image of a 29 Year-Old Patient Presenting with a 3 Month History of Fever, Malaise, Dry Cough and Refractory Sinusitis

Kawano-Dourado L, Arimura F, Ayres PP, Tavares MS, and Barbas CS\*

University of São Paulo, Brazil

\*Corresponding author: Carmen Barbas, Associate Professor of Pneumology, University of São Paulo, Brazil; E-mail: carmen.barbas@gmail.com

Received date: October 31, 2014, Accepted date: November 03, 2014, Published date: November 10, 2014

Copyright: © 2015 Barbas CS, et al. This is an open-access article distributed under the terms of the Creative Commons Attribution License, which permits unrestricted use, distribution, and reproduction in any medium, provided the original author and source are credited.

## Description

Chest HRCT displayed cavitated nodules and masses.

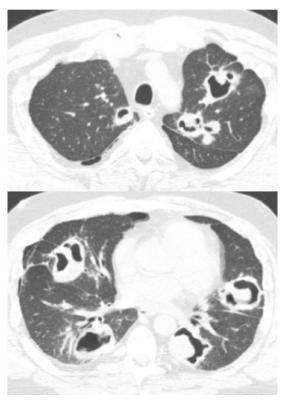

**Figure 1:** A Thoracic Tomography Image of a 29 Year-Old Patient Presenting with a 3 Month History of Fever, Malaise, Dry Cough and Refractory Sinusitis.

Positive PR3-ANCA and a lung biopsy showing necrotizing vasculitis, necrotizing geographic granulomatous inflammation with negative microbiological work-up confirmed the diagnosis of Granulomatosis with Polyangiitis (former Wegener's granulomatosis).