

Medical Image Open Access

## A Confocal Microscopy Image of The Extravasation of Plasma

Ab`Saber A, Borges ER, Kawano-Dourado L, and Barbas CS\*

Respiratory ICU and Pathology Department -University of São Paulo, Brazil

\*Corresponding author: Carmen Barbas, Associate Professor of Pneumology, University of São Paulo, Brazil; E-mail: carmen.barbas@gmail.com

Received date: October 31, 2014, Accepted date: November 03, 2014, Published date: November 10, 2014

Copyright: © 2015 Barbas CS, et al. This is an open-access article distributed under the terms of the Creative Commons Attribution License, which permits unrestricted use, distribution, and reproduction in any medium, provided the original author and source are credited.

## Description

Confocal microscopy image (Figure 1).

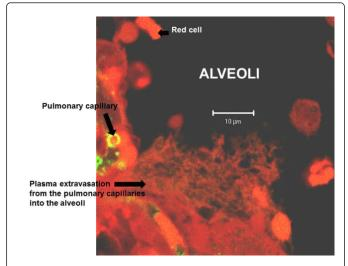

Figure 1: A confocal microscopy image of the extravasation of plasma

A confocal microscopy image of the extravasation of plasma from the pulmonary capillaries into the alveoli from a patient that died with Acute Respiratory Distress Syndrome (ARDS).