Image Article

## A Giant Buschke-Löwenstein Tumor

Sara Mai<sup>1\*</sup>, Salima Baya<sup>2</sup>, Safae Maouni<sup>1</sup>, Kaoutar Znati<sup>3</sup>, Jawad Hafidi<sup>2</sup>, Abdellah Abbassi<sup>2</sup>, Karima Senouci<sup>1</sup>

<sup>1</sup>Department of Dermatology, University Hospital Ibn Sina, Rabat, Morocco

## **CLINICAL IMAGE**

A 70-year-old man with no notable medical history presented to our department with a huge tumor on his pubic area that had been evolving for over 20 years causing itching and foul smelling discharge. Physical examination revealed a cauliflower-like voluminous tumor on the patient's pubis with extension to the penoscrotal area and the lower abdomen (Figure 1). A giant condyloma acuminate was suspected and extensive surgical excision was performed. Histopathological examination revealed hyperkeratosis, acanthosis, marked papillomatosis and koilocytes; confirming the diagnosis of Buschke-Löwenstein tumor (Figure 2). There were no features of malignant transformation.

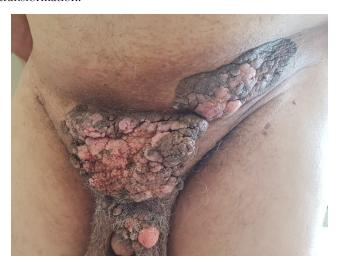

Figure 1: Voluminous tumour on the pubis and genitalia.

Buschke-Löwenstein tumor or giant condyloma acuminatum is a rare sexually transmitted disease, caused by human papillomavirus; genotypes 6 and 11 in most cases. It's incidence of about 0.1% in the general population, predominantly young

men. Clinically it presents as a large, cauliflower-like tumor with papillomatous or verrucous surface. Radical excision of the entire lesion with histopathological examination of the whole lesions is recommended to confirm the diagnosis and detect a malignant transformation. Post-operative surveillance is necessary to identify potential recurrences.

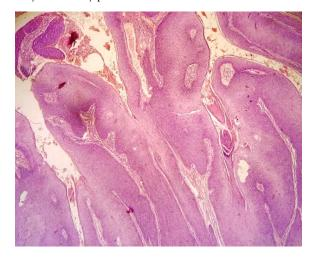

**Figure 2:** Histologic examination confirming the diagnosis of giant condyloma accuminata.

## **FUNDINGS**

Nil.

## CONFLICT OF INTEREST

The authors declare that they have no competing interest.

Correspondence to: Sara Mai, Department of Dermatology, University Hospital Ibn Sina, Rabat, Morocco, Tel: +212625104836; E-mail: sara250190@gmail.com

Received: November 01, 2019; Accepted: November 14, 2019; Published: November 20, 2019

Citation: Mai S, Baya S, Maouni S, Znati K, Hafidi J, Abbassi A, et al (2019). A Giant Buschke-Löwenstein Tumor. J Clin Exp Dermatol Res. 10: 512. DOI: 10.35248/2155-9554.19.10.512

Copyright: © 2019 Mai S, et al. This is an open-access article distributed under the terms of the Creative Commons Attribution License, which permits unrestricted use, distribution, and reproduction in any medium, provided the original author and source are credited.

<sup>&</sup>lt;sup>2</sup>Department of Plastic Surgery, University Hospital Ibn Sina, Rabat, Morocco

<sup>&</sup>lt;sup>3</sup>Department of Histopathology, University Hospital Ibn Sina, Rabat, Morocco