

International Journal of Physical Medicine & Rehabilitation

Understanding Osteogenesis Imperfecta: Causes, Diagnosis and Treatment

Craig H. Lichtblau^{1,2*}, Jaroslaw Michal Deszczynski³, Dror Paley⁴, Gabrielle Meli⁵

¹Medical Director, Osseointegration Program, Physical Medicine and Rehabilitation Consultant to the Paley Orthopedic and Spine Institute at St. Mary's Medical Center, West Palm Beach, FL, USA: ²Consultant to Children's Medical Services for the State of Florida, FL, USA; ³Department of Orthopaedics and Rehabilitation, Medical Dentistry Faculty, Medical University of Warsaw, Warsaw, Poland; ⁴Director and Orthopedic Surgeon, Paley Orthopedic and Spine Institute at St. Mary's Medical Center, West Palm Beach, FL, USA; ⁵University of Miami Miller School of Medicine, Miami, FL, USA

ABSTRACT

Osteogenesis imperfecta is a group of genetic disorders characterized by brittle bones and increased risk for fracture. Its management requires an interdisciplinary approach. Here we describe the basis of osteogenesis imperfecta, as well as diagnosis, treatment and future direction.

Keywords: Osteogenesis; Dentinogenesis imperfecta

INTRODUCTION

Osteogenesis Imperfecta (OI) is a group of rare genetic connective tissue disorders primarily characterized by bone fragility and skeletal deformities. It is caused by mutations in type I collagen (Col I) genes or related pathways involved in collagen synthesis, processing, and osteoblast differentiation [1]. The disease presents with a broad spectrum of severity, classified into five major types based on clinical and radiographic features.

Osteogenesis imperfecta, also known as brittle bone disease, refers to genetic connective tissue disorders characterized by bone fragility and increased risk of fracture [2–11]. It is estimated that osteogenesis imperfecta occurs in 1 per 15,000 to 20,000 live births in Western countries, with the prevalence being higher in certain populations [1,12–15]. The disorder exhibits wide phenotypic variability and corresponding clinical manifestations observed in the disorder, which can complicate diagnosis, treatment, and prognosis. Here we review osteogenesis imperfecta, including features, subtypes, diagnosis, both conventional and emerging treatment options, and overall management.

Genetic basis and subtypes of osteogenesis imperfecta

Mutations in genes involved in collagen structure or collagen synthesis are the primary cause of osteogenesis imperfecta [9,16– 19]. The disorder is most commonly inherited in an autosomal dominant way, but recessive inheritance and de novo mutations also occur. Most cases of osteogenesis imperfecta result from mutations in the COL1A1 and COL1A2 genes, which affect collagen synthesis and structure and contribute to bone fragility [9].

Glycine substitutions and biallelic variants in these genes are associated with more severe phenotypes than what is observed with haploinsufficiency of collagen type I α chains [20]. These mutations cause defects in collagen formation, which compromises the integrity and strength of bone. Additionally, more than 20 other mutations with implications for collagen integrity have also been identified as being associated with osteogenesis imperfecta [11].

Up to 90% of osteogenesis imperfecta cases are autosomal dominant inheritance of COL1A1 or COL1A2 [21]. X-linked inheritance and de novo mutations are associated with rare forms of osteogenesis imperfecta [22]. Some mutations, rather than affecting collagen, affect osteoblast differentiation or mineralization of bone [23].

There are 7 subtypes of osteogenesis imperfecta [24–28]. Notably, Type I is associated with mild symptoms, whereas Type II is lethal in newborns, and Type III is progressive. Even within the same subtype, there is a large degree of phenotypic variability. Details of the 7 types include:

Type I: Type I is mild and non-deforming and associated with blue sclera. If growth abnormalities occur, they are minor, and dentinogenesis imperfecta does not occur. A premature stop

Correspondence to: Craig H. Lichtblau, Medical Director, Osseointegration Program, Physical Medicine and Rehabilitation Consultant to the Paley Orthopedic and Spine Institute at St. Mary's Medical Center, West Palm Beach, FL, USA, and Consultant to Children's Medical Services for the State of Florida, FL, USA, E-mail: c.lichtblau@chlmd.com

Received: 01-Apr-2025, Manuscript No. JPMR-25-37128; **Editor assigned:** 03-Apr-2025, PreQC No. JPMR-25-37128 (PQ); **Reviewed:** 16-Apr-2025, QC No. JPMR-25-37128; **Revised:** 23-Apr-2025, Manuscript No. JPMR-25-37128 (R); **Published:** 30-Apr-2025, DOI: 10.35248/2329-9096.25. S29.001.

Citation: Lichtblau CH, Deszczynski J, Paley D, Meli G (2025). Understanding Osteogenesis Imperfecta: Causes, Diagnosis and Treatment. Int J Phys Med Rehabil. S29:001.

Copyright: © 2025 Lichtblau CH, et al. This is an open-access article distributed under the terms of the Creative Commons Attribution License, which permits unrestricted use, distribution, and reproduction in any medium, provided the original author and source are credited..

Lichtblau CH, et al.

OPEN CACCESS Freely available online

codon in the COL1A1 gene is the mutation most commonly associated with Type I [29].

Type II: Type II is perinatal lethal and associated with dark sclera. Multiple fractures in the ribs and long bones are present at birth, along with significant deformities and skull bones that are of abnormally low density. Glycine substitutions in the COL1A1 gene or COL1A2 gene are usually present in Type II osteogenesis imperfecta.

Type III: Type III is severely deforming and associated with greyish sclera. Dentinogenesis imperfecta is present, along with severe scoliosis, a triangular face, and significant growth deficits. Glycine substitutions in the COL1A1 gene or COL1A2 gene are usually present in Type III osteogenesis imperfecta.

Type IV: Type IV is moderately deforming and associated with white or greyish sclera. Dentinogenesis imperfecta is present, along with scoliosis and moderately short stature. Glycine substitutions in the COL1A1 gene or COL1A2 gene are usually present in Type IV osteogenesis imperfecta.

Type V: Type V is moderately deforming and associated with white sclera. There is no dentinogenesis imperfecta. Short stature is mild to moderate, and there is dislocation of the radial head, hyperplastic callus, and mineralized interosseous membrane. The genetic basis of Type V is unknown.

Type VI: Type VI is moderately to severely deforming and associated with white sclera. There is no dentinogenesis imperfecta. Short stature is moderate, and there is scoliosis present, along with an accumulation of osteoid within bone tissue and bone lamellation that is in a fish-scale pattern. The genetic basis of Type VI is unknown.

Type VII: Type VII is moderately deforming and associated with white sclera. There is no dentinogenesis imperfecta. There is mild short stature that involves short femora and humeri. The genetic basis of Type VII is unknown.

Mild forms of osteogenesis imperfecta are often not diagnosed until later in childhood or early adulthood when the individual endures a fracture or begins suffering hearing loss [11]. The more moderate severity forms of osteogenesis imperfecta tend to be diagnosed between the ages of 1 and 5 after the child has suffered multiple fractures or growth abnormalities are recognized [30]. Severe osteogenesis imperfecta may be diagnosed in utero or at birth when prenatal ultrasound or radiographs reveal relevant signs, such as multiple fractures or skeletal deformities [31].

Clinical evaluations and radiographic imaging may be used to support diagnosis [32–36]. In addition to x-rays and ultrasound, Dual-Energy X-Ray Absorptiometry (DXA) are often employed, as it can detect abnormalities in bone mineral density and bone mass. However, genetic testing is generally needed for a definitive diagnosis of osteogenesis imperfecta, particularly in milder cases where clinical and radiographic data may not provide clear evidence of osteogenesis imperfecta [11].

Osteogenesis imperfecta is associated with several predictable clinical manifestations

Osteogenesis imperfecta affects the skeleton, joints, soft tissues, muscles, and senses. Cardiorespiratory complications due to

chest wall deformities and delayed healing are also common [1].

Bone abnormalities often lead to short stature in osteogenesis imperfecta, as well as in spinal and lower leg deformities (Figures 1-3). Scoliosis and bowed legs are particularly common in osteogenesis imperfecta, leading to pain, joint stress, and complications. These skeletal abnormalities may be progressive in severe forms of the disorder [29,31]. Fractures, caused by improper mineralization, are most frequent in childhood and adolescents with rates decreasing in adulthood [37]. Teeth are also prone to fractures, weakness and discoloration due to dentinogenesis imperfecta [1,38].

Joint and soft tissue abnormalities result in osteogenesis imperfecta from the lack of integrity of the bone and connective tissue, and include joint hypermobility and ligament laxity [1]. Muscle hypotonia also occurs, likely due to impaired osteoblast differentiation leading to reductions in muscle mass and strength [1].

Sensory impairments occur secondary to defects in collagen that impact multiple organ systems. Thinning of connective tissue in the eyes can lead to ocular deficits, and blue sclera are frequently observed in mild forms like Type I [39]. Also common in Type I is hearing loss, which occurs in 50-60% of adults with osteogenesis imperfecta [1,40]. Hearing loss is often progressive and may have several causes including deformities in the ossicles, excessive bone growth in the middle ear, defective collagen in the cochlea [40].

Multidisciplinary treatment and monitoring are necessary for optimizing outcomes

A multidisciplinary approach is necessary to optimize outcomes. A range of specialists are often needed throughout the lifetime of patients with osteogenesis imperfecta [30]. Goals of treatment for osteogenesis imperfecta include reducing the risk of fractures, improving bone strength, and reducing symptom burden [31–33,41–47]. Pharmacological treatments include biphosphates such as pamidronate, risedronate, and zoledronic acid, which can improve bone density and reduce bone resorption [31,48–52]. These medications have been shown to decrease pain, reduce fracture frequency, and improve mobility [30]. Early intervention with bisphosphates is associated with improved outcomes in osteogenesis imperfecta [53]. Other pharmacological interventions targeting relevant pathways include TGF- β inhibitors to improve bone strength, teriparatide to promote bone formation, and denosumab to reduce bone resorption [2,48,54].

Physical therapy and surgical interventions are common [31,48– 52]. Physical rehabilitation can improve performance of daily activities and enhance participation in social activities through its positive impact on physical capabilities [11]. With better balance and stronger muscles, fracture frequency may also be reduced indirectly by a minimization of the risk of falls [30]. Mobility challenges necessitate assistive devices such as wheelchairs for some patients, and rehabilitation programs can support the use of these devices [11,30]. Surgical procedures, such as osteotomies and intramedullary rodding, stabilize bones and improve quality of life [55,56] (Figures 4-7). Telescopic rods, such as Fassier-Duval rods, elongate with bone growth, reducing the need for repeated surgeries in growing children. Spinal fusion or instrumentation may be required for severe scoliosis or kyphosis [57].

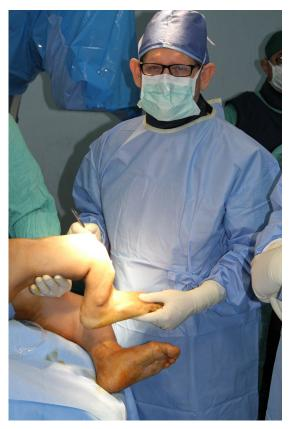

Figure 1: Bone deformity secondary to osteogenesis imperfecta.

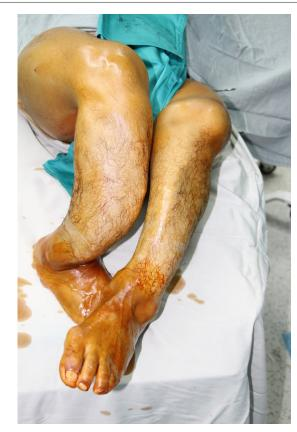

Figure 2: Bilateral lower extremity deformity due to Osteogenesis Imperfecta (OI).

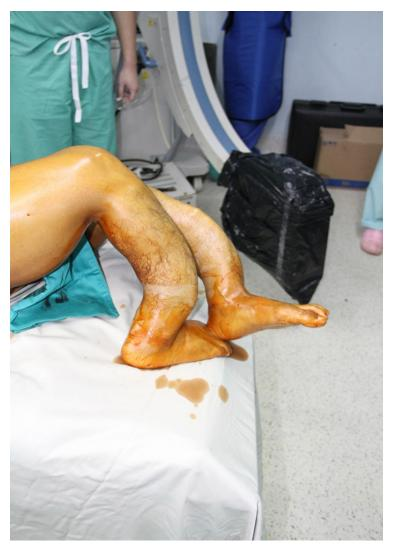

Figure 3: Bilateral lower extremity deformity due to Osteogenesis Imperfecta (OI).

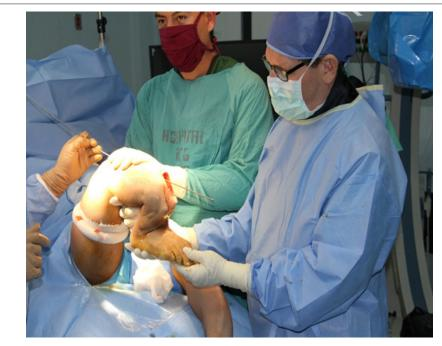

Figure 4: Placement of guidewire for intramedullary rod.

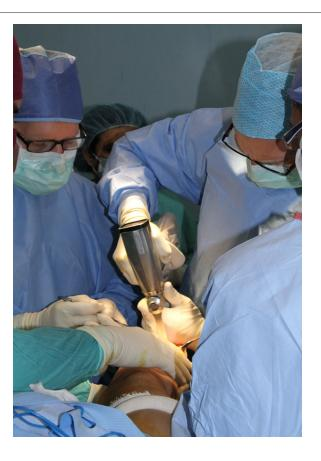

Figure 5: Osteotomy of tibia.

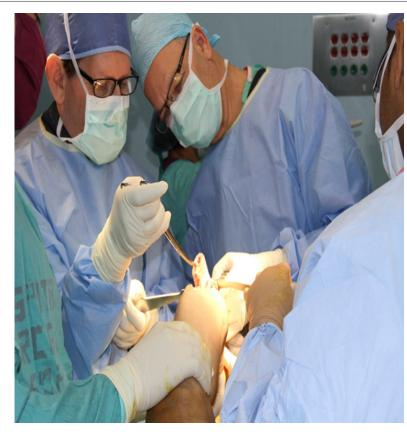

Figure 6: Surgical manipulation of tibia into appropriate position.

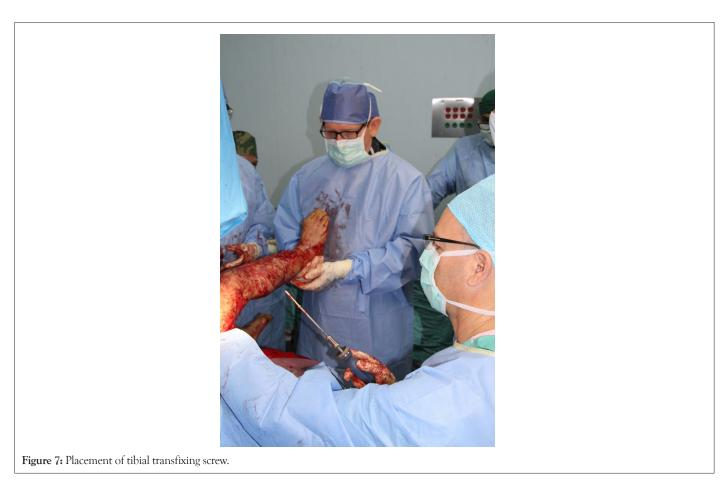

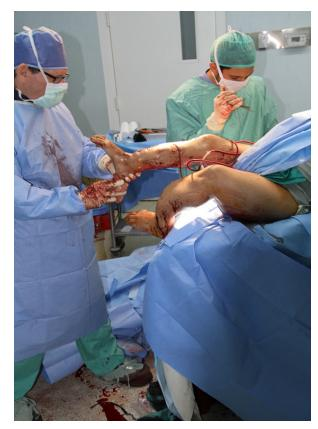

Figure 8: Right tibia and fibula surgical correction of the bone deformity.

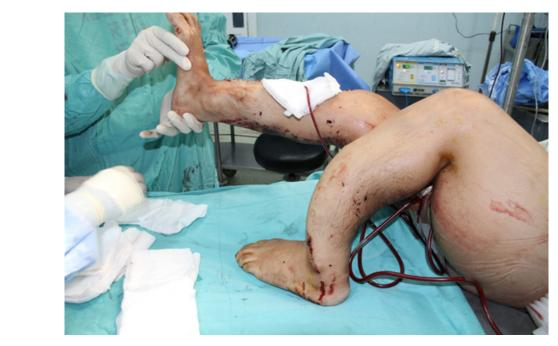

Figure 9: Right tibia and fibula surgical correction of bone deformity.

In addition to the interventions to combat signs, symptoms, and underlying causes of osteogenesis imperfecta, routine preventive care and intentional nutritional strategies can promote health and are important in osteogenesis imperfecta. For instance, because bone health relies on calcium and vitamin D, dietary intake of these nutrients is important in osteogenesis imperfecta, as is maintaining a healthy weight through a balanced diet so that excessive strain is not placed on fragile bones [30].

A multidisciplinary team should develop a tailored treatment approach individualized to each patient with osteogenesis imperfecta. In addition to primary care physicians, surgeons, nutritionists, and endocrinologists, physiatrists can support mobility and motor functioning and help to implement appropriate assistive devices.

CONCLUSION

Osteogenesis imperfecta predisposes individuals to fractures and skeletal complications of varying severity. Effective management requires a multidisciplinary approach that incorporates preventive care strategies coupled with pharmacological treatments, physical therapy and potentially surgical interventions. Emerging gene therapies may address the underlying genetic causes of the disorder, and research is underway to minimize the impact of defective collagen via therapies that target RNA [22,58].

CONFLICT OF INTEREST

There are no conflicts of interest associated with this manuscript.

REFERENCES

- 1. Botor M, Fus-Kujawa A, Uroczynska M, Stepien KL, Galicka A, Gawron K, et al. Osteogenesis imperfecta: current and prospective therapies. Biomolecules. 2021;11(10):1493.
- Tournis S, Dede AD. Osteogenesis imperfect A clinical update. Metabolism. 2018;80:27-37.

- Kocher MS, Shapiro F. Osteogenesis imperfecta. J Am Acad Orthop Surg. 1998;6(4):225-236.
- Ablin DS. Osteogenesis imperfecta: A review. Can Assoc Radiol J. 1998;49(2):110.
- Tosi LL. Osteogenesis imperfecta. Curr Opin Pediatr. 1997;9(1):94-99.
- 6. Huber MA. Osteogenesis imperfecta. Oral Surg Oral Med Oral Pathol Oral Radiol Endod. 2007;103(3):314-320.
- Cheung MS, Glorieux FH. Osteogenesis imperfecta: Update on presentation and management. Best Pract Res Clin Rheumatol. 2008;9:153-160.
- Deguchi M, Tsuji S, Katsura D, Kasahara K, Kimura F, Murakami T. Current overview of osteogenesis imperfecta. Medicina. 2021;57(5):464.
- 9. Marini JC, Cabral WA. Osteogenesis imperfecta. Nat Rev Dis Primers. 2018:397-420.
- Subramanian S, Anastasopoulou C, Viswanathan VK. Osteogenesis Imperfecta. StatPearls. 2023.
- 11. Forlino A, Marini JC. Osteogenesis imperfecta. Lancet. 2016;387(10028):1657-1671.
- 12. Folkestad L, Hald JD, Ersbøll AK, Gram J, Hermann AP, Langdahl B, et al. Fracture rates and fracture sites in patients with osteogenesis imperfecta: a nationwide register-based cohort study. J Bone Miner Res. 2017;32(1):125-134.
- Andersen PE, Hauge M. Osteogenesis imperfecta: A genetic, radiological, and epidemiological study. Clinical genetics. 1989;36(4):250-255.
- Storoni S, Treurniet S, Maugeri A, Pals G, Van den Aardweg JG, Van der Pas SL, et al. Prevalence and hospital admissions in patients with osteogenesis imperfecta in the Netherlands: A nationwide registry study. Front Endocrinol. 2022;13:869604.
- Lindahl K, Åström E, Rubin CJ, Grigelioniene G, Malmgren B, Ljunggren O, et al. Genetic epidemiology, prevalence, and genotype - Phenotype correlations in the Swedish population with osteogenesis imperfecta. Eur J Hum Genet. 2015;23(8):1042-1050.

OPEN CACCESS Freely available online

- Costantini A, Tournis S, Kämpe A, Ul Ain N, Taylan F, Doulgeraki A, et al. Autosomal recessive osteogenesis imperfecta caused by a novel homozygous COL1A2 mutation. Calcif Tissue Int. 2018;103:353-358.
- Sato A, Ouellet J, Muneta T, Glorieux FH, Rauch F. Scoliosis in osteogenesis imperfecta caused by COL1A1/COL1A2 mutations
 genotype-phenotype correlations and effect of bisphosphonate treatment. Bone. 2016;86:53-57.
- Lu Y, Tian Y, Liu J, Wang Y, Wang X. A De novo Mutation in the COL1A1 Gene Leading to Severe Osteogenesis Imperfecta: Case Report and Review of the Literature. AJP Rep. 2024;14(03):215-223.
- 19. Marulanda J, Ludwig K, Glorieux F, Lee B, Sutton VR, Retrouvey JM, et al. Craniofacial and dental phenotype of two girls with osteogenesis imperfecta due to mutations in CRTAP. Bone. 2022;164:116516.
- Lin X, Hu J, Zhou B, Zhang Q, Jiang Y, Wang O, et al. Genotype - Phenotype relationship and comparison between eastern and western patients with osteogenesis imperfecta. J Endocrinol Invest. 2024;47(1):67-77.
- 21. Tournis S, Dede AD. Osteogenesis imperfect A clinical update. Metabolism. 2018;80:27-37.
- 22. Lim J, Grafe I, Alexander S, Lee B. Genetic causes and mechanisms of Osteogenesis Imperfecta. Bone. 2017;102:40-49.
- 23. Forlino A, Cabral WA, Barnes AM, Marini JC. New perspectives on osteogenesis imperfecta. Nat Rev Endocrinol. 2011;7(9):540-557.
- Sinikumpu JJ, Ojaniemi M, Lehenkari P, Serlo W. Severe osteogenesis imperfecta Type-III and its challenging treatment in newborn and preschool children. A systematic review. Injury. 2015;46(8):1440-1446.
- Somankar S, Sahu P, Luharia A, Tivaskar S. Management of Multiple Fractures in a Preadolescent With Osteogenesis Imperfecta Types III-IV. Cureus. 2024;16(10):70609.
- 26. Zhang H, Wu D, Hou Q, Liu Z, Qin L, Liao S. Mutation analysis and prenatal diagnosis of COL1A1 gene in a Chinese family with type I osteogenesis imperfecta. Zhonghua Yi Xue Yi Chuan Xue Za Zhi. 2014;31(6):730-732.
- Glorieux FH, Rauch F, Plotkin H, Ward L, Travers R, Roughley P, et al. Type V osteogenesis imperfecta: A new form of brittle bone disease. J Bone Miner Res. 2000;15(9):1650-1658.
- Elhaddadi H, Ayyad A, Messaoudi S, Amrani R. Osteogenesis Imperfecta Type II: The Lethal Newborn Form Diagnosed in the Postnatal Period. Cureus. 2024;16(5):945.
- 29. Rauch F, Glorieux FH. Osteogenesis imperfecta. Lancet. 2004;363(9418):1377-1385.
- Ralston SH, Gaston MS. Management of osteogenesis imperfecta. Front Endocrinol. 2020;10:924.
- 31. Biggin A, Munns CF. Osteogenesis imperfecta: Diagnosis and treatment. Curr Osteoporos Rep. 2014;12:279-288.
- Palomo T, Vilaça T, Lazaretti-Castro M. Osteogenesis imperfecta: Diagnosis and treatment. Curr Opin Endocrinol Diabetes Obes. 2017;24(6):381-388.
- Burnei G, Vlad C, Georgescu I, Gavriliu TS, Dan D. Osteogenesis imperfecta: Diagnosis and treatment. J Am Acad Orthop Surg. 2008;16(6):356-366.
- Bregou Bourgeois A, Aubry-Rozier B, Bonafé L, Laurent-Applegate LA, Pioletti D, Zambelli PY. Osteogenesis imperfecta: From diagnosis and multidisciplinary treatment to future perspectives. Swiss Med Wkly. 2016;146:14322.

- 35. Nguyen EB, Kim EY, Malwane MI, Trejo S, Cucalón-Calderón JR, Nguyen E, et al. Delayed diagnosis of osteogenesis imperfecta: A differential diagnosis guided by competing ocular findings and a lack of family history. Cureus. 2022;14(6):25822
- 36. Nguyen EB, Kim EY, Malwane MI, Trejo S, Cucalón-Calderón JR, Nguyen E, et al. Delayed diagnosis of osteogenesis imperfecta: A differential diagnosis guided by competing ocular findings and a lack of family history. Cureus. 2022;14(6).
- Do AN, Marini JC. Osteogenesis Imperfecta. Cassidy and Allanson's Management of Genetic Syndromes. 2021:683-705.
- Prado HV, Soares EC, Carneiro NC, VILAR IC, Abreu LG, Borges-Oliveira AC. Dental anomalies in individuals with osteogenesis imperfecta: A systematic review and meta-analysis of prevalence and comparative studies. J Appl Oral Sci. 2023;31:20230040.
- Hald JD, Folkestad L, Swan CZ, Wanscher J, Schmidt M, Gjørup H, et al. Osteogenesis imperfecta and the teeth, eyes, and ears -A study of non-skeletal phenotypes in adults. Osteoporos Int. 2018;29:2781-2789.
- Pillion JP, Vernick D, Shapiro J. Hearing loss in osteogenesis imperfecta: Characteristics and treatment considerations. Genet Res Int. 2011;2011(1):983942.
- Nijhuis W, Verhoef M, van Bergen C, Weinans H, Sakkers R. Fractures in osteogenesis imperfecta: Pathogenesis, treatment, rehabilitation and prevention. Children. 2022;9(2):268.
- Antoniazzi F, Mottes M, Fraschini P, Brunelli PC, Tatò L. Osteogenesis imperfecta: Practical treatment guidelines. Paediatr Drugs. 2000;2:465-488.
- Antoniazzi F, Mottes M, Fraschini P, Brunelli PC, Tatò L. Osteogenesis imperfecta: Practical treatment guidelines. Paediatr Drugs. 2000;2:465-488.
- 44. Perea SH, Green DW. Osteogenesis imperfecta: Treatment and surgical management. Curr Opin Pediatr. 2021;33(1):74-78.
- Engelbert RH, Pruijs HE, Beemer FA, Helders PJ. Osteogenesis imperfecta in childhood: Treatment strategies. Arch Phys Med Rehabil. 1998;79(12):1590-1594.
- Rossi V, Lee B, Marom R. Osteogenesis imperfecta: Advancements in genetics and treatment. Curr Opin Pediatr. 2019;31(6):708-715.
- Harrington J, Sochett E, Howard A. Update on the evaluation and treatment of osteogenesis imperfecta. Pediatr Clin North Am. 2014;61(6):1243-1257.
- Monti E, Mottes M, Fraschini P, Brunelli P, Forlino A, Venturi G, et al. Current and emerging treatments for the management of osteogenesis imperfecta. Ther Clin Risk Manag. 2010:367-381.
- 49. Glorieux FH. Experience with bisphosphonates in osteogenesis imperfecta. Pediatrics. 2007;119:163-165.
- Kim MJ, Kim SN, Lee IS, Chung S, Lee J, Yang Y, et al. Effects of bisphosphonates to treat osteoporosis in children with cerebral palsy: A meta-analysis. J Pediatr Endocrinol Metab. 2015;28(11-12):1343-1350.
- Garganta MD, Jaser SS, Lazow MA, Schoenecker JG, Cobry E, Hays SR, et al. Cyclic bisphosphonate therapy reduces pain and improves physical functioning in children with osteogenesis imperfecta. BMC Musculoskelet Disord. 2018;19:1-7.
- Ying ZM, Hu B, Yan SG. Oral Bisphosphonate Therapy for Osteogenesis Imperfecta: A Systematic Review and Meta-Analysis of Six Randomized Placebo-Controlled Trials. Orthop Surg. 2020;12(4):1293-1303.
- 53. Plotkin H, Rauch F, Bishop NJ, Montpetit K, Ruck-Gibis J, Travers R, et al. Pamidronate treatment of severe osteogenesis imperfecta

in children under 3 years of age. J Clin Endocrinol Metab. 2000;85(5):1846-1850.

- 54. Millington-Ward S, McMahon HP, Farrar GJ. Emerging therapeutic approaches for osteogenesis imperfecta. Trends Mol Med. 2005;11(6):299-305.
- Rapoport M, Bober MB, Raggio C, Wekre LL, Rauch F, Westerheim I, et al. The patient clinical journey and socioeconomic impact of osteogenesis imperfecta: A systematic scoping review. Orphanet J Rare Dis. 2023;18(1):34.
- Marom R, Rabenhorst BM, Morello R. Management of endocrine disease: Osteogenesis imperfecta: An update on clinical features and therapies. Eur J Endocrinol. 2020;183(4):R95-106.
- 57. Goiano ED, Akkari M, Costa PH, Makishi MR, Santili C. Treatment of osteogenesis imperfecta using the fassier-duval telescopic rod. Acta Ortop Bras. 2023;31:266775.
- Schindeler A, Lee LR, O Donohue AK, Ginn SL, Munns CF. Curative cell and gene therapy for osteogenesis imperfecta. J Bone Miner Res. 2020;37(5):826-836.