Research Artilce Open Access

Pathological Findings of Experimental Aeromonas hydrophila Infection in Golden Mahseer (Tor putitora)

Rohit Kumar¹, Veena Pande², Lalit Singh¹, Lata Sharma¹, Neha Saxena¹, Dimpal Thakuria¹, Atul K Singh¹ and Prabhati K Sahoo¹*

¹ICAR-Directorate of Coldwater Fisheries Research, Bhimtal, Nainital, Uttarakhand, India ²Department of Biotechnology, Kumaun University, Bhimtal, Nainital, Uttarakhand, India

Abstract

Introduction: Mahseers, belong to the family Cyprinidae, are well renowned for the excellent game as well as food fishes. Various aspects simultaneously considered towards the domestication of this fish species also include the study of fish health issues, preventive and remedial programmes for sustainable aquaculture. Experimental studies can be conducted in the control condition to study the pathological symptoms during bacterial infection. Considering the bacterial pathogens as a major constraint for aquaculture, the present study was carried out to standardize the bacterial concentration of A. hydrophila for the experimental challenge of Golden Mahseer for the first time, and various clinical changes were also monitored during the infection.

Materials and methods: A total of 140 live fishes were acclimatized to the laboratory conditions for experimental study. A constant water quality was monitored during the acclimation period and throughout the experiment. The test group was injected with A. hydrophila and various physiological, biochemical and tissue level changes were observed during the experiment in comparison to phosphate buffer saline (PBS) injected control group.

Results: LD₅₀ value of A. hydrophila for Golden Mahseer was successfully standardized. Clinical signs including weakness, slower movement, swimming closer to the surface, fin haemorrhages and red patches at the gut region were observed. Enlargement of spleen followed by tissue necrosis along with signs of haemorrhagic septicaemia was also seen in infected fishes. The necrosis of hepatocytes was observed in the histological section of liver tissue. The bacterial infection increases the superoxide dismutase activity and cortisol level in Golden Mahseer.

Conclusion: The LD_{so} value of A. hydrophila for experimental challenge studies on Golden Mahseer is 1.74 × 10⁵ cfu per 100 g of body weight. The symptoms of severe bacterial haemorrhage were observed. Necrosis of hepatocytes was observed in infected fishes. The superoxide dismutase activity and cortisol level also increased in infected fishes. A. hydrophila was confirmed to be the etiological agent which was re-isolated using spread plate method and confirmed by 16s rRNA sequencing.

Keywords: Bacterial infection; Experimental study; Bacterial haemorrhagic septicaemia; Disease symptoms

Introduction

Mahseers, belong to the family Cyprinidae, are well known for the excellent game as well as food fishes all over the world especially the South-Asian countries [1-3]. In India, eight mahseer species are available among which Golden Mahseer, Tor putitora is considered the candidate species for hill aquaculture in the mid-Himalayan range [3-5]. The artificial breeding, seed production and scientific management of Golden Mahseer are in high priorities [6,7]. Scientific management including water quality, feed and health management are also equally important for sustainable aquaculture [8,9]. However, the data regarding the health management, mainly diseases is least available for this important fish species [2,10].

Aquaculture is primarily affected by microbial pathogens especially of bacterial origin [11], wherein, Aeromonas hydrophila and other Aeromonas are responsible for the majority of diseases [12]. A. hydrophila is reported being primary bacterial pathogen affecting freshwater fishes like Clarias gariepinus [13], Labeo rohita [14], Sparus aurata [15], Magalobrama amblycephala [16]. The severity of pathogenesis or disease outbreak can be moderate to high in fishes [17], but every type of disease results in deterioration of product and

Aeromonad septicaemia is characterized by diverse pathological symptoms such as dermal ulceration, fin haemorrhages, fin rots, red sores, haemorrhages and necrosis of the visceral organs, etc. [17-19]. The acute form of the disease may result in fatal sepsis without any symptoms [17] while chronic infections may show the symptoms like hemorrhagic septicaemia with ulceration, inflammation, and dermal lesions [18]. Liver and kidney tissues are the primary targets of bacterial accumulation and sepsis [17,20]. The liver may become pale and show greyish to greenish coloration with foci while kidney may engorge and become friable [17,21]. Despite the knowledge of severity and symptoms of the Aeromonad septicaemia in other species, factors such as host-pathogen interaction, temperature requirement of the bacteria, course of pathogenesis, and immunity to pathogenesis may vary for fish species [12,22].

The present study was aimed to examine the effect of Aeromonas hydrophila infection on Golden Mahseer. Various macroscopic and microscopic changes in tissues and stress levels were investigated to understand the fish response to bacterial infection. As the liver tissue is

*Corresponding author: Prabhati K. Sahoo, Principal Scientist, ICAR-Directorate of Coldwater Fisheries Research, Bhimtal (263136), Nainital, Uttarakhand, India, Tel: +91-8057912713; Fax: +91-5942-247693; E-mail: psahooin@yahoo.co.in

Received January 18, 2016; Accepted February 26, 2016; Published March 04,

Citation: Kumar R, Pande V, Singh L, Sharma L, Saxena N, et al. (2016) Pathological Findings of Experimental Aeromonas hydrophila Infection in Golden Mahseer (Tor putitora). Fish Aquac J 7: 160. doi:10.4172/2150-3508.1000160

Copyright: © 2016 Kumar R, et al. This is an open-access article distributed under the terms of the Creative Commons Attribution License, which permits unrestricted use, distribution, and reproduction in any medium, provided the original author and source are credited.

the primary organ affected by bacterial infection, microscopic changes in hepatic cells were also examined to ascertain the level of cell necrosis due to pathogenesis.

Materials and Methods

Ethical approval

The institutional ethical committee approved the protocols for maintenance, handling during experiments, and sacrificing of the fishes.

Experimental fish

Live fishes (size=33.32 \pm 5.96 g; 146 \pm 15.17 mm) were collected from Kosi River, Ramnagar (29.40°N 79.12°E) using a cast net. The fishes were initially acclimatized in ponds for three weeks and then in fibre reinforced plastic tanks of 2000 L capacity (experimental tanks) for two weeks before the experiment. Fishes were fed twice, daily with a formulated diet [23] based on 5% of the body weight. Constant aeration and water flow were maintained in experimental tanks. Water temperature and physicochemical parameters were recorded at regular intervals using multi-parameter auto-analyser (Hach*, Colorado, US) and colorimetric methods.

Bacterial strain and determination of LD₅₀

The bacterial strain (originated from carp fishes) was obtained from Fish Pathology Laboratory (ICAR-CIFA, Bhubaneswar) and grown in our laboratory using TSB medium (Himedia, Mumbai, IN) for 24 h at 25°C. Single colony isolated on TSB agar was inoculated in TSB broth. The culture of A. hydrophila was grown overnight, and 100 µl of culture was inoculated into the fresh broth. Optical density was measured at regular intervals up to OD₆₀₀=0.7 and culture was transferred to ice. The broth culture was centrifuged at 5000 × g for 15 min in a cooling (4°C) centrifuge (Eppendorf, Hamburg, DE). The pellets were washed twice with sterile phosphate buffer saline (PBS), pH 7.4 (Himedia, Mumbai, IN) and centrifuged. The final suspension was used to prepare 10 fold dilutions in 20 mL PBS having 106 cfu, 10^5 cfu, 10^4 cfu and 10^3 cfu mL⁻¹. The dilutions were spread plated on TSB agar plates in duplicate for each dilution. The colony forming unit (cfu) count at optical density 600 nm was standardized with the same procedure before the experiment in three consecutive trials.

For the pathogenicity challenge test, we followed intra-peritoneal injection method using 1 ml Insulin syringe. After acclimatization in the aquarium for five days with proper aeration and feed, fish samples (33.32 \pm 5.96 g) were separated into five different groups (12 fishes in each group). Four groups received 10^6 cfu, 10^5 cfu, 10^4 cfu and 10^3 cfu of bacterial culture per 100 g body weight respectively while the fifth group was injected with $100~\mu l$ of PBS. The samples were observed up to 96 h, and dead fishes were removed for routine bacteriological examination. Final LD $_{50}$ values were estimated according to the method of Miller and Tainter [24]. The results were calculated as mean values from two independent experiments.

Pathogenicity experiment

A consecutive experiment was conducted in two different groups of fishes with 35 samples in each using the standardized $\rm LD_{50}$ dose to test the pathogenicity. Test group were injected with A. hydrophila intraperitoneally according to their body weight while the control group was injected with 100 μ l of PBS. The fishes were observed for any physiological and pathological symptoms at various time intervals. Three samples from test group were anesthetized using tricaine

methanesulfonate (200 mg L⁻¹) (Sigma-Aldrich, St. Louis, US) and blood was drawn from a caudal vein in 3.8% sodium citrate containing vials. The blood samples were centrifuged at $7000 \times g$ for 10 min and plasma was collected in the fresh tube. Plasma was stored at -80°C until further use. The plasma samples were used to estimate the levels of superoxide dismutase (SOD) and cortisol using ELISA and colorimetric kits (Cayman, Ann Arbor, MI), respectively. The statistical analyses were performed by the standard curve plot of known concentration of SOD and cortisol. The data was analysed using independent sample t-test (α =0.05). Liver, head kidney and spleen tissues from each sample collected at different time intervals were also plated on TSB agar plates (amp+) to detect the presence of bacteria.

Identification of reisolated A. hydrophila was also done by PCR amplification and sequencing of 16s rRNA. The genomic DNA was isolated from the randomly selected clones (6 no) grown on TSB agar plates and 16s rRNA was PCR amplified using the universal primer pairs (16s rRNA F- AGAGTTTGATCCTGGCTCAG; 16s rRNA R-GGTTACCTTGTTACGACTT). The PCR reaction was performed in a total reaction volume of 50 μ l containing 1 \times PCR Buffer, 10 pM of each primer, 200 μM each dNTP, 50 ng template DNA and 1U Taq DNA Polymerase (Invitrogen, Waltham, USA). The reaction conditions were 94°C for 4 min; 35 Cycles of denaturation at 94°C (30 s), annealing at 58°C (30 s) and extension at 72°C (90 s) followed by a final extension at 72°C for 10 min. The PCR products (Figure 1) were sequenced using Big Dye Terminator v3.1 cycle sequencing kit in ABI3730 Genetic Analyser at Scigenom Laboratory, Kochi. The nucleotide sequences so obtained were matched with NCBI GenBank Blastn toolkit using default settings.

Histopathology

Liver tissues collected at 48 h were processed for histological examination. Tissue samples were fixed in Bouin's Fixative and prepared for histological examination using recommended procedure [25]. Tissues were further embedded in paraffin wax and sectioned at 5 μm in a rotary microtome (Thermo Fisher Sci, Massachusetts, USA). The slides were stained with haematoxylin and eosin and observed under Leica DM2500 (Leica, Wetzlar, DE) to study any pathological changes/difference in tissues after bacterial infection.

Results

Bacterial culture and experimental conditions

Aeromonas hydrophila is successfully grown at 25°C, but no growth was observed below 18°C and above 30°C. Correlation study between OD₆₀₀ and cfu resulted that there are ~106 cfu mL⁻¹ of *A. hydrophila* at OD₆₀₀=0.7. All samples were healthy, and their movement was active.

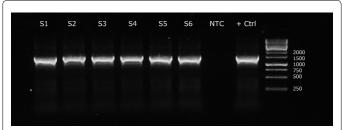

Figure 1: PCR amplicon (16s rRNA) amplified from bacterial samples to identify the etiological agent in the test group (S1 to S6–re-isolated samples from the test group, NTC-non-template control, +ctrl-the stock culture of *A. hydrophila*).

During the experiment, the ambient temperature was 22-24°C, water pH was 7.5-8.0, total hardness 80-100 mg $\rm L^{\text{-}1}$, dissolved oxygen ranged between 5.2-7.4 mg $\rm L^{\text{-}1}$ and ammonia was <0.1 mg $\rm L^{\text{-}1}$. The LD $_{50}$ value determined using log-probit calculation method of Miller and Tainter [24] is 1.74×10^5 cfu per 100 g of body weight of the fish (Table 1 and Figure 2).

Identification of Aeromonas using 16s rRNA

An amplicon of 1240 bp was successfully amplified from 6 randomly selected bacteria isolated from liver (S1-S2), head kidney (S3-S4) and spleen tissues (S5-S6) (Figure 1). The bacteria were confirmed as *A. hydrophila* based on nucleotide sequence blastn similarity (score-2202; Ident-99%; e-value-0.0) with 16s rRNA sequence of *A. hydrophilia* in NCBI GenBank database.

Macroscopic and microscopic changes on bacterial infection

Clinical signs including weakness, slower movement, swimming closer to the surface, fin haemorrhages and red patches at the gut region were observed. In the morphological examination, the hyperemia of fins was first observed at 6 h post infection (p.i.); initially on pelvic fins followed by prominent haemorrhages at caudal fin at 48 h. Darkening of the skin and red patches were observed on the ventral side of the gut region along with prominent haemorrhagic signs at the anal orifice (Figure 3). The dorsal skin and eyes did not reveal any significant symptoms of infection. Gills also did not show any haemorrhagic symptoms up to 12 h p.i.; however gills became pale after 24 h and haemorrhages appeared at 48 h p.i. The liver was seen to be yellowish brown having haemorrhagic symptoms on the surface after 6 h. The liver was pale, and greyish white foci were observed at 12 and 24 h p.i. The degenerative changes in the liver with focal necrosis of hepatocytes were observed histologically at 48 h p.i. (Figure 4). Dark red colouration and engorged spleen were observed however the spleen was friable at 48 h p.i. Haemorrhagic foci were found in internal organs while intestine was filled with yellow coloured mucoid liquid. Gall bladder was enlarged and filled with emerald-green secretion. The haemorrhage symptoms over internal organs at macroscopic and microscopic levels revealed a visceral haemorrhagic septicaemia (Figures 4A-4C).

Stress and antioxidant activity matrices

The bacteria challenged (test group) fishes showed the stress symptoms like slow swimming and loss of appetite. The symptoms were notable after 12 h p.i. and were consistent up to 96 h p.i. or morbidity. Mean superoxide dismutase activity in control samples was 2.26 U mL $^{-1}$. The superoxide dismutase (SOD) activity of test samples increased significantly over control group [t (29)=3.9, p<0.05]. SOD activity increased at 3 h and was maximum at 24 h (9.81 U mL $^{-1}$); followed by a decrease in activity at 48 h or 96 h p.i. (7.22 and 4.40 U mL $^{-1}$ respectively) (Figure 5a). The plasma cortisol concentration

Group	Dose	Log Dose	Sample Size	Moribund fishes	Moribund fishes (%)	*Corrected %	Probits
1	1.00E+07	7.11	12	12	100	98	7.05
2	1.00E+06	6.11	12	10	83.33	83	5.95
3	1.00E+05	5.11	12	7	58.33	58	5.2
4	1.00E+04	4.11	12	1	8.33	8	3.59
5	1.00E+03	3.11	12	0	0	2	2.95

Table 1: Results of the lethal doses of *Aeromonas hydrophila* for the determination of LD_{so} after intraperitoneal injection in fishes.

*Corrected % Formula for 0 and 100% mortality: For 0 % dead-100(0.25/n); For

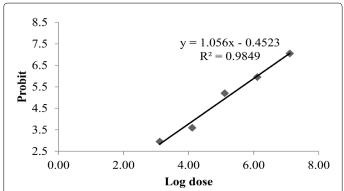

Figure 2: The plot of log doses of bacterial cfu per 100 g of body weight versus probits to calculate the LD_{so} dose of *Aeromonas hydrophila*.

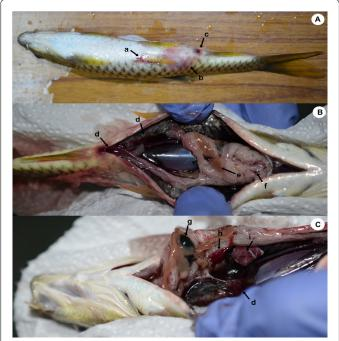

Figure 3: The pathological symptoms of Aeromonas infection in test samples. a–hyperemia at the base of pelvic fins; b–haemorrhages signs at the abdominal muscle and darkening of skin; c–haemorrhages signs at anal orifice; d–internal bleeding and haemorrhages; e–Greyish white foci in liver and colour is paler; f–Reddish colour haemorrhagic foci on intestine; g–enlarged gall bladder filled with emerald-green secretion; h–enlargement of spleen with deep red colouration; i–Haemorrhage symptoms on gut muscles.

of Golden Mahseer in PBS inoculated fishes was 43.24 ng mL $^{-1}$. The plasma cortisol level at various time intervals showed a significant increase in test group [t (29)=2.02, p<0.05]. The level of cortisol was highest at 24 h p.i. (79.56 ng mL $^{-1}$) and gradually decreases at 48 h and 96 h p.i. (62.98 and 42.71 ng mL $^{-1}$ respectively) (Figure 5b).

Discussion

Aeromonas hydrophila is the primary bacterial pathogen for many fish and aquatic organism, and thus, it is a great concern for the aquaculture industry [12,26]. The fish under the present study is also a valued and potential species for aquaculture in the Himalayan cold water region. Therefore, the present study was aimed to examine the effect of Aeromonas hydrophila infection on Golden Mahseer.

100 % dead-100(n-0.25/n).

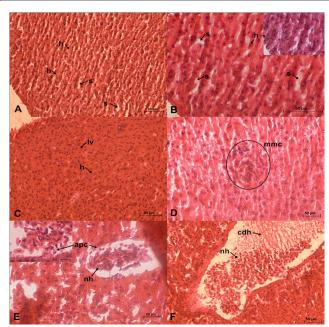

Figure 4: Liver microphotographs of Golden Mahseer showing normal hepatocytes (A&B) and hepatocytes after bacterial infection (C-F). A–Normal hepatocytes (h) and sinusoids (s) H&E × 100; B–Normal hepatocytes (h) and sinusoids (s) at higher resolutions H&E × 400 (Inset H&E × 1000); C–Shrunken hepatocytes and loss of vacuolation (Iv) due to glycogen depletion H&E × 100; D–Formation of melanomacrophage centre (mmc) due to bacterial infestation (bi) marked by circle H&E × 200; E–Necrosis of hepatocyte (nh) and inset showing accumulation of phagocytic cells (apc) at the site of necrosis H&E × 400; E–Heavy necrosis of hepatocytes (nh) along with the complete degradation of hepatocyte (cdh) H&E × 100.

Initially, we standardized the suitable temperature of 25°C for the growth of *Aeromonas hydrophila* in the laboratory condition as the ambient temperature in hill environment remains low (-2°C-25°C in different seasons). Many authors observed the growth of this bacterium within the range of 27°C-30°C [12,27] which we could not see in our conditions. The fish-pathogenic *Aeromonas* are also reported to be psychrophilic in nature and was isolated from diseased rainbow trout that lives at very low temperature (5°C-20°C) [27,28].

The level and dose of pathogenicity of the bacteria in several carp species were also found to be variable [26,29-31]. Therefore, the optimum dose of bacterial inoculation and pathogenicity was determined for the first time in this species and how this dose of bacteria interacts with the physiological mechanism was determined. Determination of $\rm LD_{50}$ in study organism before the experimental challenge is advantageous for successful experiment and induction of clinical signs and symptoms [32]. Where higher dose may cause mortality, the suboptimal treatment may not produce the desired symptoms. In the present study, an $\rm LD_{50}$ value of 1.74×10^5 cfu per 100 g of body weight was standardized for A. hydrophila in Golden Mahseer. $\rm LD_{50}$ value of A. hydrophila was previously determined for varies model and non-model fish species [26,30,33,34]. The standardized LD $_{50}$ value of A. hydrophila for invivo experiments would serve as a baseline data for future immune response studies.

The intraperitoneal inoculation of *A. hydrophila* produced similar signs and symptoms, reported during the disease progression in other fish species [33-35]. Clinical signs including weakness, slower movement, swimming closer to the surface, fin haemorrhages and red

patches at the gut region were observed during 24-48 h p.i. Similar observations were documented in A. hydrophila infected catfish [21]. The fishes showed noticeable signs of haemorrhages and abdominal swelling. Large external ulcerative lesions also developed in the injected area and around the anal orifice. Histological lesions were observed in liver (Figure 4) and the spleen, and kidney tissues were found diffused due to acute infection. Sundus and Jamal highlighted similar observations like structural fragmentation and necrosis of liver tissue and friable kidney [36]. Aeromonas hydrophila may itself initiate pathological processes and induce inflammation [32]. However, the role of extracellular products released during the infection may also play a significant role in causing degeneration and necrosis [37]. Also, histological symptoms were not performed in other tissues as the liver was the primary site of infections due to *Aeromonas* infection [17]. The infection was also very high in the liver in comparison to other tissues when plated on Agar plates at each time points of sample collection.

Dermal lesion with haemorrhagic foci may be correlated to bacterial haemorrhagic septicaemia mainly caused by *Aeromonas* sp. [21]. The study findings are similar to Cipriano and Laith & Najiah who observed the dermal ulcerative lesions, focal haemorrhages and inflammation in chronic infection of *Aeromonas* sp [18,21]. The histological findings of the study are similar to Laith & Najiah [21] who reported that *A. hydrophila* causes haemorrhagic sepsis, liver necrosis along with the accumulation of phagocytic cells at the site of necrosis. The results also agree with the finding of Afifi that various toxins and extracellular products such as hemolysin, protease and elastase released

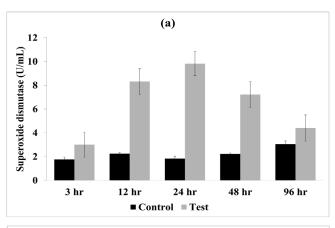

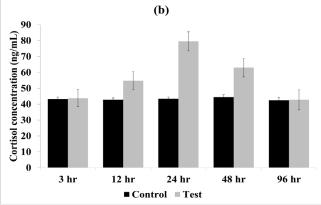

Figure 5: (a) The superoxide dismutase activity in control and test samples, (b) Concentrations of cortisol in plasma of test and control samples.

by *A. hydrophila* may cause severe hepatocyte necrosis [38]. Similarly, necrosis of hepatocytes and the presence of non-hepatocytic cells, probably the phagocytic cells (Figure 4E) in liver histology (Figure 4F) also indicate the systemic bacterial infection in the liver which is also shown previously in various pathological studies [17,20,39].

Pathogenicity of *Aeromonas* was also determined using the stress related SOD and cortisol parameters. Both the SOD and cortisol were elevated at a particular time and scaled down during the longer periods when the fish overcame the pathogenicity. Superoxide dismutase (SOD) acts as cyclic enzymes that catalyze the dismutation of superoxide radicals [40]. The amount of superoxide dismutase present in the cellular and extracellular environment is significant in the prevention of oxidative stress related diseases and can help to predict the defence mechanism of fish species [41,42]. Production of reactive oxygen species (ROS) is also an important mechanism of the vertebrate immune system [43]. They also possess various antioxidant enzymes to counteract the ROS and their adverse effects [41]. In the present study, a significant increase in SOD activity was observed at 24 h p.i. Wang studied the tissue-level activity and gene expression of two superoxide dismutase (MnSOD and Cu/Zn SOD) after A. hydrophila infection and found that the activity was highest in liver and kidney at 24 h p.i [44]. However, a subsequent decrease in SOD activity suggests the failure of SOD to remove superoxide radicals. These results are similar to that of Reddy [45]. The failure of SOD leads to accumulation of superoxides that ultimately may result in internal tissue necrosis. The necrotic lesions observed in liver tissue at 48 h p.i. may be the combined effect of infection and ROS species. Although, cortisol inhibit the immune response by suppressing the inflammatory substances; the amount of cortisol may serve as a useful indicator of stress level during infection in fishes [46]. The cortisol level was significantly (p<0.05) increased in blood plasma of Golden Mahseer after A. hydrophila challenge. The highest level was detected at 24 h p.i. which could be the combined effect of stress as well as bacterial infection. Increase in plasma cortisol level was reported in many piscine systems after bacterial infection [46,47]. Small and Bilodeau also reported the similar findings on cortisol level for channel catfish (Ictalurus punctatus) after exposure to Edwardsiella ictaluri [48]. High cortisol level was observed in Atlantic cod after experimental infection with Aeromonas salmonicida [49]. Increased cortisol level is commonly associated with stressful conditions of the fish principally during disease condition [50]. Endotoxin may also increase the plasma cortisol level that may suppress the immune response of the fish [51,52]. Hence, the increased level of plasma cortisol in Golden Mahseer may be associated with the stressful condition of fish as well as bacterial endotoxins. This is the first report on plasma cortisol level of Golden Mahseer in control and stress conditions. Handling during the bacterial and PBS inoculation as well as sampling may cause stress to the fishes, and its effect may not be neglected. However in the present study the cortisol level increased almost two folds in diseased fishes compare to control which is in agreement with the findings of Olsen and Haukenes and Barton who found the increased plasma cortisol level in diseased fishes [50,53].

Conclusion

In the present study, we determined the LD $_{50}$ concentration (1.74 \times 10^{5} cfu per 100 g body weight) of A. hydrophila and examined various pathophysiological symptoms during the disease progression. The sign and symptoms of severe bacterial haemorrhage were observed, and A. hydrophila was confirmed to be the etiological agent by re-isolation of a bacterium using spread plate method followed by sequencing of 16s rRNA sequencing from infected fishes (test group). Two major stress

indicators were also studied in test samples during the progression of infection. Superoxide dismutase activity and cortisol level were significantly high in test samples as compared to control. Severe liver necrosis and tissue damage were observed at 48 h p.i. Experimental conditions standardized in the present study will serve as a baseline data for further studies on Golden mahseer. Also, the knowledge of various symptoms during pathogenesis help to understand the course of pathogenesis and overall immune response of fishes which can be very beneficial to control and prevent the disease outbreaks in farmed fishes

Acknowledgement

The authors acknowledge to Indian Council of Agricultural Research (ICAR) and Department of Biotechnology (DBT), Government of India, New Delhi, for laboratory facilities and financial support (under project ID BT/PR7162/AAQ/3/614/2012) to carry out this research activity.

References

- Mohindra V, Khare P, Lal KK, Punia P, Singh RK, et al. (2007) Molecular discrimination of five mahseer species from Indian peninsula using RAPD analysis. Acta Zool Sin 53: 725-732.
- Shahi N, Mallik SK, Sarma D (2014) Golden mahseer, Tor putitora-a possible candidate species for hill aquaculture. Aquaculture Asia pp: 22-28.
- Bhatt JP, Pandit MK (2015) Endangered Golden mahseer Tor putitora Hamilton: a review of natural history. Rev Fish Biol Fisheries.
- FAO (Food and Agriculture Organization of the United Nations) (2014) Food and Agriculture Organization of the United Nations Crop Production and Trade Statistics.
- Talwar PK, Jhingran AG (1991) Inland Fisheries of India and Adjacent Countries. Oxford and I B H Publication Co. Calcutta pp: 1-1158.
- Pandey AK, Patiyal RS, Upadhyay JC, Tyagi M, Mahanta PC (1998) Induced spawning of the endangered golden mahseer, Tor putitora, with ovaprim at the state fish farm near Dehradun. Indian J Fish 45: 457-459.
- Bhatt JP, Nautiyal P, Singh HR (2004) Status (1993-1994) of the endangered fish himalayan mahseer Tor putitora (Hamilton) (Cyprinidae) in the Mountain Reaches of the River Ganga. Asian Fish Sci 17: 341-355.
- Pillay TVR, Kutty MN (2005) Aquaculture, Principles and Practices. Blackwell Publishing Ltd, Oxford, UK pp: 630.
- Leung TLF, Bates AE (2013) More rapid and severe disease outbreaks for aquaculture at the tropics: Implications for food security. J Appl Ecol 50: 215-222
- Barat A, Kumar R, Goel C, Singh AK, Sahoo PK (2015) De novo assembly and characterization of tissue-specific transcriptome in the endangered golden mahseer, Tor putitora. Meta Gene 7: 28-33.
- Zorrilla I, Chabrillon M, Arijo S, Diaz-Rosales P, Martinez-Manzanares E, et al. (2003) Bacteria recovered from diseased cultured gilthead sea bream (Sparus aurata L.) in southwestern Spain. Aquaculture 218: 11-20.
- Janda JM, Abbott SL (2010) The Genus Aeromonas: Taxonomy, Pathogenicity, and Infection, Clin Microbiol Rev 23: 35-73.
- Angka SL, Lam TJ, Sin YM (1995) Some virulence characteristics of Aeromonas hydrophila in walking catfish (Clarias gariepinus). Aquaculture 130: 103-112.
- 14. Sahu S, Das BK, Pradhan J, Mohapatra BC, Mishra BK, et al. (2007) Effect of Mangifera indica kernel as a feed additive on immunity and resistance to Aeromonas hydrophila in Labeo rohita fingerlings. Fish Shellfish Immun 23: 109-118.
- Reyes-Becerril M, Lopez-Medina T, Ascencio-Valle F, Esteban MA (2011) Immune response of gilthead seabream (Sparus aurata) following experimental infection with Aeromonas hydrophila. Fish Shellfish Immun 31: 564-570.
- Tran NT, Gao ZX, Zhao HH, Yi SK, Chen BX, et al. (2015) Transcriptome analysis and microsatellite discovery in the blunt snout bream (Megalobrama amblycephala) after challenge with Aeromonas hydrophila. Fish Shellfish Immun 45: 72-82.
- Yardimci B, Aydin Y (2011) Pathological findings of experimental Aeromonas hydrophila infection in Nile tilapia (Oreochromis niloticus). Ankara Univ Vet Fak Derg 58: 47-54.

- Cipriano RC, Bullock GL, Pyle SW (2001) Aeromonas hydrophila and Motile Aeromonad Septicemias of Fish. Fish Disease Leaflet 68, US Department of the Interior Fish & Wildlife Service, Washington.
- 19. Austin B, Austin DA (2007) Bacterial Fish Pathogens, Disease of Farmed and Wild Fish. Springer Praxis, Godalming, UK.
- Sun S, Zhu J, Jiang X, Li B, Ge X (2014) Molecular cloning, tissue distribution and expression analysis of a manganese superoxide dismutase in blunt snout bream Megalobrama amblycephala. Fish Shellfish Immunol 38: 340-347.
- 21. Laith AR, Najiah M (2013) Aeromonas hydrophila: Antimicrobial Susceptibility and Histopathology of Isolates from Diseased Catfish, Clarias gariepinus (Burchell). J Aquac Res Development 5: 2.
- Wu CJ, Wu JJ, Yan JJ, Lee HC, Lee NY, et al. (2007) Clinical significance and distribution of putative virulence markers of 116 consecutive clinical Aeromonas isolates in southern Taiwan. J Infect 54: 151-158.
- Akhtar MS, Pal AK, Sahu NP, Ciji A, Mahanta PC (2013) Thermal tolerance, oxygen consumption and haemato-biochemical variables of Tor putitora juveniles acclimated to five temperatures. Fish Physiol Biochem 3: 1387-1398.
- 24. Miller LC, Tainter ML (1944) Estimation of LD_{so} and its error by means of log-probit graph paper. Proc Soc Exp Bio Med 57: 261.
- Bancroft JD, Layton C, Suvarna SK (2013) Bancroft's theory and practice of histological techniques. Churchill Livingstone Elsevier, Edinburgh, UK, pp: 69-156
- 26. Sarkar MJA, Rashid MM (2012) Pathogenicity of the bacterial isolate Aeromonas hydrophila to catfishes, carps and perch. J Bangladesh Agric Univ 10: 157-161
- 27. Shahi N, Mallik SK, Sahoo M, Das P (2013) Biological characteristics and pathogenicity of a virulent Aeromonas hydrophila associated with ulcerative syndrome in farmed rainbow trout, Oncorhynchus mykiss (Walbaum), in India. ISR J Aquacult-Bamid 65: 926-936.
- 28. Molony B (2001) Environmental requirements and tolerances of Rainbow trout (Oncorhynchus mykiss) and Brown trout (Salmo trutta) with special reference to Western Australia: A review. Fish Res Rep West Aust 130: 1-28.
- Ali MF, Rashid M, Rahman MM, Haque MN (2014) Pathogenicity of Aeromonas hydrophila in Silver Carp Hypophthalmichthys molitrix and its Control Trial. IOSR J Agric Vet Sci 7: 2319-2372.
- Sahoo PK, Pillai BR, Mohanty J, Kumari J, Mohanty S, et al. (2007) In vivo humoral and cellular reactions, and fate of injected bacteria Aeromonas hydrophila in freshwater prawn Macrobrachium rosenbergii. Fish Shellfish Immun 23: 327-340
- 31. Sahoo PK, Mahapatra KD, Saha JN, Barat A, Sahoo M, et al. (2008) Family association between immune parameters and resistance to Aeromonas hydrophila infection in the Indian major carp, Labeo rohita. Fish Shellfish Immun 25: 163-169.
- Rey A, Verjan N, Ferguson HW, Iregui C (2009) Pathogenesis of Aeromonas hydrophila strain KJ99 infection and its extracellular products in two species of fish. Vet Rec 164: 493-499.
- Rodriguez I, Novoa B, Figueras A (2008) Immune response of zebrafish (Danio rerio) against a newly isolated bacterial pathogen Aeromonas hydrophila. Fish Shellfish Immun 25: 239-249.
- 34. Harikrishnan R, Rani MN, Balasundaram C (2003) Hematological and biochemical parameters in common carp, Cyprinus carpio, following herbal treatment for Aeromonas hydrophila infection, Aquaculture 221: 41-50.
- Pullium JK, Dillehay DL, Webb S (1999) High Mortality in Zebrafish (Danio rerio). Contemp Top Lab Anim Sci 38: 80-83.
- 36. Sundus AAA, Jamal KHA (2012) Detection and study of the experimental $\,$

- infection of Aeromonas strain in the common carp (Cyprinus carpio L.). The Iraqi J Vet Med 36: 222-230.
- Khalil AH, Mansour EH (1997) Toxicity of crude extracellular products of Aeromonas hydrophila in tilapia, Tilapia nilótica. Lett Appl Microbiol 25: 269-272.
- 38. Afffi SH, Al-Thobiati S, Hazaa MS (2000) Bacteriological and histopathological studies on Aeromonas hydrophila infection of Nile Tilapia (Oreochromis niloticus) from fish farms in Saudi Arabia. Assiut vet Med J 84: 195-205.
- Ray SD, Homechaudhuri S (2014) Morphological and functional characterization of hepatic cells in Indian major carp, Cirrhinus mrigala against Aeromonas hydrophila infection. J Environ Biol 35: 253-258.
- 40. Fridovich I (1986) Biological effects of the superoxide radical. Arch Biochem Biophys 247: 1-11.
- Catap ES, Jimenez MRR, Tumbali MPB (2015) Immunostimulatory and antioxidative properties of corn silk from Zea mays L. in Nile tilapia, Oreochromis niloticus. Int J Fish Aquac 7: 30-36.
- 42. Umasuthan N, Bathige SD, Revathy KS, Lee Y, Whang I, et al. (2012) A manganese superoxide dismutase (MnSOD) from Ruditapes philippinarum: comparative structural and expressional-analysis with copper/zinc superoxide dismutase (Cu/ZnSOD) and biochemical analysis of its antioxidant activities. Fish Shellfish Immunol 33: 753-765.
- 43. Das A, Sahoo PK, Mohanty BR, Jena JK (2011) Pathophysiology of experimental Aeromonas hydrophila infection in Puntius sarana: early changes in blood and aspects of the innate immune-related gene expression in survivors. Vet Immunol Immunopathol 142: 207-218.
- 44. Wang X, Wang L, Ren Q, Yin S, Liang F, et al. (2016) Two superoxide dismutases (SODs) respond to bacterial challenge identified in the marbled eel Anguilla marmorata. Aquaculture 451: 316-325.
- 45. Reddy TK, Prasad TNVKV, Reddy SJ (2014) Studies on combined effect of Aeromonas hydrophila and cadmium on lipid peroxidation and antioxidant status in selected tissues of Indian freshwater major carp, Catla catla: role of silver nanoparticles. IOSR J Pharm 4: 1-7.
- Balm PHM, Lieshout EV, Lokate J, Wendelaar-Bonga SE (1995) Bacterial lipopolysaccharide (LPS) and interleukin 1 (IL-1) exert multiple physiological effects in the tilapia Oreochromis mossambicus (Teleostei). J Comp Physiol B 165: 85-92.
- Swain P, Nayak SK, Nanda PK, Dash S (2008) Biological effects of bacterial lipopolysaccharide (endotoxin) in fish: A review. Fish Shellfish Immun 25: 191-201.
- Small BC, Bilodeau AL (2005) Effects of cortisol and stress on channel catfish (Ictalurus punctatus) pathogen susceptibility and lysozyme activity following exposure to Edwardsiella ictaluri. Gen Comp Endocrinol 142: 256-262.
- Magnadottir B, Gisladottir B, Audunsdottir SS, Bragason BTH, Gudmundsdottir S (2010) Humoral response in early stages of infection of cod (Gadus morhua L.) with atypical furunculosis. Icel Agric Sci 23: 23-35.
- Olsen YA, Falk K, Reite OB (1992) Cortisol and lactate levels in Atlantic salmon Salmo salar developing infectious anaemia (ISA). Dis aquat Org 14: 99-104.
- 51. Barton BA, Iwama GK (1991) Physiological changes in fish from stress in aquaculture with emphasis on the response and effects of corticosteroids. Ann Rev Fish Dis 1: 3-26.
- Barton BA (2002) Stress in Fishes: A diversity of responses with particular reference to changes in circulating corticosteroids. Integr Comp Biol 42: 517-525
- 53. Haukenes AH, Barton BA (2004) Characterization of the cortisol response following an acute challenge with lipopolysaccharide in yellow perch and the influence of rearing density. J Fish Biol 64: 851-862.