

**Open Access** 

## Parasitological and Comparative Pathological Studies on Monogenean Infestation of Cultured Sea Bream (*Sparus aurata*, Spariidae) in Egypt

Nisreen E. Mahmoud<sup>1\*</sup>, Mahmoud AM<sup>2</sup> and Fahmy MM<sup>1</sup>

<sup>1</sup>Department of Parasitology, Faculty of Veterinary Medicine, Cairo University, Egypt <sup>2</sup>Department of Pathology, Faculty of Veterinary Medicine, Cairo University, Giza 12211, Egypt

#### Abstract

This investigation was realized between December 2012 to November 2013. A total of 400 Sea bream (*Sparus aurata*) were sampled with history of loss of appetite and sluggish movement with increased breathing frequency, were investigated in terms of monogenean parasites .The prevalence, seasonal dynamics, mean intensity as well as the histopathological influence of the detected monogeneans were estimated. The standard parasitological methods were used in the survey and yielded four monogenean species on the Sea bream gills: *Furnestinia Echeneis* (58.59% of invaded fish), *Encotyllabe spari* 32.81%, *Sparicotyle chrysophrii* 25.78% and Choriocotyle chrysophrii 17.19%. The total prevalence was 32% and the highest rate was recorded during summer. With the exception of *Encotyllabe spari*, the detected parasites are new records for the monogenean fauna of Egypt (new geographical record) and also Sea bream (*Sparus aurata*) is a new host record for the monogenean *Choriocotyle chrysophrii*.

Histopathological examination revealed different pathological changes in the affected branchial tissue. The lesions were depended on the type of the detected monogenea. Necrosis of the gill lamellar epithelium, hyperplasia of mucous secreting cells and focal areas of denuded epithelium were the most common lesions noticed at the sites of parasites attachment.

Keywords: Sea bream, Cultured, Monogenea, Histopathology, Egypt.

## Introduction

The intensification of aquaculture and globalization of the seafood trade have led to remarkable development in the aquaculture industry which play a role in the development of many national economics and in meeting demands for aquatic animal production [1]. The industry has been plagued with disease problems caused by bacterial, viral, fungal and parasitic pathogens which are associated with mortality causing substantial economic losses. Although it is well understood that parasites have a major impact on marine aquaculture, yet relatively few published reports about marine fish parasites in Egypt and are mostly restricted to wild fish [2-4]. Sea bream (*Sparus aurata*) is marine Fish with economic value and wide spread all over the world especially in the Mediterranean Sea. In Egypt, farming of Sea bream is at an early stage of development, it has started in late 1980 `s and is still restricted to few farms and float cages in the Mediterranean Sea [5].

Among the most species rich classes of fish parasites, are monogenean trematodes which commonly inhabet fish gills and skin. There are two types of monogeneans based upon the opisthohaptor morphology: Monopisthocotylean monogeneans such as Furnestinia echeneis and Encotyllabe spari which are globally frequent in wild populations and can be pathogenic to cultured fish, [6,7] and Polyopisthocotyleans ones which are pathogenic to economically important fish around the world, [8,9] Amongst them, Choriocotyle chrysophrii and also Sparicotyle chrysophrii which was recorded as the most threatening ectoparasites for Sea bream (Sparus aurata) culture [10,11]. High infestation with monogeneans through their attachment and feeding, may lead to significant fish mortality as a consequence of respiratory distress, tissue damage and secondary bacterial and fungal infections. In addition, many traits such as monoxeny, rapid reproduction and hermaphroditism enable them to cause serious damage in both wild species and farmed stocks [12-14].

From pathological point of view, the induced lesions depend

on the type of monogenea and Some of them induce closely similar tissue changes [15,16]. Monogeneans feed mainly on the superficial layers of the skin and gills, this feeding activity is irritating and thus often causes skin cloudiness or focal reddening resulting from excess mucus production [17] Several blood-feeding polyopisthocotylean monogeneans have been shown to induce gill damage and mortality [18,19].

The present investigation was done on cultured Sea bream, *Sparus aurata* from a private marine fish farm in Domietta province, Egypt depending on a history of respiratory distress manifested by sluggish movement with increased breathing frequency. The aim was to identify the monogenean fauna parasitic on cultured Sea bream (*Sparus aurata*), their prevalence, seasonal dynamics as well as the histopathological changes induced by each of the detected species.

## Material and Methods

#### Fish

During the period from December 2012 to January 2013, 400 fish specimens of cultured Sea bream, *Sparus aurata* (Sparidae) were obtained seasonally from a private fish farm in Ezbet Elborg area (in corresponding to Mediterranean sea ), Domietta province. Fish body

\*Corresponding author: Mahmoud NE. Department of Parasitology, Faculty of Veterinary Medicine, Cairo University, Egypt, Tel: +20-12-262-51648; E-mail: drnisreene@hotmail.com

Received October 28, 2014; Accepted November 26, 2014; Published December 03, 2014

Citation: Mahmoud NE, Mahmoud AM, Fahmy MM (2014) Parasitological and Comparative Pathological Studies on Monogenean Infestation of Cultured Sea Bream (*Sparus aurata*, Spariidae) in Egypt. Oceanography 2: 129. doi: 10.4172/2332-2632.1000129

**Copyright:** © 2014 Mahmoud NE, et al. This is an open-access article distributed under the terms of the Creative Commons Attribution License, which permits unrestricted use, distribution, and reproduction in any medium, provided the original author and source are credited.

Citation: Mahmoud NE, Mahmoud AM, Fahmy MM (2014) Parasitological and Comparative Pathological Studies on Monogenean Infestation of Cultured Sea Bream (Sparus aurata, Spariidae) in Egypt. Oceanography 2: 129. doi: 10.4172/2332-2632.1000129

Page 2 of 6

weights and lengths were ranged from 50 up to 200 gm and 15 to 25 cm respectively. Samples were transported to the laboratory of parasitology department; Faculty of veterinary medicine, Cairo University in aerated tanks partially filled with its natural water and was kept alive until investigation.

#### Parasitological examination

#### 1 Macroscopic examination

Skin surface, fins and gills were examined by naked eyes and with the help of dissecting microscope for any attached parasites, lesions or external changes.

#### 2 Microscopic examinations

Four to sex mucous smears were immediately prepared from the skin and fins with the aid of microscopic slides and subsequently examined with the aid of a dissecting microscope. Fish were killed by severing the spinal cord behind the head. Once euthanized, gills were carefully removed and placed in separate petri dishes containing normal saline to remove any excess gill mucus, and they were examined for monogenean parasites under a stereomicroscope. Live parasites were slightly compressed between a slide and a cover slip prior to being examined under a light microscope. The collected monogeneans were fixed in 4% formalin for permanent whole mount preparation [20].

Measurements were taken on fixed specimens using ocular micrometer calibrated against a stage micrometer. Prevalence, mean intensity and measurements followed the guidelines of [21]. Microphotographs were taken. Identification of the parasites was made according to the works of [22,23] and available literatures.

#### Histopathological examination

Tissue specimens from gills were fixed in 10% neutral buffered formalin for routine histopathological examinations. The fixed samples were washed in tap water overnight and exposed to ascending concentrations of ethanol (70, 80, 90 and 100%), cleared in xylene and embedded in paraffin. Tissue slides of 5 µm thick sections were prepared and stained by hematoxylin and eosin (H&E). The histopathological preparation was performed according to [24,25].

#### Results

#### **Results of parasitological examination**

#### 1-Macroscopic examination:

The affected gills appeared pale with excessive mucous secretions forming claudy film of slime.

#### 2-Microscopic examination:

Four species of monogenea belonged to four families were detected in gills of cultured Sea bream (Sparus aurata).

#### Morphological description of the detected monogenea species

Encotyllabe spari [23] (Monopisthocotylea: Capsalidae) Description (Figure 1): Body is cylindrical, measuring 1.06 -2.02 mm in length (excluding the peduncle of the opisthaptor) and 0.23 - 0.30mm as maximum width. Anteriorly, two oval anterior suckers are surrounded by membranous lobe with ventral infolded margens. Pharynx is 0.05 -0.07mm in diameter and at its level, two pairs of eye spots are present. The caeca run posteriorly with many ramifying branches. Opisthaptor is the form of muscular disk connected to the body by muscular peduncle provided with a thin marginal membrane and armed with one pair of large stout anchors (0.08-0.13 mm long), one pair of simple anchors (0.01-0.02 mm long) and 14 marginal hooks (0.01-0.02 mm long). Two oval testes are situated pre-equatorial measuring 0.02-0.11 mm by 0.04-0.15 mm. Cerrus pouch is elliptical. Ovary is ovalm pre- testicular measuring 0.03-0.05 by 0.02-0.03mm. Vetelline follicles are extensive, filling lateral and post testicular region of the body.

#### Furnestinia Echeneis (Monopisthocotylea: Diplectanidae)

Description (Figure 2) : The body is 0.5- 0.8 mm in length and 0.1- 0.2 mm in width in ovary level. One pair of tri-lobed head organs and two pairs of eye spots are present anteriorly. Pharynx is rounded (0.03 -0.05mm in diameter). Haptor is 0.1- 0.2mm in diameter with lamellar shaped dorsal and ventral squamodiscs having numerous concentric rows of paired lamellae and two pairs of anchors supported

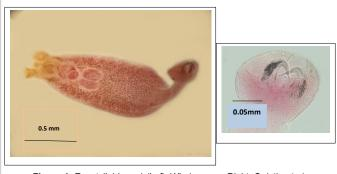

Figure 1: Encotyllabi spari (Left: Whole worm Right: Opisthaptor).

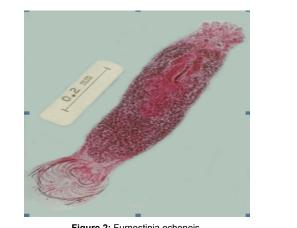

Figure 2: Eurnestinia echeneis

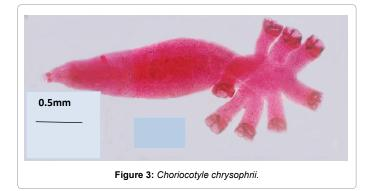

Page 3 of 6

with one middle and two lateral bars. Testis is large, lying in the middle of the body, measuring 0.06 -0.08 by 0.07 -0.09 mm. Single prostatic reservoir and a sclerotized copulatory organ are clearly appeared. Ovary is pre-testicular, looping around the intestinal limb. The vitellaria are follicular extending from the pharynx level to the haptor.

### Family Diclidophoridae

**Choriocotyle chrysophrii**, **Description** (Figure 3 by Mahmoud, 1994): Body is fusiform with attenuated anterior end. It measures 2.43 – 4.01 mm long and 0.52 - 0.73 wide. The prohaptor has one pair of suchers . Pharynx is large (0. 05 – 0.08 x 0.7- 0.9 mm). Genital pore is median, lying on the level of oesophogial biforcation and armed with hooks of 0.1- 0.2mm long. The opisthaptor is terminal with four pairs of pedunculated clamps with a terminal lappet between the last one. The clamp has chitinious pieces and curved lateral bars. Testes are

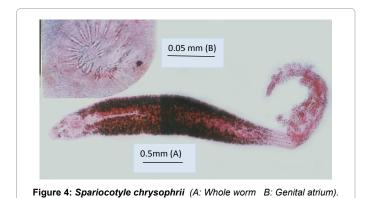

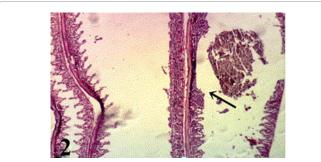

**Figure 5:** Gills of sea bream (*Sparus aurata*) showing necrosis and desquamated epithelium with remnants of the parasite(arrow). H& E stain x 100.

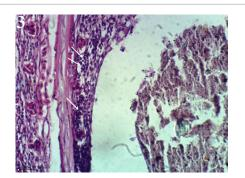

Figure 6: Higher magnification of fig 5+. showing mononuclear cells infiltration in the necrotic tissue of secondary gill lamellae (arrow). H& E stain x 400.

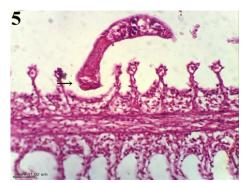

**Figure 7:** Gills of sea bream (*Sparus aurata*) showing showing *Furnestinia* echeneis parasite attached to secondary gill lamellae (arrow). H& E stain x 400.

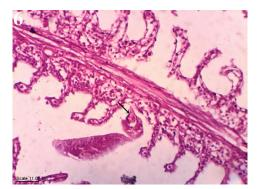

Figure 8: Gills of sea bream (Sparus aurata) showing sercum- scibed area of detached epithelium (arrow). H& E stain x 400.

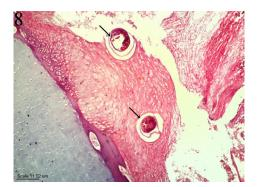

Figure 9: Gills of sea bream (Sparus aurata) showing larvae of the parasite in the gill raker near the carilagenous part of the gill arch (arrow). H& E stain x 400.

numerous (18 -25 in number) and post ovarian. Vitelline follicle fills most of the body. Ovary is median and folded.Vagina is absent.

#### Sparicotyle chrysophrii (Polyopisthocotylea: Microcotylidae)

**Description** (Figure 4 by Mahmoud and Shaheed. (1998): Body is 4.3 -5.5 mm in length, 0.5-0.7 mm in width in ovary level. Anterior there are two buccal suckes with septum and numbers of minute spines. Pharynx is 0.03 -0.04 in diameter. Oesophagus has two lateral diverticula. Intestinal caeca extends posteriorly with inner and outer diverticula. Haptor is triangular in profile and bordered with numerous (60 -70) pair of small clambs of uniform structure. Testes are ovoid in

Page 4 of 6

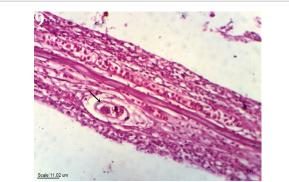

**Figure 10:** Gills of sea bream (*Sparus aurata*) showing larvae of the parasite in the secondary gill lamellae (arrow). Note: Lamellar fusion and hyperplasia. H& E stain x 400.

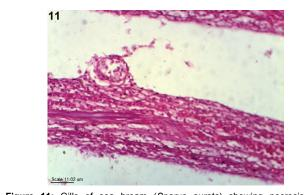

**Figure 11:** Gills of sea bream (*Sparus aurata*) showing necrosis and desquamation of the epithelium together with lamellar fusion and hyperplasia (arrow). H& E stain x 400.

shape, vary in number (15-20) and each measuring 0.06 - 0.08 mm. Genital atrium is armed with 34- 40 spines with curved tips. Ovary is inverted U shaped and lying pre-testicular. Vitellaria are follicular and coextensive.

# Prevalence and seasonal dynamics of monogenean species infestation: (Table 1).

In the present study, out of the examined 400 *Sparus auratus* fish, 128 (32.0%) were found infested with monogenea. The highest rate of infestation was recorded during summer (49%) while the lowest was during winter (19%).

Monopisthocotylean species (*Furnestinia echeneis* and *Encotyllabi* spari) were the most abundant infesting 18.75% and 10.50% of the examined fish respectively. Mixed infestation was noticed between all detected species.

#### **Results of histological examination**

The histopathological examination revealed severe pathological lesions in some of the examined cases while in others, the changes were mild. The lesions ranged from mucous cells hyperplasia to complete necrosis of the branchial epithelium or even desquamation. Haemorrhage and oedema were also noticed.

The examined lamellar tissue infested with *Encotyllabi spari* showed marked branchitis characterized by mononuclear cells infiltrating the branchial epithelium. The affected parts appeared with necrosis and

desquamated epithelium with remnants of the parasite (Figure 5). In such cases mononuclear cells infiltration was not uncommon (Figure 6).

In case of *Furnestinia echeneis* infestation, the lesions were relatively milder and focal. The parasites were easily detected in the affected gills (Figure 7). The sites of parasite attachment showed sircum-scribed area of detached epithelium (Figure 8), it seems to be resulted from feeding of the parasite on the lamellar tissue. However the inflammatory reactions and fusion of the secondary lamellae were scanty.

The infestation with *Choriocotyle chrysophrii* was characteristic. The eggs of the parasites were embedded in the bronchial tissue. In such cases there was no evidence of lamellar fusion or hyperplasia while lamellar edema was a common finding. Some of the examined cases revealed bronchitis and lamellar fusion, such lesions were accompanied with detection of larvae in the bronchial tissue either in secondary gill lamellae and/ or gill rakers (Figures 9, 10).

The infestation with *Spariocotyle chrysophrii* induced severe pathological lesions in the bronchial epithelium. The lamellar tissue showed necrosis and desquamation of the epithelium together with lamellar fusion and hyperplasia (Figure 11,12). In such cases hemorrhage and edema were not uncommon.

## Discussion

In the present study, examination of 400 *Sparus aurata* samples for monogenean parasites was done depending on a history of respiratory manifestation symptoms. .Macroscopic examination revealed marked paleness of the infested fish gills with excessive mucous secretions forming claudy film of slime, the result which agree with that noticed by Paperna,I.(1991) for monogenean gill affection

Season	No of fish		No. of infested fish with			
			Encotyllabe	Furnestinia	Sparicotyle	Choriocotyle
	Examined	Infested (%)	spari	echeneis	chrysophrii	chrysophrii
Winter	100	19	4	10	5	2
Spring	100	33	9	16	8	4
Summer	100	48	20	34	13	11
Autumn	100	28	9	15	7	5
Total (%)	400	128 (32)	42 (10.50)	75 (18.75)	33 (8.25)	22.0 (5.5)

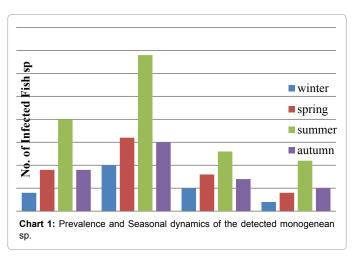

Table 1: Prevalence and seasonal dynamics of the detected monogenean species.

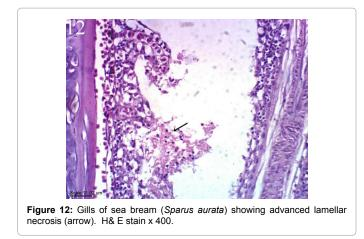

Four types of monogenean parasites were isolated from the gills of sea bream and identified as *Encotyllabe spari*, *Furnestinia Echeneis*, *Choriocotyle chrysophrii* and *Sparicotyle chrisophrii* depending on the morphological characteristics studied by light microscopy. The percentage of infected sea breams with monogenean parasites during the present survey is 32%. Previous study done by [34] reported nearly the same rate (32,21%) while that reported by [29,30] were markedly different and were 4.44% and 49,80% respectively. The highest rate of infestation was recorded during summer (49%) while the lowest was during winter (19%), this is might be attributed to the suitability of the water temperature to the reproduction and abundance of the detected monogenean parasites.

*Encotyllabe spari* was detected in 32.81% of the infested fish; this rate is much higher than that reported by Pellicer. In the Mediterranean Sea (2) and by Kardousha [26], (8%) in Arabian Gulf. The detected *Encotyllabe spari was* morphologically similar to those described by Yamaguti et al [24,27]. This species is geographically widespread with a wide range of hosts; it was reported in the Atlantic Ocean by Khon [28], in the Persian Gulf [27]. This is the second record of this monogenean species in Egypt as the first one was by Mahmoud and Shaheed from *Serranus fasciatus* in Gulf of Suez.

*Furnestinia echeneis* in the present survey, showed the highest rate among the infested fish (58.59%) with the maximum rate during summer. In contrast, Revarsat [6] denoted that, rate of infestation with this parasite increase in spring, this is might be attributed to the difference in environmental condition and locality. Higher prevalence of *F. echeneis* (73.2%) in the wild sea bream population was recorded by Mladineo, among cage-reared sea bream in Mediterranean Sea. No cases of mortality were recorded among the infested fish in spite of the high intensity of F. echeneis their gills, the data which came in agreement with Quaglio [29]. On the other hand, *F. echeneis* caused high mortality due to sever necrosis on the gill and mass mucous secretion in *Siganus auratus*, [30] also in natural sea bream in Red Sea and Acabe Bay, [31].

*Sparicotyle chrisophrii was* recorded in relatively lower rate (8.25%) among the examined fish. This species was previously recorded by [2] with infection rate of 4,4% of sea bream gills and noticed the significant increase in number of infected individuals with the temperature increase. The recorded rate in this study is different from that presented by Mladineo [28] which stated 32.21%, [26] (53.2%). [8] and [38] also detected this parasite on the sea bream gills.

The recovered Choriocotyle chrysophrii recorded the prevalence

of 5.5% and sea bream was recorded as new host of this monogenea species as the species were previously recorded in other wide range of hosts as mentioned by [34].

Record of mixed infection between all detected monogenea species in the present investigation supports the finding of [35,36].

In present study, the pathological changes in the gills were different depend up on the type of the parasite which detected in the gills. The lesions were noticed in secondary gill lamellae and gill rakers in the area of gill arch, in this concern, Paperna [16] studied the pathogenesis and effect of some monogea infestation on the mortality of farmed fish and paid attention to the relation between the type of monogenea, site of attachment on the gills and mortality rate. He indicated that the sites of proliferation are dependent on the preferred sites of the monogenean species. Some prefers the tips of the gill filaments and causes mass mortality.

In this study, the detected lesions in case of *Encotyllabi spari* were severe and characterized by bronchitis, necrosis and desquamated epithelium. However, such lesions were nearly similar to those of *Spariocotyle chrysophrii* infestation. Molnar recorded similar pathological lesions caused by *D. vastator* and *D. lamellatus*, where severe hyperplasia of the epithelium of gill filaments was a common finding. Molnar added that, feeding on epithelial cells and anchorage (attachment) by the monogeneans cause severe destruction of the gills resulting in hemorrhage and metaplasia of the gill tissue.

The infestation with *Choriocotyle chrysophrii* showed characteristic eggs and/ or larvae embedded in the bronchial tissue, this result was in parallel with the finding of Whittington [37], who recorded that a few capsalids attach egg bundles to gill filaments.

No pathological signs are referred to *F. echeneis* infections, also with 50 specimens/gill arch infection intensity [29]. But in heavily infestation shows hyperplasia of gill epithelium with thickening of lamellae up to fusion. The gills show diffused degeneration and necrosis in the filament epithelial tissue [6].

*S. chrysophrii* shows a high pathogenicity at low infection intensity (8 parasites/gill arch) with gross lesions such as gill and systemic anemia already noticeable at necropsy. In this case histology shows severe hyperplasia of gill epithelium with thickening of lamellae up to fusion, and heavy sloughing off of the epithelial cells. Moreover the gills show diffused degeneration and necrosis in the residual epithelial tissue. The hematophagous attitude of *S. chrysophrii* is evident for the presence of several erythrocytes in the parasite gut [6,29].

#### References

- Haylor G, Bland S (2001) Integrating Aquaculture into Rural Development in Coastal and Inland Areas. Integrating Aquaculture into Rural Development in Coastal and Inland Areas. Aquaculture in the third Millennium. FAO Corporate Document Repository 2-81.
- Kareem M, Saady H, Ghaffar FA, Bashtar AR, Mehlhorn H, et al. (2011) A new species of the genus Heterobothrium (Monogenea: Diclidophoridae) parasitizing the gills of tiger puffer fish Tetraodon lineatus(Tetraodontidae). A light and scanning electron microscopic study. Parasitology Research, 110: 1119-1124
- Mahmoud NE (1990) Some studies on the helminth parasites marine water fishes in Suez Canal Area. M.V.Sc. Thesis (Parasitology).Fac. of Vet. Med. Suez Canal.
- Mahmoud NE, Iman B, Shaheed (1998) On some ectoparasites causing deleterious pathological effect among Red Sea fishes with the description of Polylabroides egyptiacus sp. 5<sup>th</sup> Sci. Cong. Proc. Vet. Med. J. Giza. 46: 493-506.

Citation: Mahmoud NE, Mahmoud AM, Fahmy MM (2014) Parasitological and Comparative Pathological Studies on Monogenean Infestation of Cultured Sea Bream (*Sparus aurata*, Spariidae) in Egypt. Oceanography 2: 129. doi: 10.4172/2332-2632.1000129

Page 6 of 6

- Bayoumy EM, Osman HAM, Laya F, El-Bana, Hassanain MA (2008) Monogenean parasites as bioindicators for heavy metals status in some Egyptian Red Sea Fishes. Global Veternaria 2: 117-122.
- Heba I, Mawla A, Walaa TE (2012) Some studies on parasitic infection among Morone labrax (Seabass fish) as bio-indicator of environmental conditions. Egyptian Journal for Aquaculture. 2.
- Abou E, Mohamed E (2013) Some Bacterial and Fungal affections Causing Disease Problems in Cultured Seabream Sparus Aurata in Damietta Governorate and Trials for Control. Arabian Aquaculture Society 8:357-372
- Reversat J, Silan P, Maillard C (1992) Structure of monogenean populations, ectoparasites of gilthead sea bream Sparus aurata. Marine biology 112: 43-47.
- Papoutsoglou SE, Costello MJ, Stamou E, Tziha G (1996) Environmental conditions at sea-cages, and ectoparasites on farmed European sea-bass, Dicentrarchus labrax (L.), and gilthead sea-bream, *Sparus aurata* L, at two farms in Greece. Aquacult.Res. 27: 25-34.
- Hayward C (2004) Polyopisthocotyleans and their impact on marine fish culture. In: K. uchmann (Ed.), Diagnosis and Control of Fish Diseases. Frederiksberg Bogtrykkeri A/S, Frederiksberg, Denmark 11.
- Hutson KS, Ernst I, Whittington ID (2007) Risk assessment for metazoan parasites of yellow tail kingfi sh Seriola lalandi (Perciformes: Carangidae) in South Australian sea-cage aquaculture. Aquaculture 271: 85-99.
- Sanz F (1992) Mortality of cultured sea bream (*Sparus aurata*) caused by an infection with a trematode of the genus Microcotyle. Bull. Eur. Assoc. Fish Pathol. 12: 186-188.
- Lia RP, Zizzo N, Tinelli A, Lionetti A, Cantacessi C (2007) Mass mortality in wild greater amberjack (*Seriola dumerili*) infected by *Zeuxapta seriolae* (Monogenea: Heteraxinidae) in the Ionian Sea. Bull. Eur. Assoc. Fish. P. 27: 108-111.
- Strona G, Stefani F, Galli P (2010) Monogenoidean parasites of Italian marine fish: an updated checklist. Ital. J. Zool. 77: 419-437.
- Akmirza A (2013) Monogeneans of fish near Gökçeada, Turkey. Turk J Zool 37: 441-448
- Molnar K (1972) Studies on gill parasitosis of the grass carps (*Ctenopharyngodon idella*) caused by *Dactylogyrus lamellatus Achmerov*, 1952. IV. Histopathological changes. Acta Veterinaria Academiae Scientiarum Hungaricae 22: 9-24.
- 17. Paperna I (1991) Diseases caused by parasites in the aquaculture of warm water fish. Annual Review of Fish Diseases 1: 155-194.
- Paperna I, Baudin LF (1979) Parasitic infections of sea bass, Dicentrarchus labrax L. and gilt head sea bream, Sparus aurata, in mariculture facilities in France. Aquaculture 16: 173-175.
- Paperna I, van As JG, Basson L (1984) Review of diseases affecting cultured cich lids. Fishelson L and Yaron Z (eds) Proceedings of an International Symposium on Tilapia Aquaculture. Tel Aviv University 174-184.
- Thoney DA, Hargis WHJ (1991) Monogenea (Platyhelminthes) as hazards for fish in confinement. Annu. Rev. Fish Dis. 1: 133-153.
- 21. Paperna I (1978) Occurence of fatal parasitic epizootics in maricultered tropical fish. Fourth International Congress of Parasitology, Warsawa 198.
- Bush AO, Lafferty KD, Lotz JM, Shostak AW (1997) Parasitology meets ecology on its own terms: Margolis et al. revisited. J Parasitol 83: 575-583.
- 23. Chisholm LA, Whittington ID (1998) Morphology and development of haptors among the Monocotylidae (Monogenea). Hydrobiologica 383: 251-261.
- 24. Yamaguti S (1963) *Helminthum Monogenea* and Aspidocotylea. Interscience Publishers, London.
- 25. Bancroft D, Stevens A, Turner R (1996) Theory and Practice of Histological Techniques (2nd Edn) Churchill Livingstone, Edinburgh, London, Melbourne.
- 26. Laetitia A, Quilichini Y, Marchand B (2010) Sparicotyle chrysophrii (Van

Beneden and Hesse 1863) (Monogenea: Polyopisthocotylea) parasite of cultured Gilthead sea bream Sparus aurata (Linnaeus 1758) (Pisces: Teleostei) from Corsica: ecological and morphological study. Parasitol Res 107 : 389-398.

- 27. Paperna I (1980) Amyloodinium ocellatum (Brown, 1931) (Dinoflagellida) infestations in cultured marine fish at Eilat, Red Sea: epizootiology and pathology. Journal of Fish Diseases. 3: 363-372.
- Mladineo I (2005) Parasite communities of Adriatic cage-reared fish. Diseases of Aquatic Organisms. 64: 77-83.
- 29. Boison Al (2012) Parasites Of Gills Of Sea Bream Farmed In Cage System. Agriculture & Forestry. 58: 111-119
- Fioravanti ML, Caffara M, Florio D, Gustinelli A, Marcer F, et al. (2006) Parasitic diseases of marine fish: epidemiological and sanitary considerations. Parassitologia 48: 15-18.
- Pellicer M, Campos A, Carbonell E (1994) Monogenean parasites of Sarpa salpa (Linnaeus, 1758) (Pisces: Sparidae) from the Western Mediterranean Sea. Research and Reviews in Parasitology. 53: 81-85
- Kardousha MM, Al-Ansi MA, Al-Khayat JA (2002) Monogenea of Arabian Gulf Fishes 3. Encotyllabe spari and E. Kuwaitensis (Capsalidae) From Qatari Waters. Rivista Di Parasitologia XIX (LXIII) N.
- 33. Khalil LF, Abdul-Salam IB (1988) The subfamily Encotyllabinae (Monogenea: Capsalidae) with the description of Alloencotyllabe caranxi n. g., n. sp. and *Encotyllabe kuwaitensisn*. sp. Systematic Parasitology 11: 139-150.
- Quaglio F, Florio D, Gustinelli A, Caffara M, Marcer F, et al. (2007) Gill monogeneans in marine fish cultured in Italy: histopathological observations, Parassitologia. 4: 75.
- 35. Whittington ID (1990) The egg bundles of the monogenean Dionchus remorae and their attachment to the gills of the remora, Echeneis naucrates. Int J Parasitol 20: 45-49.
- 36. Mladineo I, Marsic LJ (2007) Host switch of Lamellodiscus elegans (Monogenea: Monopisthocotylea) and Sparicotyle chrysophrii (Monogenea: Polyopisthocotylea) between cage-reared sparids. Veterinary Research Communications. 31: 153-160.
- Merella P, Garippa G, Salati F (2006) Parasites of cage cultured European seabass Dicentrarchus labrax and gilthead seabream Sparus aurata from Sardinia (western Mediterranean): first results. Parassitologia, 48: 290.
- Bashirullah AKM, Rado NE (1987) Co. occurrence of three species of Choriocotyle (Monogenea: Diclidophoridae) in the grunt Orthopristis ruber and their host specificity. J. Fish Biol 30:419-422.
- 39. Padros F, Crespo S (1995) Proliferative Epitheliocystis associated with monogean infection in juvenile Sea bream in the N.E. of Spain, Bulletin of the European Association of Fish Pathologists 15: 42.
- 40. Caffara M, Quaglio F, Fioravanti ML, Gustinelli A, Marcer F, et al. (2005) Coinfection Polysporoplasma dotted all (Myxozoa) and Sparicotyle chrysophrii (Monogenea) in sea bream (Sparus aurata). Acts Of Xii National Conference SIPI, Cesenatico (FC) 47.
- 41. Kohn A, Abramson B, Macedo B (1984) Studies on some monogenean parasites of *Haemulon sciurus* (Shaw, 1803) (Pomadasyidae). Journal of Helminthology 58: 213-218.
- 42. Alvarez-Pellitero P (2004) Report about fish parasitic diseases. Alvarez-Pellitero P, Barja JL, Basurco B, Berthe F and Toranzo AE (Eds) Mediterranean Aquaculture Diagnostic Laboratories 103–129.
- 43. Noga EJ (2000) Fish disease: Diagnosis and treatment. Iowa State University Press 92- 97.
- 44. Pritchard MH, Kruse GO (1982) The collection and preservation of animal parasites. Tech. Bull. No.1, Harold W.Manter Laboratory. Univ. Nebraska Press, Lincoln.
- 45. Mahmoud NE (1994) Some studies on the ecto parasites of some marine water fishes in Suez Canal Area. Ph.D Thesis (Parasitology).Fac. of Vet. Med. Suez Canal.