

Case Report

Open Access

Mutations in *ELANE* and *COH1* (*VPS13B*) Genes Cause Severe Neutropenia in a Patient with Cohen Syndrome

Lauren Beene $^{1,2},$ Baozhong Xin 1, Claudia Lukas 3 and Heng Wang $^{1,2^*}$

¹DDC Clinic -- Center for Special Needs Children, Middlefield, Ohio, USA

²Department of Pediatrics, Case Western Reserve University School of Medicine, Rainbow Babies and Children's Hospital, Cleveland, Ohio, USA

³Department of Hematology-Oncology, All Children's Hospital, St. Petersburg, Florida, USA

*Corresponding author: Heng Wang, MD, PhD, DDC Clinic -- Center for Special Needs Children, 14567 Madison Road, Middlefield, OH 44062, USA, Tel: 440-632-1668; Fax: 440-632-1668; Fax: 440-632-1697; E-mail: wang@ddcclinic.org

Received date: October 27, 2015; Accepted date: December 16, 2015; Published date: December 28, 2015

Copyright: © 2015 Beene L, et al. This is an open-access article distributed under the terms of the Creative Commons Attribution License, which permits unrestricted use, distribution, and reproduction in any medium, provided the original author and source are credited.

Abstract

In this case report we describe a patient with cohen syndrome and severe neutropenia. The patient was found to have a mutation of previously undetermined significance in the *ELANE* gene and compound heterozygous mutations in the *COH1* gene causing Cohen syndrome. While the mutation in *ELANE* may not have led to clinically significant neutropenia independently, the presence of this mutation in conjunction with mutations in *COH1* led to neutropenia that was more severe than what is typically seen in Cohen syndrome. This case report suggests that the combination of mutations in *ELANE* and *COH1*, both impacting similar intracellular trafficking mechanisms, led to an exaggerated clinical phenotype. Based on this case presentation, we encourage consideration of additional candidate genes when an identified genetic mutation cannot fully explain the scope or severity of the clinical picture, as recognition of all mutations impacting a clinical phenotype will help achieve a more comprehensive diagnosis.

Keywords: ELANE; ELA2; COH1; Severe congenital neutropenia; Cohen syndrome; Synergistic effect

Case

Introduction

Congenital neutropenia is characterized by chronic neutropenia presenting early in life and is attributed to numerous genetic causes, either isolated or as part of a syndrome [1]. The most common cause of isolated congenital neutropenia is *ELANE*-related severe congenital neutropenia (SCN) [2-4]. Additional cases of isolated congenital neutropenia have been attributed to mutations in other genes such as *CSF3R, GFI1, WAS*, and *CXCR4* [1]. Congenital neutropenia is also a feature of numerous genetic syndromes, including Kostmann disease (*HAX1*), SCN type 4 (*G6PC3*), Hermansky-Pudlak syndrome type 2 (*AP3B1*), Cohen syndrome (CS, *COH1*), and others [1].

Neutropenia in *ELANE*-related SCN is characteristically severe (absolute neutrophil count [ANC] <500 cells/µl) and is associated with significant bacterial infections in childhood, and affected individuals almost universally require treatment with granulocyte colony stimulating factor (G-CSF) [1,4]. The neutropenia of CS is described as non-cyclic, mild-to-moderate (ANC usually ranging from 500-1200 cells/µl), and not typically requiring treatment with G-CSF [5-8]. The extra-hematopoietic features of CS are broad and include facial dysmorphism, microcephaly, developmental delay, hypotonia, joint hypermobility, retinal dystrophy, progressive high myopia, and truncal obesity (OMIM #216550) [8-12].

In this case report we describe a patient with severe neutropenia who was found to have mutations in both *ELANE* and *COH1*.

A 14-year-old girl with complex medical history had been evaluated for severe chronic neutropenia over the course of four years. She was initially referred to hematology-oncology at age 10, and at that time her neutropenia was non-cyclical and ranged from mild-to-severe (ANC 200-1100 cells/ μ l). Her neutropenia continued to dip into the severe range, and at age 14 she experienced recurrent infections of Streptococcal pharyngitis, otitis media, and methicillin resistant *Staphylococcus aureus* skin lesions. She had a history of mouth ulcers and gingivitis, but no other significant infections.

Of note, the patient also had multiple congenital clinical findings including hypotonia, joint laxity, microcephaly, facial dysmorphism, myopia, and severe developmental delay. Previous evaluations to explain her neutropenia and syndromic features were unrevealing. There was no family history of clinically significant neutropenia or recurrent infections. There was no family history of consanguinity.

Physical exam was notable for microcephaly, short stature, and truncal obesity. Abnormal facial features included prominent eyebrows, prominent nasal tip, full lips with wide philtrum, and posteriorly rotated ears with simple helices. She had increased extensibility of the elbows and small joints, 2,3 toe syndactyly, and long and slender fingers and toes. She had one café-au-lait lesion on the abdomen.

Her neutropenia was then investigated more closely. Immunological causes of neutropenia were largely excluded. ANA and granulocyte antibody were negative. Immunoglobulins were within normal limits. Coombs test was weakly positive, which was suspected to be secondary to drug-effect as reticulocyte count was not elevated and she had no history of anemia. Her bone marrow biopsy was normal.

Page 2 of 4

Genetic testing was performed for mutations in the *ELANE* gene. Results revealed a heterozygous c.770C>T variant in exon 5 of *ELANE* in the patient (Figure 1), resulting in replacement of a proline with a leucine residue at codon 257 of the ELANE protein (p.Pro257Leu). The patient's father was heterozygous for this mutation, while he did not have a history of clinically significant neutropenia, he was later found to have borderline neutropenia with ANC 1400 cells/µl. The patient's mother was wild type for this variant.

As the *ELANE* mutation alone could not explain her extrahematopoietic features, a *COH1* (*VPS13B*) gene test was also performed and revealed 2 heterozygous mutations, a deletion of 4 nucleotides in exon 11 leading to frameshift (c.1495_1498delTTTG, p.Phe4991lefs*28), and a C to T nucleotide substitution in exon 14 leading to a stop codon (c.1915C>T, p.Arg639Ter) (Figure 1). While

not previously reported, these mutations are predicted to result in truncated protein. Further, none of them has been observed in the 1000 Genomes Project or the NHLBI Exome Sequencing Project databases, indicating they are not common benign variants in the general population. Thus the detection of these two mutations was consistent with a diagnosis of CS. The patient's father was found to be a carrier of the c.1915C>T mutation (Figure 1). The patient's mother did not carry a *COH1* mutation in her blood DNA, and thus the patient's second mutation could be explained by maternal mosaicism or *de novo* mutation.

Over the next few months the patient's ANC levels continued to decrease, with her lowest ANC 90 cells/ μ l. She was ultimately started on G-CSF with immediate improvement of her neutropenia.

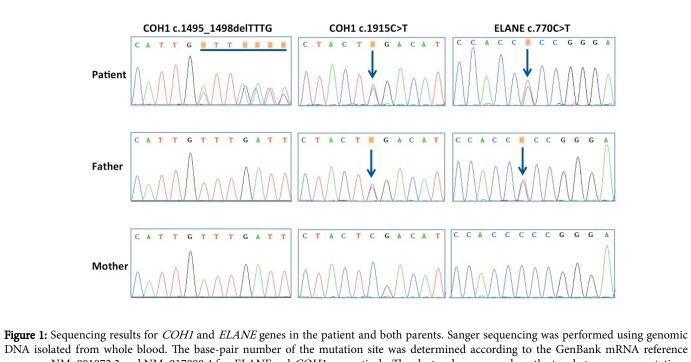

Figure 1: Sequencing results for *COH1* and *ELANE* genes in the patient and both parents. Sanger sequencing was performed using genomic DNA isolated from whole blood. The base-pair number of the mutation site was determined according to the GenBank mRNA reference sequence NM_001972.2 and NM_017890.4 for *ELANE* and *COH1*, respectively. The electropherograms show the two heterozygous mutations (c.1495_1498delTTTG and c.1915C>T) in *COH1*, and the heterozygous c.770C>T mutation in *ELANE*. Affected residuals are underlined or indicated by an arrow.

Discussion

Here we describe the atypical presentation of severe neutropenia in a girl with Cohen syndrome who also harbors a mutation of previously undetermined significance in *ELANE*, the gene most often associated with SCN [3]. This case brings to light the potential role of synergy in genetic disorders, as well as the importance of considering a second mutation when clinical and laboratory features cannot be explained by mutation in a single gene.

In this patient case, a heterozygous missense mutation was identified in the carboxyl terminus of *ELANE* (Pro257Leu). Multiple mutations associated with SCN have been discovered in this region, however Pro257Leu was previously described as having undetermined significance [13-16]. Specifically, Germeshausen et al. detected Pro257Leu in 2% of individuals with SCN or cyclic neutropenia (CN)

and in 1.2% of controls, and while this mutation was predicted to be deleterious, it was ultimately classified as a non-disease-causing low frequency polymorphism [15]. Similar variants of undetermined significance have also been found in nearby DNA regions such as Pro228Leu and Pro233Leu in individuals with SCN and CN [16,17].

Given these prior reports, as well as the status of the patient's father as carrying the Pro257Leu mutation, this patient's *ELANE* mutation could have been dismissed. However, we suspect the combination of mutations in *ELANE* and *COH1*, both impacting similar intracellular trafficking mechanisms, is what explains our patient's exaggerated phenotype. Indeed, *COH1* (or *VPS13B*; vacuolar protein sorting 13B) encodes a matrix protein required for maintained integrity of the peripheral Golgi membrane [18]. A recent study detected an abnormal glycosylation pattern in serum proteins of individuals with CS, and found early endosomes to be nearly absent in CS fibroblasts [19]. These findings, along with the known role of its *Saccharomyces cerevisiae* homologue *VPS13B* in trafficking of membrane proteins from the trans-Golgi network to the prevacuolar compartment, suggest *COH1* plays a role in endosomal-lysosomal trafficking [11].

Mutations in *ELANE* may lead to dysfunctional intracellular trafficking of the protein it encodes, neutrophil elastase [1,13,20-22]. Upon exposure to inflammatory stimuli, bactericidal neutrophil elastase is released to the extracellular environment [1,20]. It is suspected that mutated *ELANE* is not properly shuttled to azurophilic granules, and is instead sent in excess to the plasma membrane where it causes damage [21,22]. This theory is strengthened by the finding that mutated *ELANE* has impaired binding to AP3, an adaptor protein that shuttles cargo proteins from the trans-Golgi network to lysosomes [21,23]. Mutations in AP3 causes canine CN and Hermansky-Pudlak syndrome type 2, a genetic disorder of humans associated with neutropenia and partial albinism [14,21].

While SCN is traditionally considered a monogenetic disorder, the current case presentation adds support for the potential of more than one mutation to impact the phenotype of inherited neutropenia. Previous studies have also presented this possibility. In particular, Germeshausen et al. discussed a potential role for digenicity in the phenotypic spectrum of SCN in their report of four individuals each with mutations in 2 separate candidate genes [24]. Mutations in additional candidate genes such as *CSF3R*, *GF11*, *WAS*, and *CXCR4* may also potentially contribute to the phenotypic spectrum, however these genes were not specifically examined in this case report [1]. The potential for modifier genes such as the transcription factors GF11 and LEF-1 to impact clinical variability has also been proposed due their known ability upregulate expression of *ELANE* [25,26].

Conclusion

In conclusion, this patient's mutation in *ELANE* may not have led to clinically significant neutropenia. However, in conjunction with the compound heterozygous *COH1* mutations, the patient developed neutropenia that was more severe than what is typically seen in Cohen syndrome. Based on this we encourage consideration of additional candidate genes when an identified genetic mutation cannot fully explain the scope or severity of the clinical picture. Recognition of all mutations impacting a clinical phenotype will not only help achieve a more comprehensive diagnosis, but it will also help us gain a deeper understanding of the condition at hand.

Acknowledgement

We thank the family for their patience and support. The study was supported in part by Leonard Krieger Fund of the Cleveland Foundation (L2009-0078) and the William Bingham Foundation. We would also like to thank the staff of DDC clinic for their invaluable assistance in completion of this case report; in particular, Patti Gallagher, Chris Wensel, Karan Cechner, and Julia Szekely.

Grants/Financial Support

This work was supported by Leonard Krieger Fund of the Cleveland Foundation (L2009-0078) and William Bingham Foundation.

Disclosure of conflicts of interest

The authors have no conflicts of interest.

References

- 1. Donadieu J, Fenneteau O, Beaupain B, Mahlaoui N, Chantelot CB (2011) Congenital neutropenia: diagnosis, molecular bases and patient management. Orphanet J Rare Dis 6: 26.
- 2. Dale DC, Person RE, Bolyard AA, Aprikyan AG, Bos C, et al. (2000) Mutations in the gene encoding neutrophil elastase in congenital and cyclic neutropenia. Blood 96: 2317-2322.
- 3. Xia J, Bolyard AA, Rodger E, Stein S, Aprikyan AA, et al. (2009) Prevalence of mutations in ELANE, GFI, HAX, SBDS, WAS and G6PC3 in patients with severe congenital neutropenia. Br J Haematol 147: 535-542.
- Skokowa J, Germeshausen M, Zeidler C, Welte K (2007) Severe congenital neutropenia: inheritance and pathophysiology. Curr Opin Hematol 14: 22-28.
- 5. Norio R, Raitta C, Lindahl E (1984) Further delineation of the Cohen syndrome; report on chorioretinal dystrophy, leukopenia and consanguinity. Clin Genet 25: 1-14.
- 6. Kivitie-Kallio S, Rajantie J, Juvonen E, Norio R (1997) Granulocytopenia in Cohen syndrome. Br J Haematol 98: 308-311.
- Kivitie-Kallio S, Norio R (2001) Cohen syndrome: essential features, natural history, and heterogeneity. Am J Med Genet 102: 125-135.
- Chandler KE, Kidd A, Al-Gazali L, Kolehmainen J, Lehesjoki AE, et al. (2003) Diagnostic criteria, clinical characteristics, and natural history of Cohen syndrome. J Med Genet 40: 233-241.
- 9. Cohen MM Jr, Hall BD, Smith DW, Graham CB, Lampert KJ (1973) A new syndrome with hypotonia, obesity, mental deficiency, and facial, oral, ocular, and limb anomalies. J Pediatr 83: 280-284.
- 10. Carey JC, Hall BD (1978) Confirmation of the Cohen syndrome. J Pediatr 93: 239-244.
- 11. Kolehmainen J, Black GC, Saarinen A, Chandler K, Clayton-Smith J, et al. (2003) Cohen syndrome is caused by mutations in a novel gene, COH, encoding a transmembrane protein with a presumed role in vesicle-mediated sorting and intracellular protein transport. Am J Hum Genet 72: 1359-1369.
- 12. Kolehmainen J, Wilkinson R, Lehesjoki AE, Chandler K, Kivitie-Kallio S, et al. (2004) Delineation of Cohen syndrome following a large-scale genotype-phenotype screen. Am J Hum Genet 75: 122-127.
- Berliner N, Horwitz M, Loughran TP Jr (2004) Congenital and acquired neutropenia. Hematology Am Soc Hematol Educ Program 2004: 63-79.
- Bellanné-Chantelot C, Clauin S, Leblanc T, Cassinat B, Rodrigues-Lima F, et al. (2004) Mutations in the ELA2 gene correlate with more severe expression of neutropenia: a study of 81 patients from the French Neutropenia Register. Blood 103: 4119-4125.
- Germeshausen M, Deerberg S, Peter Y, Reimer C, Kratz CP, et al. (2013) The spectrum of ELANE mutations and their implications in severe congenital and cyclic neutropenia. Hum Mutat 34: 905-914.
- 16. Ancliff PJ, Gale RE, Liesner R, Hann IM, Linch DC (2001) Mutations in the ELA2 gene encoding neutrophil elastase are present in most patients with sporadic severe congenital neutropenia but only in some patients with the familial form of the disease. Blood 98: 2645-2650.
- Gullberg U, Andersson E, Garwicz D, Lindmark A, Olsson I (1997) Biosynthesis, processing and sorting of neutrophil proteins: insight into neutrophil granule development. Eur J Haematol 58: 137-153.
- Seifert W, Kühnisch J, Maritzen T, Horn D, Haucke V, et al. (2011) Cohen syndrome-associated protein, COH, is a novel, giant Golgi matrix protein required for Golgi integrity. J Biol Chem 286: 37665-37675.
- Duplomb L, Duvet S, Picot D, Jego G, El Chehadeh-Djebbar S, et al. (2014) Cohen syndrome is associated with major glycosylation defects. Hum Mol Genet 23: 2391-2399.
- Horwitz M, Benson KF, Person RE, Aprikyan AG, Dale DC (1999) Mutations in ELA2, encoding neutrophil elastase, define a 21-day biological clock in cyclic haematopoiesis. Nat Genet 23: 433-436.

Page 4 of 4

- 21. Benson KF, Li FQ, Person RE, Albani D, Duan Z, et al. (2003) Mutations associated with neutropenia in dogs and humans disrupt intracellular transport of neutrophil elastase. Nat Genet 35: 90-96.
- 22. Klein C (2011) Genetic defects in severe congenital neutropenia: emerging insights into life and death of human neutrophil granulocytes. Annu Rev Immunol 29: 399-413.
- Simpson F, Peden AA, Christopoulou L, Robinson MS (1997) Characterization of the adaptor-related protein complex, AP-3. J Cell Biol 137: 835-845.
- Germeshausen M, Zeidler C, Stuhrmann M, Lanciotti M, Ballmaier M, et al. (2010) Digenic mutations in severe congenital neutropenia. Haematologica 95: 1207-1210.
- 25. Person RE, Li FQ, Duan Z, Benson KF, Wechsler J, et al. (2003) Mutations in proto-oncogene GFI1 cause human neutropenia and target ELA2. Nat Genet 34: 308-312.
- 26. Skokowa J, Fobiwe JP, Dan L, Thakur BK, Welte K (2009) Neutrophil elastase is severely down-regulated in severe congenital neutropenia independent of ELA2 or HAX1 mutations but dependent on LEF-1. Blood 114: 3044-3051.