Image Open Access

Microangiopathic Haemolytic Anemia Associated with Bone Marrow Metastasis in a 12 Year Old Child

Ruchi Gupta¹, Khaliqur Rahman¹, Surabhi¹, Manish K Singh¹ and Seema Sharma²

¹Department of Haematology, Sanjay Gandhi Post Graduate Institute of Medical Sciences, Lucknow, U.P. India

²Department of Pathology, Sanjay Gandhi Post Graduate Institute of Medical Sciences, Lucknow, U.P. India

*Corresponding author: Ruchi Gupta, Department of Haematology, Sanjay Gandhi Post Graduate Institute of Medical Sciences, Lucknow, U.P, India, Tel: 0522-2495181; E-mail: ruchipgi@yahoo.co.in

Received date: June 10, 2016, 2016; Accepted date: June 12, 2016, 2016; Published date: June 20, 2016

Copyright: © 2016 Gupta R, et al. This is an open-access article distributed under the terms of the Creative Commons Attribution License, which permits unrestricted use, distribution, and reproduction in any medium, provided the original author and source are credited

Keywords: Bone marrow metastasis; Haemolytic anaemia; Young child

Microangiopathic Haemolytic Anemia

A 12 year old female child presented to the emergency department of our institute with complaints of generalized weakness and lethargy for three months and rapidly progressive breathlessness of 15 days duration. There was history of episodes of hematemesis and melena. Examination was notable for presence of tachypnea, tachycardia, severe pallor, mild pedal edema, right sided pleural effusion, mild hepatomegaly and splenomegaly. Investigations revealed elevated serum lactate dehydrogenase levels, 2127 IU/L, unconjugated hyperbilirubinemia, 3.3 mg/dl, haemoglobin 8.3 g/dl, total leucocyte count, 18×10⁹/L, platelet count, 30×10⁹/L, and a reticulocyte count of

23.3%. Peripheral blood smear showed numerous schistocytes, polychromasia, circulating nucleated red blood cells (Figure 1A). Coagulogram was normal. Bone marrow aspiration with biopsy showed presence of clusters of non-hematopoietic cells, with signet ring morphology (Figures 1B and 1C) positive for periodic acid Schiffand pan-cytokeratin stains (Figure1C insets). Alfa-fetoprotein (AFP) and carcinoembryonic antigen (CEA) levels were normal. Abdominal ultrasound showed bilateral enlarged ovaries, with solid and cystic components and maintained shape indicative of Krukenberg's tumor. The patient died due to sudden cardiac arrhythmia and further investigations to ascertain the primary site could not be carried out. Autopsy was not performed. A plausible diagnosis of occult gastric primary with dissemination to the ovaries and bone marrow was considered, which is extremely rare at this age.

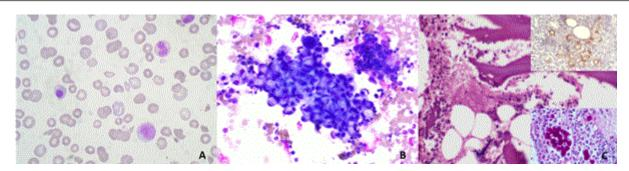

Figure 1: Peripheral blood smear showing numerous schistocytes, nucleated red blood cells, and polychromasia (GiemsaX 1000), (A) bone marrow aspiration and biopsy smears showing presence of clusters of oval shaped cells with eccentric nuclei, abundant vacuolated cytoplasm, consistent with signet ring cells (Giemsa 400X and H and E 1000X), (B and C), inset of C, highlighting positivity for Per-iodic acid Shiff (PAS) stain and pan cytokeratin in the malignant cells.

MAHA is an uncommon yet a fatal para-neoplastic symptom of disseminated malignancies originating from gastro-intestinal tract, breast and prostate [1-3]. In an unusual clinical scenario, presence of MAHA requires a detailed evaluation including a bone marrow examination to detect a malignancy.

References

 Lechner K, Obermeier HL (2012) Cancer-related microangiopathic haemolytic anemia: clinical and laboratory features in 168 reported cases. Medicine 91: 195-205.

- . Francis KK, Kalyanam N, Terrell DR, Vesely SK, George JN (2007)
 Disseminated malignancy misdiagnosed as thrombotic thrombocytopenic purpura: A report of 10 patients and a systematic review of published cases. Oncologist 12: 11-19.
- George JN (2011) Systemic malignancies as a cause of unexpected microangiopathic haemolytic anemia and thrombocytopenia. Oncology 25: 908-914.