

Macular Sequelae of Retinal Phototrauma

Zerrouk R*, Louaya S, Fiqh A, Reda K, Oubaaz A

Department of Ophthalmology, Bhaba Atomic Research Centre Hospital, Mumbai, India

CLINICAL IMAGE

We report a case of 42 year old patient, victim of an old solar retinal phototrauma (dating back 2 years) who consults for visual acuity decrease and central scotoma and in whom objective ophthalmological examination of the macular sequelae of phototrauma with foveolar and parafoveolar degeneration of the left eye [1-4] (Figure 1).

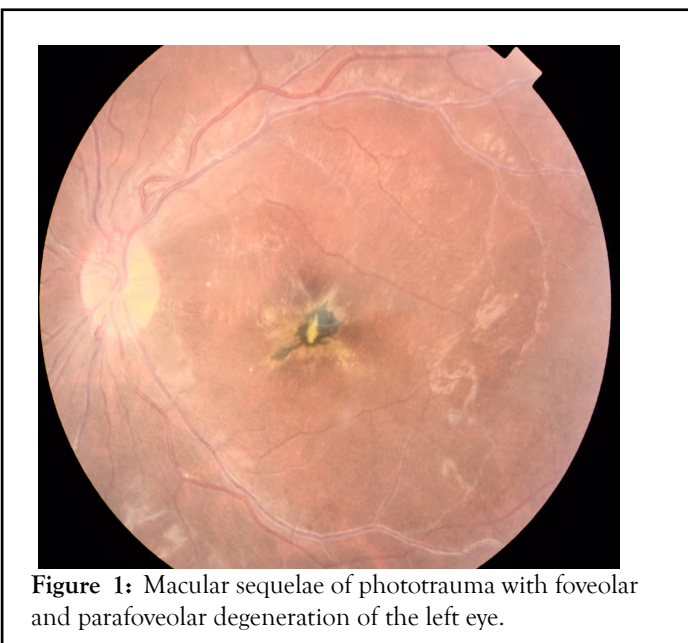

Figure 1: Macular sequelae of phototrauma with foveolar and parafoveolar degeneration of the left eye.

References

1. Hayreh SS, Zimmerman MB, Podhajsky P. Incidence of various types of retinal vein occlusion and their recurrence and demographic characteristics. *Am J Ophthalmol.* 1994;117(4):429-441.
2. Campochiaro PA, Hafiz G, Shah SM, Nguyen QD, Ying H, V DO D, et al. Ranibizumab for macular edema due to retinal vein occlusions: implication of VEGF as a critical stimulator. *Mol Ther.* 2008; 16(4): 791-799.
3. Glanville J, Patterson J, McCool R, Ferreira A, Gairy K, Pearce I. Efficacy and safety of widely used treatments for macular oedema secondary to retinal vein occlusion: a systematic review. *BMC Ophthalmol.* 2014;14:7.
4. Ozurdex (dexamethasone intravitreal implant). Prescribing information. 2014.

Correspondence to: Zerrouk R, Ophthalmology Department, Military Hospital Mohamed V Rabat, Medical and Pharmaceutical University Rabat, Morocco, Tel: +212 0663704868; E-mail: rachidzerrouk@outlook.com

Received date: March 22, 2021; **Accepted date:** April 5, 2021; **Published date:** April 12, 2021

Citation: Zerrouk R, Louaya S, Fiqh A, Reda K, Oubaaz A (2021) Macular Sequelae of Retina Phoyotrauma. *J Clin Exp Ophthalmol.* S13:004.

Copyright: © 2021 Zerrouk R, et al. This is an open-access article distributed under the terms of the Creative Commons Attribution License, which permits unrestricted use, distribution, and reproduction in any medium, provided the original author and source are credited.