

Lateral Geniculate Nucleus in Hypertensive and Normotensive Glaucoma

Jan Lešták^{1,2,3*}, Martin Kynčl¹, Zuzana Svatá¹ and Pavel Rozsival³

¹JL Clinic, V Hůrkách 1296/10, Prague, Czech Republic

²Czech Technical University in Prague (Faculty of Biomedical Engineering), Czech Republic

³Charles University (Faculty of Medicine in Hradec Králové), Czech Republic

Abstract

Objective: To find whether changes in lateral geniculate nucleus (LGN) can be determined *in vivo* in hypertensive and normotensive glaucoma, and whether these changes correlate with the advancement of glaucoma disease.

Methods and subjects: The authors examined two groups of patients, 9 patients with hypertensive glaucoma (HTG) and 9 patients with different stages of normotensive glaucoma (NTG). The diagnosis was based on a comprehensive ophthalmological examination. The results of both groups were compared with a group of 9 healthy subjects. A comprehensive ophthalmological examination was supplemented by examination of the visual field by means of a fast threshold program. The sum of sensitivity in the field of vision of homolateral halves (range 0 to 22 degrees) was compared with the size of contralateral corpus geniculatum laterale.

Data collected from patients were compared with a group of nine healthy controls.

We carried out MRI tests at 3-Tesla MRI scanner (Philips Achieva TX series release 3.2.1.1) using eight-channel sense head coil.

Results: The measured values were subjected to statistical analysis using the Wilcoxon test and Spearman's rank correlation coefficient.

The authors proved reduction of LGN in both HTG and NTG ($p=0.0000$). The LGN reduction dependence on the stage of changes in visual fields was not statistically significant, in HTG for the right half of visual fields (RH VF) and the left LGN $r=0.3255$, $p=0.3926$, and for the left half of visual fields (LHVF) and the right LGN $r=0.0033$, $p=0.9934$. Similarly, in NTG, statistically significant correlation between RH VF and L LGN ($r=0.0496$, $p=0.1745$) and between LHVF and R LGN ($r=0.5399$, $p=0.1335$) was not found either. The authors demonstrated median duration dependence in hypertensive glaucoma treatment to the reduction of the LGN. $R=-0.4908$, $p=0.179$ for the right LGN and $r=-0.7743$, $p=0.0143$ for the left LGN.

Conclusion: The reduction of LGN volume was proved both in patients with HTG and those with NTG.

Keywords: Hypertensive glaucoma; Normotensive glaucoma; Lateral geniculate nucleus; MRI; Changes in the visual field

Abbreviations: GDx: Scanning Laser Polarimetry; HTG: Hypertension Glaucoma; NFI: Nerve Fiber Indicator; NTG: Normal-Tension Glaucoma; PERG: Pattern Electro Retinography; PVEP: Pattern Visual Evoked Potentials

Introduction

In previous studies we demonstrated by means of fMRI and other functional vision examinations the difference between hypertensive and normotensive glaucoma [1-5]. This time we have focused on the possible evidence of differences at the LGN level. The fMRI examinations were carried out on the same individuals of all the three groups [1,3-5].

Glaucoma is still being defined as a chronic progressive neuropathy with excavation and atrophy of the optic nerve and consequent changes in the visual field. This formulation is used for both hypertensive and normotensive glaucoma. Even though we know that the pathogenesis of both diagnoses is different, the therapeutic approaches are very similar.

Since 1993, when Chatuverdi et al. [6] examined glaucomatous damage of LGN in both magnocellular and parvocellular layers in patients with or without glaucoma, there are plenty of studies about LGN damage to be found in literature. Counting ganglion cells of LGN postmortem, greater loss was found in magnocellular cells. No difference showed in parvocellular layers. Weber et al. [7] arrived

at similar conclusions in an experimental model as well. Increased intraocular pressure in monkeys disrupted the size, density and number of neurons in the LGN, as well as the LGN volume itself. The high intraocular pressure had a greater influence on the magnocellular cells than on the parvocellular ones (59% vs. 31%). The degree of shrinking of the LGN itself (after volume correction) indicated that the loss of magnocellular ganglion cells is 4 times higher than that of parvocellular ones (38% vs. 10%). Yücel et al. [8,9] proved that in experimental glaucoma, damages occur not only to magnocellular but to parvo- and koniocellular LGN cells as well. Gupta et al. [10] demonstrated clinical-pathological changes in intracranial parts of the optic nerve, LGN and visual cortical areas in the human glaucoma.

Group of Patients and Methods

Our set of patients included 18 patients, 9 with HTG (3 women and

***Corresponding author:** Jan Lestak, JL Clinic, V Hůrkách 1296/10, Prague, Czech Republic, E-mail: lestak@seznam.cz

Received January 04, 2013; **Accepted** February 16, 2013; **Published** February 23, 2013

Citation: Lešták J, Kynčl M, Svatá Z, Rozsival P (2013) Lateral Geniculate Nucleus in Hypertensive and Normotensive Glaucoma. J Clin Exp Ophthalmol 4: 269. doi:10.4172/2155-9570.1000269

Copyright: © 2013 Lešták J, et al. This is an open-access article distributed under the terms of the Creative Commons Attribution License, which permits unrestricted use, distribution, and reproduction in any medium, provided the original author and source are credited.

6 men aged 41-71 years, mean 49.3) and 9 with NTG (6 women and 3 men aged 28-74 years, mean 60.1). The control group consisted of 9 healthy subjects (4 women and 5 men, aged 24-66 years, mean 43.7) (Table 1). All of them underwent comprehensive eye examinations, including biomicroscopy, gonioscopy, daytime IOP curve, perimetry, GDx NFI, PERG and PVEP. Visual acuity after eventual correction was in all of them 1.0. IOP after CCT correction was lower than 18 mmHg. In the HTG cases after a glaucomatous treatment. None of them had any neurological disease, and structural brain imaging using MRI was normal in all the persons. Perimetric examination was performed by the Medmont device M700 (Medmont Pty Ltd, Victoria 3124, Australia) using glaucoma program and fast threshold strategy. The sum of sensitivity in the right halves of the visual fields (RH VF) of each individual was compared with the left LGN, and vice versa (LHVF vs. R LGN). The LGN size achieved by MRI studies was performed on a 3-Tesla MRI scanner (Philips Achieva TX series release 3.2.1.1) using eight-channel sense head coil. Multiple sequences were applied: sagittal 3D T1 TFE (TR/TE 8/3, 8, 160-170 slices, acquisition voxel 1×1×1, FOV 240×240, Sense 1.7, NSA 1), axial T2 TSE (TR/TE 3000/80, 28 to 30 slices, 4 mm gap slice thickness 1 mm, FOV 240×240, TSE factor 15, ACQ voxel 0.57×0.74×4, NSA 1), coronal and axial PDW TSE (TR/TE 3000/12, 50 slices, 2 mm slice thickness gap 0, FOV 120×20, TSE factor 7, ACQ voxel 0.7×0.89×2, NSA 3). Axial T2 and sagittal T1W 3D TFE images of the brain were obtained for optimal spatial orientation and to rule out any incidental abnormalities along the visual pathways. LGN images were acquired in the coronal and transversal plane, 2 mm proton density weighted, giving a bright signal intensity by low signal intensity of white matter tracts. In all subjects each LGN was visible. Image analysis was performed by one neuroradiologist, who was able to access coronal and axial PDW images of the LGN only. MR image data were analyzed using Extended MR Workspace (Philips, version R2.6.3.1). LGN height was obtained by drawing a perpendicular line from the apex of the convexity to the base of the nucleus. Other diameters of the LGN were obtained in the axial PDW plane in two perpendicular drawings.

Results

The measured values of total sum of sensitivity in homolateral halves of the visual fields (RH VF and LHVF), the sizes of the right (R) and left (L) LGN are shown in tables 1-3. Table 2 gives also the time of treatment of hypertensive glaucoma.

The results were subjected to statistical analysis. Sets were compared using the Wilcoxon paired test, and their mutual correlation using the Spearman correlation coefficient. First, we compared the size of LGN in the control group. The results are shown in figure 2. Then we compared all three sets with one another (Figures 3 and 4).

Gender-Year of birth	LH VF	R LGN	RH VF	L LGN
M-1988	2 295	4.5	2 271	4.7
F-1988	2 051	4.9	2 088	4.3
M-1982	2 210	5.6	2 268	5.3
F-1967	2 219	5.1	2 196	5.1
F-1967	2 176	4.8	2 176	5
F-1965	2 184	4.8	2 177	5
M-1956	2 087	4.6	2 178	4.6
M-1955	2 176	4.9	2 229	4.9
M-1946	2 167	4.3	2 215	4.2

Table 1: Control group.

The sum of sensitivity in the left halves of visual fields LHVF, the sum of sensitivity in the right halves of visual fields RHVF (dB), size of the right (R) LGN, left (L) LGN (mm).

Gender-Year of birth	LH VF	R LGN	RH VF	L LGN	Length of therapy
M-1971	1 483	3.2	1 526	3.6	8
F-1970	1 876	3.6	1 868	3.1	6
M-1962	1 615	3.1	1 493	3.5	7
M-1956	777	3.3	961	3.5	13
M-1953	183	3.3	355	3.5	13
M-1948	1 711	4.1	1 319	4.2	7
F-1950	1 838	3.3	1 890	3.6	9
F-1946	2 048	3.4	1 946	3	15
M-1942	1 038	3	947	2.4	30

Table 2: Group of HTG.

The sum of sensitivity in the left halves of visual fields LHVF, the sum of sensitivity in the right halves of visual fields RHVF (dB), the size of the right (R) LGN, left (L) LGN (mm). Length of glaucoma therapy (in years).

Gender-Year of birth	LHVF	RLGN	RHVF	L LGN
M-1984	2 076	3.6	2 140	3.5
M-1960	2 219	4.1	2 200	4.3
F-1959	2 102	3.6	2 140	3.5
F-1952	1 318	3.4	1 324	3.4
F-1949	2 026	3.6	1 875	3.1
F-1948	1 761	3.9	1 830	3.7
F-1939	1 758	3	1 833	2.9
M-1938	1 017	3.1	991	2.8
F-1938	2 146	3.2	2 149	3.2

Table 3: Group of NTG.

The sum of sensitivity in the left halves of visual fields LHVF, the sum of sensitivity in the right halves of visual fields RHVF (dB), the size of the right (R) LGN, and the left (L) LGN (mm).

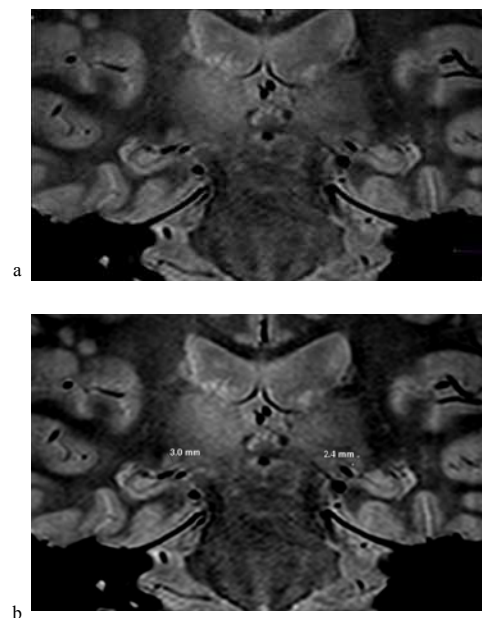

Figure 1: LGN coronal slices in a patient with hypertensive glaucoma (M-1942).

a) Coronal 2 mm proton density weighted lateral geniculate nucleus image.
b) Coronal proton density weighted LGN with oblique lines showing orientation used for height measurement.

Neuroimaging studies of the LGN with coronal proton density images with 2 mm slice thickness is a technical challenge for MR imaging optimization protocol to consistently identify the LGN

from surrounding white and gray matter structures and for its measurement (Figures 1a and 1b).

Similarly, we sought to determine whether there is a dependency in the size of the LGN on the age of persons. We did not find a statistically significant relationship between the size of the right LGN and age ($r=-0.3377$, $p=0.3741$), and similarly neither between the left LGN and the age ($r=-0.0588$, $p=0.8806$). Another objective was to find in hypertensive glaucoma, whether there is a relationship between the size of LGN and the duration of glaucoma disease. At the right LGN, we found a mean dependence, which was, however, not statistically significant ($r=-0.4908$, $p=0.1797$). At the left LGN we also found a mean dependence but this time a statistically significant one ($r=-0.7743$, $P=0.0143$) (Figures 5 and 6). Similar research was not carried out in normotensive glaucoma due to their different pathogenesis.

Relationship between the changes in visual fields (sum of sensitivities in homolateral halves) to the LGN size in hypertensive



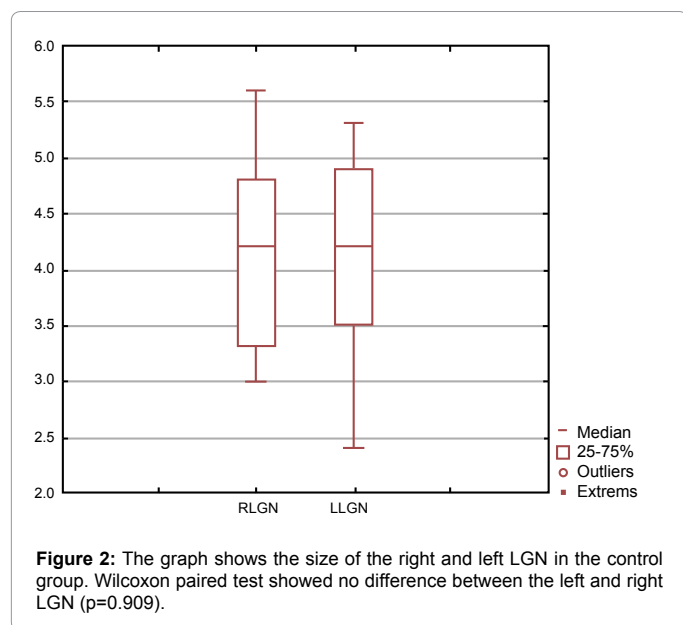

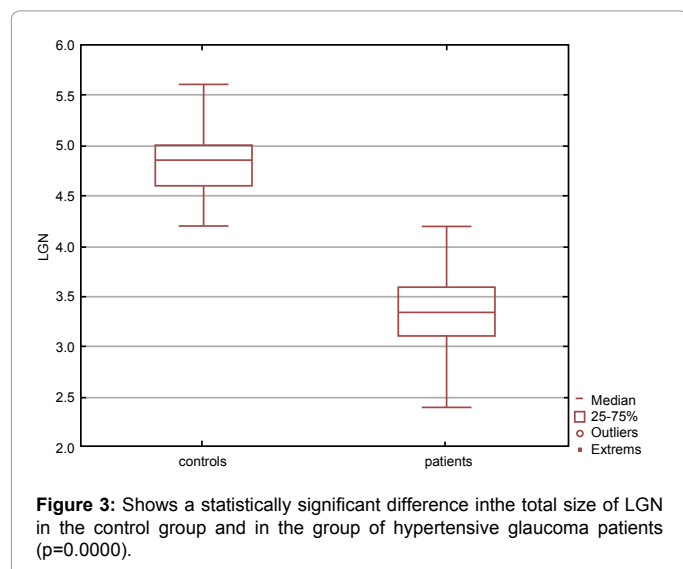

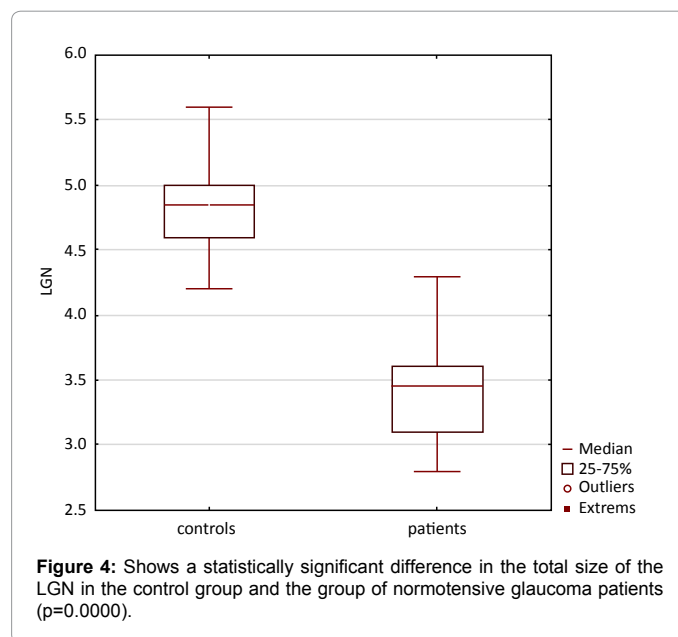

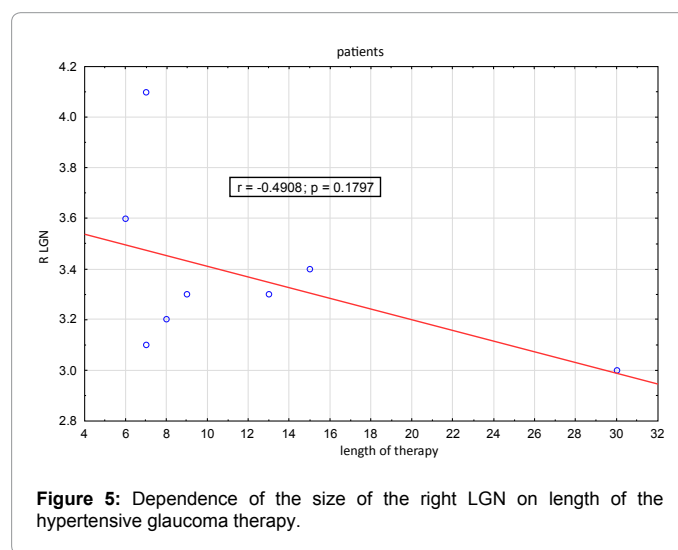

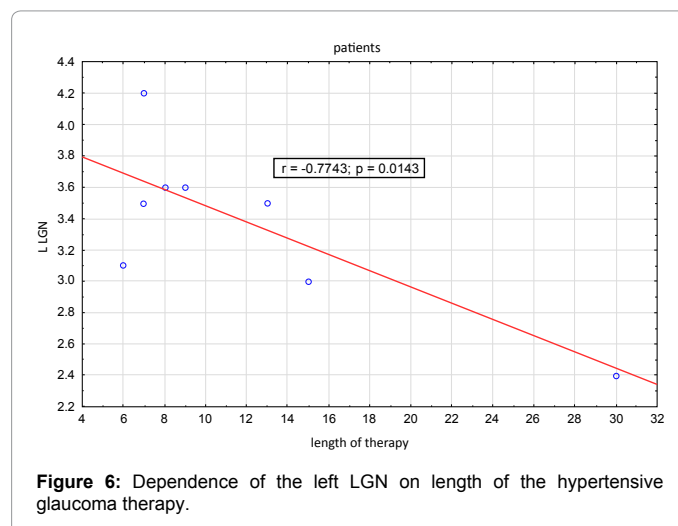

glaucoma was not statistically significant. The correlation coefficient between RHVF and L LGN was ($r=0.3255$, $p=0.3926$) and between LHVF and R LGN ($r=0.0033$, $p=0.9934$).

Similarly in normotensive glaucoma, no statistically significant correlation between RHVF and L LGN ($r=0.0496$, $p=0.1745$) and between LHVF and R LGN ($r=0.5399$, $p=0.1335$) was found.

Discussion

Recent studies from the last three years demonstrate a LGN reduction not only in experimental animals but in glaucoma patients as well [11-13]. Using positron emission tomography, Shimazawa et al. [14] demonstrated changes of glial activity in LGN in monkeys with experimentally induced hypertensive glaucoma. Doganay et al. [15], using magnetic resonance spectroscopy, found increased ratio of glutamate/creatinine both in the vitreous and in the LGN in glaucoma patients. All these works allege involvement of LGN in the pathogenesis of glaucoma disease. We were interested in the work by Zhang et al. [16] that demonstrated the LGN reduction in patients with normotensive glaucoma. In our previous presentations we demonstrated the difference in the activity of visual cortex in hypertensive vs. normotensive glaucoma. In hypertensive glaucoma, in dependence on the progression of glaucoma disease, fMRI activity also decreased. We did not find this effect in normotensive glaucoma [1-4]. Therefore, we were interested in finding the LGN sizes in these glaucoma groups. In hypertensive glaucoma, degeneration of both the LGN and visual cortex due to transneuronal processes is experimentally proven. On the basis of pathogenesis of normotensive glaucoma, changes in front of the visual pathway as well as in the LGN can be expected. This assumption was confirmed by Zhang et al. [16]. Our work also proves the LGN reduction in normotensive glaucoma. Furthermore, we sought to find whether there is a correlation between the changes in the visual fields and LGN sizes. It is possible that we did not achieve the results of Dai et al., who compared the findings in the visual field of one eye always against both LGN [13], because our set of patients was too small (9 persons). We took the sum of sensitivity of homolateral visual fields as credible for afferentation exactly to the contralateral LGN. We have not proven any statistically significant relationship. But our patients did not have the changes of the 5th stage by glaucoma staging system [17] as they had in the work by Dai et al. [13]. We are aware of the age differences in individual groups: HTG–49.3 years, NTG–60.1 years, and the control group 43.7 years. And it is also known that the NTG disease is more common in women and at higher age than HTG. These data influencing the differences are also reflected in our file. The examination was performed in 2010 on the device 3-Tesla MRI scanner (Philips Achieva TX series release 3.2.1.1) using an eight-channel sense head coil. Even if we would like to correct the data subsequently, it was not possible because we upgraded the device to a 32-channel sense head coil in 2011. We managed however to demonstrate the relationship between the duration of hypertensive glaucoma and LGN size.

As for measuring the size of the LGN, Dai et al. [13] used both height and overall volume of the morphological body. The LGN size, the so called height is generally recognized as the most consistent dimension of the MR and histological sections. The MR image and histological section have a similar shape. From our experience, the coronal plane is well viewable, and the height corresponds best to changes of sizes which are the earliest and most extensive at possible LG Natrophy process. Therefore we have used this dimension to determine the size of the LGN.

Conclusions

We can conclude that by means of MRI, changes in the LGN can be demonstrated *in vivo* in both hypertensive and normotensive glaucoma.

References

1. Lešták J, Tintěra J, Kynčl M, Svatá Z, Obenberger J, et al. (2011) Changes in the Visual Cortex in Patients with High-Tension Glaucoma. J Clin Experiment Ophthalmol S4: 002.
2. Lestak J, Nutterova E, Pitrova S, Krejcova H, Bartosova L, et al. (2012) High Tension Versus Normal Tension Glaucoma. A Comparison of Structural and Functional Examinations. J Clin Experiment Ophthalmol S5: 006.
3. Lešták J, Tintěra J, Ettler L, Nutterova E, Rozsival P (2011) Changes in the Visual Cortex in Patients with Normotensive Glaucoma. J Clin Experiment Ophthalmol S4: 008.
4. Lešták J, Tintěra J, Ettler L, Svatá Z, Rozsival P (2012) Brain Activations in fMRI induced by Color Stimulation in Patients with Normotensive Glaucoma. J Clin Experiment Ophthalmol 3: 250.
5. Saifrtova A, Lešták J, Tintěra J, Svatá Z, Ettler L, et al. (2012) Colour Vision Defect in Patients with High-Tension Glaucoma. J Clin Experiment Ophthalmol 3: 252.
6. Chaturvedi N, Hedley-Whyte ET, Dreyer EB (1993) Lateral geniculate nucleus in Glaucoma. Am J Ophthalmol 116: 182-188.
7. Weber AJ, Chen H, Hubbard WC, Kaufman PL (2000) Experimental Glaucoma and Cell Size, Density, and Number in the Primate Lateral Geniculate Nucleus. Invest Ophthalmol Vis Sci 41: 1370-1379.
8. Yücel YH, Zhang Q, Weinreb RN, Kaufman PL, Gupta N (2001) Atrophy of Relay Neurons in Magno- and Parvocellular Layers in the Lateral Geniculate Nucleus in Experimental Glaucoma. Invest Ophthalmol Vis Sci 42: 3216-3222.
9. Yücel YH, Zhang Q, Weinreb RN, Kaufman PL, Gupta N (2003) Effects of retinal ganglion cell loss on magno-, parvo-, koniocellular pathways in the lateral geniculate nucleus and visual cortex in glaucoma. Prog Retin Eye Res 22: 465-481.
10. Gupta N, Ang LC, Noël de Tilly L, Bidaisee L, Yücel YH (2006) Human Glaucoma and Neural Degeneration in Intracranial Optic Nerve, Lateral Geniculate Nucleus, and Visual Cortex. Br J Ophthalmol 90: 674-678.
11. Gupta N, Greenberg G, de Tilly LN, Gray B, Polemidiotis M, et al. (2009) Atrophy of the Lateral Geniculate Nucleus in Human Glaucoma Detected by Magnetic Resonance Imaging. Br J Ophthalmol 93: 56-60.
12. Ly T, Gupta N, Weinreb RN, Kaufman PL, Yücel YH (2011) Dendrite Plasticity in the Lateral Geniculate Nucleus in Primate Glaucoma. Vision Res 51: 243-250.
13. Dai H, Mu KT, Qi JP, Wang CY, Zhu WZ, et al. (2011) Assessment of Lateral Geniculate Nucleus Atrophy with 3T MR Imaging and Correlation with Clinical Stage of Glaucoma. AJNR Am J Neuroradiol 32: 1347-1353.
14. Shimazawa M, Ito Y, Inokuchi Y, Yamanaka H, Nakanishi T, et al. (2012) An alteration in the lateral geniculate nucleus of experimental glaucoma monkeys: in vivo positron emission tomography imaging of glial activation. PLoS One 7: e30526.
15. Doganay S, Cankaya C, Alkan A (2012) Evaluation of corpus geniculatum laterale and vitreous fluid by magnetic resonance spectroscopy in patients with glaucoma; a preliminary study. Eye 26: 1044-1051.
16. Zhang YQ, Li J, Xu L, Zhang L, Wang ZC, et al. (2012) Anterior Visual Pathway Assessment by Magnetic Resonance Imaging in Normal-Pressure Glaucoma. Acta Ophthalmol 90: 295-302.
17. Mills RP, Budenz DL, Lee PP, Noecker RJ, Walt JG, et al. (2006) Categorizing the Stage of Glaucoma from Pre-diagnosis to End-stage Disease. Am J Ophthalmol 141: 24-30.