

Interaction of Influenza A/H1N1pdm Virus with Human Neuronal and Ocular Cells

Gregorius J Sips¹, Andrew Pekosz², Anke Huckriede¹, Diane E Griffin², and Jan C Wilschut^{1*}

¹Department of Medical Microbiology, Molecular Virology Section, University Medical Center Groningen, University of Groningen, The Netherlands

²W. Harry Feinstone Department of Molecular Microbiology and Immunology, Johns Hopkins Bloomberg School of Public Health, Baltimore, Maryland, USA

Abstract

Background: Influenza virus is a highly prevalent respiratory virus responsible for annual epidemics as well as occasional pandemics. Extrarespiratory complications have been described, including neurological as well as ocular complications. This study examines the permissiveness of a panel of human neuronal and ocular cells to infection with the recent influenza A/H1N1pdm virus and cellular expression of α 2,3- and α 2,6-linked sialic acids.

Methods: Studied cells included the human neuroblastoma cell lines SH-SY5YpkOB1 and SK-N-SH, a glioblastoma patient isolate GBM847a, the human uveal melanoma cell lines OCM3, OMM1.5 and 92-1, and, as controls, Madin-Darby canine kidney (MDCK) and 16HBE human bronchial epithelial cells. Cells were infected with influenza A/H1N1pdm virus and their permissiveness was assessed via nucleoprotein (NP) staining analyzed by fluorescence microscopy. Additionally, cells were stained for the presence of α 2,3- and α 2,6-linked sialic acids and examined by fluorescence microscopy as well.

Results: All tested human cell types were permissive for influenza A/H1N1pdm infection. Furthermore, selected neuronal and ocular cells expressed α 2,3- and/or α 2,6-linked sialic acids.

Discussion: This study demonstrates the permissiveness of a panel of human neuronal and ocular cells for the recent influenza A/H1N1pdm virus and expression of α 2,3- and α 2,6-linked sialic acids. These data contribute to clinical as well as experimental evidence indicating that, apart from respiratory cells, influenza virus can infect other cells and, thus, may give rise to extrarespiratory complications.

Keywords: Influenza virus; Extrarespiratory; Neurological; Ocular; Neuroblastoma; Glioblastoma; Uveal melanoma; Neuroinvasion; CNS; Olfactory receptor neuron

Abbreviations: CNS: Central Nervous System, DAPI: 4',6-diamidino-2-phenylindole, DMEM: Dulbecco's Modified Eagle Medium; FBS: Fetal Bovine Serum; FCS: Fetal Calf Serum; IF: Immunofluorescence; IMDM: Iscove's Modified Dulbecco's Medium; LAS: Leica Application Suite; LM: Light Microscopy; MAL-I: Maackia Amurensis Lectin I; MAL-II: Maackia Amurensis Lectin II; MDCK: Madin-Darby Canine Kidney; MEM: Minimum Essential Medium; MOI: Multiplicity of Infection; NP: Nucleoprotein; ORN: Olfactory Receptor Neuron; PML: Progressive Multifocal Leukoencephalopathy; PVOD: Post-viral Olfactory Dysfunction; SNA: Sambucus Nigra Lectin; TCID50: 50% Tissue-culture Infectious Dose

Introduction

Influenza virus is one of the most prevalent respiratory viruses and responsible for annual epidemics as well as occasional pandemics with sometimes devastating outcomes. The virus is classically considered to mainly infect the upper, and occasionally lower, respiratory tract, clinically giving rise to upper respiratory symptoms and pneumonias. In addition to respiratory disease, extrarespiratory complications have been described, including neurological as well as ocular complications. Furthermore, associations between respiratory viral infections and the development of neuroinflammatory and neurodegenerative diseases have been postulated [1-6].

Whether or not extrarespiratory complications arise likely depends upon a delicate virus-host interplay involving distinct receptor interactions. In this respect, several viruses associated with central nervous system (CNS) and/or ocular complications, including adenoviruses, JC virus and influenza virus, interact with distinct sialic acids on host cell membranes [2,7-9]. Influenza viruses have, in terms of virus-host interactions, been classified into viruses that circulate in avian hosts and viruses circulating in other hosts including humans.

In addition, viruses with low or high pathogenicity are distinguished [8]. Host cell binding and subsequent infection of cells by human influenza viruses are predominantly mediated by α 2,6-linked sialic acids, whereas avian influenza viruses mostly interact with α 2,3-linked sialic acids [8,9]. In this regard, the ability of avian H5N1 viruses to be transferred to -and among- human hosts, as well as issues involving receptor specificity and viral pathogenicity, have been the subject of recent investigation [10,11].

Neurological as well as ocular, often conjunctival, extrarespiratory complications have been described for both human and avian influenza viruses, although reported incidence rates for virus subtypes might vary [1,2,12-25]. The pathogenesis of these complications can, at least partly, be explained by receptor interactions. Upper respiratory tract epithelial cells mostly express α 2,6-linked sialic acids, whereas cells lining the surfaces of the lower respiratory tract and eyes predominantly express α 2,3-linked sialic acids, which might correlate with the observed clinical symptoms upon influenza virus infection *in vivo* [2,8,9]. The CNS potentially expresses both sialic acid subtypes as neurotropic viruses including JC virus, which can cause the demyelinating disorder progressive multifocal leukoencephalopathy (PML), have been shown to interact with α 2,6- and α 2,3-linked sialic acids [7]. Methods aimed

***Corresponding author:** Jan C Wilschut, Department of Medical Microbiology, HPC EB88, University Medical Center Groningen, PO Box 30.001, 9700 RB Groningen, The Netherlands, Tel: +31 (0)50 3632733; Fax: +31 (0)50 3638171; E-mail: j.c.wilschut@umcg.nl

Received November 07, 2013; **Accepted** November 19, 2013; **Published** November 22, 2013

Citation: Sips GJ, Pekosz A, Huckriede A, Griffin DE, Wilschut JC (2013) Interaction of Influenza A/H1N1pdm Virus with Human Neuronal and Ocular Cells. Virology & Mycology S2: 001. doi:10.4172/2161-0517.S2-001

Copyright: © 2013 Sips GJ, et al. This is an open-access article distributed under the terms of the Creative Commons Attribution License, which permits unrestricted use, distribution, and reproduction in any medium, provided the original author and source are credited.

at the mapping of sialic acids in several brain regions *in vivo* are being developed [7].

With respect to CNS entry routes, animal models have demonstrated that influenza viruses can infect the CNS via the olfactory system, likely following infection of olfactory receptor neurons (ORNs) within the olfactory neuroepithelium [6,26-33]. In humans, the syndrome of post-viral olfactory dysfunction (PVOD), consisting of olfactory loss and/or histological alterations in the olfactory epithelium, has been described following infections with respiratory viruses [34-36]. With respect to sialic-acid receptor expression patterns on ORNs, it has been shown that mouse ORNs can be stained with a pattern of lectins which recognize galactose, *N*-acetylgalactosamine and sialic acids, although subtypes and expression on human ORNs have not been determined [37].

This study examines the permissiveness of a panel of human neuronal and ocular cells for the recent influenza A/H1N1pdm virus, which has been associated with neurological as well as ocular complications [2,12,15-18], and analyzes sialic-acid expression patterns on these cells. Examined neuronal cells include the human neuroblastoma cell line SH-SY5YplkOB1, containing an empty plasmid, which was previously shown to be permissive for influenza A/H5N1 and seasonal H1N1 viruses and to express both α 2,3- and α 2,6-linked sialic acids [38]. The same study analyzed the permissiveness and sialic-acid expression of the human glioblastoma cell lines T98G and U87MG, whereas another study examined the permissiveness of the glioblastoma cell line GBM8401 to influenza B virus and, in the current study, we used the human glioblastoma patient isolate GBM847a [38,39]. The human neuroblastoma cell line, SK-N-SH, has been used to study the neuronal tropism of herpes viruses [40].

Examined ocular cells include the human uveal melanoma cell lines OCM3, OMM1.5 and 92-1. OCM3 and 92-1 cells were derived from primary tumors, and OMM1.5 cells from a metastasis [41]. Located within the eye, the uvea consists of the choroid, a cell layer neighboring the retina, capillary bodies and iris. The choroid provides nutrients and oxygen to the retina and uveal cells arise from the neuroepithelium or neural crest. In addition, these "non-neuronal" cells have been shown to have the capacity to differentiate to cells with a neuronal phenotype under appropriate culture conditions [42]. For these reasons, and particularly because of their close proximity to a cranial sensory nerve, i.e. the optic nerve, uveal cells may resemble ORNs.

With respect to the direct involvement of uveal melanoma cells in ocular complications, uveitis or uveal disorders have been associated with several viruses, including influenza virus [24]. Although a recent study showed H5N1 virus infection of ciliary process epithelial cells in ferrets, the permissiveness of human uveal cells to influenza virus infection and sialic-acid receptor expression patterns remain in question [2,43]. By analyzing the permissiveness to influenza A/H1N1pdm virus and sialic-acid receptor expression patterns of this panel of human neuronal and ocular cells *in vitro*, this study contributes to knowledge concerning neurological and ocular complications of influenza and possibly other viruses.

Materials and Methods

Cells and viruses

Human influenza A/CA/7/2009 (A/H1N1pdm) virus was propagated, and the TCID50 determined, in Madin-Darby canine kidney cells, as previously described [44,45].

The human neuroblastoma cell line SH-SY5YplkOB1, containing

an empty plasmid, was a kind gift from Dr. J. Marie Hardwick (Department of Molecular Microbiology and Immunology, Johns Hopkins Bloomberg School of Public Health, Baltimore, Maryland, USA). The human neuroblastoma cell line SK-N-SH was a kind gift from Dr. Jelena Levitskaya (Department of Molecular Microbiology and Immunology, Johns Hopkins Bloomberg School of Public Health, Baltimore, Maryland, USA). The human glioblastoma patient isolate GBM847a was a kind gift from Dr. Alfredo Quinones-Hinojosa (Department of Neurosurgery, Johns Hopkins University, Baltimore, Maryland, USA). These cells were cultured using a mixture of Dulbecco's Modified Eagle Medium or Minimum Essential Medium (DMEM/MEM) (Life Technologies, Grand Island, New York, USA) and Ham's F12 medium (Life Technologies) supplemented with 10% fetal calf serum or fetal bovine serum (FCS/FBS), 100 U/mL penicillin and 0.1 mg/mL streptomycin (Life Technologies or PAA Labs, Pasching, Austria). Human uveal melanoma cell lines OCM3, OMM1.5 and 92-1 were a kind gift from Dr. Jelena Levitskaya and cultured using Iscove's Modified Dulbecco's Medium (IMDM, Life Technologies) supplemented with 10% FCS/FBS and 100 U/mL penicillin and 0.1 mg/mL streptomycin.

Madin-Darby canine kidney (MDCK) cells were cultured as described previously [44,45] or using Epserf medium (Life Technologies) supplemented with 25 mM Hepes (Life Technologies), 750 mg/L sodium bicarbonate (Life Technologies), 100 U/mL penicillin and 0.1 mg/mL streptomycin.

16HBE human bronchial epithelial cells were a kind gift from Dr. Herman Meurs (Department of Molecular Pharmacology, University of Groningen, The Netherlands). The cells were cultured using MEM, supplemented with 10% FBS, 2 mM L-glutamine, 1000 U/mL penicillin, 1 mg/mL streptomycin, 56 μ g/mL gentamicin (Life Technologies) and 1.5 mg/mL fungizone (Life Technologies).

Cellular permissiveness

Cells were cultured on acid-washed cover slips and infected with influenza A/H1N1pdm virus at a multiplicity of infection (MOI) of 5 TCID50/cell for 1.5 hr at 37°C. Infection medium consisted of DMEM supplemented with 2 mM L-glutamine, 100 U/mL penicillin, 0.1 mg/mL streptomycin and 4 μ g/mL N-acetyl-trypsin. Following incubation at 37°C for 24 hr cells were fixed with 4% paraformaldehyde and stained for influenza nucleoprotein (NP), using mouse anti-NP [44,45] as a primary antibody and AlexaFluor 488 donkey anti-mouse (Life Technologies) as a secondary antibody, and embedded in mounting medium containing 4,6-diamidino-2-phenylindole (DAPI, Life Technologies or Vector Laboratories, Burlingame, California, USA). Controls consisted of similarly stained uninfected cells. Staining was analyzed by fluorescence microscopy using a Nikon Upright E800 microscope (Nikon, Chiyoda, Tokyo, Japan) and Image-Pro Plus software (Media Cybernetics, Rockville, Maryland, USA).

Sialic-acid expression patterns

Cells cultured on acid-washed coverslips for 2 days at 37°C were fixed with 4% paraformaldehyde and stained with biotinylated Sambucus Nigra Lectin (SNA), recognizing α 2,6-linked sialic acids or biotinylated Maackia Amurensis Lectin I or II (MAL-I or -II), recognizing α 2,3-linked sialic acids [46] followed by AlexaFluor 488 or 647 conjugated to streptavidin (Vector Laboratories) and embedded in mounting medium containing DAPI. Controls consisted of cells stained with AlexaFluor-conjugated streptavidin alone. In addition, control human respiratory cells were incubated in 50 mU/mL neuraminidase from *C. perfringens* cleaving sialic acids on the cell surface in the order α 2,3> α 2,6> α 2,8 (Sigma, St. Louis, Missouri, USA) for 1 hr at 37°C prior

to fixation and stained as above. Staining was analyzed by fluorescence microscopy, using a Nikon Upright E800 (see above) or Leica DM4000 B (Leica Microsystems GmbH, Wetzlar, Germany) and Image-Pro Plus or Leica Application Suite (LAS) software.

Results

Cellular permissiveness

To assess the permissiveness of human neuronal and ocular cells to influenza A/H1N1pdm virus infection, cells were cultured on acid-washed coverslips, infected at MOI 5 TCID₅₀/mL, and incubated for 24 hr at 37°C. Cells were then stained for expression of influenza virus NP using a mouse anti-NP primary antibody and a donkey anti-mouse AlexaFluor 488 secondary antibody. To control for nonspecific staining, uninfected cells were stained according to a similar protocol. MDCK cells served as a positive control. Results were analyzed by fluorescence microscopy.

All tested human neuronal and ocular cells were permissive for influenza A/H1N1pdm infection (Figure 1). Positive cells included the SH-SY5Y and SK-N-SH human neuroblastoma, GBM847 glioblastoma patient isolate, and OCM3, OMM1.5 and 92-1 human uveal melanoma cells. MDCK cells stained positive as well (data not shown).

Sialic-acid expression patterns

To assess sialic-acid expression patterns on human neuronal and ocular cells, cells were cultured on acid-washed coverslips and stained for the presence of specific sialic-acid linkage subtypes. To assess the expression of α 2,6-linked sialic acids, cells were stained with biotinylated SNA and to examine the presence of α 2,3-linked sialic acids, cells were stained with MAL-I or MAL-II. Of the latter two lectins, MAL-I can be used to detect N-linked or core 2 O-linked glycans containing the trisaccharide Sia α 2,3Gal β 1,4GlcNAc and MAL-II to detect O-linked glycans containing the trisaccharide Sia α 2,3Gal β 1,3GalNAc [47]. To visualize biotinylated lectin binding, cells were stained with AlexaFluor 488 or 647 conjugated to streptavidin. Internal controls consisted of cells stained with AlexaFluor-conjugated streptavidin alone. As an additional control, human bronchial epithelial cells were treated with

neuraminidase prior to staining. Staining results were analyzed by fluorescence microscopy.

Neuronal and ocular cells expressed distinct sialic-acid subtypes as indicated by positive lectin-staining results. Positive signals for α 2,3-linked sialic-acid staining were observed for SH-SY5Y human neuroblastoma and OCM3 cells (Figure 2). Likewise, OMM1.5 and 92-1 human uveal melanoma cells stained positive for α 2,3-linked sialic-acid (data not shown). The SK-N-SH human neuroblastoma cells and GBM847 patient isolate were not tested for α 2,3-linked sialic-acid expression. In a similar fashion, positivity for α 2,6-linked sialic-acid staining was demonstrated for SH-SY5Y and OCM3 cells (Figure 2). SK-N-SH human neuroblastoma, the GBM847 glioblastoma patient isolate, OMM1.5 and 92-1 human uveal melanoma cells also stained positive for α 2,6-linked sialic-acid (data not shown). Human bronchial epithelial cells stained positive for α 2,3-linked and, to a lesser extent, for α 2,6-linked sialic acids. This staining was sensitive to treatment with neuraminidase from *C. perfringens*, underlining its specificity for sialic acid (Figure 3).

Discussion

Using a panel of different human neuronal, ocular and control cells, it was shown that these cells were permissive to influenza A/H1N1pdm virus infection and expressed α 2,3- and/or α 2,6-linked sialic acids. Although studied cell types are cell lines, they are of human origin and it will be interesting to see to which extent the current *in vitro* findings correspond to the human *in vivo* situation.

The observed overall permissiveness as well as sialic-acid receptor expression data of neuronal cells are in agreement with the results of a previous study in which different human neuronal cells, including SH-SY5Y as well as astrocytic cells, were shown to be permissive for highly pathogenic avian influenza A/H5N1 as well as low-pathogenic seasonal H1N1 viruses and to express both α 2,3- and α 2,6-linked sialic acids [38]. In the present study, SH-SY5Y and SK-N-SH neuroblastoma cells, as well as a GBM847 glioblastoma patient isolate, were permissive for the influenza A/H1N1pdm virus and expressed α 2,6- and/or α 2,3-linked sialic acids.

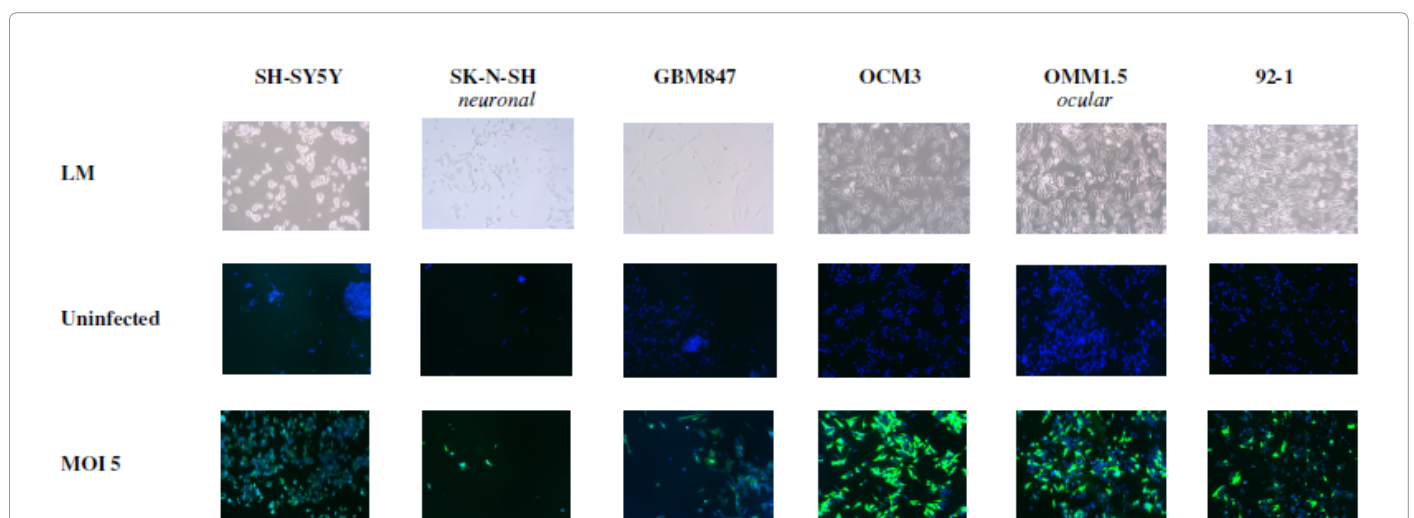

Figure 1: Permissiveness of human neuronal and ocular cells for influenza A/H1N1pdm virus. Cells were infected with influenza A/H1N1pdm virus at a MOI of 5 TCID₅₀/mL and allowed to incubate for 24 hr. Following fixation, cells were stained with anti-NP primary and AlexaFluor-conjugated secondary antibodies, and embedded in mounting medium containing DAPI. Internal controls consisted of uninfected cells that were similarly stained. (LM: light microscopy, green: AlexaFluor 488; blue: DAPI, fluorescence microscope magnification: 100x).



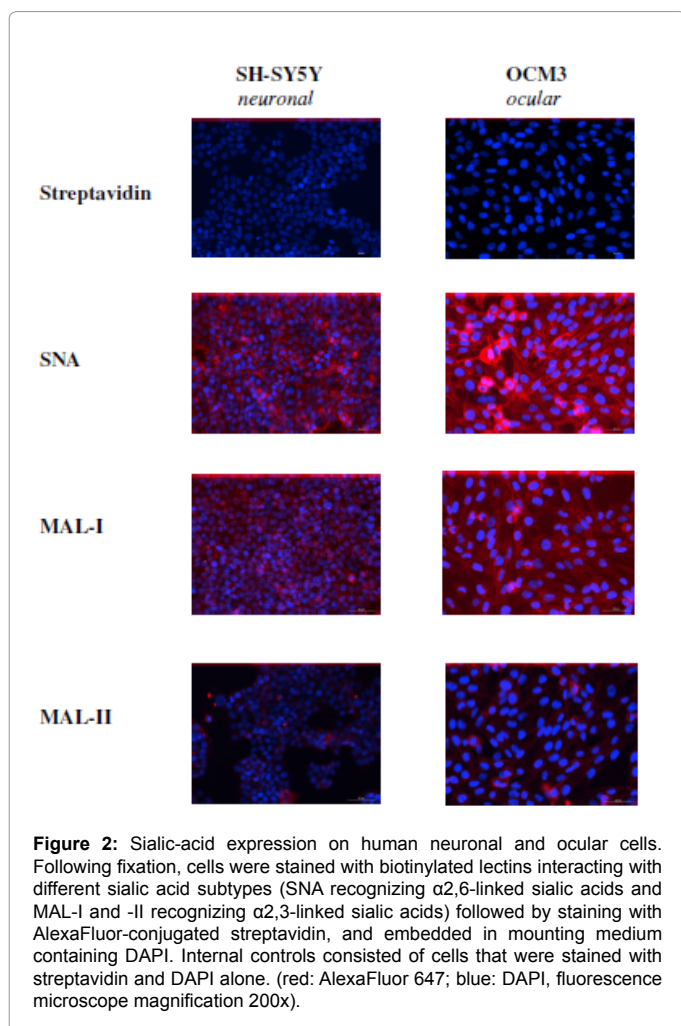

With respect to ocular cells, previous studies have demonstrated the permissiveness of human corneal epithelial, trabecular meshwork, conjunctival epithelial and retinal pigment epithelial cells to, at least specific avian, influenza viruses [2]. In terms of receptor specificities, the cornea and conjunctiva predominantly express α 2,3-linked sialic acids, whereas the nasolacrimal duct expresses both α 2,3- and α 2,6-linked sialic acids [2]. In the current study, uveal melanoma cells were permissive for influenza A/H1N1pdm virus and expressed α 2,6- and α 2,3-linked sialic acids. Susceptibility to infection may be clinically relevant because uveal complications have been described for several viral infections, including infections with influenza virus [24].

HBE cells expressed α 2,3-linked and, to a lesser extent, α 2,6-linked sialic acids. This binding pattern is consistent with the notion that human bronchi, bridging the upper and lower respiratory tract, might express both sialic acid subtypes [2,48].

With respect to the pathogenesis of extrapulmonary complications of influenza *in vivo*, viral as well as host factors likely play a role. In the case of neurological infections, both axonal and hematogenous spread of viruses to the CNS has been described. Axonal spread likely depends upon the ability of a virus to infect specific neuronal cell types, such as ORNs, and hematogenous spread on its capacity to elicit a viremia. Both CNS entry pathways have previously been demonstrated to be linked to distinct viral pathogenicity patterns [29]. With regard to ocular complications, similar virus-host interactions might play a

role. In this respect, it has been demonstrated that influenza viruses, following ocular infection, can spread to other organ systems, including the respiratory tract [2].

The presence of influenza virus in the CNS in the context of apparent disseminated infections have been described for infection with avian H5N1 viruses, rendering hematogenous spread, at least for these viruses, a potential mechanism of viral dissemination to the CNS in humans [19-22]. Infection of ORNs and/or axonal spread along the olfactory nerve has been described for several viruses, including H5N1 and H1N1 influenza strains, in animal models of infection [6,26-33]. However, the exact sialic-acid receptor expression patterns and permissiveness of human ORNs remain to be determined. Although this study did not include ORNs, uveal melanoma cells are peripheral cells with a close embryological and anatomical linkage to the CNS and might resemble ORNs [42]. Using these cells, as well as several cells representing different CNS resident cell types, we have mimicked cell types ranging from the periphery to the CNS that might be encountered during axonal neuroinvasion, including invasion along the olfactory nerve. Receptor expression patterns on these cells might be of relevance to other viruses infecting the CNS and/or eyes, as adenoviruses and JC virus have been demonstrated to interact with sialic acids as well.



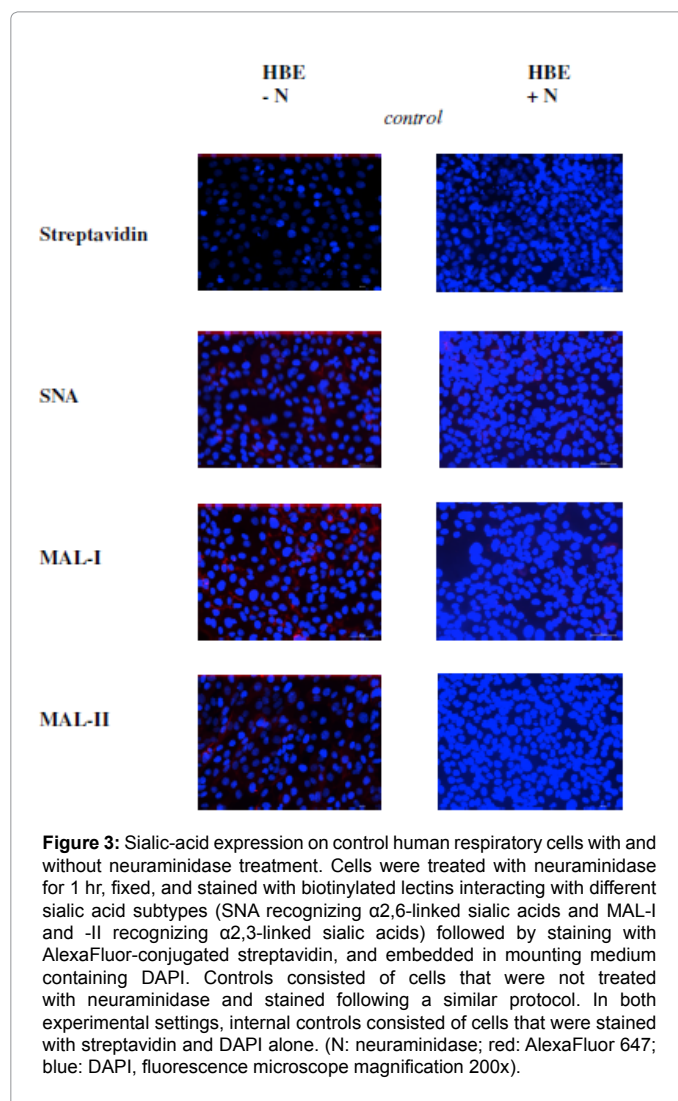

The present study contributes to clinical and experimental data demonstrating that, apart from infection of the respiratory epithelium, respiratory viruses can infect other cell types that are exposed to transmitted aerosols as well, with the possibility to cause extrarespiratory complications. It is plausible that respiratory viruses come into contact with ORNs or are deposited on ocular surfaces to extend infection, in conjunction with immunological and anatomical factors [2,26-28,49,50]. In this respect, it is noteworthy that several neurodegenerative/neuroinflammatory diseases start with dysfunction of one or more sensory systems, such as the olfactory or optic system [5,51,52]. Therefore, the pathogenesis of extrarespiratory complications and associated transmission routes deserve further investigation.

Acknowledgment

The authors would like to express their sincere gratitude to all colleagues who have, in any form, contributed to the work described in this paper. G.J. Sips was supported by a travel grant from the Graduate School of Medical Sciences (GSMS), University Medical Center Groningen, University of Groningen, The Netherlands.

References

1. Studahl M (2003) Influenza virus and CNS manifestations. *J Clin Virol* 28: 225-232.
2. Belser JA, Rota PA, Tumpey TM (2013) Ocular tropism of respiratory viruses. *Microbiol Mol Biol Rev* 77: 144-156.
3. Majde JA (2010) Neuroinflammation resulting from covert brain invasion by common viruses - a potential role in local and global neurodegeneration. *Med Hypotheses* 75: 204-213.
4. Tonelli LH, Postolache TT (2010) Airborne inflammatory factors: "from the nose to the brain". *Front Biosci (Schol Ed)* 2: 135-152.
5. Doty RL (2008) The olfactory vector hypothesis of neurodegenerative disease: is it viable? *Ann Neurol* 63: 7-15.
6. Jang H, Boltz D, Sturm-Ramirez K, Shepherd KR, Jiao Y, et al. (2009) Highly pathogenic H5N1 influenza virus can enter the central nervous system and induce neuroinflammation and neurodegeneration. *Proc Natl Acad Sci USA* 14063-14068.
7. Ferenczy MW, Marshall LJ, Nelson CD, Atwood WJ, Nath A, et al. (2012) Molecular biology, epidemiology, and pathogenesis of progressive multifocal leukoencephalopathy, the JC virus-induced demyelinating disease of the human brain. *Clin Microbiol Rev* 25: 471-506.
8. Medina RA, Garcia-Sastre A (2011) Influenza A viruses: new research developments. *Nat Rev Microbiol* 9: 590-603.
9. Shinya K, Ebina M, Yamada S, Ono M, Kasai N, et al. (2006) Avian flu: influenza virus receptors in the human airway. *Nature* 440: 435-436.
10. Herfst S, Schrauwen EJ, Linster M, Chutinimitkul S, de Wit E, et al. (2012) Airborne transmission of influenza A/H5N1 virus between ferrets. *Science* 336: 1534-1541.
11. Imai M, Watanabe T, Hatta M, Das SC, Ozawa M, et al. (2012) Experimental adaptation of an influenza H5 HA confers respiratory droplet transmission to a reassortant H5 HA/H1N1 virus in ferrets. *Nature* 486: 420-428.
12. Wang GF, Li W, Li K (2010) Acute encephalopathy and encephalitis caused by influenza virus infection. *Curr Opin Neurol* 23: 305-311.
13. Amin R, Ford-Jones E, Richardson SE, MacGregor D, Tellier R, et al. (2008) Acute childhood encephalitis and encephalopathy associated with influenza: a prospective 11-year review. *Pediatr Infect Dis J* 27: 390-395.
14. Togashi T, Matsuzono Y, Narita M, Morishima T (2004) Influenza-associated acute encephalopathy in Japanese children in 1994-2002. *Virus Res* 103: 75-78.
15. Glaser CA, Winter K, DuBray K, Harriman K, Uyeki TM, et al. (2012) A population-based study of neurologic manifestations of severe influenza A(H1N1)pdm09 in California. *Clin Infect Dis* 55: 514-520.
16. Farooq O, Faden HS, Cohen ME, Ramanathan M, Barrett H, et al. (2011) Neurologic Complications of 2009 Influenza-A H1N1 Infection in Children. *J Child Neurol* 27: 431-438.
17. Sejvar JJ (2011) Neurological infections: influenza in the spotlight. *Lancet Neurol* 10: 16-18.
18. Berger JR, Houff SA (2010) Neurological infections: the year of PML and influenza. *Lancet Neurol* 9: 14-17.
19. Zhang Z, Zhang J, Huang K, Li KS, Yuen KY, et al. (2009) Systemic infection of avian influenza A virus H5N1 subtype in humans. *Hum Pathol* 40: 735-739.
20. Korteweg C, Gu J (2008) Pathology, molecular biology, and pathogenesis of avian influenza A (H5N1) infection in humans. *Am J Pathol* 172: 1155-1170.
21. Gu J, Xie Z, Gao Z, Liu J, Korteweg C, et al. (2007) H5N1 infection of the respiratory tract and beyond: a molecular pathology study. *Lancet* 370: 1137-1145.
22. de Jong MD, Bach VC, Phan TQ, Vo MH, Tran TT, et al. (2005) Fatal avian influenza A (H5N1) in a child presenting with diarrhea followed by coma. *N Engl J Med* 352: 686-691.
23. Belser JA, Davis CT, Balish A, Edwards LE, Zeng H, et al. (2013) Pathogenesis, transmissibility, and ocular tropism of a highly pathogenic avian influenza A (H7N3) virus associated with human conjunctivitis. *J Virol* 87: 5746-5754.
24. Khairallah M, Kahloun R, Ben Yahia S, Jelliti B, Messaoud R (2013) New infectious etiologies for posterior uveitis. *Ophthalmic Res* 49: 66-72.
25. Koopmans M, Wilbrink B, Conyn M, Natrop G, van der Nat H, et al. (2004) Transmission of H7N7 avian influenza A virus to human beings during a large outbreak in commercial poultry farms in the Netherlands. *Lancet* 363: 587-593.
26. Koyuncu OO, Hogue IB, Enquist LW (2013) Virus infections in the nervous system. *Cell Host Microbe* 13: 379-393.
27. Kristensson K (2011) Microbes' roadmap to neurons. *Nat Rev Neurosci* 12: 345-357.
28. Mori I, Nishiyama Y, Yokochi T, Kimura Y (2005) Olfactory transmission of neurotropic viruses. *J Neurovirol* 11: 129-137.
29. Schrauwen EJ, Herfst S, Leijten LM, van Run P, Bestebroer TM, et al. (2012) The multibasic cleavage site in H5N1 virus is critical for systemic spread along the olfactory and hematogenous routes in ferrets. *J Virol* 86: 3975-3984.
30. Bodewes R, Kreijtz JH, van Amerongen G, Fouchier RA, Osterhaus AD, et al. (2011) Pathogenesis of Influenza A/H5N1 virus infection in ferrets differs between intranasal and intratracheal routes of inoculation. *Am J Pathol* 179: 30-36.
31. Shinya K, Makino A, Hatta M, Watanabe S, Kim JH, et al. (2011) Subclinical brain injury caused by H5N1 influenza virus infection. *J Virol* 85: 5202-5207.
32. Majde JA, Bohnet SG, Ellis GA, Churchill L, Leyva-Grado V, et al. (2007) Detection of mouse-adapted human influenza virus in the olfactory bulbs of mice within hours after intranasal infection. *J Neurovirol* 13: 399-409.
33. Park CH, Ishinaka M, Takada A, Kida H, Kimura T, et al. (2002) The invasion routes of neurovirulent A/Hong Kong/483/97 (H5N1) influenza virus into the central nervous system after respiratory infection in mice. *Arch Virol* 147: 1425-1436.
34. Seiden AM (2004) Postviral olfactory loss. *Otolaryngol Clin North Am* 37: 1159-1166.
35. Jafek BW, Murrow B, Michaels R, Restrepo D, Linschoten M (2002) Biopsies of human olfactory epithelium. *Chem Senses* 27: 623-628.
36. Yamagishi M, Fujiwara M, Nakamura H (1994) Olfactory mucosal findings and clinical course in patients with olfactory disorders following upper respiratory viral infection. *Rhinology* 32: 113-118.
37. Lundh B, Brockstedt U, Kristensson K (1989) Lectin-binding pattern of neuroepithelial and respiratory epithelial cells in the mouse nasal cavity. *Histochem J* 21: 33-43.
38. Ng YP, Lee SM, Cheung TK, Nicholls JM, Peiris JS, et al. (2010) Avian influenza H5N1 virus induces cytopathy and proinflammatory cytokine responses in human astrocytic and neuronal cell lines. *Neuroscience* 168: 613-623.
39. Chan CH, Lee YT, Chang HR, Chan Y, Liu WT (2006) Characterization of various strains of influenza B virus in a neuroblastoma and a glioblastoma cell line. *J Microbiol Immunol Infect* 39: 380-386.
40. De Bolle L, Van Loon J, De Clercq E, Naessens L (2005) Quantitative analysis of human herpesvirus 6 cell tropism. *J Med Virol* 75: 76-85.
41. van Dinten LC, Pul N, van Nieuwpoort AF, Out CJ, Jager MJ, et al. (2005) Uveal and cutaneous melanoma: shared expression characteristics of melanoma-associated antigens. *Invest Ophthalmol Vis Sci* 46: 24-30.

42. Arsenijevic Y, Taverney N, Kostic C, Tekaya M, Riva F, et al. (2003) Non-neural regions of the adult human eye: a potential source of neurons? *Invest Ophthalmol Vis Sci* 44: 799-807.
43. Belser JA, Gustin KM, Maines TR, Pantin-Jackwood MJ, Katz JM, et al. (2012) Influenza virus respiratory infection and transmission following ocular inoculation in ferrets. *PLoS Pathog* 8: e1002569.
44. Grantham ML, Stewart SM, Lalime EN, Pekosz A (2010) Tyrosines in the influenza A virus M2 protein cytoplasmic tail are critical for production of infectious virus particles. *J Virol* 84: 8765-8776.
45. Stewart SM, Wu WH, Lalime EN, Pekosz A (2010) The cholesterol recognition/interaction amino acid consensus motif of the influenza A virus M2 protein is not required for virus replication but contributes to virulence. *Virology* 405: 530-538.
46. Newby CM, Sabin L, Pekosz A (2007) The RNA binding domain of influenza A virus NS1 protein affects secretion of tumor necrosis factor alpha, interleukin-6, and interferon in primary murine tracheal epithelial cells. *J Virol* 81: 9469-9480.
47. Geisler C, Jarvis DL (2011) Effective glycoanalysis with Maackia amurensis lectins requires a clear understanding of their binding specificities. *Glycobiology* 21: 988-993.
48. Nicholls JM, Bourne AJ, Chen H, Guan Y, Peiris JS (2007) Sialic acid receptor detection in the human respiratory tract: evidence for widespread distribution of potential binding sites for human and avian influenza viruses. *Respir Res* 8: 73.
49. Kalinke U, Bechmann I, Detje CN (2011) Host strategies against virus entry via the olfactory system. *Virulence* 2: 367-370.
50. Watelet JB, Strolin-Benedetti M, Whomsley R (2009) Defence mechanisms of olfactory neuro-epithelium: mucosa regeneration, metabolising enzymes and transporters. *B-ENT* 5 Suppl 13: 21-37.
51. Noseworthy JH, Lucchinetti C, Rodriguez M, Weinshenker BG (2000) Multiple sclerosis. *N Engl J Med* 343: 938-952.
52. Percy AK, Nobrega FT, Kurland LT (1972) Optic neuritis and multiple sclerosis. An epidemiologic study. *Arch Ophthalmol* 87: 135-139.

This article was originally published in a special issue, [Influenza virus interactions with the host cell](#) handled by Editor(s), Dr. Stephen Mark Tompkins, University of Georgia, USA