Anatomy & Physiology: Current Research

Bello et al., Anat Physiol 2014, 4:1 DOI: 10.4172/2161-0940.1000131

Research Article Open Access

Gross Embryonic Diffrentiation of the Stomach of the One Humped Camel (*Camelus dromedarius*)

Bello A1*, Onyeanusi BI2, Sonfada ML1, Adeyanju JB3, Umaru MA4 and Onu JE1

- ¹Department of Veterinary Anatomy, Usmanu Danfodiyo University, Sokoto, Nigeria
- ²Department of Veterinary Anatomy, Ahmadu Bello University, Zaria, Nigeria
- ³Department of Veterinary Surgery and Radiology, Usmanu Danfodiyo University, Sokoto, Nigeria
- ⁴Department of Theriogenology and Animal production, Usmanu Danfodiyo University, Sokoto, Nigeria

Abstract

An embryonic gross differentiation study was conducted on the stomach of 35 foetuses of the one-humped camel collected from the Sokoto metropolitan abattoir, over a period of five months at different gestational ages. The approximate age of the fetuses was estimated from the crown vertebral rump length (CVRL) and samples were categorised into first, second and third trimester. The mean body weight of the foetus at first, second third trimester ranged from 1.40 \pm 0.06 kg, 6.10 \pm 0.05 kg and 17.87 \pm 0.6 kg, respectively. The mean weights of the entire digestive system at first, second and third trimester were 0.80 \pm 0.07 kg, 2.13 \pm 0.04 kg and 4.86 \pm 0.08 kg respectively. The mean weights of the digestive tract at first, second and third trimester were 0.53 \pm 0.07 kg, 1.03 \pm 0.05 and 2.43 \pm 0.07 kg, respectively. Camels' stomach was observed to comprise of the voluminous smooth compartment rumen, a relatively small beans shape reticulum and a tubular abomasum at first trimester. At second and third trimester the stomach was found to comprise of a voluminous compartment I (rumen) which is subdivided by a strong muscular pillar into a dorsal smooth part and a ventral coarse part, a relatively small compartment II (reticulum) and a tubiform compartment III (Abomasum). Based on the findings in the study, camels' stomach had little/few similarities with true ruminant in terms of development.

Keywords: Camel; Embryonic differenciation; Gross; Stomach

Introduction

Camels are in the taxonomic order *Artiodactyls* (even-toed ungulates), sub order *Tylopoda* (pad-footed), and Family *Camelidae* [1,2]. They are pseudo-ruminants that possess a three-chambered stomach, lacking the omasum that is part of the four-chambered stomach of the order Ruminantia [2,3]. The true camels (*Camelus dromedarius and Camelus bacterianus*) are closely related anatomically to the South American Camelids (Llama, Alpaca, Vicuna and Guanaco [4].

Tylopoda and Ruminantia independently developed forestomach during evolution [2,5]. Species of both suborders of Artiodactyla ruminate have large forestomach with extensive microbial digestion to achieve a superior digestibility of diets rich in cell wall constituents. However, gross anatomy and the microscopic structure of the forestomach mucosa are very different in camelids compared to ruminants [1,6-10].

Research work dealing with morphology, physiology, pathology, gross and developmental anatomy of various organs and system of dromedarian camel has been carried out in many countries using foetal and adult camel [1-3,5,9,11-16] but little attentions have been paid for the developmental changes of the entire stomach of the camel fetus. Thus, paucity of information on the prenatal development of camel stomach exists; hence the present study was undertaken to bridge the information gap.

Materials and Methods

The study was carried out on 35 foetuses of the one-humped camel collected from the metropolitan abattoir, Sokoto using standard animal ethics approved by the government, at different gestational ages. The collected foetuses were then taken to the Veterinary Anatomy laboratory of Usmanu Danfodiyo University; where the weight and age of the foetus were determined. The foetal body weight was measured

using electrical (digital) weighing balance for the smaller foetuses and compression spring balance (AT-1422), size C-1, sensitivity of 20kg X 50g in Kilogram for the bigger foetuses. The approximate age of the foetuses was estimated by using the following formula adopted by Elwishy et al. [17].

GA=(CVRL+23.99)/0.366, Where GA is age in days and CVRL is the Crown Vertebral Rump Length.

Fetuses below 130 days were designated as first trimester, 13-260 days as second trimester and 261-390 days as third trimester [2]. Crown Vertebral Rump Length (CVRL) was measured (cm) as a curved line along the vertebral column from the point of the anterior fontanel or the frontal bone following the vertebral curvature to the base of the tail. Based on this, foetal samples were divided into 3 main groups as described by Bello et al. [5]. The digestive tract of each fetus was collected by placing the fetus on dorsal recumbency and a mid-ventral skin incision was made *via* the abdomino-pelvic region down to the thoracic, to the neck up to the inter-mandibular space in order to remove the entire digestive tract.

The length, width and diameter of the various segments of the stomach were measured. The length of the rumen was taken from

*Corresponding author: Bello A, Department of Veterinary Anatomy, Usmanu Danfodiyo University, Sokoto, Nigeria, Tel: +234(0)8039687589; E-mail: abccrcfge28@gmail.com

Received December 14 2013; Accepted January 02 2014; Published January 04 2014

Citation: Bello A, Onyeanusi BI, Sonfada ML, Adeyanju JB, Umaru MA, et al. (2014) Gross Embryonic Diffrentiation of the Stomach of the One Humped Camel (Camelus dromedarius). Anat Physiol 4: 131. doi:10.4172/2161-0940.1000131

Copyright: © 2014 Bello A, et al. This is an open-access article distributed under the terms of the Creative Commons Attribution License, which permits unrestricted use, distribution, and reproduction in any medium, provided the original author and source are credited.

the craniodorsal grove to the caudoventral grove and the width as the distance from the dorsal grove to the ventral grove. The length of the reticulum was taken from the cranial grove (rumino-reticular junction) to the caudal grove (reticulo-abomasal junction) and the width as the distance from the dorsal smooth border to the ventral coarse border. The length of the abomasum was taken as the greater length from the reticulo-abomasal junction to the pyloric antrum of the abomasum and the width was taken as the circumference of the organ as described by Malie et al. [4]. The diameter was calculated from their respective circumference. Data obtained were presented in mean \pm standard error of mean and student-t test was employed to analyse the data using SPSS version 17.0 statistical software.

Results and Discussion

The current study attempted to enhance the information about the normal development of the camel stomach. Result of the investigation that there was an increase in the body weight, organ weight and individual segments of the stomach in the fetuses with advancement in gestation period (Table 2). This is in agreement with the observations of Jamdar and Ema [18] and Sonfada [3], who observed obvious body weight increase with advancement of gestation period in different species of animals. Bello et al. [2] suggested that nutritional status and health condition of the dam played a vital role in the development of the fetus hence increase in weight of the fetus (Figures 1-3).

The observed increase in weight, length and diameter of various

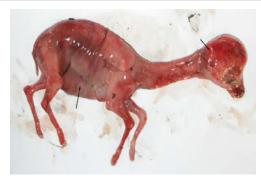

Figure 1: Photograph showing camel fetus at 1st trimester with transparent abdominal wall and rudimentary ear canal opening X 75.

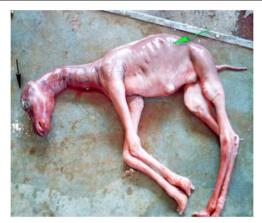

Figure 2: Photograph showing camel fetus at 2nd trimester with thick prominent skin (green arrow) and hair on the upper eyelid (black arrow) and head region. X 75

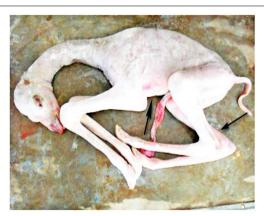

Figure 3: Photograph showing camel fetus at 3rd trimester with short densely distributed hair (whitish) all over the body with very small areas of alopecia (black arrow). X 75.

Parameters	First Trimester	Second Trimester	Third Trimester
Number of sample (N)	13	11	11
CVRL (cm)	20.06 ± 3.0	60.27 ± 4.0	103.83 ± 6.0
Fetal weight (Kg)	1.40 ± 0. 6	6.10 ± 0.5	17.87 ± 0.6

Table 1: The CVRL and weight of fetuses at various trimesters (mean ± SEM).

Parameters	First Trimester	Second Trimester	Third Trimester
Rumen (cm)	7.47 ± 1.67 ^a	13.83 ± 1.67 ^b	20.75 ± 1.33°
Reticulum (cm)	1.97 ± 0.43 ^a	3.47 ± 0.47 b	6.93 ± 0.27 ^c
Abomasum (cm)	12.67± 2.33ª	18.33 ± 0.40 b	25.75 ± 0.37 °
Volume (cm³)	136.67± 8.30 a	283.33 ± 6.50 ^b	353.33 ± 7.65 °

abc: means on the same row with different superscripts are significantly different (P < 0.05).</p>

Table 2: The Length and volume of stomach compartments at various trimesters (mean ± SEM).

Parameters	First Trimester	Second Trimester	Third Trimester
Rumen (mean ± SEM)	1.93 ± 0.17 ^a	6.43 ± 0.43 ^b	11.50 ± 1.00°
Reticulum (mean ± SEM)	1.00 ± 0.40 a	2.63 ± 0.30 b	4.05 ± 0.20 °
Abomasum (mean ± SEM)	1.33 ± 0.20 a	3.00 ± 0.23 b	4.25 ± 0.30 °

abc: means on the same row with different superscripts are significantly different (P<0.05).

 $\textbf{Table 3:} \ \ \text{Mean widths/diameters of the various compartments of the stomach (rumen, reticulum and abomasum) at various trimesters.$

segments of the stomach in the study (Tables 1-3) is in line with the findings in bovine, porcine and caprine species by [19-21] respectively. The gastric indices observed in the study showed significant(P ≤ 0.05) difference in relation to the age and the indices were decreasing with advancement in gestation (body development) and similar developments were seen in the study of Georgieva and Gerov [21] and Bal and Ghoshal [20] in pocine specie; Bello et al. [2,5] in camel specie. The observed increase in volume of the entire stomach with advancement of gestation in the study is in line with the findings previously reported by several studies [2,5,18,20,21]. The mean length and diameter of the rumen, reticulum and abomasum were found to be increasing with advancement in gestation (Table 2 and 3). This observed increase in the study showed to have significant difference in relation to the age (P \leq 0.05) and is in line with the observations of [19,22,23]; who study the developmental anatomy of red deer stomach based on gestational period.

From the study, camels' stomach was observed to comprise of the voluminous smooth compartment rumen, a relatively small beans shape reticulum and a tubular abomasum at first trimester (Figure 4). At second and third trimester the stomach was found to comprise of a voluminous compartment I (rumen) which is subdivided by a strong muscular pillar into a dorsal smooth part and a ventral coarse part, a relatively small compartment II (reticulum) and a tubiform compartment III (Figures 5 and 6). This was in line with the observations of many scholars [24,25] but contrary to the findings of [26,27] who reported that during the development of the camel fetus, the abomasum had a constriction or demarcation that showed a primitive omasum but disappear early at post-natal period.

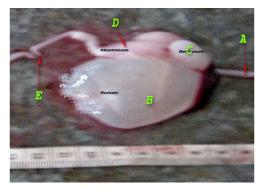

Figure 4: Camel stomach at 1st Trimester showing esophagus (A), rumen (B), reticulum (C), abomasums (D) and small intestine (E).



Figure 5: Camel stomach at 2^{nd} Trimester showing esophagus (A), Smooth part of the rumen (B), coarse part of the rumen (C), reticulum (D), abomasums (E) and abomasal antrum (Red arrow).

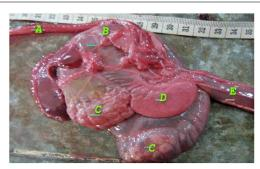

Figure 6: Camel stomach at 3rd Trimester showing esophagus(A), Smooth part of the rumen (B), coarse part of the rumen (C), reticulum (D) and abomasums (E).

The division of the camel stomach into 3 major compartments i.e. rumen, reticulum and abomasum as there was no omasum in all the three phases of the gestational age (Figures 4-6) is in line with the findings of and [24,28] who observed that the abomasum was a long narrow tube-like structure with no constriction. In contrary, the findings of [27] had reported that during the development of the camel fetus, the abomasum has a constriction or demarcation that shows a primitive omasum but disappears at post-natal period.

Lesbre [26] and Leese [29] had stated that the camel has only three compartments compared with the bovine's four compartments, i.e. the missing compartment being the omasum, or third compartment. Hegazi [30] had described the camel as having the same four compartments as other ruminants, but with the external constrictions between the omasum and abomasum being less well defined in the camel. Bello [2] stated that the Llama and Guanaco stomachs consist of only three compartments. Based on the findings, camels' stomach had little/few similarities with true ruminant in terms of development.

References

- Wilson RT (1978) Studies on the livestock of Southern Darfur, Sudan. V. Notes on camels. Trop Anim Health Prod 10: 19-25.
- Bello A, Onyeanusi BI, Sonfada ML, Adeyanju JB, Umaru MA (2012) A biometric study of the digestive tract of one-humped camel (camelus dromedarius) fetuses. Scientific Journal of Zoology 1: 11-16.
- Sonfada ML (2008) Age related changes in musculoskeletal Tissues of onehumped camel (Camelus dromedarius) from foetal period to two years old. A Ph.D Thesis, Department of Veterinary Anatomy, Faculty of Veterinary Medicine, Usmanu Danfodiyo University, Sokoto, Nigeria.
- Malie M, Smuts S, Bezuidenhout AJ (1987) Anatomy of the dromedarius camel. Clarenden press, Oxford, 101-140.
- Bello A, Sonfada ML, Umar AA, Umaru MA, Shehu SA, et al. (2013) Age estimation of camel in Nigeria using rostral dentition. Scientific Journal of Animal Science 2: 9-14.
- Cummings JF, Munnell JF, Vallenas A (1972) The mucigenous glandular mucosa in the comples stomach of two new-world camelids, the llama and guanaco. J Morphol 137: 71-109.
- Heller R, Cercasov V, von Engelhardt W (1986) Retention of fluid and particles in the digestive tract of the llama (Lama guanacoe f. glama). Comp Biochem Physiol A Comp Physiol 83: 687-691.
- Osman AM, el-Azab EA (1974) Gonadal and epididymal sperm reserves in the camel, Camelus dromedarius. J Reprod Fertil 38: 425-430.
- Umaru MA, Bello A (2012) A study of the biometric of the reproductive tract of the one-humped camel (Camelus dromedarius) in orthern Nigeria. Scientific Journal of Zoology.
- Vallenas A, Cummings JF, Munnell JF (1971) A gross study of the compartmentalised stomach of two new-world camelids, the llama and guanaco. J Morph 134: 300,423
- Asari M, Oshige H, Wakui S, Fukaya K, Kano Y (1985) Histological development of bovine abomasum. Anat Anz 159: 1-11.
- Bustinza AV (1979) South American Camelids. In: IFS Symposium Camels. Sudan. Pp 73-108.
- Franco AJ, Masot AJ, Aguado MC, Gómez L, Redondo E (2004) Morphometric and immunohistochemical study of the rumen of red deer during prenatal development. J Anat 204: 501-513.
- Hena SA, Sonfada ML, Onyeanusi BI, Kene ROC, Bello A (2012) Radiographic studies of developing calvaria at prenatal stages in one-humped camel. Sokoto Journal of Veterinary Sciences 10: 13-16.
- Reece WO (1997) Physiology of domestic animals. Williams and Wilkins. CH. 11, 334.
- Wilson RT, Araya A, Melaku A (1990) The One-Humped Camel: An Analytical and Annotated Bibliography 1980-1989. UNSO Technical Publication. Bartridge Partners, Umberleigh, North Devon EX379AS U.K.

- 17. Elwishy AB, Hemeida NA, Omar MA, Mobarak AM, El Sayed MA (1981) Functional changes in the pregnant camel with special reference to foetal growth. Br Vet J 137: 527-537.
- Jamdar MN, Ema AN (1982) The submucosal glands and the orientation of the musculature in the oesophagus of the camel. J Anat 135: 165-171.
- Franco A, Robina A, Guillen MT, Mayoral AI, Redondo E (1993) Histomorphometric analysis of the abomasum of the sheep during development. Ann Anat 175: 119-125.
- Bal HS, Ghoshal NG (1972) Histomorphology of the torus pyloricus of the domestic pig (Sus scrofa domestica). Zentralbl Veterinarmed C 1: 289-298.
- 21. Georgieva R, Gerov K (1975) The morphological and functional differentation of the alimentary canal of pig during ontogeny. I. Development and differentation of the fundic portion of the stomach. Anat Anz 137: 12-15.
- Franco A, Robina A, Regodón S, Vivo JM, Masot AJ, et al. (1993)
 Histomorphometric analysis of the omasum of sheep during development. Am J Vet Res 54: 1221-1229.
- 23. Franco A, Robina A, Regodón S, Vivo JM, Masot AJ, et al. (1993)

- Histomorphometric analysis of the reticulum of the sheep during development. Histol Histopathol 8: 547-556.
- 24. Luciano L, Voss-Wermbter G, Behnke M, von Engelhardt W, Reale E (1979) [The structure of the gastric mucosa of the llamas (Lama guanocoe and Lama lamae). I. Forestomach]. Gegenbaurs Morphol Jahrb 125: 519-549.
- 25. Sukon P (2009) The Physiology and Anatomy of the Digestive tract of Normal Llamas. PhD Thesis, Oregon State University, Corvallis.
- 26. Lesbre FX (1903) Research on the Anatomy of Camelides.
- Mayhew TM, Cruz-Orive LM (1974) Caveat on the use of the Delesse principle
 of areal analysis for estimating component volume densities. J Microsc 102:
 195-207.
- Belknap EB (1994) Medical problems of Ilamas. In: The Vet. Cl. of N. Amer., Food Animal Practice, Update on Llama Medicine. In: Johnson LW (Ed.), Philadelphia, W. B. Saunders Co.
- 29. Leese AS (1927) A treatise on the one-humped camel in health and disease. Haynes & Son: Stamford, U.K. 382 pp.
- 30. Hegazi AH (1950) The stomach of the camel. Br Vet J 106: 209-213.