

# Dark Coronary Toxidrome - "A Case of Methemoglobinemia Presenting as Acute Coronary Syndrome in a Patient with Polysubstance Abuse"

#### Firas AI sammarrai, Devendra Patel\* and Nidal Arnous

Department of Internal Medicine, Prince George's Hospital Center, 3001 Hospital Dr, Cheverly, Maryland 20785, USA

\*Corresponding author: Devendra Patel, Department of Internal Medicine, Prince George's Hospital Center, 3001 Hospital Dr, Cheverly, Maryland 20785, USA, E-mail: devendra\_patel@ymail.com

Received date: November 18, 2015; Accepted date: February 21, 2016; Published date: February 29, 2016

**Copyright:** © 2016 Sammarrai FA, et al. This is an open-access article distributed under the terms of the Creative Commons Attribution License, which permits unrestricted use, distribution, and reproduction in any medium, provided the original author and source are credited.

### Abstract

Polysubstance abuse is common worldwide, with noticeable tendency of users to mix different types of drugs to reach desirable effects/pleasure. This group of population, present often to ED with acute toxicity with manifestations, that are atypical for the known classic drug abuse syndromes, because of mixing more than one substance. This case describes a previously healthy young Asian female presented to ED with her boyfriend after she developed sudden sever central chest pain, with SOB and pallor. In ED, patient was found hypotensive, tachycardic and lethargic. EKG showed nonspecific ST changes and troponins were elevated. Emergent referral for cardiac cath center was done, and Cardiac cath showed patent coronaries.

On further questioning of the patient and her boyfriend, patient had taken a lot of alcohol, with Poppers (amyl nitrate), cocaine and Sildenafil, when she was celebrating with her boyfriend. Her methemoglobin (Met Hb) level was 52%. Patient was diagnosed of cocaine induced coronary vasospasm, and Popper (amylnitrate) and adulterants induced methemoglobinemia. Patient's methomoglobulinemia was treated successfully with one dose of methylene blue (as per poison control center guidelines).

Cocaine itself and its metabolites are not recognized to cause methemoglobinaemia. Adulterants, pharmacologically active substances added to recreational drugs, added to cocaine are associated with methemoglobinaemia. Drug dealers add these substances to increase the weight of the expensive powder (which will increase their profit margin), and to give a false impression of purity to the user. Street cocaine in North America commonly contains both phenacetin and local anaesthetics (benzocaine, prilocaine and cetacaine) as adulterants. Poly-drug use is common in recreational drug users and the use of two or more agents may increase the risk of developing methemoglobinaemia. Clinicians managing patients with acute recreational drug toxicity should be aware of the potential for methemoglobinaemia in these patients.

**Keywords:** Methemoglobinaemia; Coronary vasospasm; Polysubstance abuse; Cocaine adulterants; Methylene blue

# Background

Polysubstance abuse is common worldwide, with noticeable tendency of users to mix different types of drugs to reach a desirable effects or pleasure. This group of population with history of polysubstance abuse often presents to emergency room (ER) with acute toxicity and manifestations, which are sometimes atypical for the known classic drug abuse syndromes, because of mixing of more than one substance [1,2].

As shown here in figure 1, overall deaths from illicit drug overdose have increased with significant increase from 2011 to 2014 and more prominent among males [source: CDC Wonder]. Figure 2 is a bar chart showing the total number of U.S. overdose deaths involving cocaine from 2001 to 2014. The chart is overlaid by a line graph showing the number of deaths by females and males [source: National Institute on Drug Abuse].

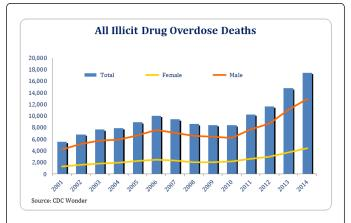

**Figure 1:** The raising trend of the national illicit drug overdose death for the period between 2011 and 2014, with tendency of drug abuse significantly increasing among males. (Y axis represents number of cases, and X axis represents the calendar year).

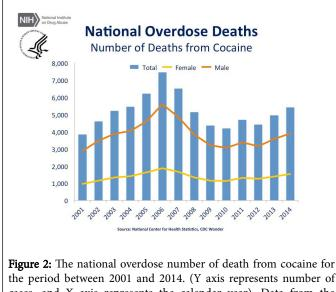

the period between 2001 and 2014. (Y axis represents number of cases, and X axis represents the calendar year). Data from the national institute on drug abuse website.

# **Case Description**

Our case here describes a previously healthy 36 year old Asian female, who presented to ER with her boyfriend after she developed sudden, severe, central chest pain with shortness of breath and pallor. In ER, patient was found hypotensive, tachycardic and lethargic with initial vital signs as mentioned in table 1.

Blood pressure (BP)	77/27 mm Hg
Pulse	104/min
Respiratory rate	18/min
Temperature (T)	36.8°C
SpO <sub>2</sub>	89% on non-rebreather

#### Table 1: Vital signs on initial presentation.

Initial electrocardiogram (EKG) as shown in figure 3 showed ST depressions and T wave inversions in anterolateral leads. Cardiac enzymes were also noted to be elevated as shown in table 2. Findings were suggestive of myocardial ischemia.

Total CK	433 unit/L (Normal: 26-192 units/L)
СКМВ	20.3 ng/ml (Normal: 3.0-4.0 ng/ml)
Troponin T	0.494 ng/ml (Normal: 0.009-0.029 ng/ml; Critical high: >0.099)

Table 2: Cardiac enzymes.

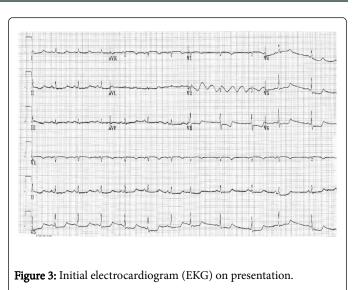

Patient was emergently referred to cardiac catheterization center. Cardiac catheterization was done, and it showed patent coronaries.

On further questioning of the patient and her boyfriend, it was found that patient had taken a lot of alcohol with Poppers (amyl nitrite), Cocaine and Sildenafil, when she was celebrating with her boyfriend. Her initial Methemoglobin (Met Hb) level was 52% on arterial blood gases (ABG) with co-oximetry, as shown in table 3 here. Patient was diagnosed of cocaine-induced coronary vasospasm, and Poppers (amyl nitrite), Sildenafil and adulterants induced methemoglobinemia.

рН	7.185 (Normal: 7.35-7.45)
pO <sub>2</sub>	344 mm Hg (Normal: 80-100 mm Hg)
pCO <sub>2</sub>	32 mm Hg (Normal: 35-45 mm Hg)
SaO <sub>2</sub>	89% (Normal: 95-99%)
FiO <sub>2</sub>	100%
Met Hb	52% (Normal: 0-2%)

**Table 3:** Initial ABG with co-oximetry.

Patient was admitted in Intensive Care Unit (ICU) for close monitoring. She was considered for a treatment with Methylene Blue, as per poison control center guidelines [3]. Patient was not screened for Glucose 6-phosphate dehydrogenase (G6PD) deficiency prior to Methylene Blue dosing, as patient was in a clinically unstable condition, and G6PD results are not available on same day. She was given a dose of Methylene Blue 120 mg, and Met Hb level decreased to 0% in about 6-7 hours, as shown on follow up Co-oximetry in table 4.

O <sub>2</sub> Saturation	100% (Normal: 95-99%)
Carboxy Hb	1.2% (Normal: 0-1.5%)
Met Hb	0% (Normal: 0-2%)

Table 4: Follow up co-oximetry, arterial.

Page 2 of 4

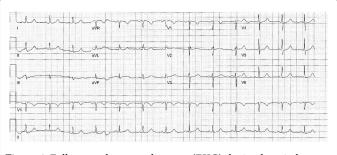

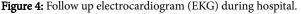

Patient clinically improved during hospital course. Follow up EKG as shown in figure 4 here was normal. She was transferred from ICU to regular medicine floor and eventually discharged with counseling on substance abuse.

# Discussion

Cocaine itself and its metabolites are not recognized to cause methemoglobinemia. Adulterants, pharmacologically active substances added to recreational drugs, are associated with methemoglobinemia. Drug dealers add these substances to increase the weight of expensive powder (which will increase their profit margin), and to give a false impression of purity to the user. Street cocaine in North America commonly contains bothphenacetin and local anesthetics (benzocaine, prilocaine and cetacaine) as adulterants [4-6].

The mechanisms of cocaine-associated myocardial ischemia include: 1. Coronary artery spasm, 2. Aprothrombotic state in the coronary circulation, and 3. Increases in heart rate and blood pressure (from the vasospasm and sympathomimetic action of cocaine), which increase myocardial oxygen demand/consumption. Also, toxidromic Methemoglobinemia caused by cocaine adulterants and volatile nitrites further impairs oxygen supply to myocardium (by shifting Oxygen-Hb dissociation curve to the left, and decreasing tissue oxygen unloading), which will further compromise the oxidative energy metabolism [6-8].

On the other hand, Alcohol is known to sometimes cause coronary spasm, the mechanism of which is still unknown. Data from a control study of 8 patients with alcohol-induced variant angina and 8 healthy men (as controls), suggested that low levels of PGF1 alpha and the decrease of cGMP levels from alcohol ingestion play important roles in the mechanism of coronary spasm induced by alcohol ingestion [9].

Polysubstance use is common in recreational drug users and the use of two or more agents may increase the risk of developing methemoglobinemia. Clinicians managing patients with acute recreational drug toxicity should be aware of the potential for methemoglobinemia in these patients [10,11].

Methemoglobinemia is a life threatening condition that is characterized by inability of hemoglobin to carry oxygen because the ferrous (Fe++) part of the heme molecule has been oxidized to a ferric (Fe+++) state. Methylene Blue (MB) acts by reacting within RBC to form leukomethylene blue, which is a reducing agent of oxidized hemoglobin converting the ferric (Fe+++) state back to its oxygen carrying ferrous (Fe++). Dose commonly used is 1-2 mg/kg of 1% Methylene Blue solution [12].

For treatment of methemoglobinemia, If the patient is symptomatic or if the methemoglobin level is >20 percent, which is often the case in deliberate or accidental overdoses or toxin ingestion, specific therapy is urgently indicated. The two treatments most often employed are methylene blue (MB) and ascorbic acid (vitamin C). While there have been no randomized trials comparing these two agents, the general experience has been that the action of a single dose of MB in this setting reduces toxic levels of methemoglobin to non-toxic levels (eg, <10 percent) within 10 to 60 minutes, whereas treatment with ascorbic acid requires multiple doses and may take 24 or more hours to reach similarly low levels and is therefore a poor alternative in emergency situations [13]. When MB is not available or when its use is contraindicated as in glucose-6-phosphate dehydrogenase (G6PD) deficiency, ascorbic acid is the only reasonable alternative, although response to this agent is less marked and dramatic than it is to MB.

MB is a potent, reversible inhibitor of monoamine oxidase A, an enzyme responsible for breaking down serotonin in the brain. Its use in patients taking serotonergic psychiatric medications may result in high, occasionally fatal, levels of serotonin the brain (ie, serotonin syndrome). As an example, case reports have described such reactions when MB was used for staining parathyroid glands during surgical resection [14,15].

Ascorbic acid (vitamin C), an agent with reducing potential, may be helpful in a number of settings. 1. As a single agent in **moderate** doses (300 to 1000 mg/day orally in divided doses) in subjects with symptomatic methemoglobinemia and G6PD deficiency, in whom MB may induce further hemolysis. 2. As a single agent in **high** doses (10 grams intravenously every six hours) for the treatment of symptomatic methemoglobinemia in patients without renal insufficiency, when MB is not available. 3. Severely affected patients may benefit from adjunctive treatment with blood transfusion, exchange transfusion, and/or hyperbaric oxygen [16].

Pulse oximetry is inaccurate in patients with methemoglobinemia, as the pulse oximeter reading is based on the assumption that the only two varieties of hemoglobin present are Oxy-Hb and Deoxy-Hb. Generally, the pulse oximeter will transmit readings in the region of 85%. Co-oximetry gives accurate concentrations because of the ability to identify the absorptive characteristics of several Hb species at different wavelengths including MetHb [3,5]. In our case, co-oximetry was used to measure the concentration of methemoglobin.

# Conclusion

Illicit drug abuse increasing overall and patients often present with presentation atypical for any one substance, as increasing use of multiple illicit drugs simultaneously. Some of the adulterants used in drugs are also linked to potential side effects. It is very important for clinicians to recognize these potentially dangerous adverse presentations and treat them in timely manner.

# References

- 1. Hunter L, Gordge L, Dargan PI, Wood DM (2011) Methaemoglobinaemia associated with the use of cocaine and volatile nitrites as recreational drugs: a review. Br J Clin Pharmacol 72: 18-26.
- 2. Coleman MD, Coleman NA (1996) Drug-induced methaemoglobinaemia. Treatment issues. Drug Saf 14: 394-405.
- Su YF, Lu LH, Hsu TH, Chang SL, Lin RT (2012) Successful treatment of methemoglobinemia in an elderly couple with severe cyanosis: two case reports. J Med Case Rep 6: 290.

## Page 3 of 4

Page 4 of 4

- 4. Falkenhahn M, Kannan S, O'Kane M (2001) Unexplained acute severe methaemoglobinaemia in a young adult. Br J Anaesth 86: 278-280.
- McKinney CD, Postiglione KF, Herold DA (1992) Benzocaine-adultered street cocaine in association with methemoglobinemia. Clin Chem 38: 596-597.
- Agarwal N, Nagel RL, Prchal JT (2009) Dyshemoglobinemias. In: (2nd ed) Disorders of Hemoglobin:Genetics, Pathophysiology, and Clinical Management, Steinberg M (Ed) p. 607.
- 7. Braunwald E (2011) Heart Disease: A Textbook of Cardiovascular Medicine, 9th (Ed), Elsevier Saunders, Philadelphia.
- 8. Opie LH, Saunders WB (1995) Drugs for the Heart: 4th (Ed), Philadelphia p. 31.
- 9. Oda H, Suzuki M, Oniki T, Kishi Y, Numano F (1994) Alcohol and coronary spasm. Angiology 45: 187-197.
- D'sa SR, Victor P, Jagannati M, Sudarsan TI, Carey RA, et al. (2014) Severe methemoglobinemia due to ingestion of toxicants. Clin Toxicol (Phila) 52: 897-900.

- 11. Hollander JE, Hoffman RS, Gennis P, Fairweather P, DiSano MJ, et al. (1994) Prospective multicenter evaluation of cocaine-associated chest pain. Cocaine Associated Chest Pain (COCHPA) Study Group. Acad Emerg Med 1: 330-339.
- 12. Ginimuge PR, Jyothi SD (2010) Methylene blue: revisited. J Anaesthesiol Clin Pharmacol 26: 517-520.
- 13. Rino PB, Scolnik D, Fustiñana A, Mitelpunkt A, Glatstein M (2014) Ascorbic acid for the treatment of methemoglobinemia: the experience of a large tertiary care pediatric hospital. Am J Ther 21: 240-243.
- 14. MedWatch Safety Alert.
- 15. Shopes E, Gerard W, Baughman J (2013) Methylene blue encephalopathy: a case report and review of published cases. AANA J 81: 215-221.
- 16. Park SY, Lee KW, Kang TS (2014) High-dose vitamin C management in dapsone-induced methemoglobinemia. Am J Emerg Med 32: 684.