

Clinical Image Open Access

## Combined Hamartoma of RPE and Retina

Guruprasad Ayachit, Shravan Masurkar<sup>\*</sup>, Apoorva AG and Shrinivas M Joshi Joshi Eye Institute, India

\*Corresponding author: Dr. Shravan G Masurkar, Department of Vitreoretina, MM Joshi Eye Institute, Hosur, Hubli 580021, Karnataka, India, E-mail: shravanmasurkar@gmail.com

Received date: October 05, 2016; Accepted date: October 10, 2016; Published date: October 17, 2016

Copyright: © 2016 Ayachit G, et al. This is an open-access article distributed under the terms of the Creative Commons Attribution License, which permits unrestricted use, distribution, and reproduction in any medium, provided the original author and source are credited.

## **Retina and RPE**

A 10 year old male patient presented with diminished vision in his right eye since 6 years. He had not taken any treatment for the same. On examination visual acuity in the right eye was 20/720 and left eye was 20/20. Anterior segment was normal in both eyes. Fundus examination of the right eye showed an ill-defined pigmented lesion measuring 14 mm  $\times$  10 mm in its greatest dimensions. The retina was slightly elevated and there was a greyish appearance of the macular

surface suggestive of an epiretinal membrane (ERM). The temporal arcades were distorted and straightened. Ultrasonography demonstrated a plaque like retinal lesion showing high reflectivity. Optical coherence tomography (OCT) showed disorganized retinal architecture and thickening with an overlying ERM. The patient was diagnosed to have combined Hamartoma of Retina and RPE (Figures 1-3).

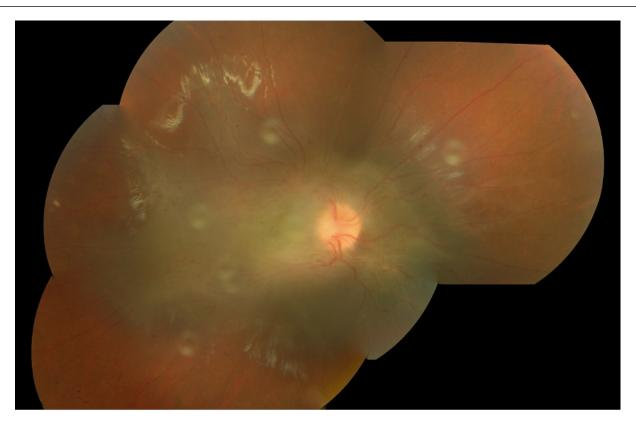

**Figure 1:** The ill-defined lesion is seen to extend from 2 Disc diameters (DD) nasal to the disc, to 5 DD temporal to the disc and 2 DD superior and inferior to the disc. The retina appears elevated and has a greenish grey discoloration suggestive of a thick epiretinal membrane. The ERM is causing distortion to the temporal vascular arcades.

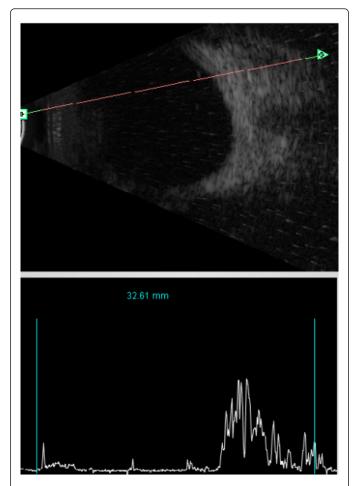

Figure 2: B-scan showing a plaque like lesion corresponding to a high reflective spike on a A-scan.

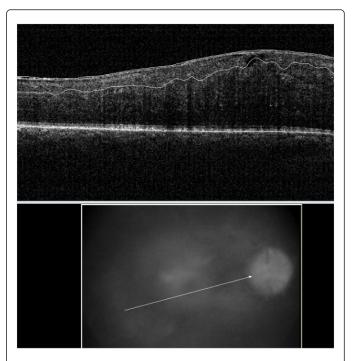

Figure 3: Line scan of OCT of the right eye showing disorganized retinal architecture with thickening and an adherent epiretinal membrane.