

## Case Scenario: Bilateral Vertex Extradural Hematomas

Luis Rafael Moscote- Salazar<sup>1\*</sup>, Andres M Rubiano<sup>1</sup> and Amit Agrawal<sup>2</sup>

<sup>1</sup>Critical Care RED LATINO, Latin American Trauma & Intensive Neuro-Care Organization, Chile

<sup>2</sup>MM Institute of Medical Sciences & Research, Maharishi Markandeshwar University, India

\*Corresponding author: Luis Rafael Moscote-Salazar, Neurosurgeon-Critical Care, RED LATINO Organización Latinoamericana de Trauma y Cuidado Neurointensivo, Chile, Tel: +57301283538; E-mail: mineurocirujano@aol.com

Received date: July 20, 2016; Accepted date: July 21, 2016; Published date: July 30, 2016

Copyright: © 2016 Moscote-Salazar LR, et al. This is an open-access article distributed under the terms of the Creative Commons Attribution License, which permits unrestricted use, distribution and reproduction in any medium, provided the original author and source are credited.

### Clinical Image

A 30 years old man arrived to our hospital after an accident car, patient presenting with headache and his Glasgow coma scale was 14 and his pupils were reactive to light with equal size. Brain CT revealed a bilateral vertex epidural hematoma with air (Figure 1). Epidural hematomas located at the vertex are rarely seen and form a small percentage of total epidural hematomas. 1 Acute presentation usually occurs if there is a large tear in the superior sagittal sinus and mortality in such cases is very high [2,3]. This lesion can give “horseshoe” appearance on CT imaging. 4 A high index of clinical suspicion is required to diagnose these cases especially a close look on higher CT cuts is mandatory [1-4]. Smaller lesion may be managed conservatively; however symptomatic cases shall need neurosurgical intervention [1-4].



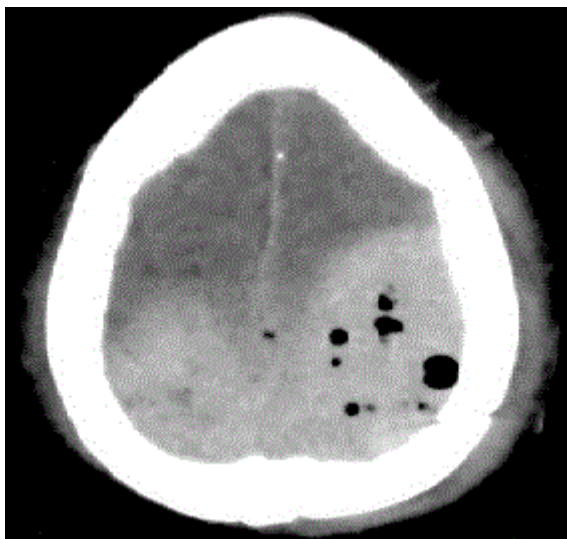

**Figure 1:** CT scan brain showing bilateral vertex extradural hematomas.

### References

1. Harbury OL, Provenzale JM, Barboriak DP (2000) Vertex epidural hematomas: imaging findings and diagnostic pitfalls. *Eur J Radiol* 36: 150-157.
2. Miller DJ, Steinmetz M, McCutcheon IE (1999) Vertex epidural hematoma: surgical versus conservative management: two case reports and review of the literature. *Neurosurgery* 45:621-624.
3. Server A, Tolleson G, Solgaard T, Haakonsen M, Johnsen UL (2002) Vertex epidural hematoma - neuroradiological findings and management. *Acta Radiol* 43: 483-485.
4. Agrawal A, Hegde KV, Reddy VU, Ghotra HS (2014) Horse shoe appearance of vertex extradural hematoma. *The Indian Journal of Neurotrauma* 11:71-74.