

# Bilateral Percutaneous Ulnar Artery Approach for Anterograde Chronic Total Occlusion Intervention

## Mihajlo Kovačić\*

Cardiology Department, County Hospital Čakovec, Čakovec, Croatia

#### Abstract

Trans-Radial Vascular Access (TRA) for coronary angiography and interventional procedures has grown in popularity, and it is shown to be a safe and effective technique with a success rate comparable to that of the transfemoral approach with less access site complications. Trans-Ulnar Access (TUA) can serve as an alternative approach whenever the risk of TRA failure or complications is expected to be high. There is limited data on the efficacy and safety of the trans-ulnar approach for Chronic Total Occlusion (CTO) Percutaneous Coronary Intervention (PCI). In this case report, a patient who underwent coronary intervention for CTO of the Right Coronary Artery (RCA) using the anterograde technique *via* the bilateral ulnar approach is presented.

Keywords: Bilateral percutaneous; Trans-ulnar access

## Introduction

Trans-Radial Approach (TRA) for coronary angiography and intervention procedures nowadays is considered a default vascular access in many centers performing these types of procedures, especially across Europe. It has grown in popularity due to enhanced patient safety (i.e. reduced major vascular and bleeding complications), early patient ambulation and reduced hospital stay when compared with femoral artery access [1]. It is a safe, and effective technique that has shown a success rate comparable to that of the trans-femoral approach with less access site complications. Trans-Ulnar Access (TUA) can serve as an alternative approach whenever the risk of TRA failure or complications is expected to be high due to a small diameter, radial stenosis calcification, tortuosity, radial loops, radial artery access originating from high brachial od axillary arteries or other known anatomic issues [1-3]. Regarding mentioned pathology, and anatomical variations, it is known that 5% to 10% of patients are not suitable for TRA at all [4]. TUA was first reported in 2001 and since then, it was found to be a safe and feasible alternative for diagnostic and Percutaneous Coronary Intervention (PCI) [3]. Although there are less anatomical variations and vasospasm in the ulnar artery than in the radial artery, it's deeper location and nearby ulnar nerve increases the difficulty of puncture and complication rate [5].

Prevalence of CTO in patients who underwent coronary angiography ranged between proximately 20% and 50% [6]. There is limited data on the efficacy and safety of the trans-ulnar approach for CTO (Chronic Total Occlusion) PCI because in most cases need for bilateral injection during CTO procedures, the standard method was a bilateral trans-femoral approach. Today, when the trans-radial approach has become most popular vascular access, CTO procedures are usually done through one arm (i.e. right trans-radial) and right trans-femoral access. Recently, bilateral trans-radial or combination of standard trans-radial and distal trans-radial (i.e. anatomical snuffbox) approach is frequently used, but there are limited cases of combining trans-radial and trans-ulnar approach [7]. There is a case report that showed "single arm-double access" for CTO intervention, where radial and ulnar arteries were used in one arm [8]. Regarding literature search, there is only one publication from 2010, where bilateral trans-ulnar approach was used for retrograde CTO intervention [9].

## **Case Report**

A 52-year-old female Caucasian patient, who had smoking cigarettes as a lone cardiovascular risk factor, was transferred from another hospital to our center with the diagnosis of sub-acute infero-

posterior myocardial infarction. Initial echocardiography showed preserved ejection fraction of left ventricle, 55%, with basal inferior hypo-kinesia, mild mitral regurgitation, and mild left atrial dilatation. In ECG, inferior Q with negative T waves was verified. The invasive study was done on November 9, 2018. The right radial and right ulnar approach was tried, without the possibility of wire passage after vessel puncture. After that, the left radial puncture was made, and Glidesheath slender 6F sheath (Terumo Corp. Tokyo, Japan) was inserted. Further, in the procedure, diffuse spasm of the left radial artery was noticed. Angiography showed hypo-plastic radial artery with anomalous origin from high brachial artery (Figure 1). With coronary artery catheterization was done through canulated left radial artery with 5F Judkins right 4.0 catheter over the hydrophilic wire, but due to more extensive spasm, catheterization was finished through right femoral approach. Coronary angiogram showed occlusion of the proximal Right Coronary Artery (RCA) with TIMI 0 flow (thrombolysis in myocardial infarction coronary flow grade), (Figure 2) without significant disease of the left coronary artery. Small collaterals to Posterior Descending (PD) and Postero-Lateral (PL) branches of RCA were visualized from the left system. A patient was dismissed without chest pain and heart failure.

On February 21, 2019 control echocardiography was made, and the ejection fraction of left ventricle showed 65%, with visualization of mild inferior wall hypo-kinesia. Low dose dobutamine stress echo was performed and very good viability of region was verified-diffuse strong contractility of left ventricular myocardial wall, with an increase of left ventricle ejection fraction to 80%. It is important that the patient was very symptomatic, stable angina pectoris-CCS III (Canadian Cardiovascular Society grading of angina pectoris). Because of the proven excellent viability of RCA region with high-grade angina, PCI of RCA CTO was planned.

The patient was admitted on March 6, 2019. Due to known hypo-

\*Corresponding author: Mihajlo Kovačić, Cardiology Department, County Hospital Čakovec, Čakovec, Croatia, Tel: +385-98-266-774; E-mail: mihajlo1983@gmail.com

Received April 05, 2019; Accepted April 15, 2019; Published April 22, 2019

**Citation:** Kovačić M (2019) Bilateral Percutaneous Ulnar Artery Approach for Anterograde Chronic Total Occlusion Intervention. Emergency Med 9: 392. doi:10.4172/2165-7548.1000392

**Copyright:** © 2019 Kovačić M. This is an open-access article distributed under the terms of the Creative Commons Attribution License, which permits unrestricted use, distribution, and reproduction in any medium, provided the original author and source are credited.

Citation: Kovačić M (2019) Bilateral Percutaneous Ulnar Artery Approach for Anterograde Chronic Total Occlusion Intervention. Emergency Med 9: 392. doi:10.4172/2165-7548.1000392

Page 2 of 4

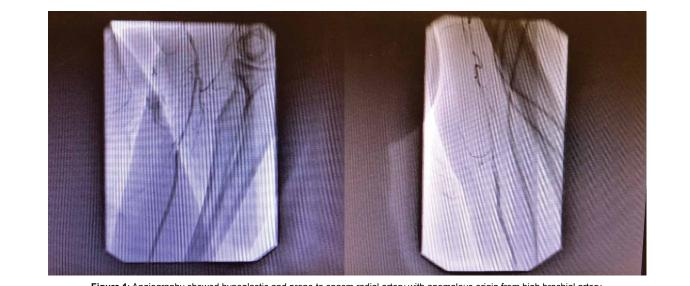

Figure 1: Angiography showed hypoplastic and prone to spasm radial artery with anomalous origin from high brachial artery.

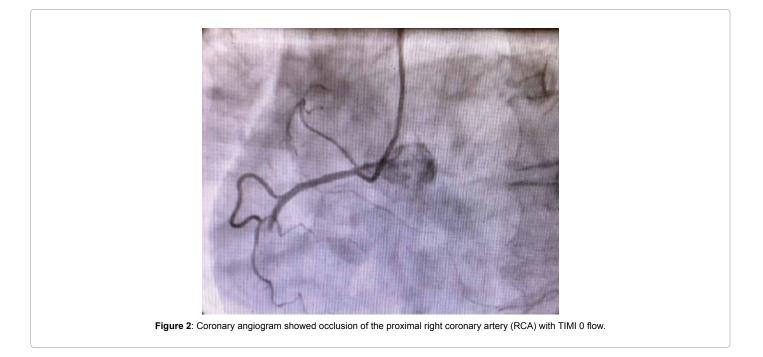

plastic both radial arteries, bilateral ulnar access was used. The ulnar arteries were punctured using a 21-gauge needle aiming 60°-70° angle, with the Seldinger technique and double wall puncture proximal to the pisiform bone. After canulation, a soft-tip, 0.021-inch straight guidewire is introduced, over which a sheath with dilatator. In left ulnar artery Glidesheath slender 7F was inserted, and 6F Glidesheath slender in right ulnar artery (Figure 3). Before introducing the catheters, bilateral intraarterial verapamil 2.5 mg was injected for vasospasm prophylaxis. Diagnostic Judkins left 3.5 6F catheter was placed in the left main coronary artery from right arm, and guiding catheter Judkins right 4.0 7F SH (Launcher, Medtronic, Minneapolis, USA), was introduced to RCA through the left arm. Bilateral angio was made, and fortunately, microchannel through CTO segment with distal TIMI 1 flow was visualized (Figure 4A). After heparin administration, a lesion

was passed easily with Sion wire (Asahi Intecc, Japan). Distal position of the wire was checked with contralateral injection, (Figure 4B), than lesion was predilated with 1.5 x 15 semi-compliant balloon (Ryujin Plus, Terumo Corp. Tokyo, Japan), and finally DES (drug-eluting stent) 2.5 x 24 (Ultimaster, Terumo Corp. Tokyo, Japan) was implanted. The final angiogram showed the excellent angiographic result with TIMI 3 flow in distal RCA (Figure 4C). A procedure was without complications. Immediately after the procedure, the introducer sheaths were removed, and hemostasis was performed with TR Band (Terumo Corp. Tokyo, Japan) in an inverted position due to better apposition on ulnar site. Total fluoro time, total contrast usage, and radiation were 7 minutes and 5 seconds, 120 mL and 391.8 mGy, respectively. The patient was dismissed 3 days after the procedure. Citation: Kovačić M (2019) Bilateral Percutaneous Ulnar Artery Approach for Anterograde Chronic Total Occlusion Intervention. Emergency Med 9: 392. doi:10.4172/2165-7548.1000392

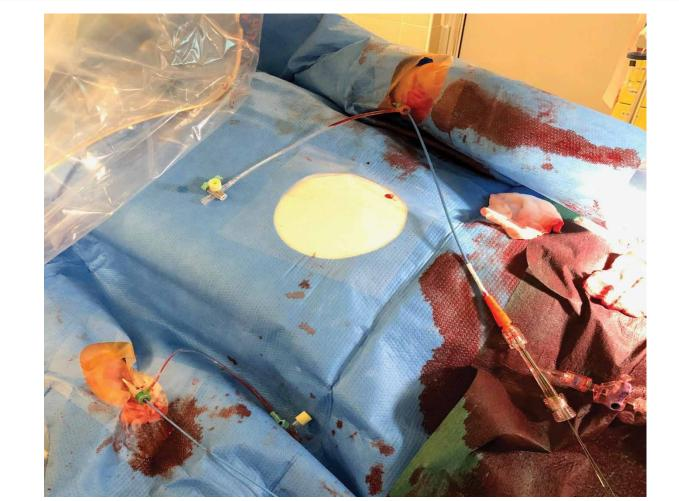

Figure 3: Bilateral trans-ulnar vascular access setting. glidesheath slender 7F on the left side, and 6F glidesheath slender in right ulnar artery with inserted catheters and PCI gear.

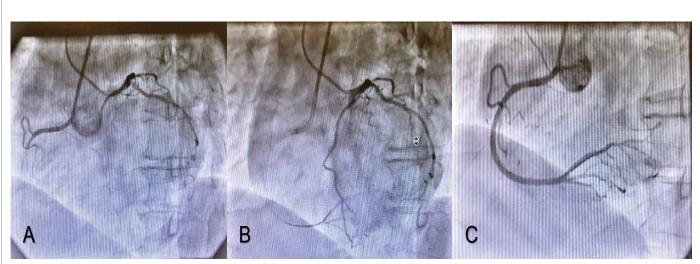

Figure 4: (A) Microchannel through CTO segment with distal TIMI 1 flow was visualized. (B) Distal position of the wire was checked with contralateral injection. (C) The final angiogram showed the excellent angiographic result with TIMI 3 flow in distal RCA.

Citation: Kovačić M (2019) Bilateral Percutaneous Ulnar Artery Approach for Anterograde Chronic Total Occlusion Intervention. Emergency Med 9: 392. doi:10.4172/2165-7548.1000392

#### Discussion

The possibility of using both ulnar arteries approach for PCI of a CTO with the anterograde technique in a patient with bilateral hypoplastic and anomalous high origin radial arteries is demonstrated. Due to my best knowledge, this is the second case of bilateral trans-ulnar approach for PCI of a CTO. The first case was published by Hussein et al., in 2010, presenting the case of a patient who underwent coronary intervention for CTO via the retrograde approach [6]. CTO PCI was safely performed with a relatively low radiation time and contrast usage, similar to other vascular access sites. In the presented case, both ulnar arteries were selectively canulated, but due to a lower diameter, a lot of time for canulation was spent. In our center, TRA is a default vascular access for coronary angiography and interventional procedures, and also arm veins are preferred for a right heart catheterization. In my practice, TRA is performed in more than 95% of cases. The second choice of vascular canulation is trans-ulnar, and the third option is trans-femoral approach. In the presented case, there were no post-procedural vascular complications during hospital stay. Our finding showed that TUA is the presence of hypo-plastic, anomalously originated and prone to spasm radial artery is safe and feasible.

For CTO interventions, femoral access is recommended for most operators. Recently, radial and combining femoral and bi-radial access is frequently used. The feasibility of the retrograde approach in CTO PCI of using bilateral radial access has been demonstrated in previous studies conducted by trans-radial PCI experts [9]. There is limited data with a trans-ulnar approach. The mean diameter of the ulnar artery was 2.76 +/- 0.42 mm that could be larger or smaller than radial artery branching from the same brachial artery [10,11]. With developed low profile, silicone sheaths (i.e. Glidesheathslender, Terumo corp., Tokyo, Japan), process of canulation smaller arm vessels is eased, and It is possible to use frequently 6F or 7F catheters which allows complex procedures, micro-catheters and extension catheters usage, kissing balloon technique, intravascular ultrasound and other with high success and low complications rates.

The advantages of using ulnar access in this patient were many. Bilateral radial arteries were hypoplastic with anomalous high origin from brachial arteries and prone to strong spasm during the first procedure. Ulnar arteries were considered a reasonable alternative, because of adequate diameter showed on angiography during the first procedure. Further, the patient suffered prolonged pain in right transfemoral punction site, though without vascular complications, and she was not comfortable with another femoral punction. Finally, the overall incidence of vascular access complications is higher with the transfemoral then the TR approach [12].

In this case report, the primary endpoint was very rare vascular access in a CTO procedure. Whole setup was prepared and was ready for more complex procedure (i.e. using various micro-catheters, extension catheters, parallel wire technique, or if necessary switch to retrograde approach), but due to "*de novo*" verified micro-channel through occlusion, the case actually ended like functional CTO (TIMI 1 flow through micro-channel) not real CTO by definition, which demands TIMI 0 flow.

bronnary<br/>PCI wasfor the left hand, when in most of the time, strongly forced supination is<br/>needed, which produces patient fatigue and pain. One possible solution<br/>for this problem is a full pronation position of the left hand, with access<br/>to the sheath beneath the wrist. Peri-procedural assessment of hand<br/>circulation by pulse palpation or Doppler study is recommended, and<br/>consider every pro and cons, to avoid possible severe hand ischemia<br/>after TU intervention.ConclusionConclusionRegarding literature search, this is the second published case of<br/>bilateral ulnar approach for PCI of a CTO, in a patient with bilateral<br/>hypo-plastic and anomalously originated radial arteries, with the<br/>intention to prevent vascular complications of trans-femoral approach.

#### References

 Rao SV, Cohen MG, Kandzari DE, Bertrand OF, Gilchrist IC (2010) The transradial approach to percutaneous coronary intervention: historical perspective, current concepts, and future directions. J Am Coll Cardiol 55: 2187-2195.

Limitations of bilateral ulnar approach: there is a learning curve

that is even longer than for TRA, due to a deeper position of ulnar

artery and close relation to the ulnar nerve, with a chance of traumatic

needle injury of structures. Also, the patent hemostasis is harder to

achieve, because of much deeper position of the artery with much soft

tissue around, and no close position to the ulnar bone for compression.

Another limitation is a hand position on the operating table, especially

- Hahalis G, Deftereos S, Bertrand OF (2016) Ulnar artery: the Ulysses ultimate resort for coronary procedures. Hellenic J Cardiol 57: 238-246.
- Limbruno U, Rossini R, De CM, Amoroso G, Ciabatti N, et al. (2004) Percutaneous ulnar artery approach for primary coronary angioplasty: safety and feasibility. Catheter Cardiovasc Interv 61: 56-59.
- Sattur S, Singh M, Kaluski E (2014) Transulnar access for coronary angiography and percutaneous coronary intervention. J Invasive Cardiol 26: 404-408.
- Brzezinski M, Luisetti T, London MJ (2009) Radial artery cannulation: a comprehensive review of recent anatomic and physiologic investigations. Anesth Analg 109: 1763-1781.
- Fefer P, Knudtson ML, Cheema AN, Galbraith PD, Osherov AB, et al. (2012) Current perspectives on coronary chronic total occlusions: the Canadian Multicenter Chronic Total Occlusions Registry. J Am Coll Cardiol 59: 991-997.
- Hussein H, Gan HW, Fang HY, Wu CJ (2010) Bilateral percutaneous ulnar artery approach for retrograde chronic total occlusion intervention. Int Heart J 51: 137-140.
- Koutouzis M, Kontopodis E, Tassopoulos A, Tsiafoutis I, Oikonomidis N, et al. (2019) Single Arm-Double Access for CTO Intervention. J Invasive Cardiol 31: E7.
- Taketani Y, Kaneda H, Saito S (2007) Successful coronary intervention for chronic total occlusion using a retrograde approach with biradial arteries. J Invasive Cardiol 19: E281-E284.
- 10. Vogelzang RL (1991) Arteriography of the hand and wrist. Hand Clin 7: 63-86.
- Vassilev D, Smilkova D, Gil R (2008) Ulnar artery as access for cardiac catheterization: anatomical considerations. J Interv Cardiol 21: 56-60.
- Rathore S, Hakeem A, Pauriah M, Roberts E, Beaumont A, et al. (2009) A comparison of the transradial and the transfemoral approach in chronic total occlusion percutaneous coronary intervention. Catheter Cardiovasc Interv 73: 883-887.