Letter to Editor Open Acces

Another AV Block?

Mohammed Almehairi, Jane C Caldwell and Adrian Baranchuk*

Division of Cardiology, Kingston General Hospital, Queen's University, Kingston, Ontario, Canada

Keywords: AV dissociation; Hisian extrasystoles; Phase 4 block

A 66 year old woman with history of phenytoin-controlled seizures and hypothyroidism was admitted after a syncopal attack. Whilst monitored as an inpatient, she suffered another syncopal episode. Telemetry revealed this to be associated with AV dissociation (Figure 1) that lasted for 20 seconds. Thus dual chamber pacemaker was implanted and the patient had no further symptoms at 6 months follow up.

What is the mechanism of the paroxysmal AV dissociation?

Close inspection of the monitor strip allows speculation as to the possible mechanisms:

(i) The P-P interval prior to the pause remains constant with no progressive prolongation, thus making a vagal reaction unlikely; (ii) the PR interval preceding the pause is constant; (iii) preceding the pause,

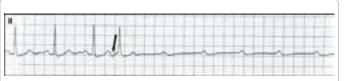

Figure 1: Rhythm strip showing normal sinus rhythm (lead II) with normal PR interval. A premature atrial depolarization (black arrow) is followed by a pause longer than 20 seconds depicting AV dissociation. Activation of the atrium occurs from caudal to cranial (negative morphology in lead II). A hisian extrasystole is a possible mechanism (but not the only one) to explain retrograde activation of the atrium and subsequent AV node refractoriness to sinus impulses (see text).

there is a premature atrial contraction (Figure 1, black arrow). The negative P-wave in lead II suggests caudal-cranial atrial activation, thus it is possible that this beat penetrates the AV node making it refractory to the next sinus beat. But where does this beat originate from? One speculation is that a hisian extrasystole was able to depolarize retrogradely both the AV node and the atrium [1], and that subsequent concealed hisian extrasystoles were unable to activate the atrium but maintained the AV node refractoriness preventing conduction of the subsequent sinus beats resulting in the 20s episode of AV dissociation. This mechanism is known as interference AV dissociation [2]. Other possible origins for this beat include the ostium of the coronary sinus and the low atrium region. An alternative explanation for this phenomenon is Phase 4 Block due to the atrial premature beat. The P-P interval (and thus the input interval to the distal conduction system) is longer post-premature atrial beat, allowing Phase 4 block to occur. However, Phase 3 and 4 pathophysiological mechanisms as the cause of paroxysmal AV block have not been validated using Purkinje fiber models [3].

References

- Bonow RO, Josephson ME (1977) Spontaneous gap phenomenon in atrioventricular conduction produced by His bundle extrasystoles. J Electrocardiol 10: 283-286.
- Miranda Hermosilla R, Femenía F, Pérez Riera AR, Baranchuk A (2011) Unexpected pause. What's the mechanism? Medicina (B Aires) 71: 166.
- El-Sherif N, Jalife J (2009) Paroxysmal atrioventricular block: are phase 3 and phase 4 block mechanisms or misnomers? Heart Rhythm 6: 1514-1521.

*Corresponding author: Dr. Adrian Baranchuk, Associate Professor of Medicine and Physiology, Clinical Electrophysiology and Pacing, Kingston General Hospital, 76 Stuart St, Queen's University, Kingston, K7L 2V7, Canada, Tel: 613 549 6666 ext 3801; Fax: 613-548-1387; E-mail: barancha@kgh.kari.net

Received June 06, 2013; Accepted June 20, 2013; Published June 24, 2013

Citation: Almehairi M, Caldwell JC, Baranchuk A (2013) Another AV Block? J Med Diagn Meth 2: 116. doi:10.4172/2168-9784.1000116

Copyright: © 2013 Almehairi M, et al. This is an open-access article distributed under the terms of the Creative Commons Attribution License, which permits unrestricted use, distribution, and reproduction in any medium, provided the original author and source are credited.

J Med Diagn Meth ISSN: 2168-9784 JMDM, an open access journal