

Image Article Open Access

Angioma congenital

Yassine Mouzari* and Kriet M

Department of Ophthalmology, Avicenne Military Hospital of Marrakech, Morocco

*Corresponding author: Yassine Mouzari, Department of Ophthalmology, Avicenne Military Hospital of Marrakech, Morocco, Tel: +212 641-930448; E-mail: mouzari76@yahoo.fr

Rec date: Nov 02, 2016, Acc date: Nov 04, 2016, Pub date: Nov 07, 2016

Copyright: © 2016 Mouzari Y, et al. This is an open-access article distributed under the terms of the Creative Commons Attribution License, which permits unrestricted use, distribution, and reproduction in any medium, provided the original author and source are credited.

Image Article

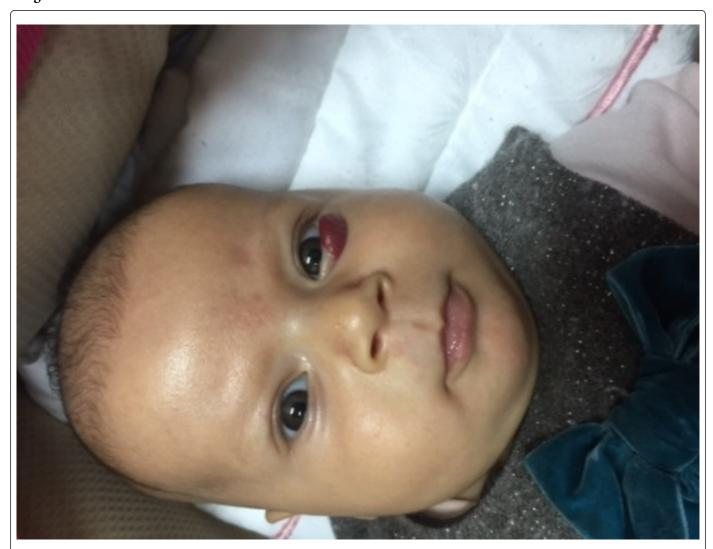

Figure 1: Congenital hemangioma in 6 months old child.

Child of 06 months presented a congenital hemangioma in the lower eyelid of the left eye.